Friderici Tiedemann ... Tabulae arteriarum corporis humani

<https://hdl.handle.net/1874/282615>



FRIDERICI TIEDEMANN

Anatomes et Physiologiae in Academia Heidelbergensi Professoris

TABULAE ARTERIARUM

CORPORIS HUMANI

FRIDERICH TIEDEMANN;

Lehrer der Anatomie und Physiologie an der Universität zu Heidelberg

ABBILDUNGEN DER PULSADERN

DES

MENSCHLICHEN KOERPERS



2131

CARLSRUHÆ,

EX OFFICINA CHRISTIANI FRIDERICI MÜLLER, TYPOGRAPHI, LITHOGRAPHI ET BIBLIOPOLÆ AUL.

MDCCCXXII.

B11



SERENISSIMO PRINCIPI

LUDOVICO

MAGNO DUCI BADARUM

FRIDERICUS TIEDEMANN

D. D.



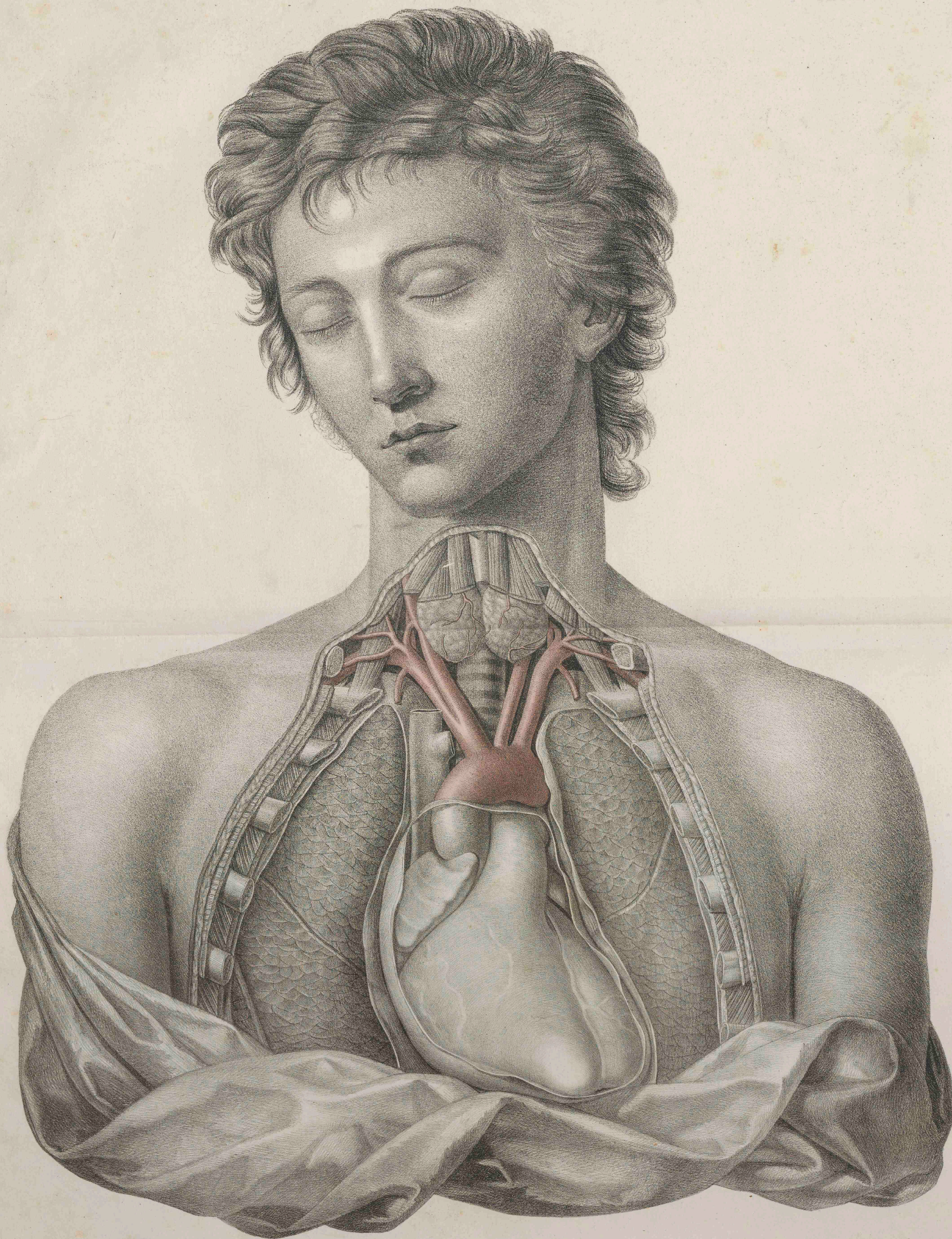

FRIDERICI TIEDEMANN TABULAE ARTERIARUM.

J. Roux ad naturam del.

Ex officina C.F. Mülleriana.

Tab. I.





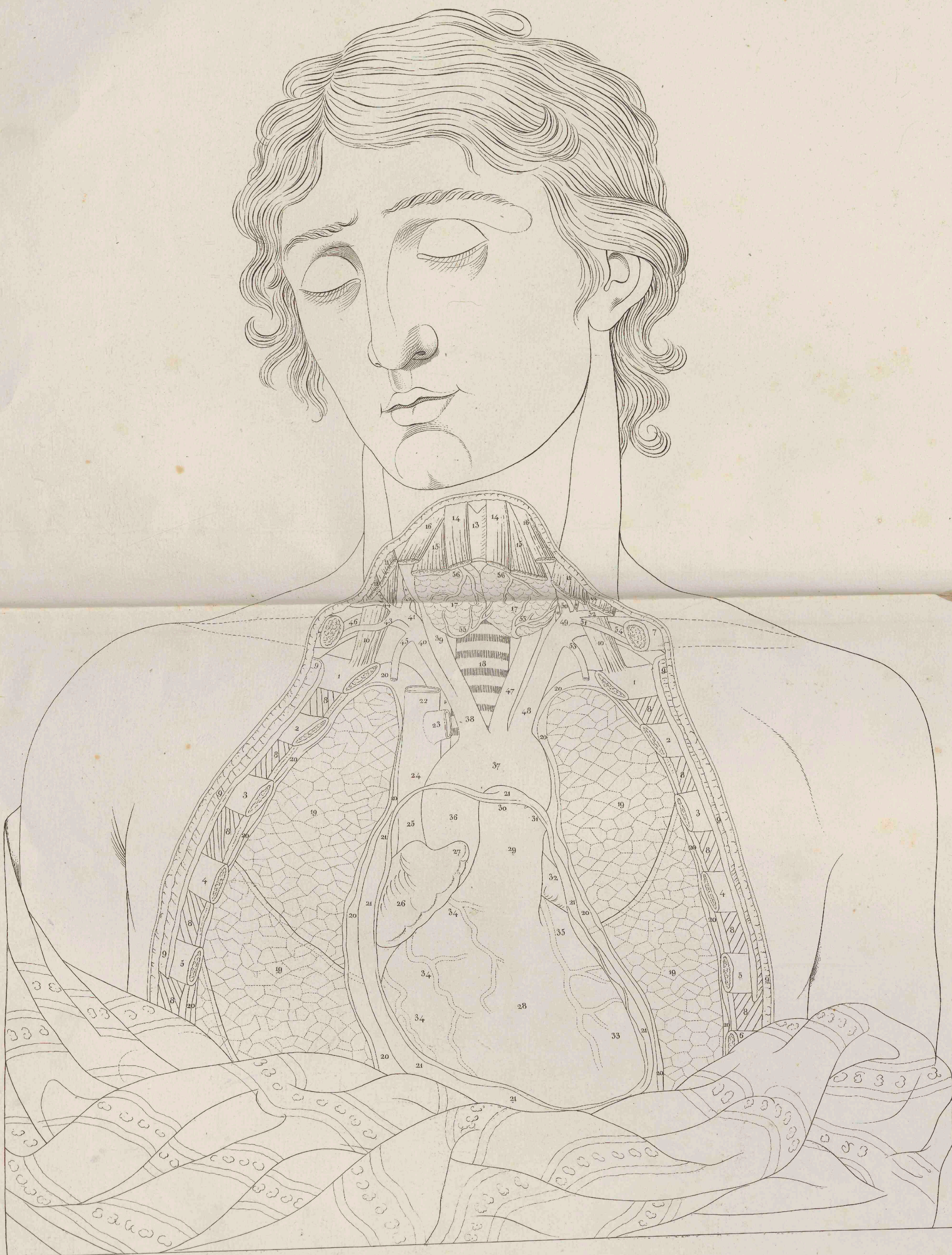

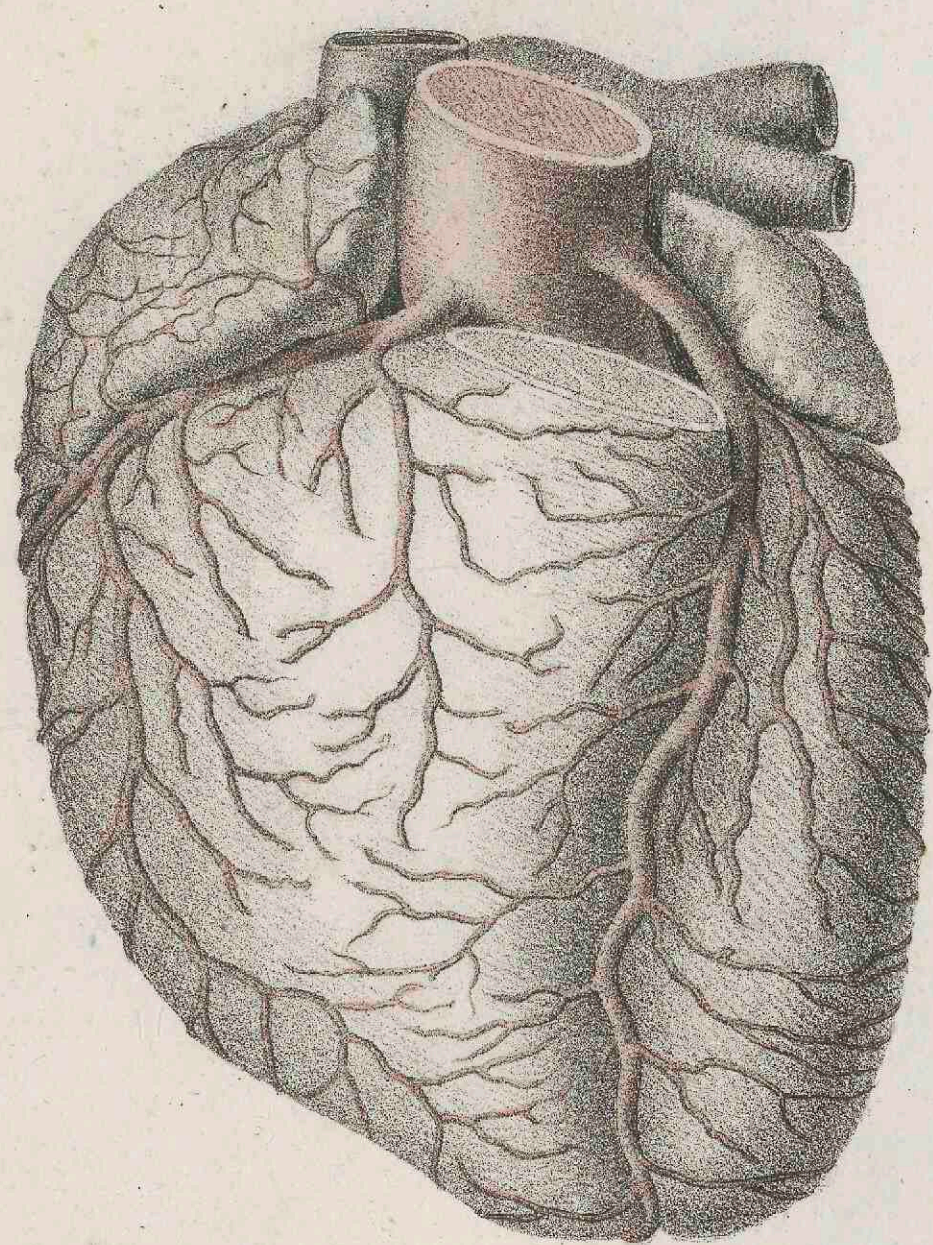

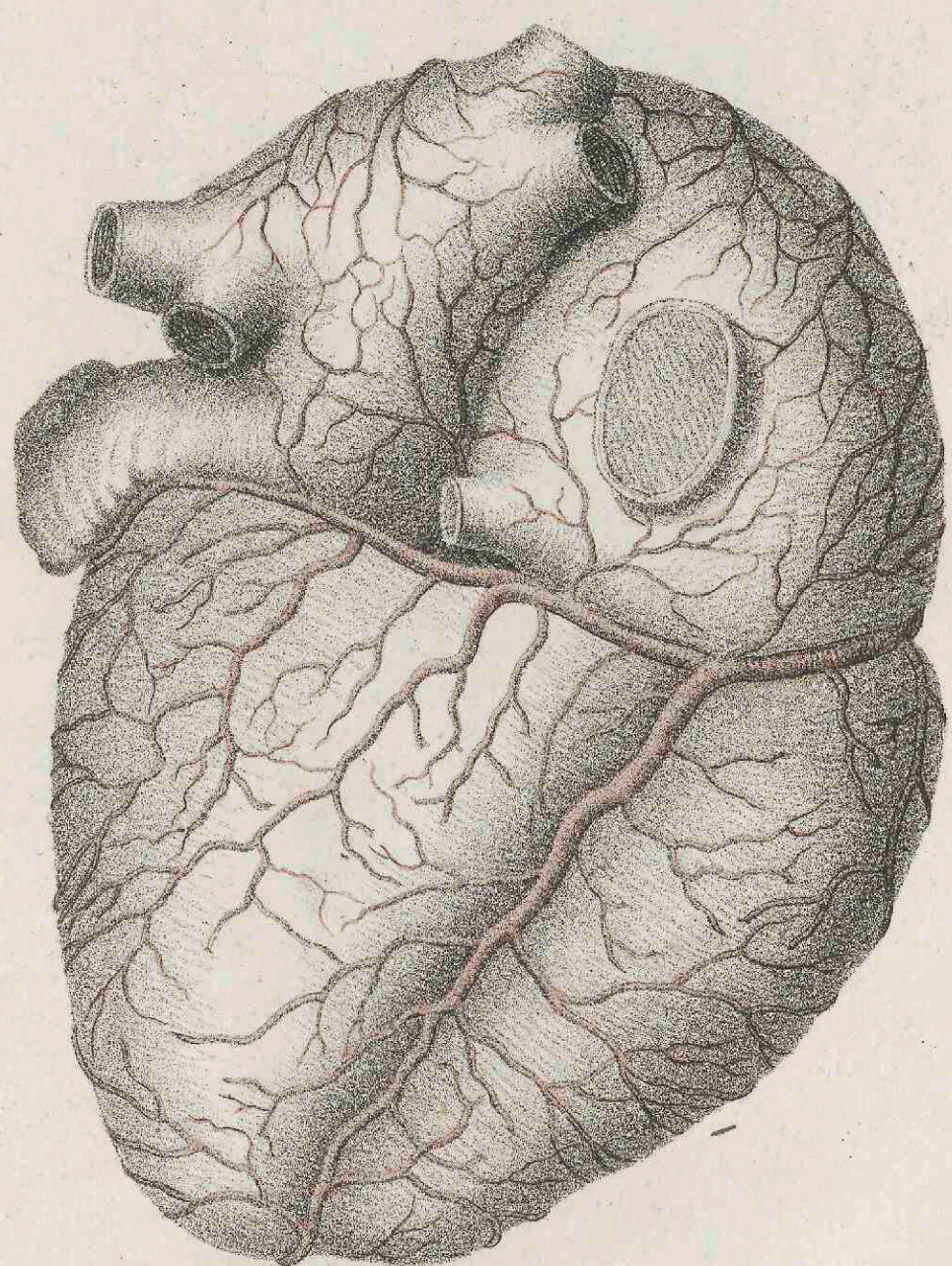

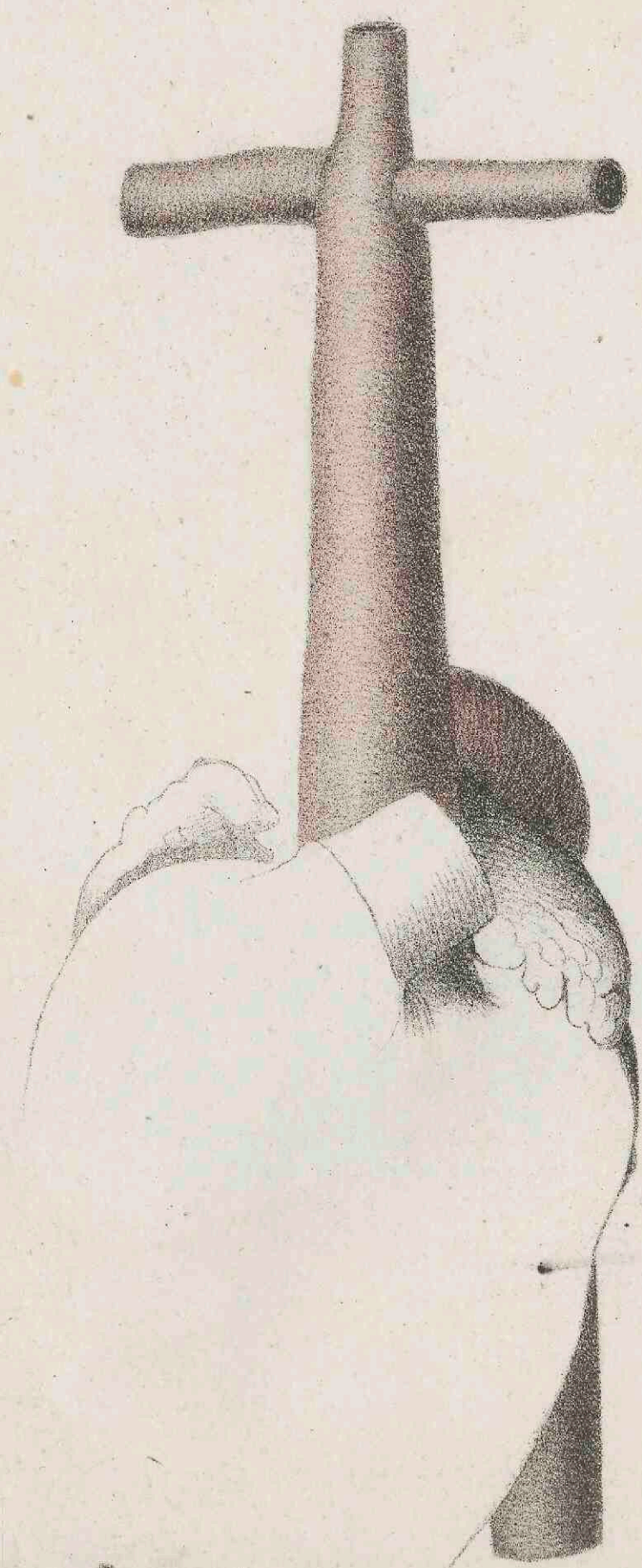

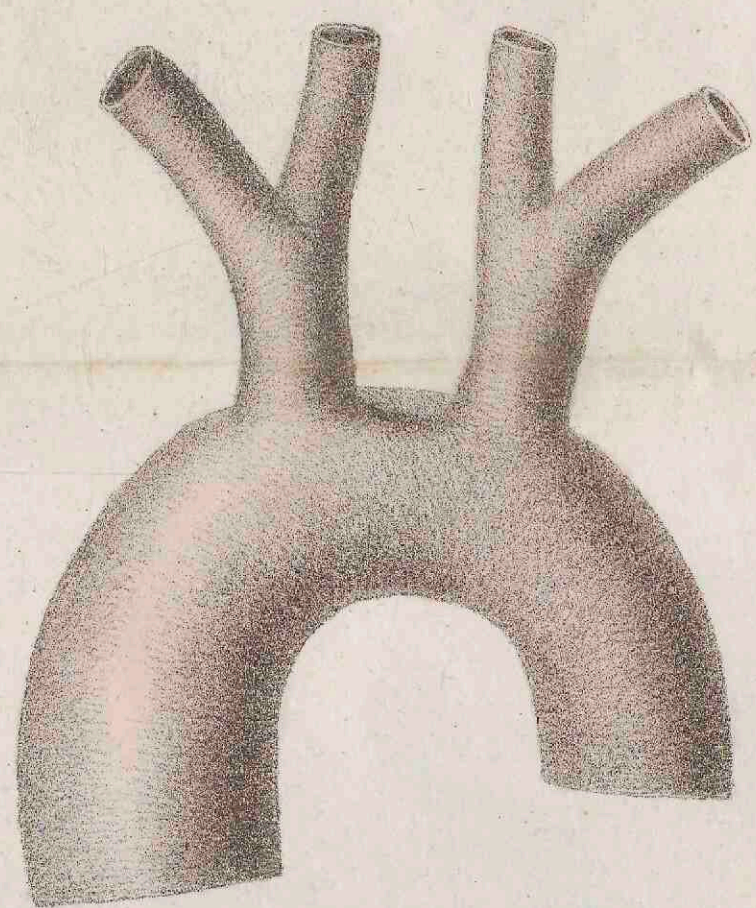

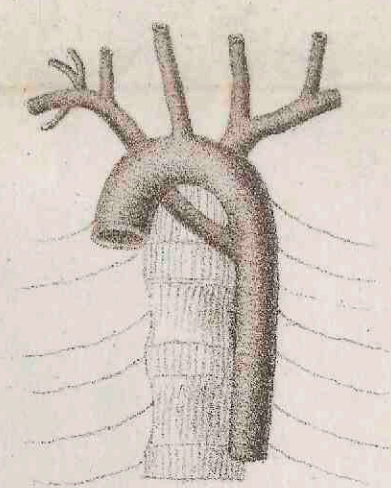

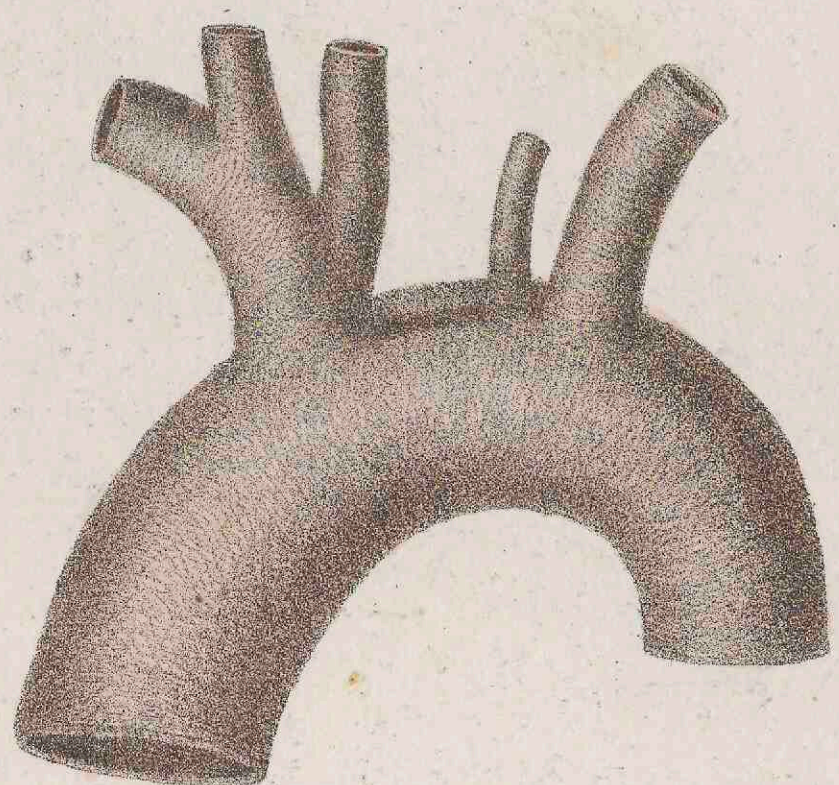

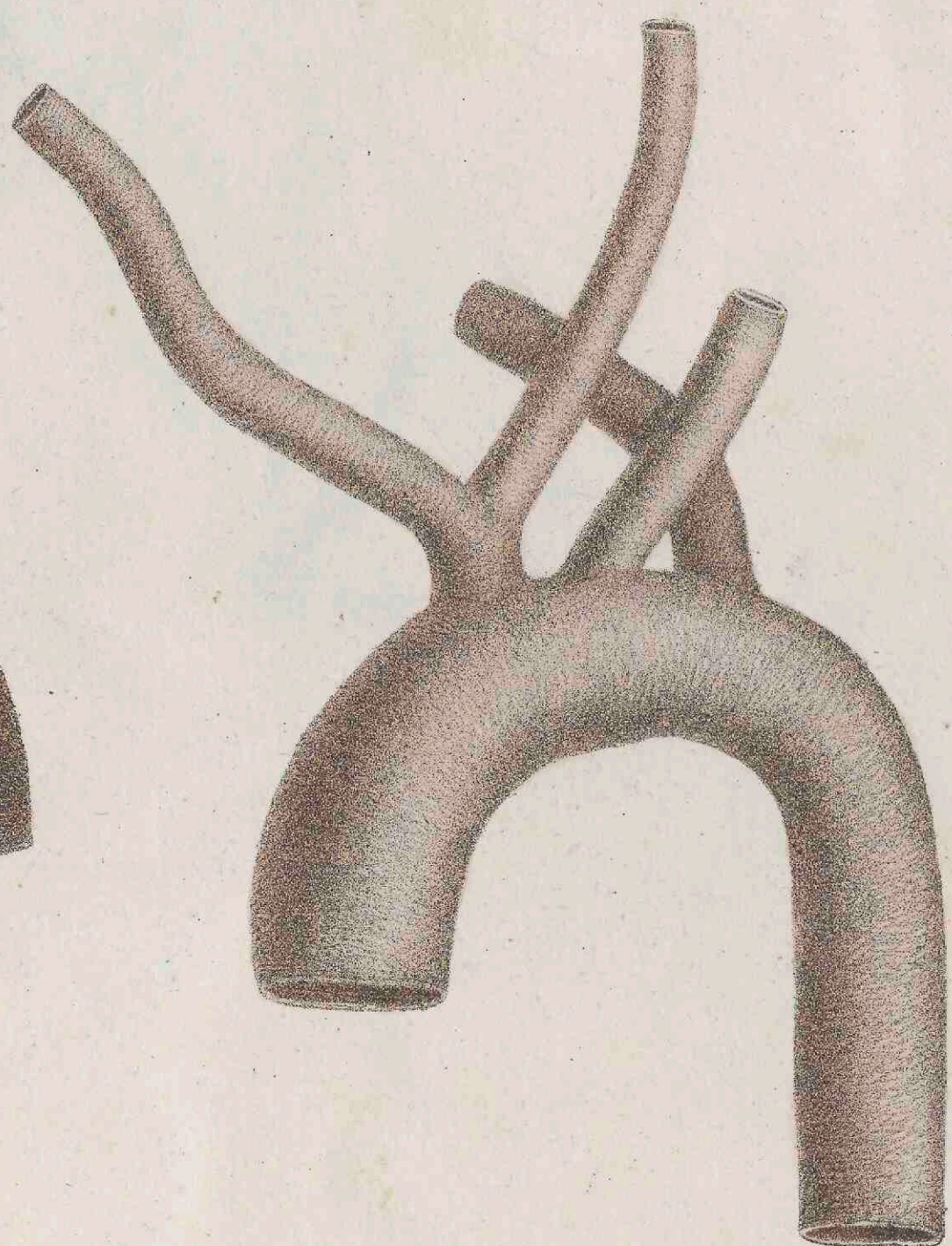

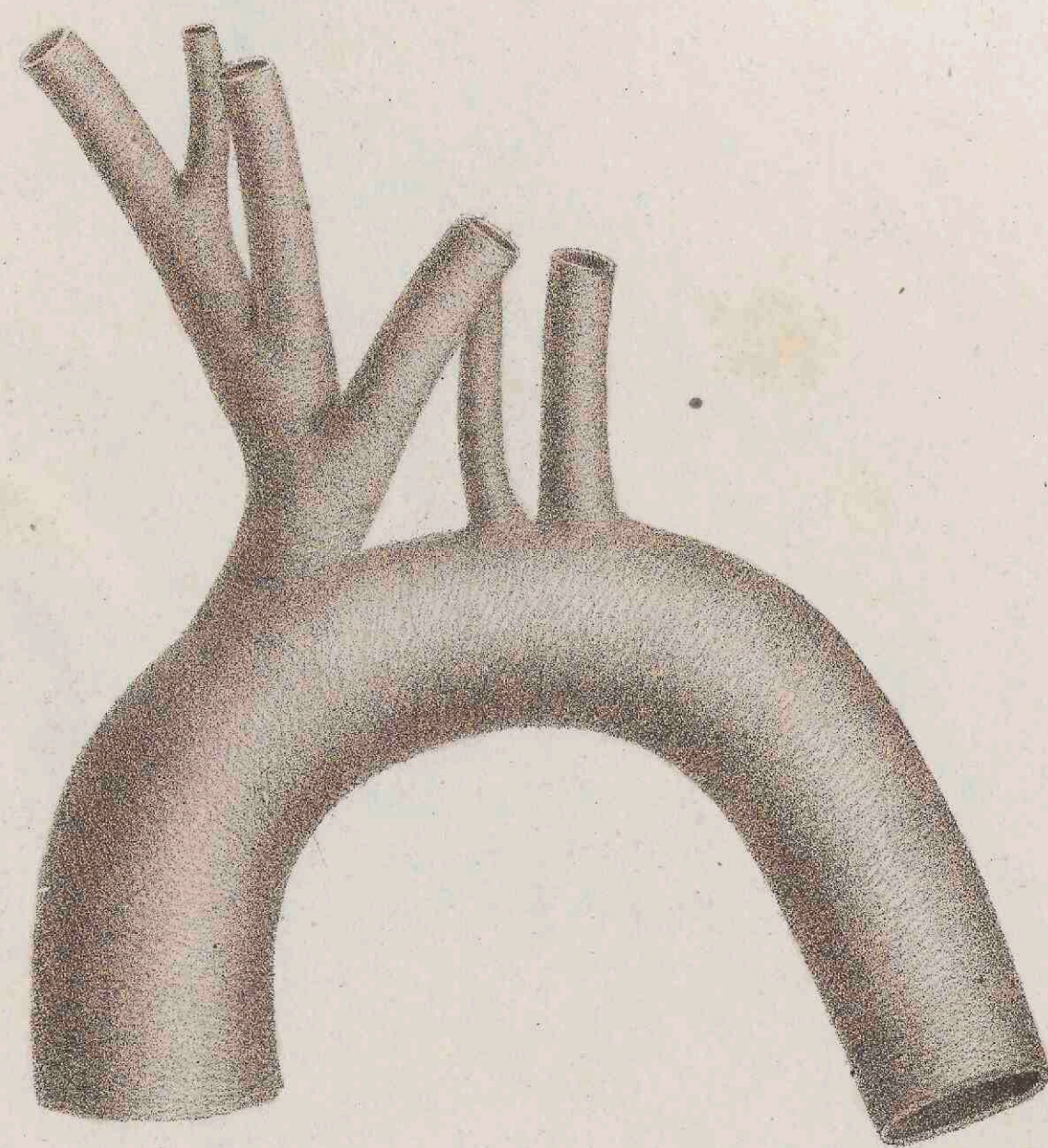

FRIDERICI TIEDEMANN TABULAE ARTERIARUM.

Tab. II.

Fig. 1.

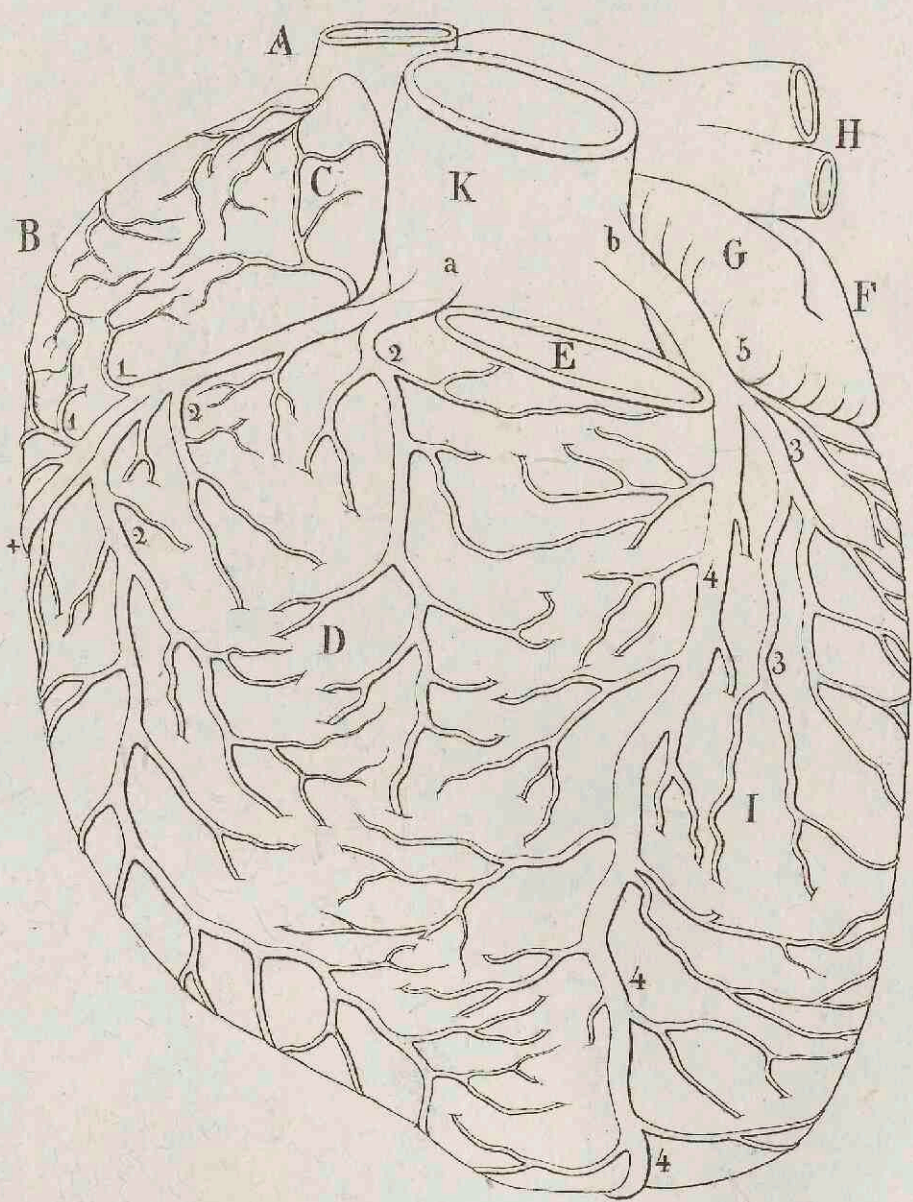

Fig. 2.

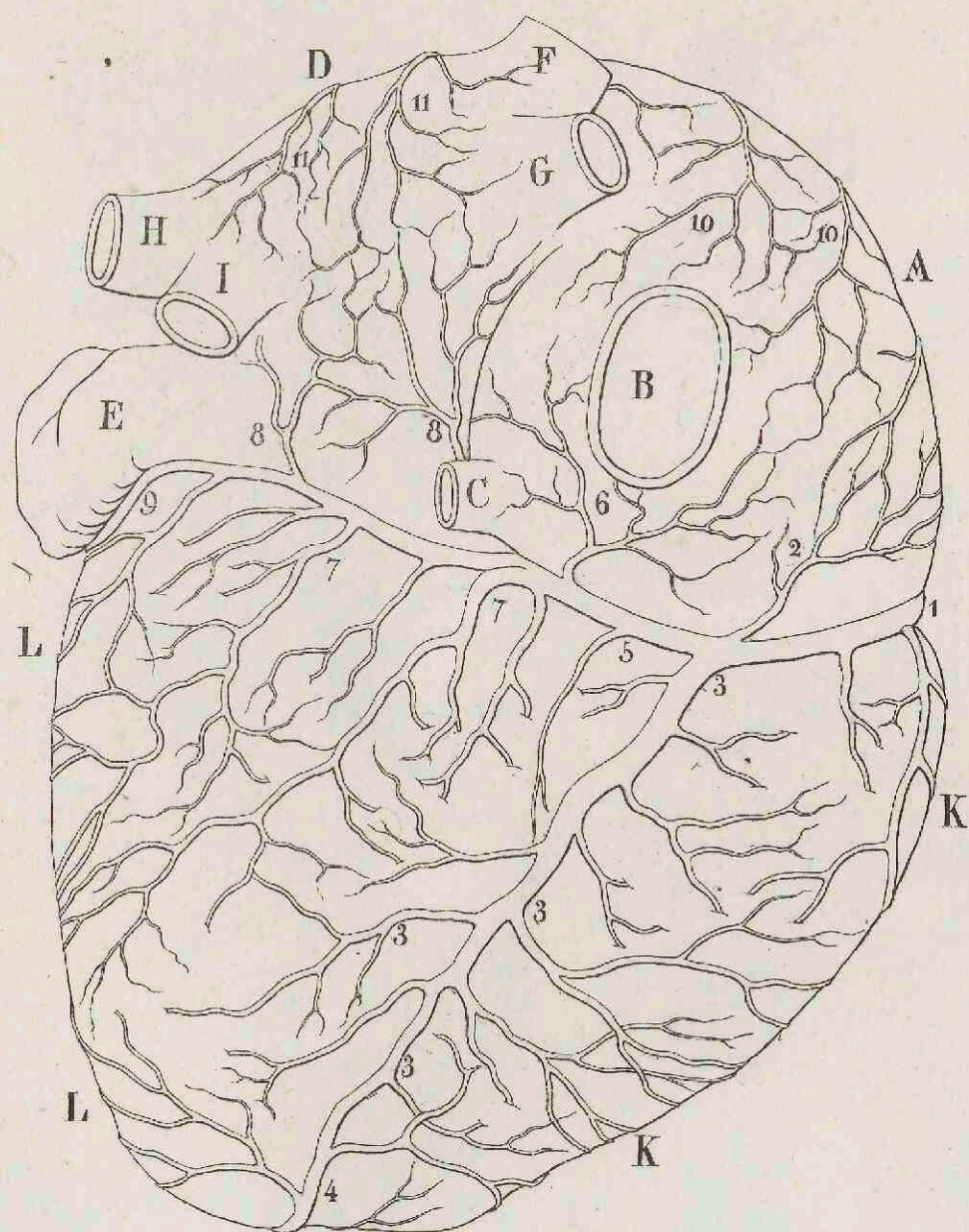

Fig. 3.

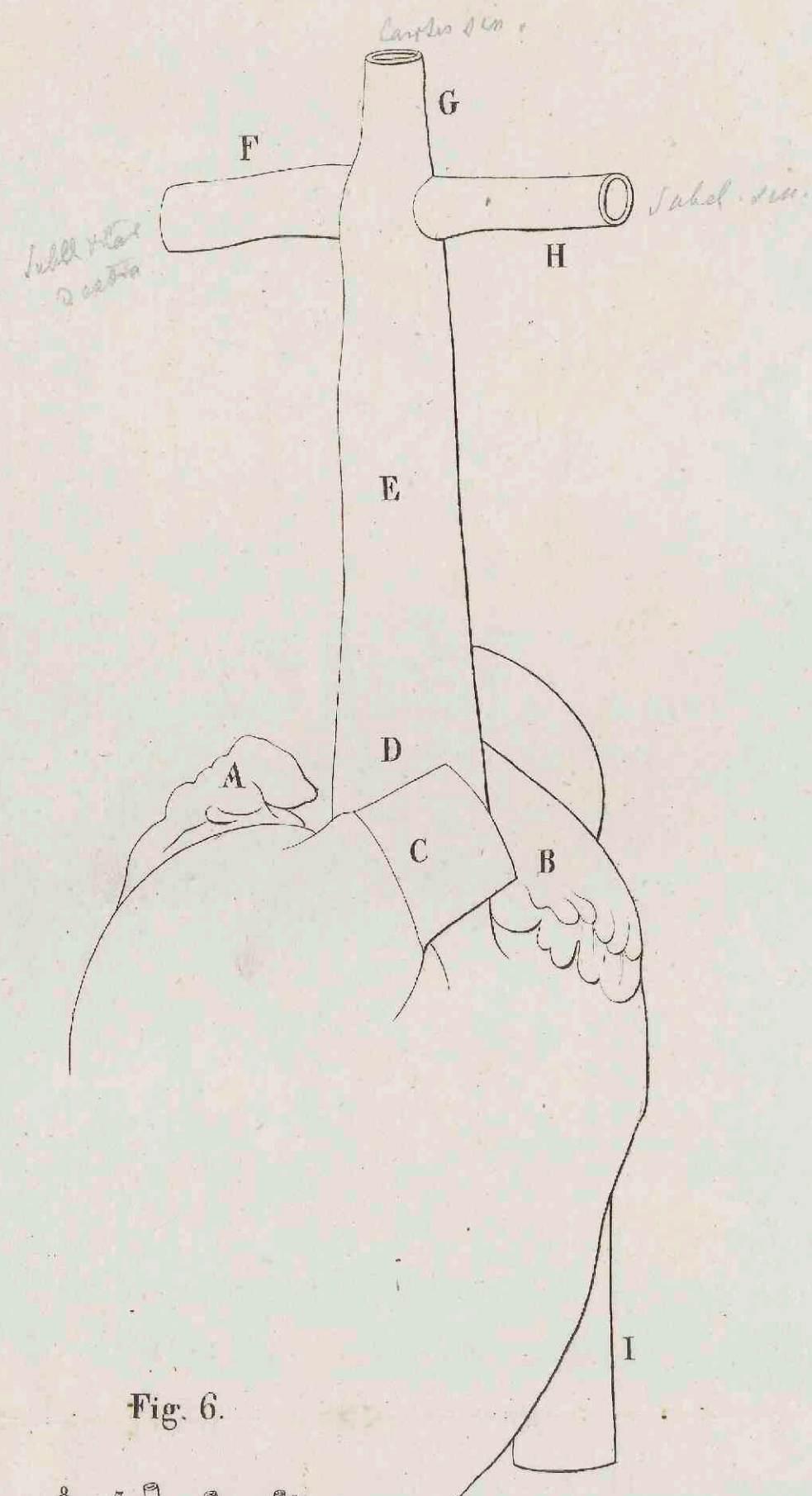

Fig. 4.

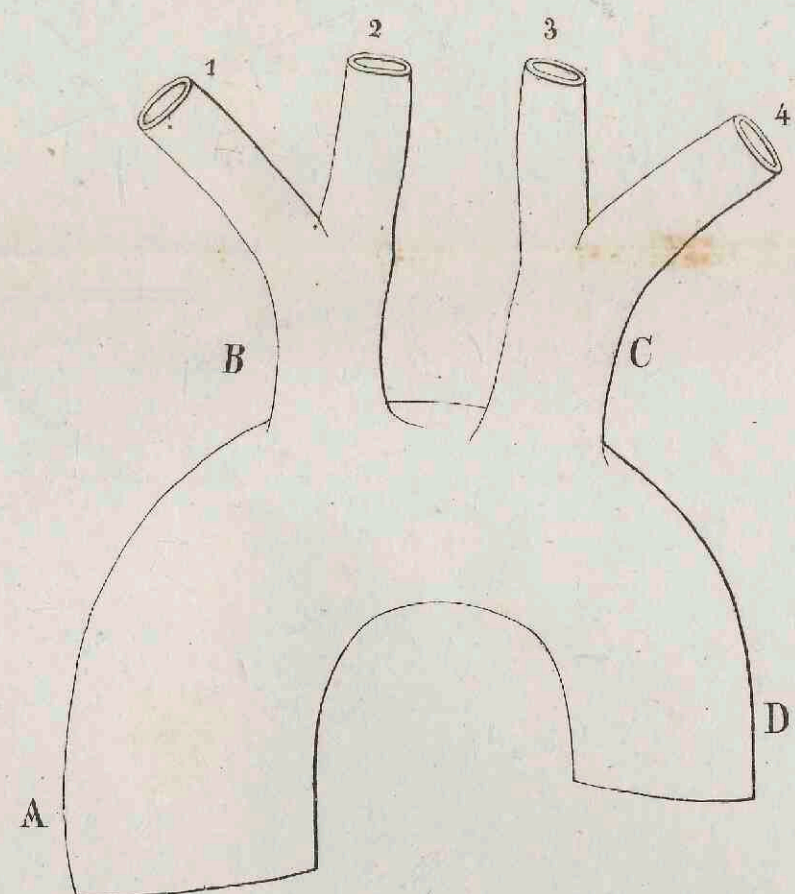

Fig. 5.

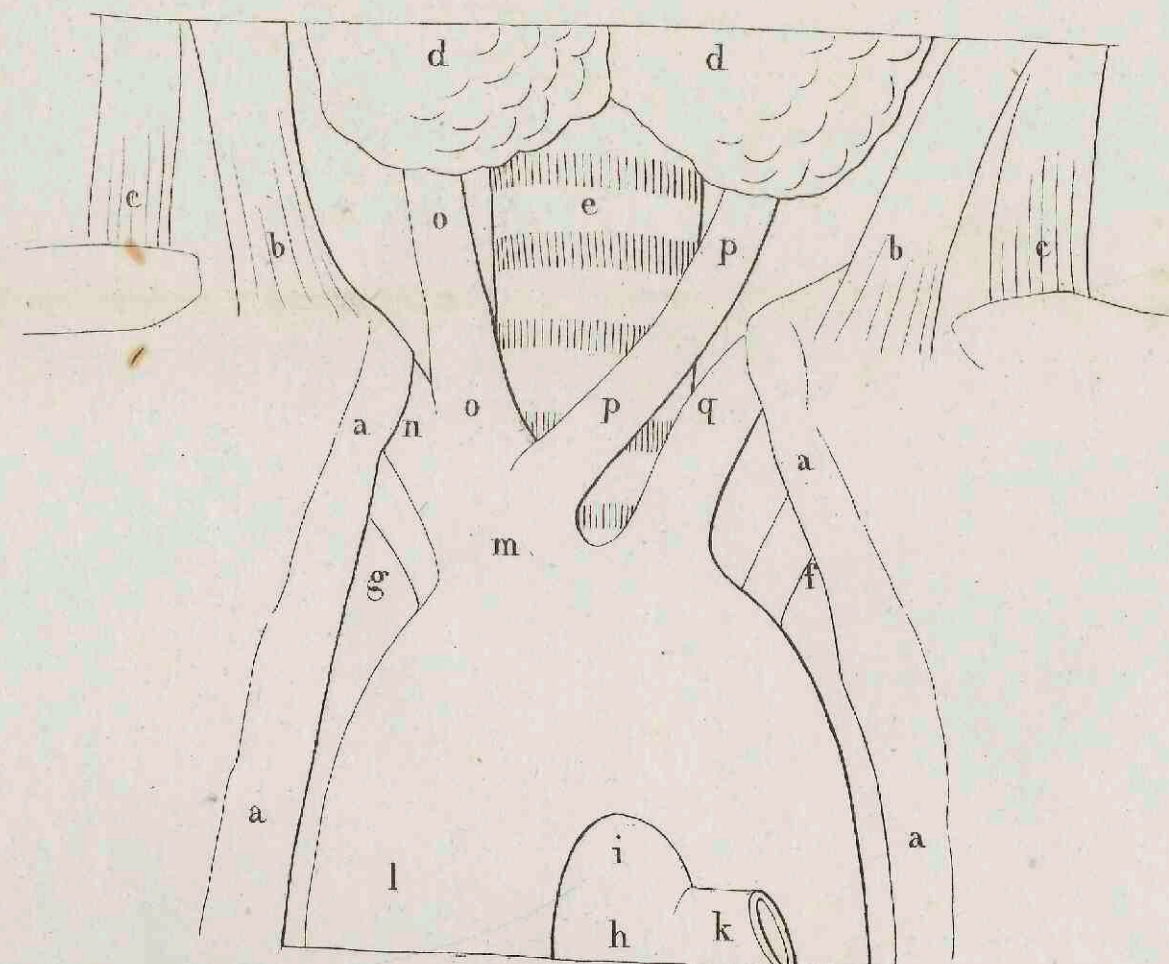

Fig. 6.

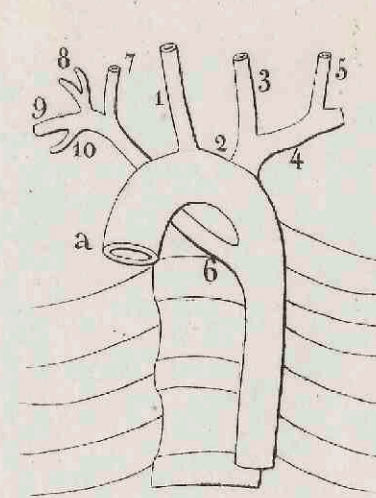

Fig. 7.

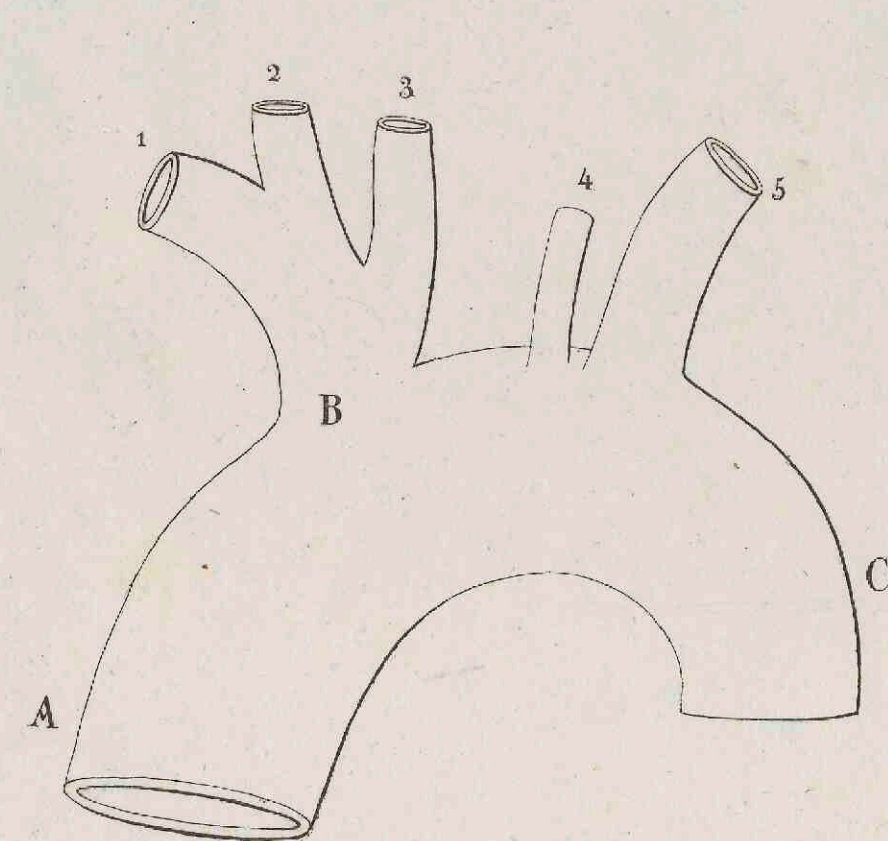

Fig. 8.

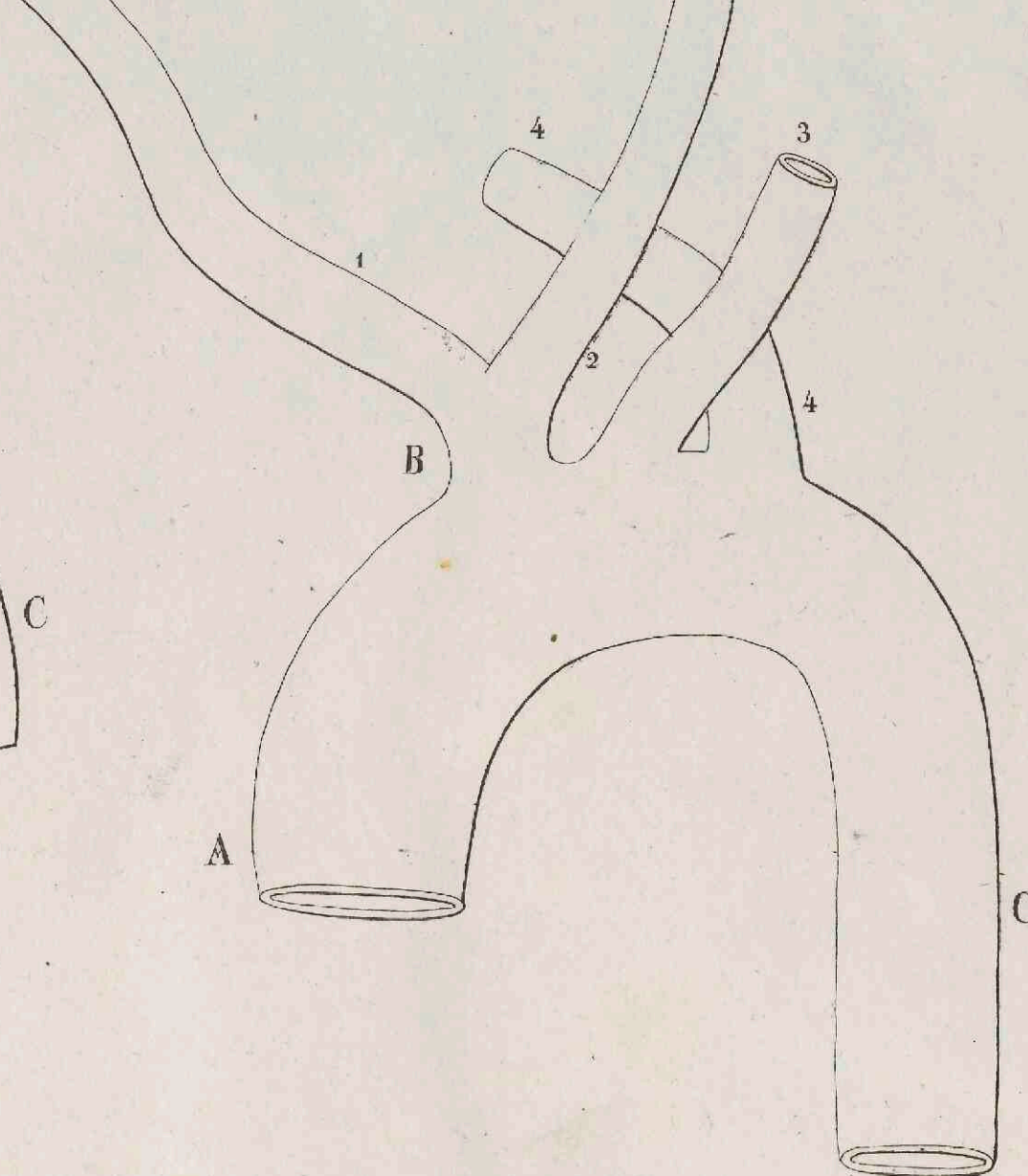

Fig. 9.





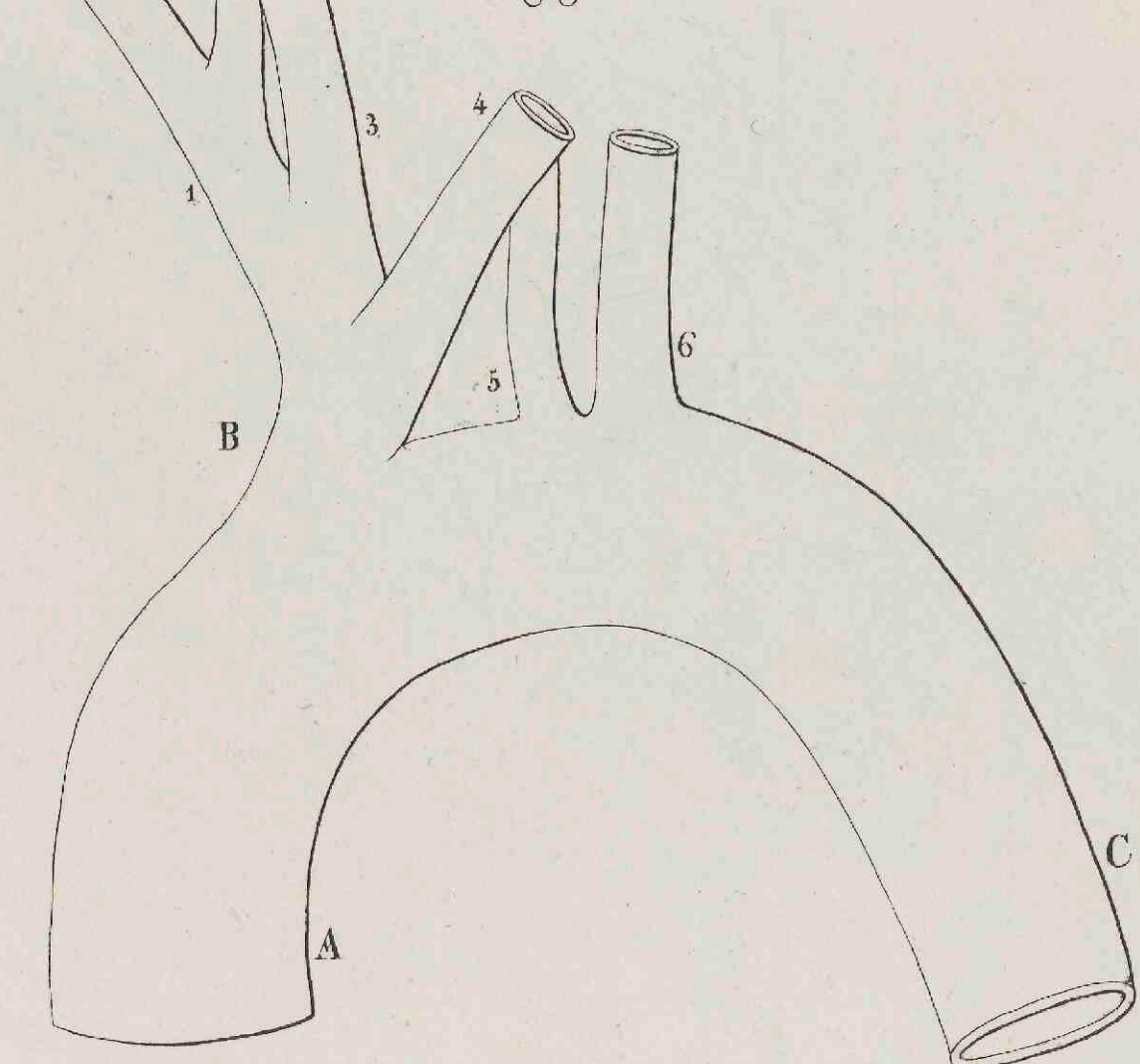

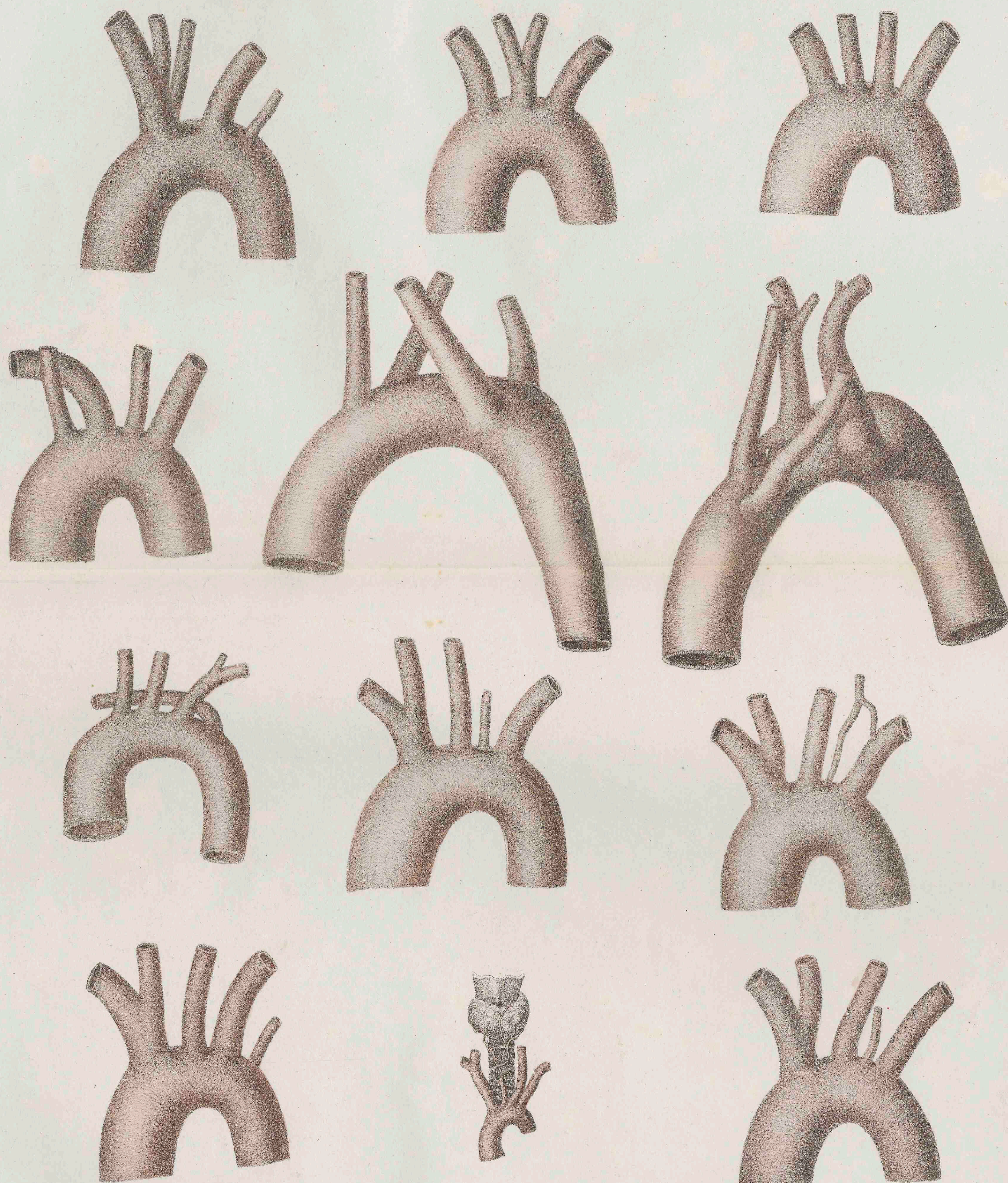

FRIDERICI TIEDEMANN TABULAE ARTERIARUM.

Tab. III.

Fig. 1.

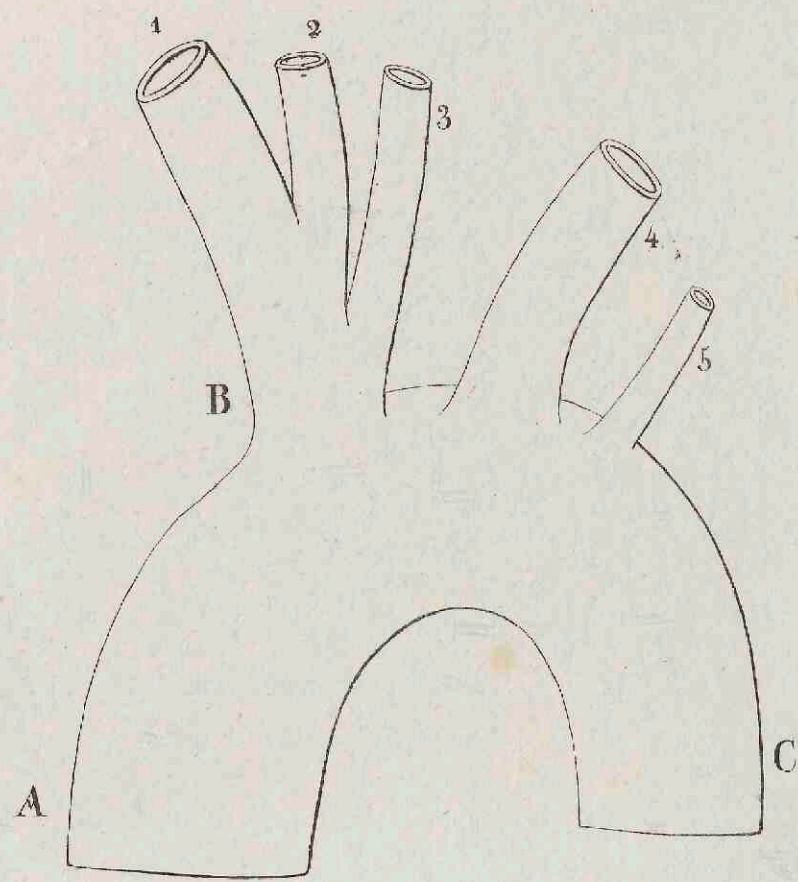

Fig. 2.

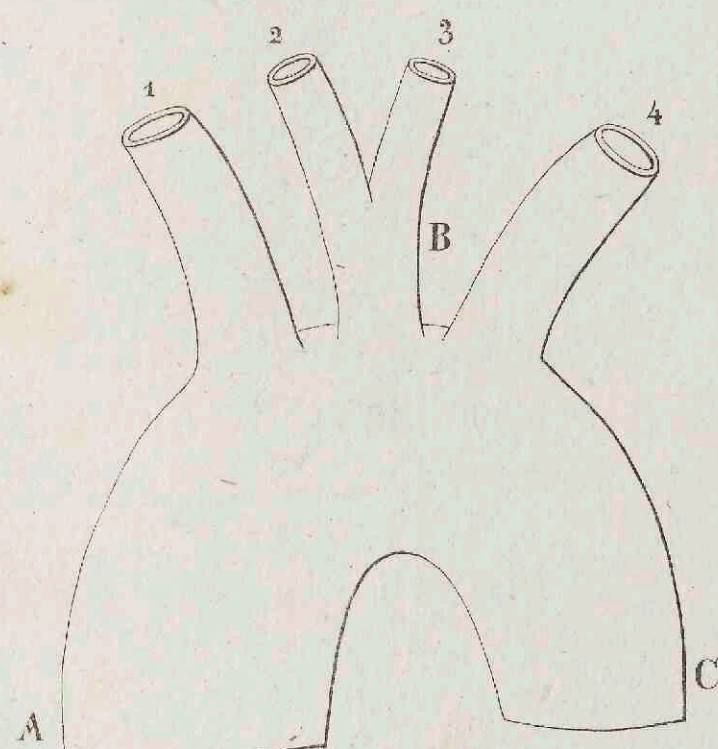

Fig. 3.

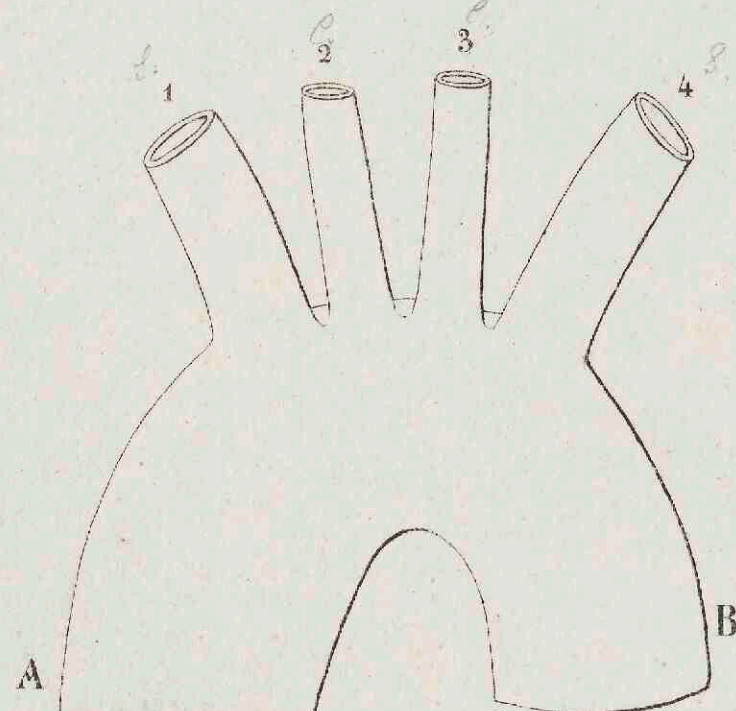

Fig. 5.

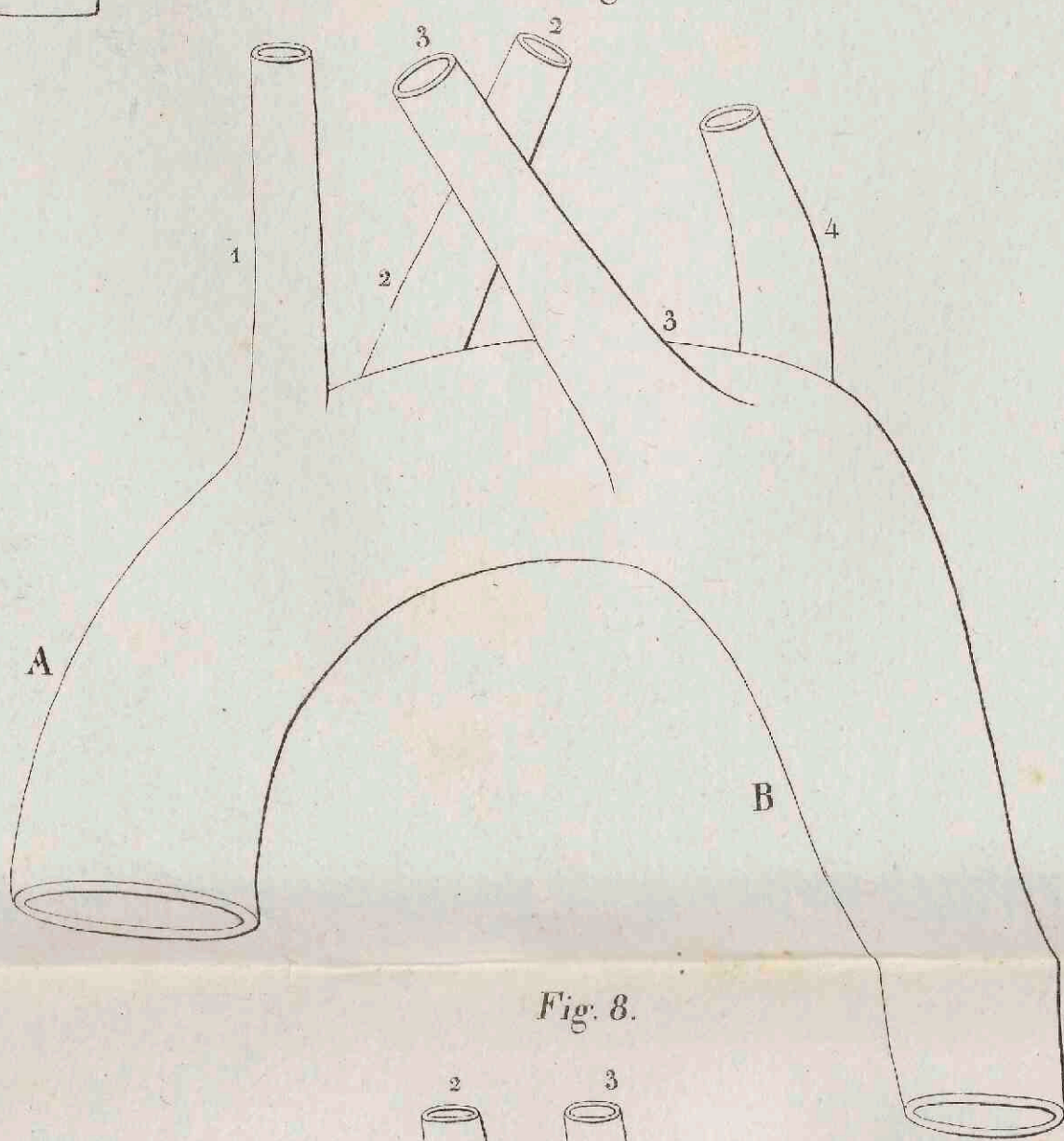

Fig. 4.

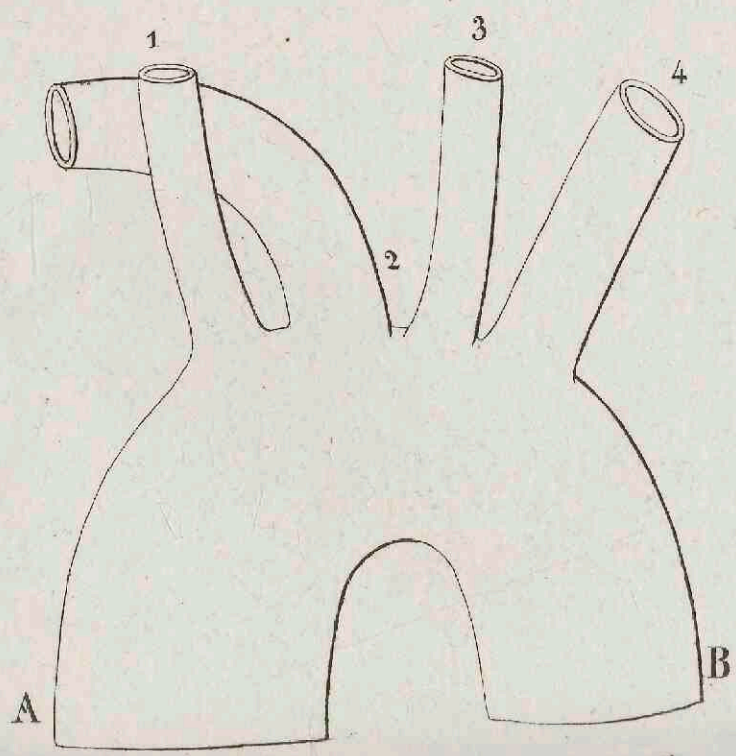

Fig. 6.

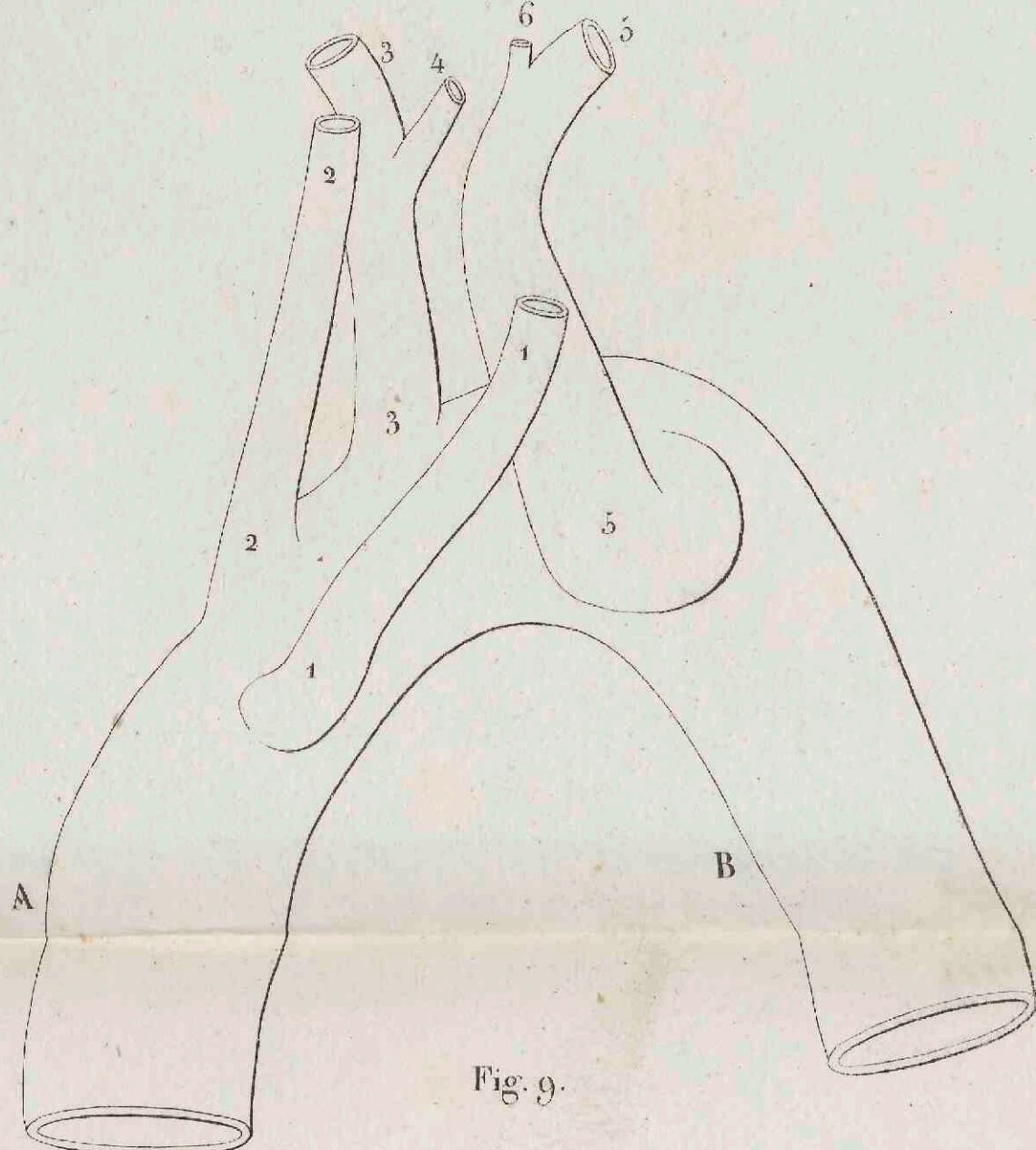

Fig. 8.

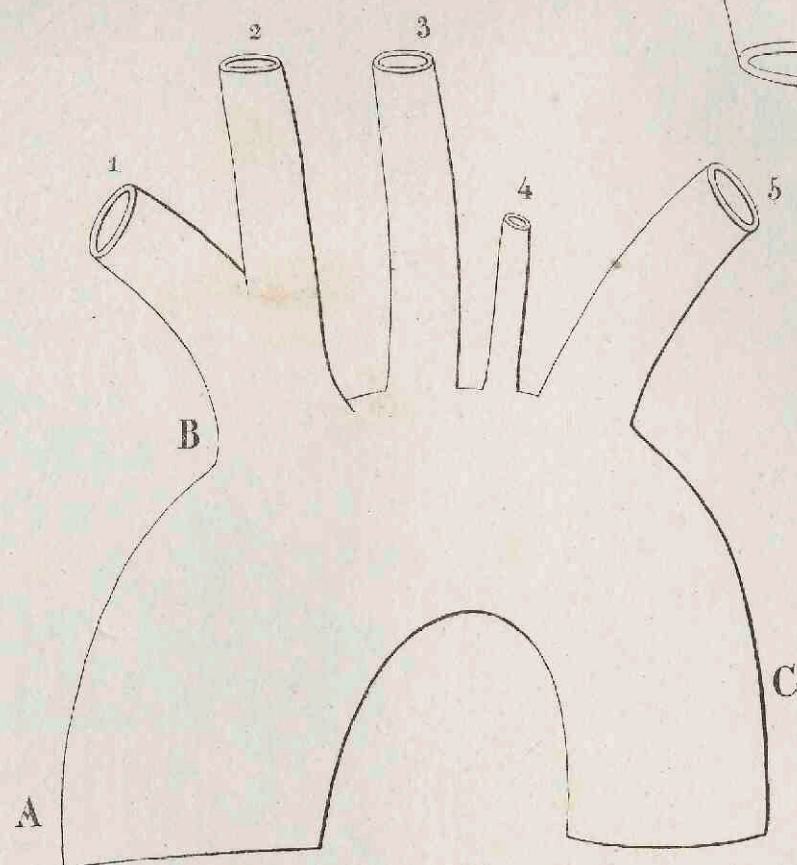

Fig. 7.

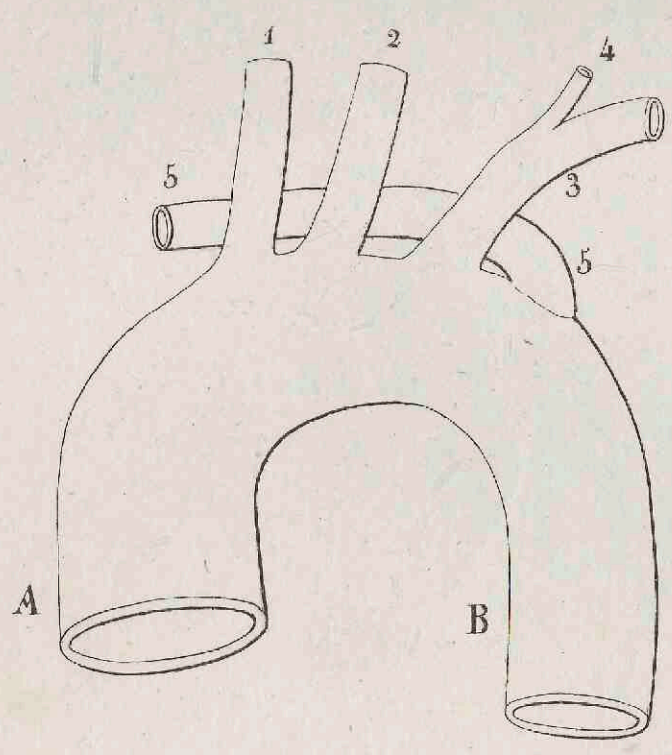

Fig. 9.

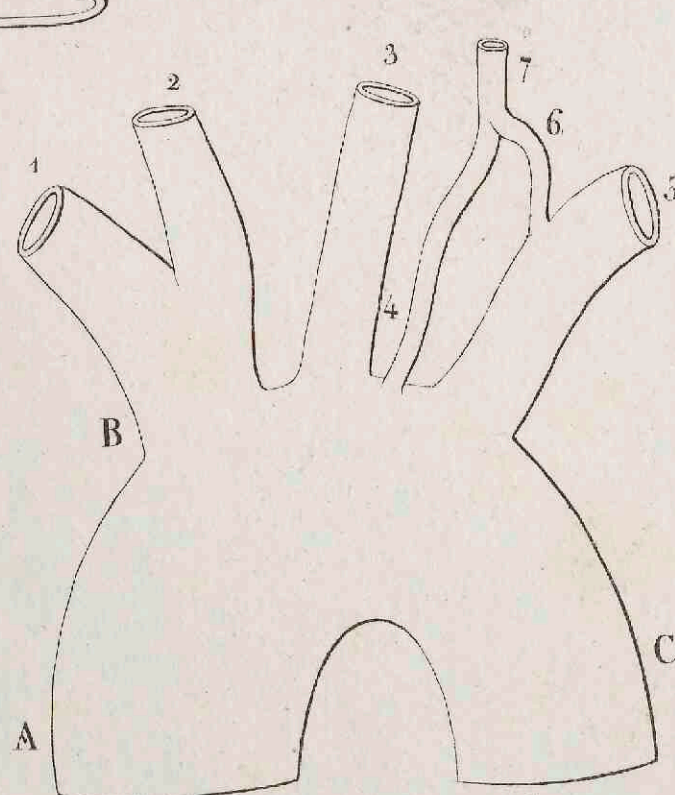

Fig. 10.

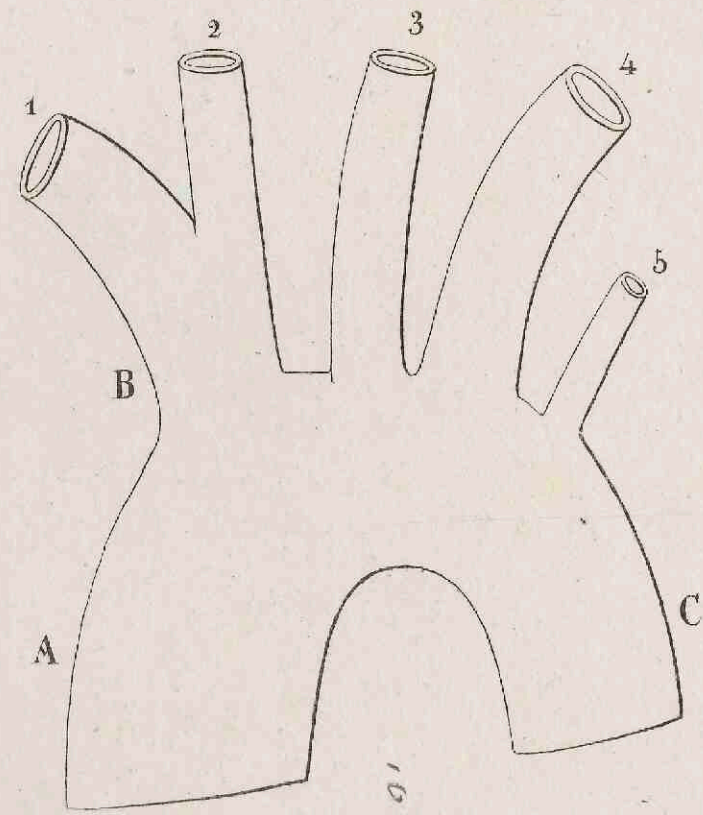

Fig. 11.

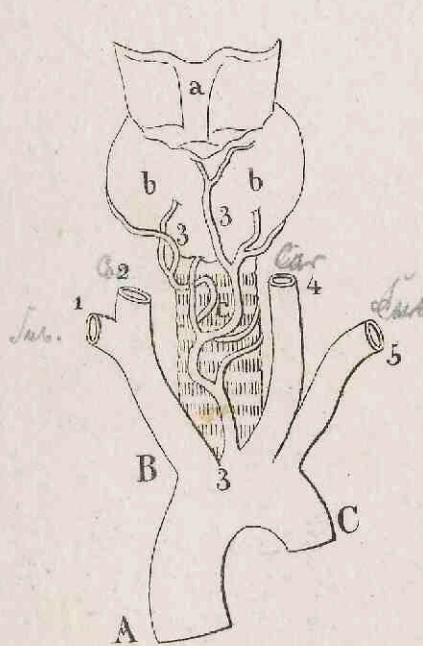

Fig. 12.





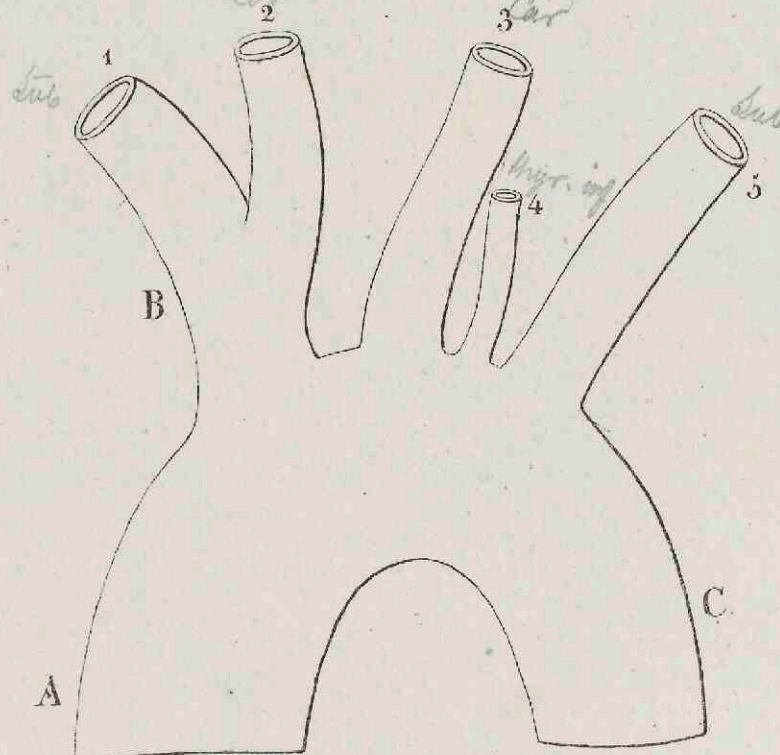

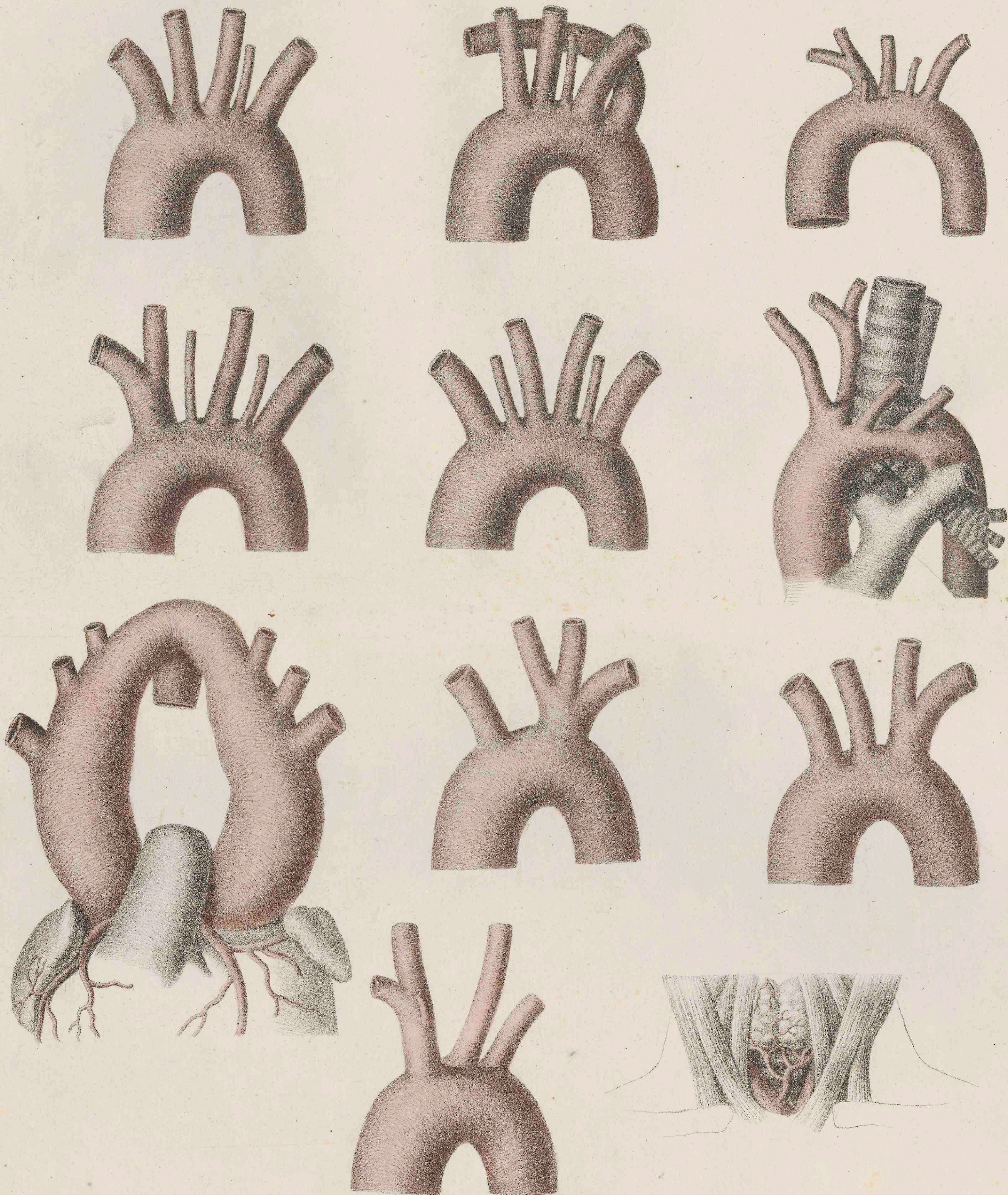

FRIDERICI TIEDEMANN TABULAE ARTERIARUM.

Tab.IV.

Fig. 1.

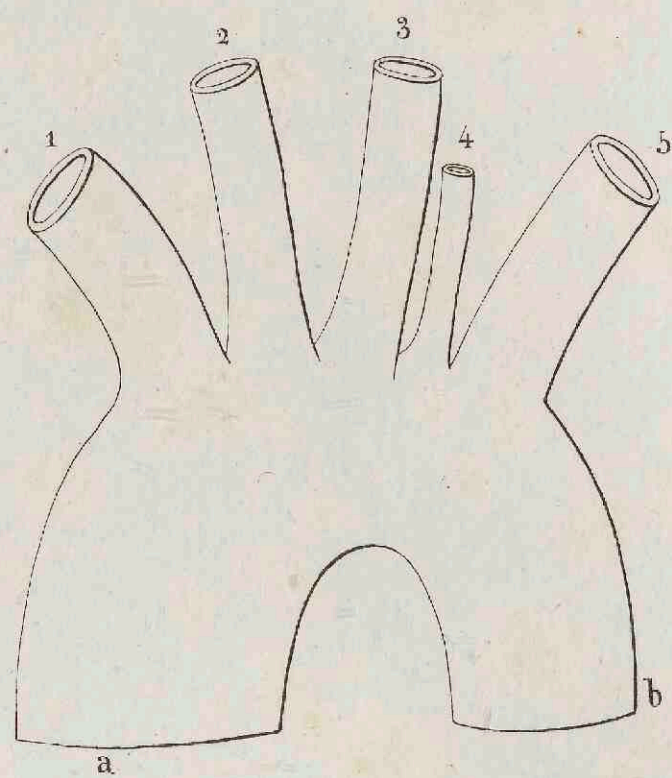

Fig. 2.

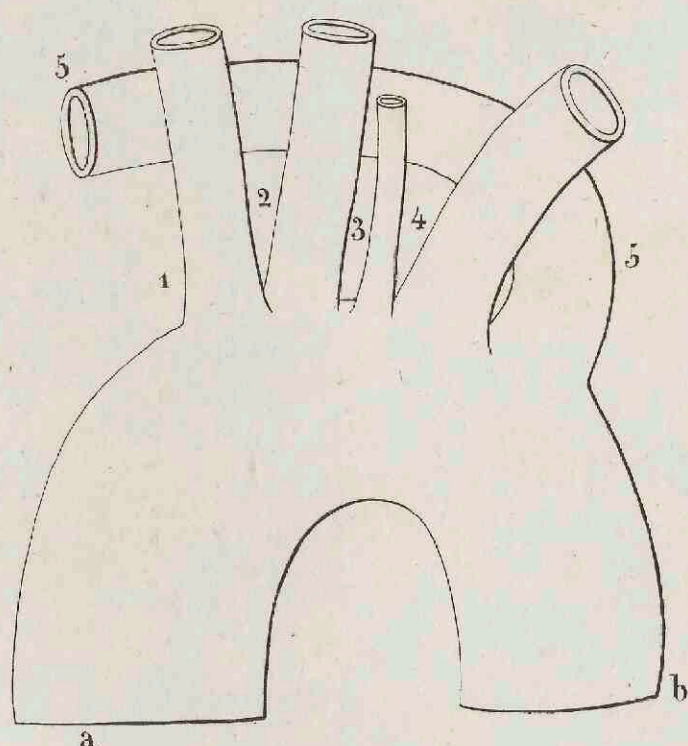

Fig. 3.

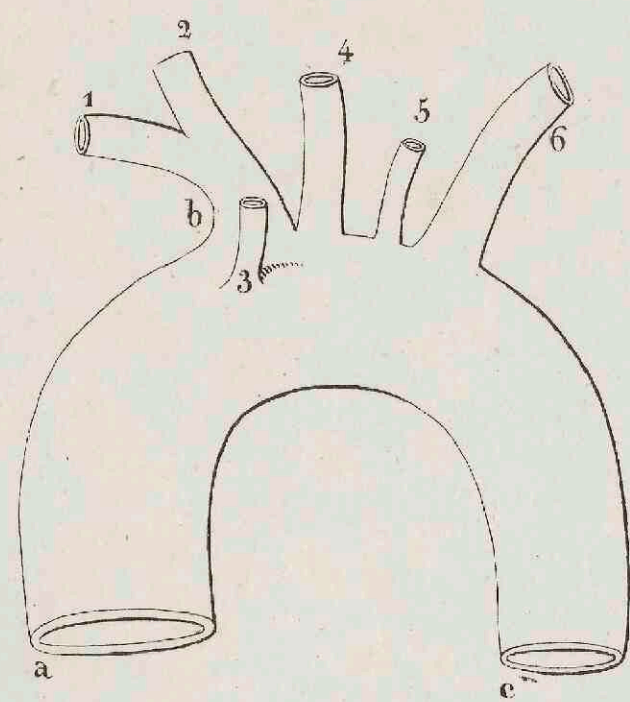

Fig. 4.

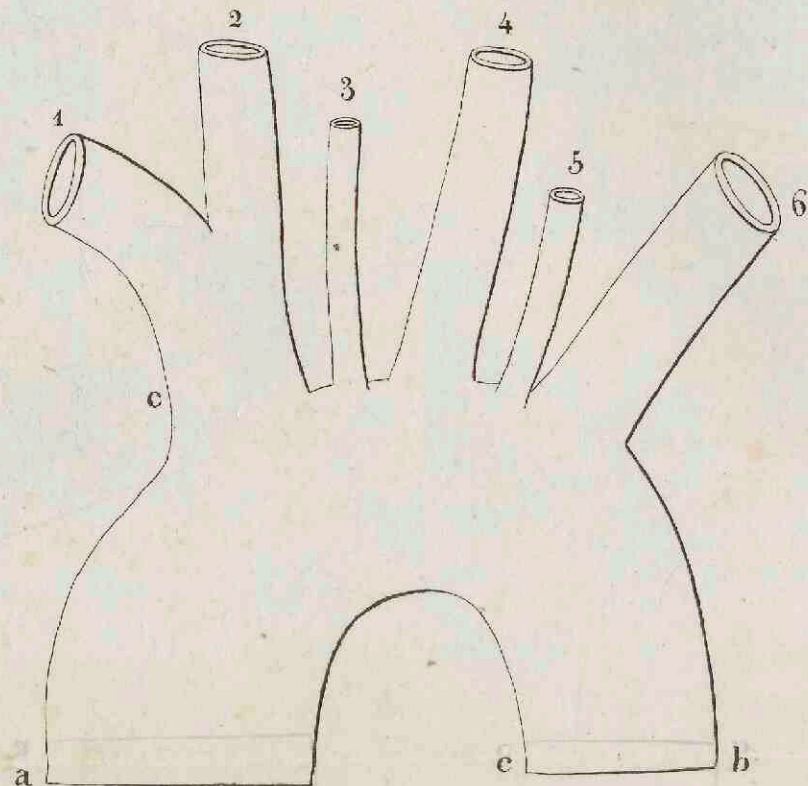

Fig. 5.

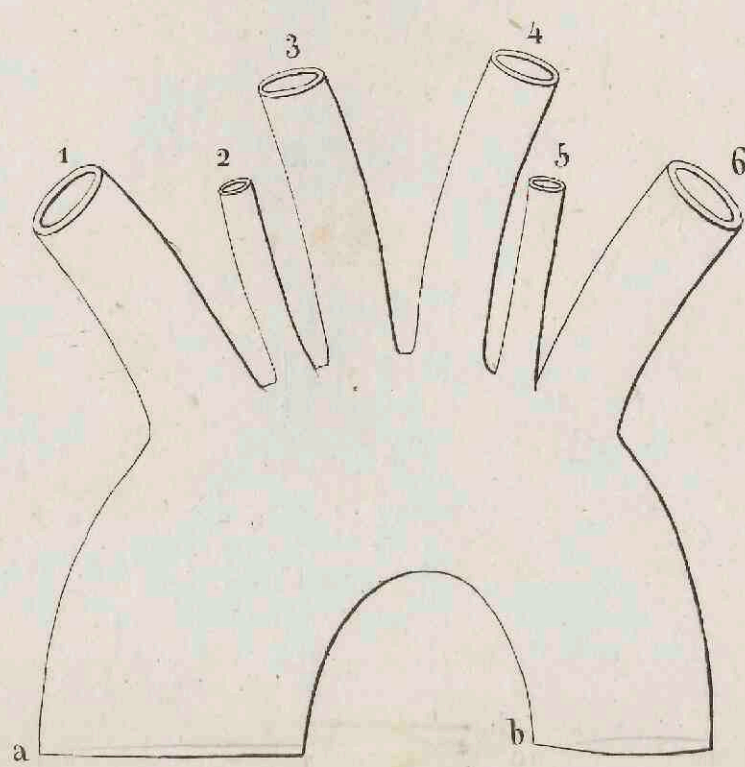

Fig. 6.

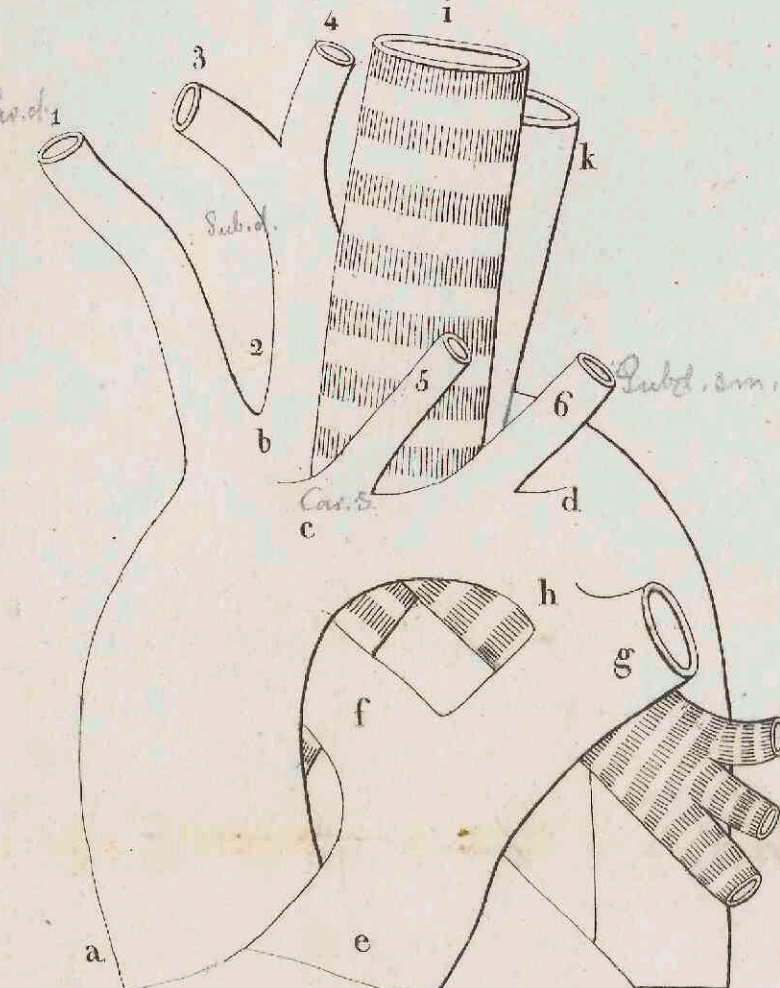

Fig. 7.

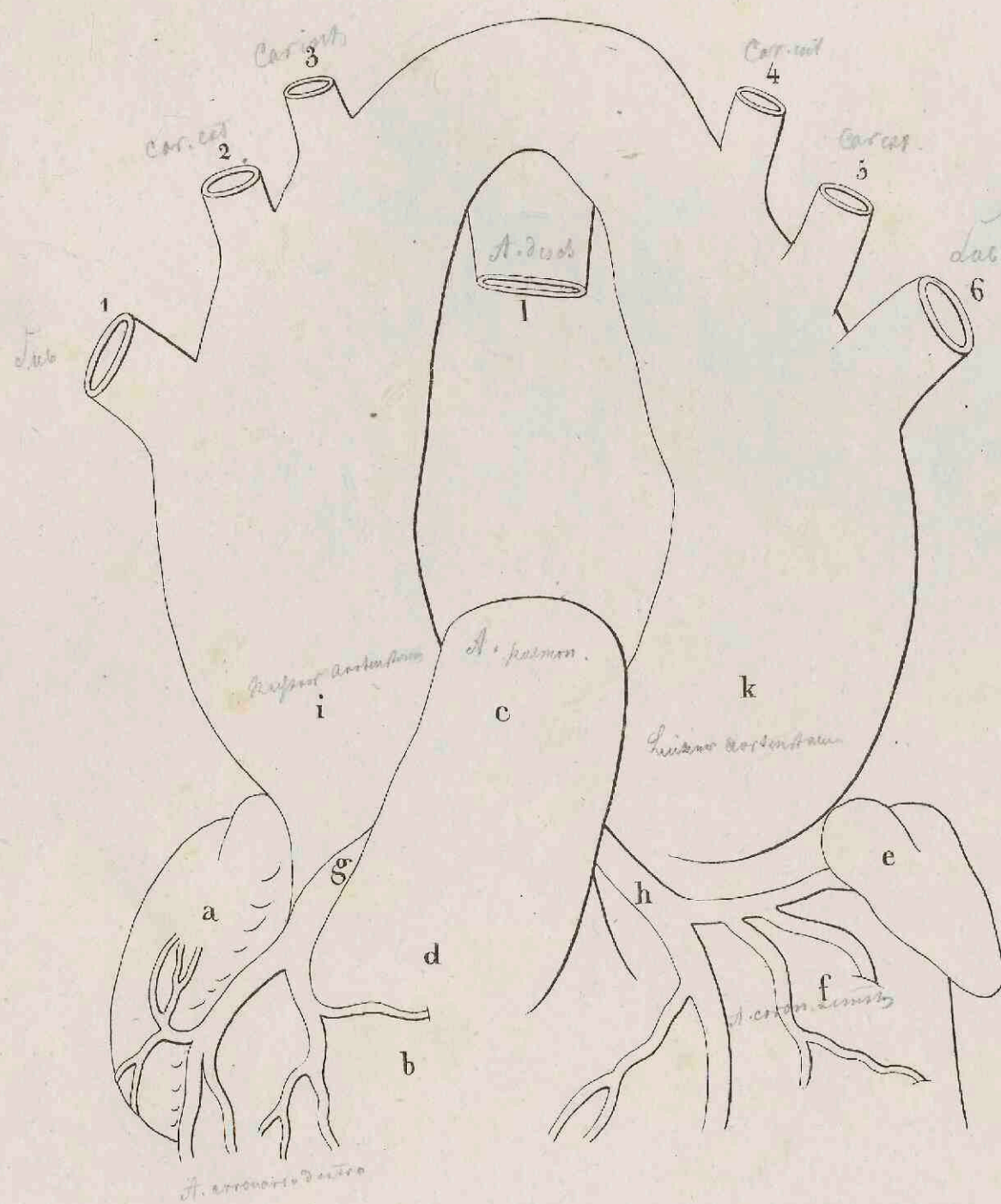

Fig. 8.

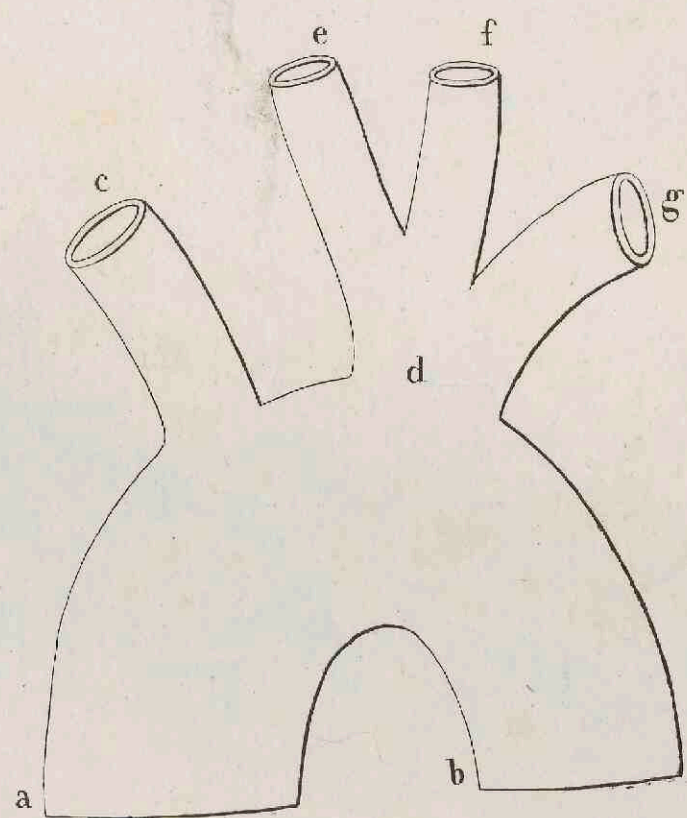

Fig. 9.

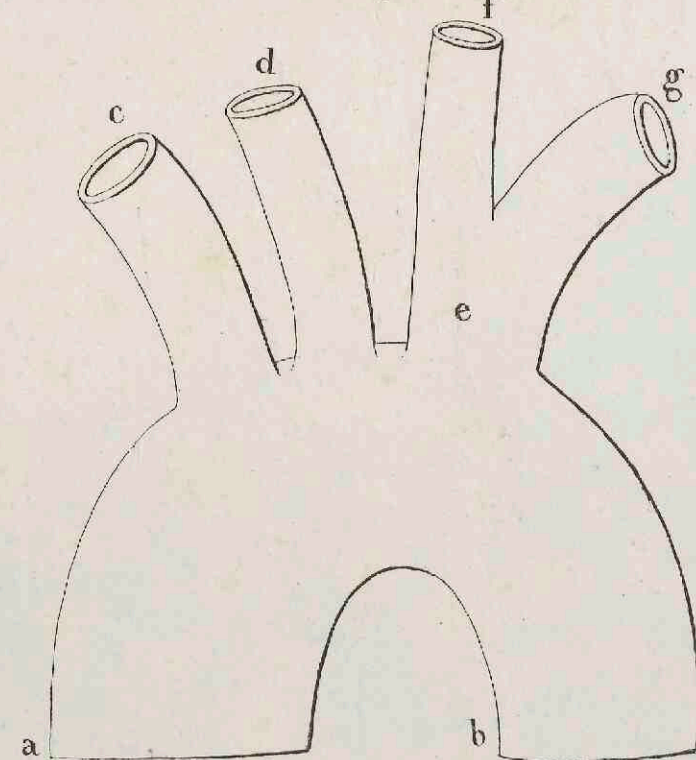

Fig. 10.

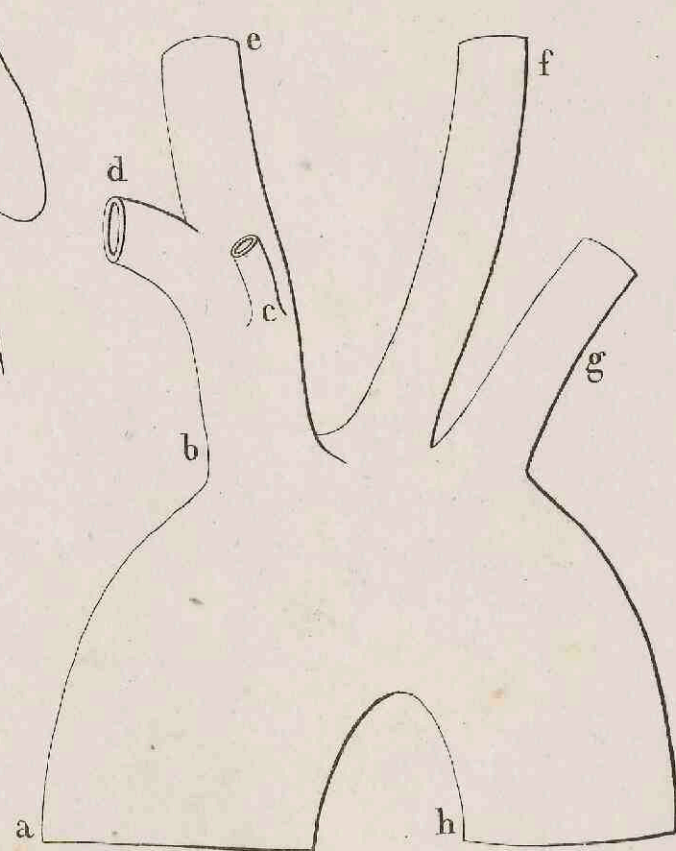

Fig. 11.





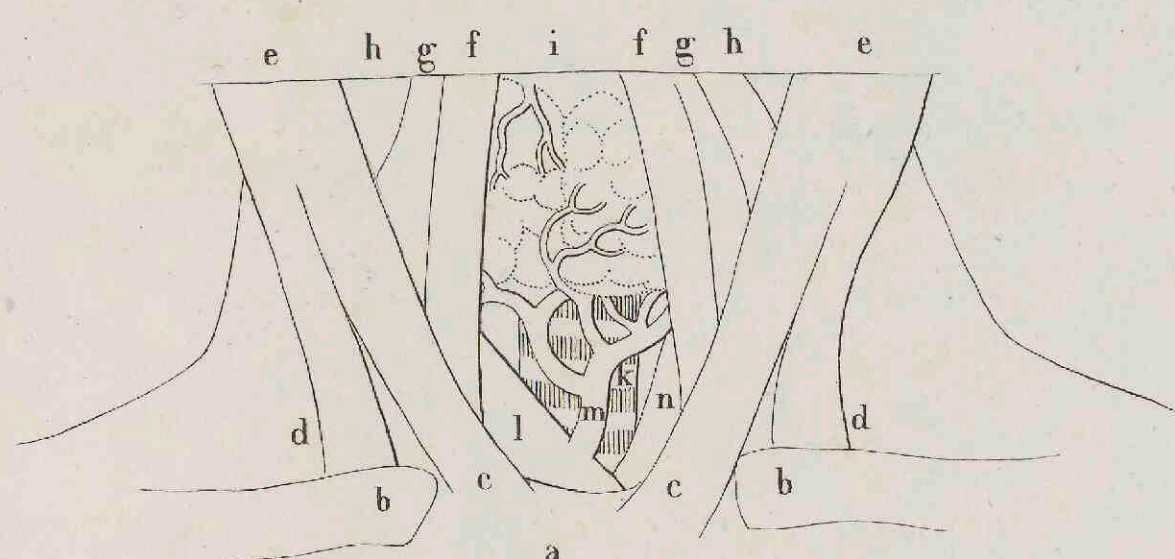

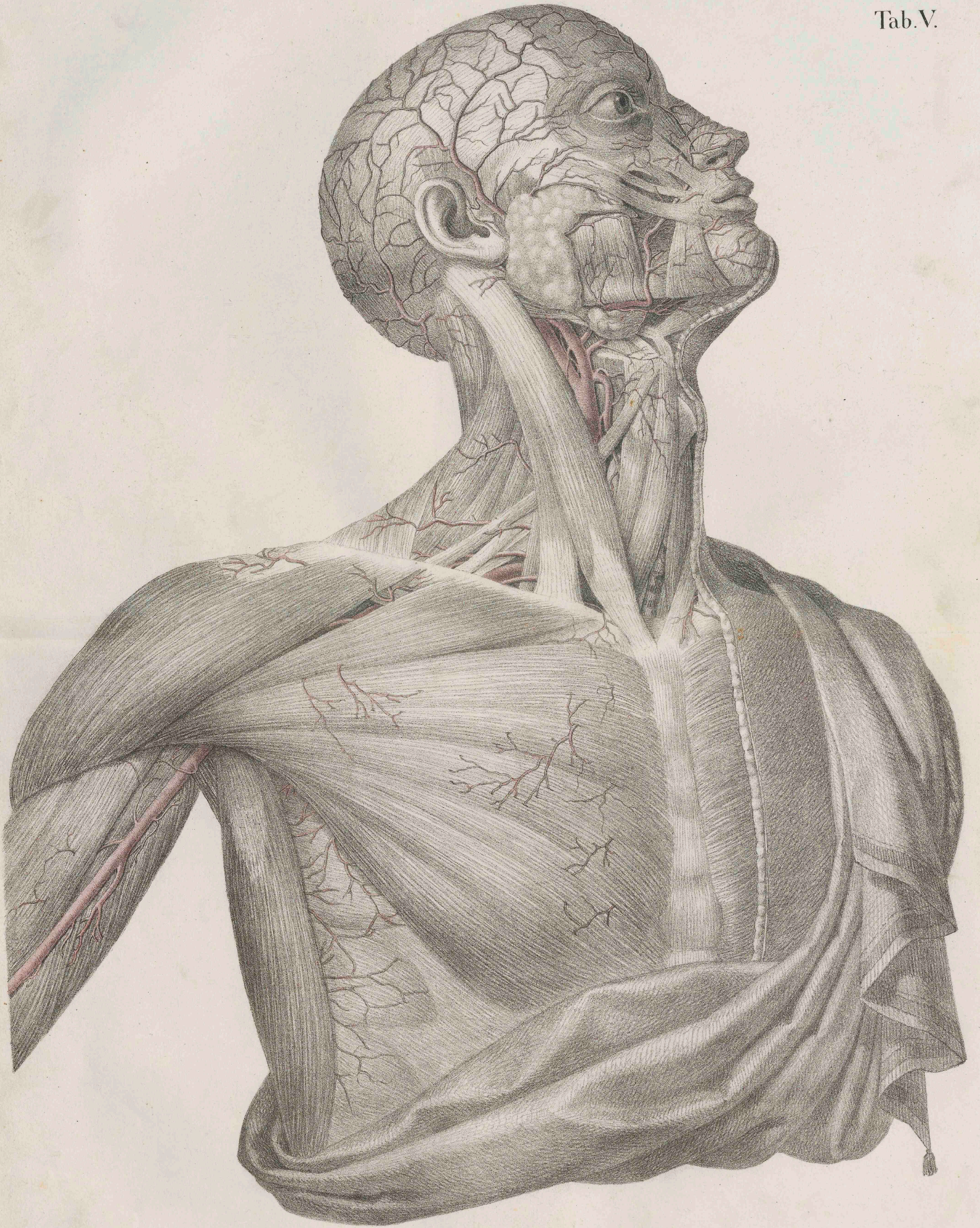

FRIDERICI TIEDEMANN TABULAE ARTERIARUM.

Ex officina lithogr. C.F. Mulleriana.

Tab.V.



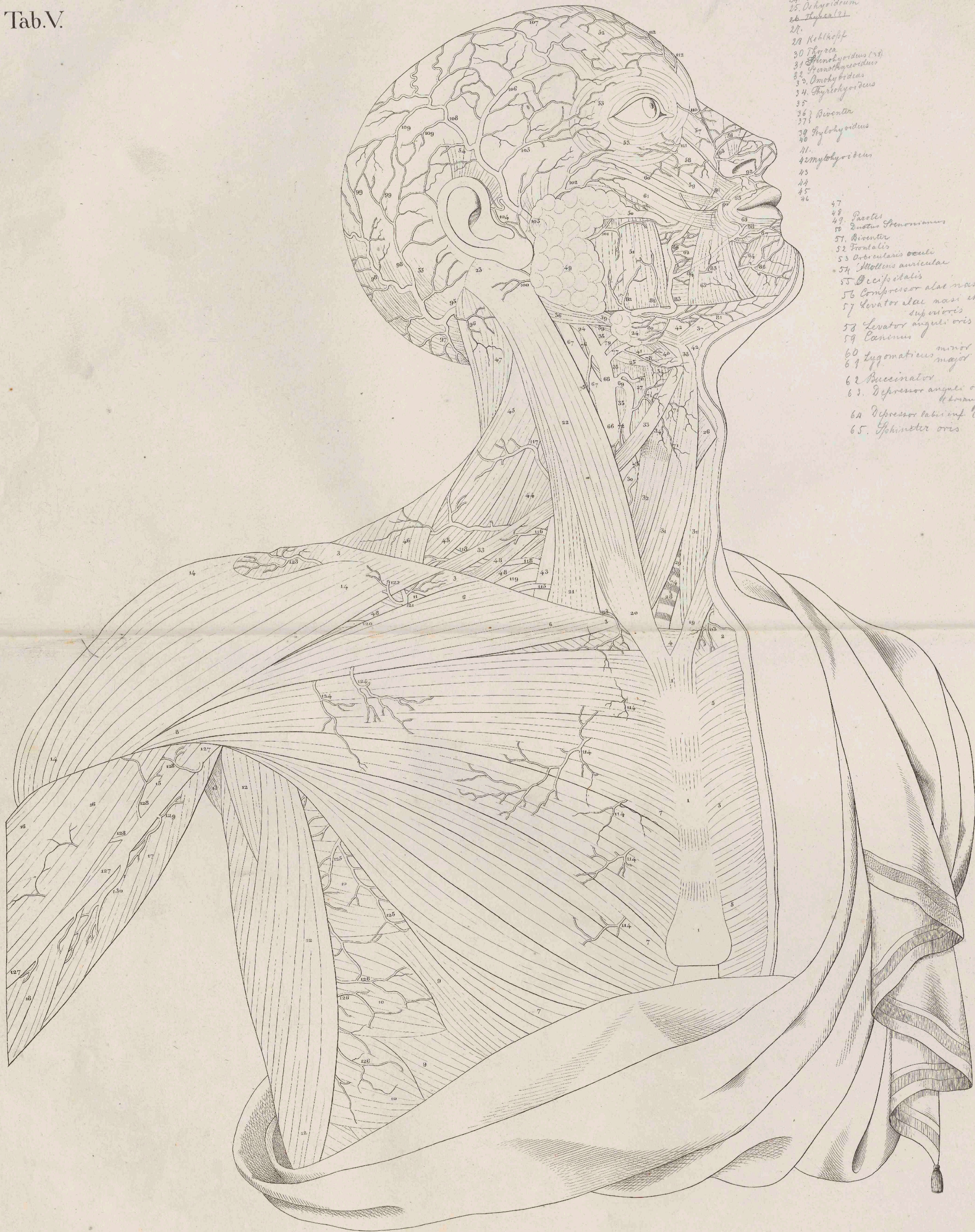

22. Sternocleidomastoideus
 23. Sternoideus
 24. Gl. submandibularis
 25. Thyroideum
 26. Thyroideum
 27.
 28. Kehlhaupf
 29. Thyroideum
 30. Sternocleidomastoideus (r.)
 31. Sternocleidomastoideus
 32. Sternocleidomastoideus
 33. Sternocleidomastoideus
 34. Sternocleidomastoideus
 35.
 36. Sternocleidomastoideus
 37.
 38. Sternocleidomastoideus
 39.
 40.
 41.
 42. Sternocleidomastoideus
 43.
 44.
 45.
 46.

47.
 48. Parotis
 49. Ductus Stenonius
 50.
 51. Sternocleidomastoideus
 52. Sternocleidomastoideus
 53. Sternocleidomastoideus
 54. Sternocleidomastoideus
 55. Sternocleidomastoideus
 56. Sternocleidomastoideus
 57. Sternocleidomastoideus
 58. Sternocleidomastoideus
 59. Sternocleidomastoideus
 60. Sternocleidomastoideus
 61. Sternocleidomastoideus
 62. Sternocleidomastoideus
 63. Sternocleidomastoideus
 64. Sternocleidomastoideus
 65. Sternocleidomastoideus



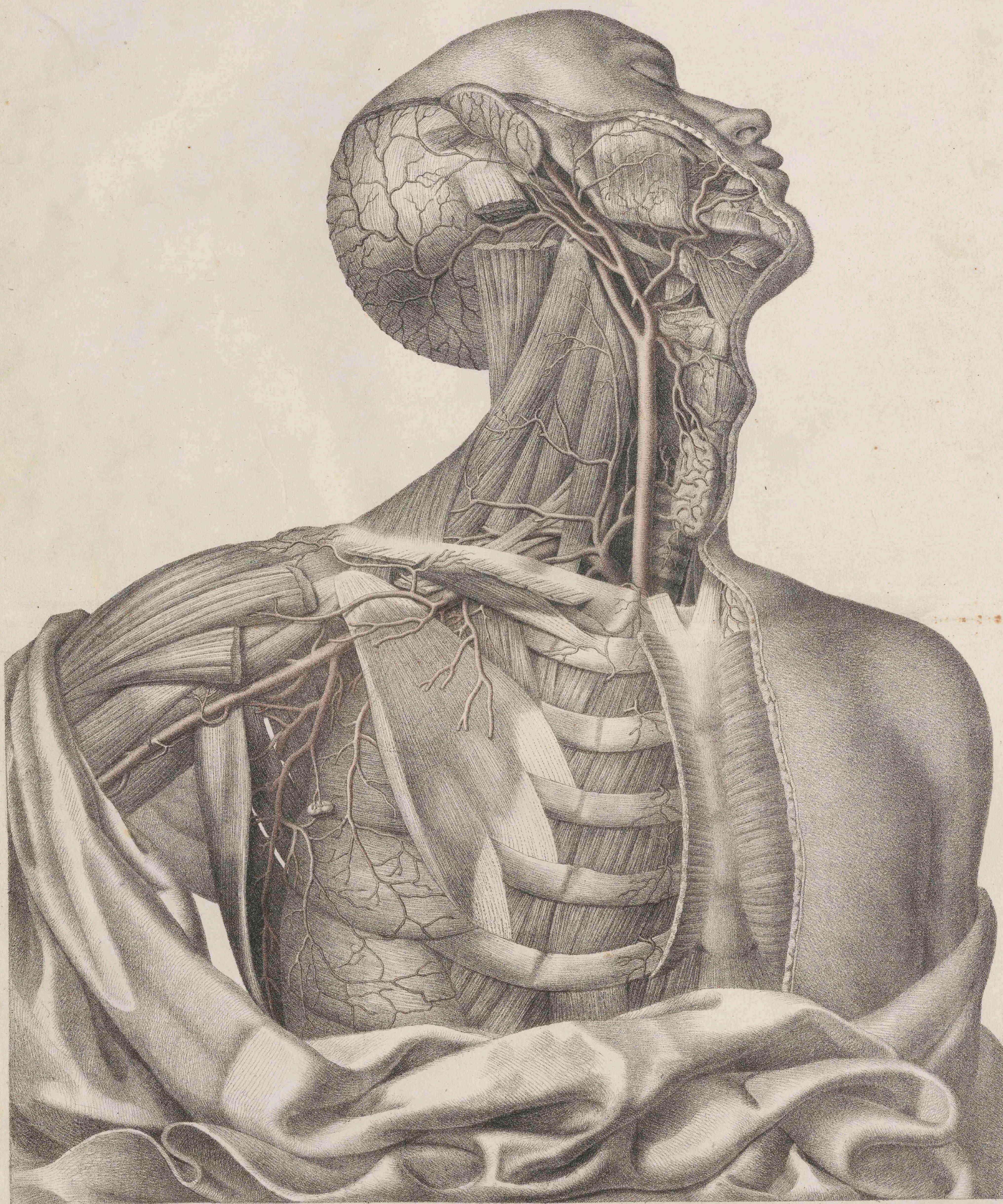

FRIDERICI TIEDEMANN TABULAE ARTERIARUM.

Tab.VI.





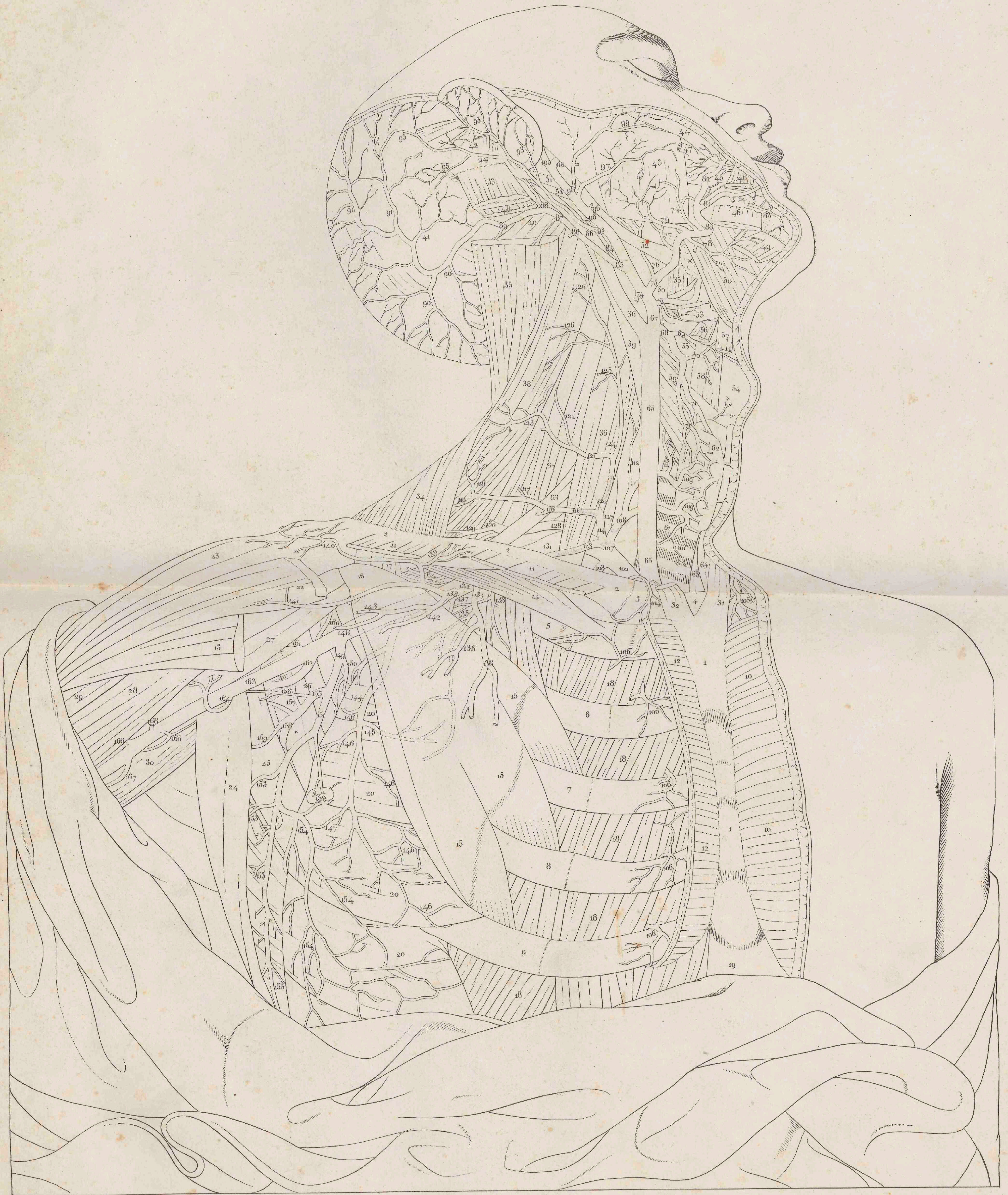

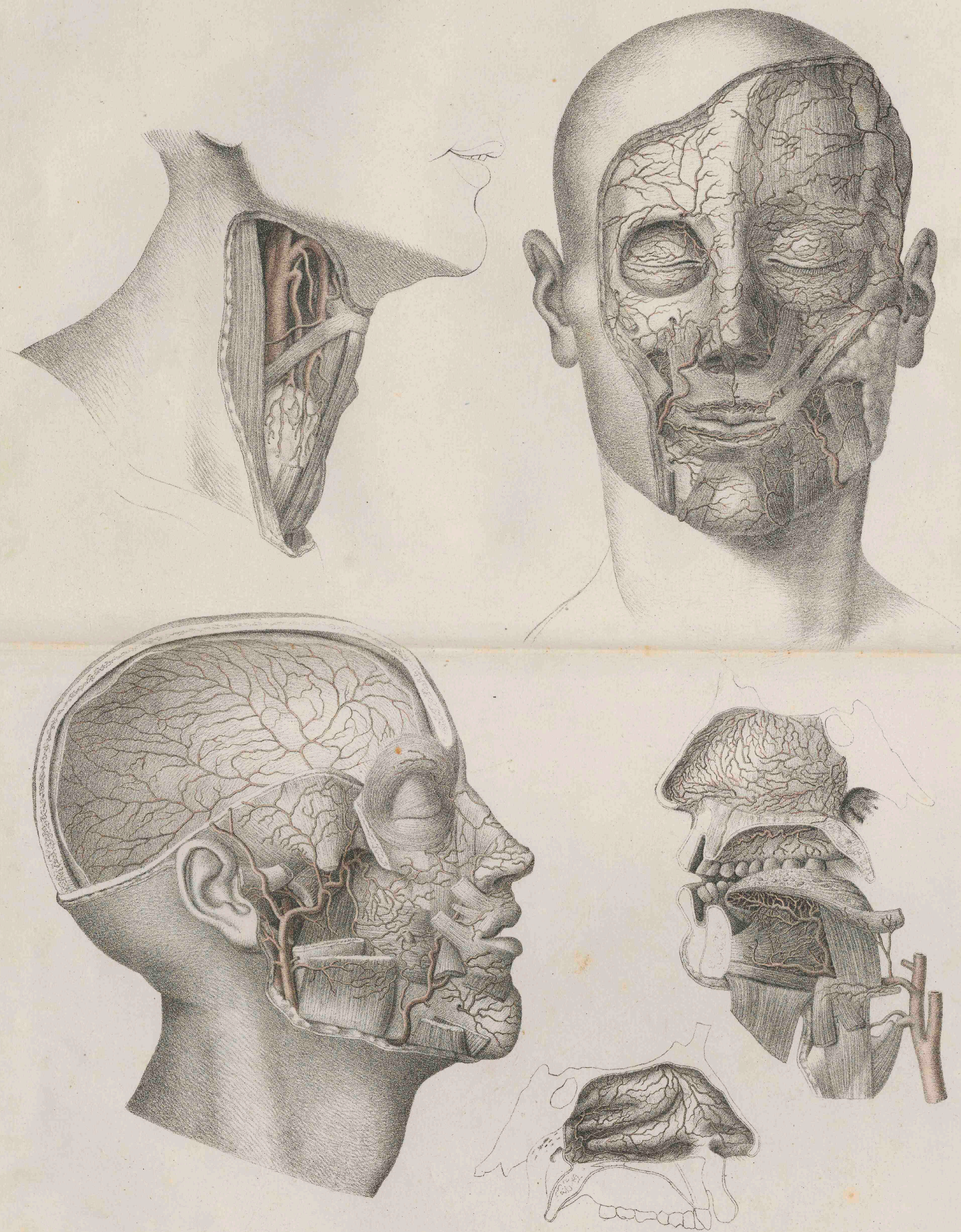

FRIDERICI TIEDEMANN TABULAE ARTERIARUM.

J. Roux ad naturam del.

Exc. officina lithogr. C.F. Mulleriana.

Fig. 1.

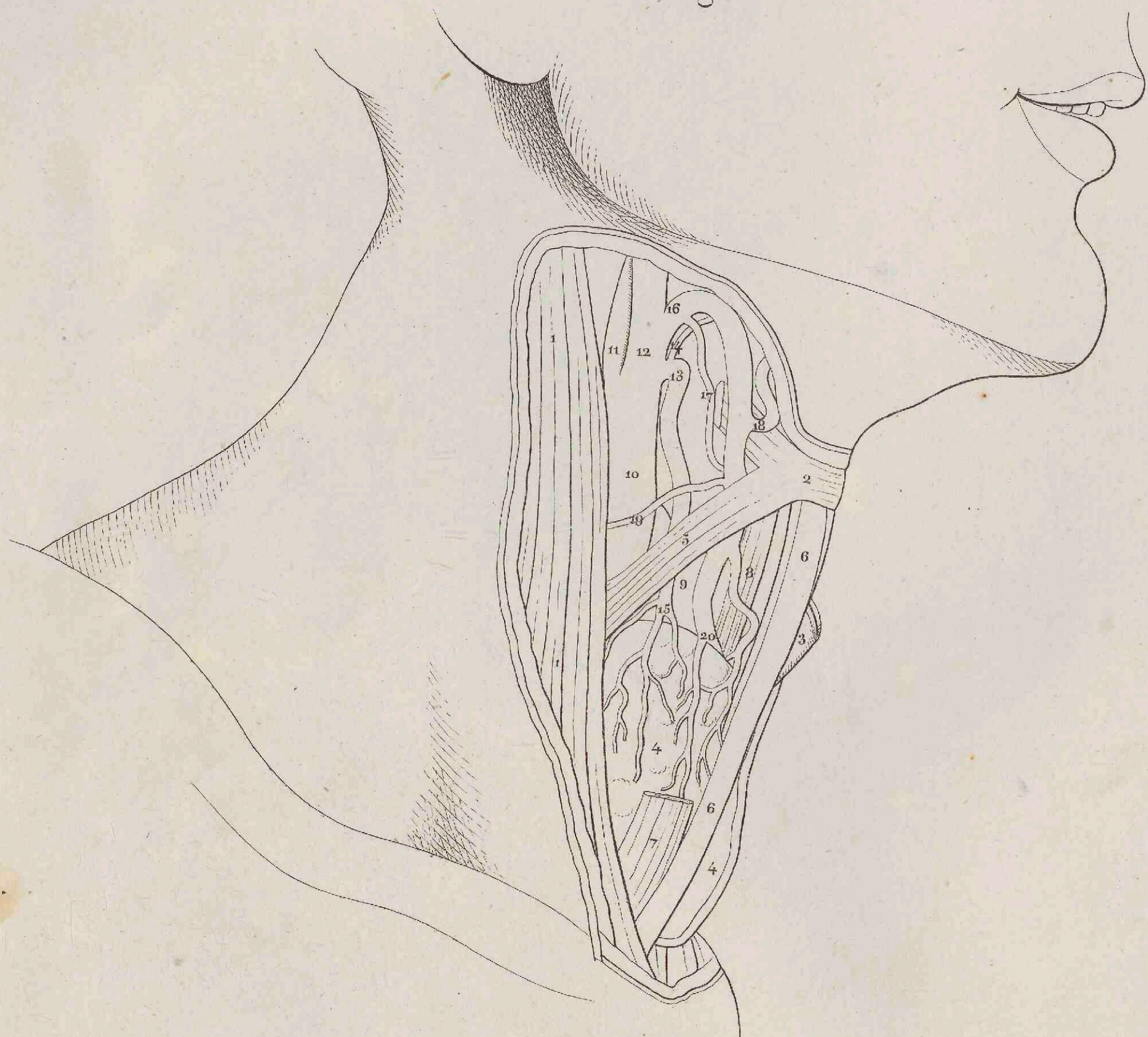

Fig. 2.

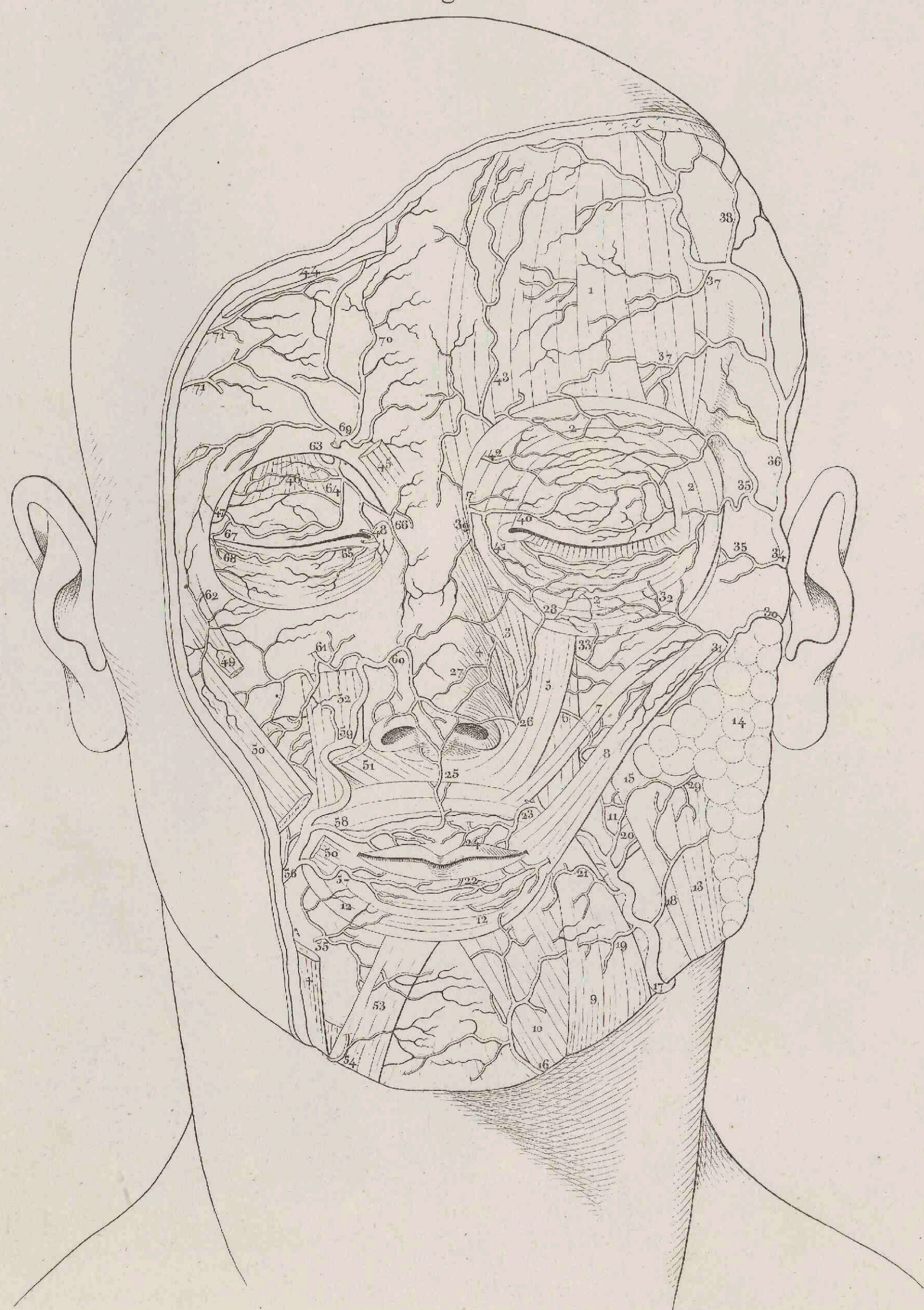

Fig. 3.

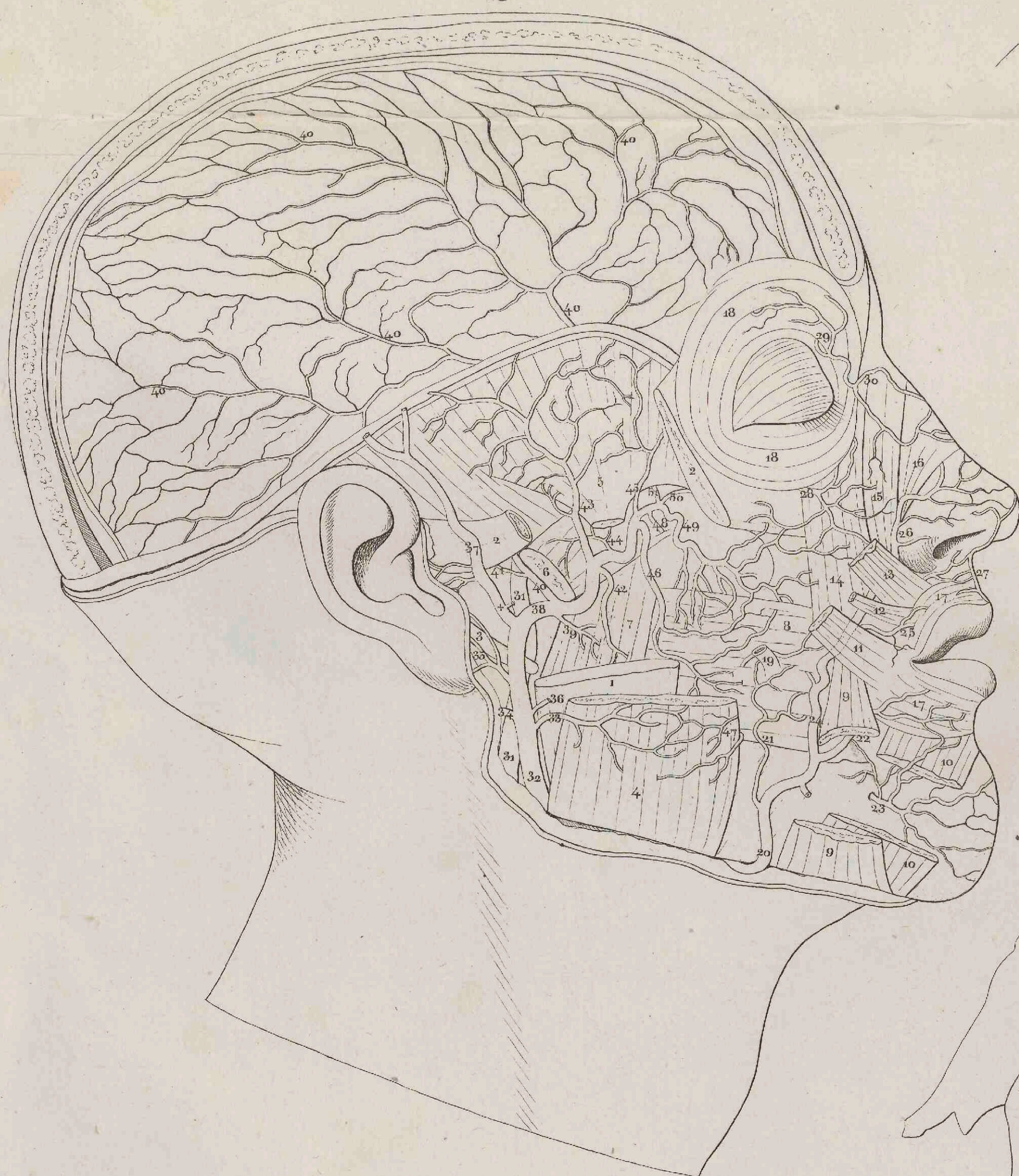

Fig. 4.

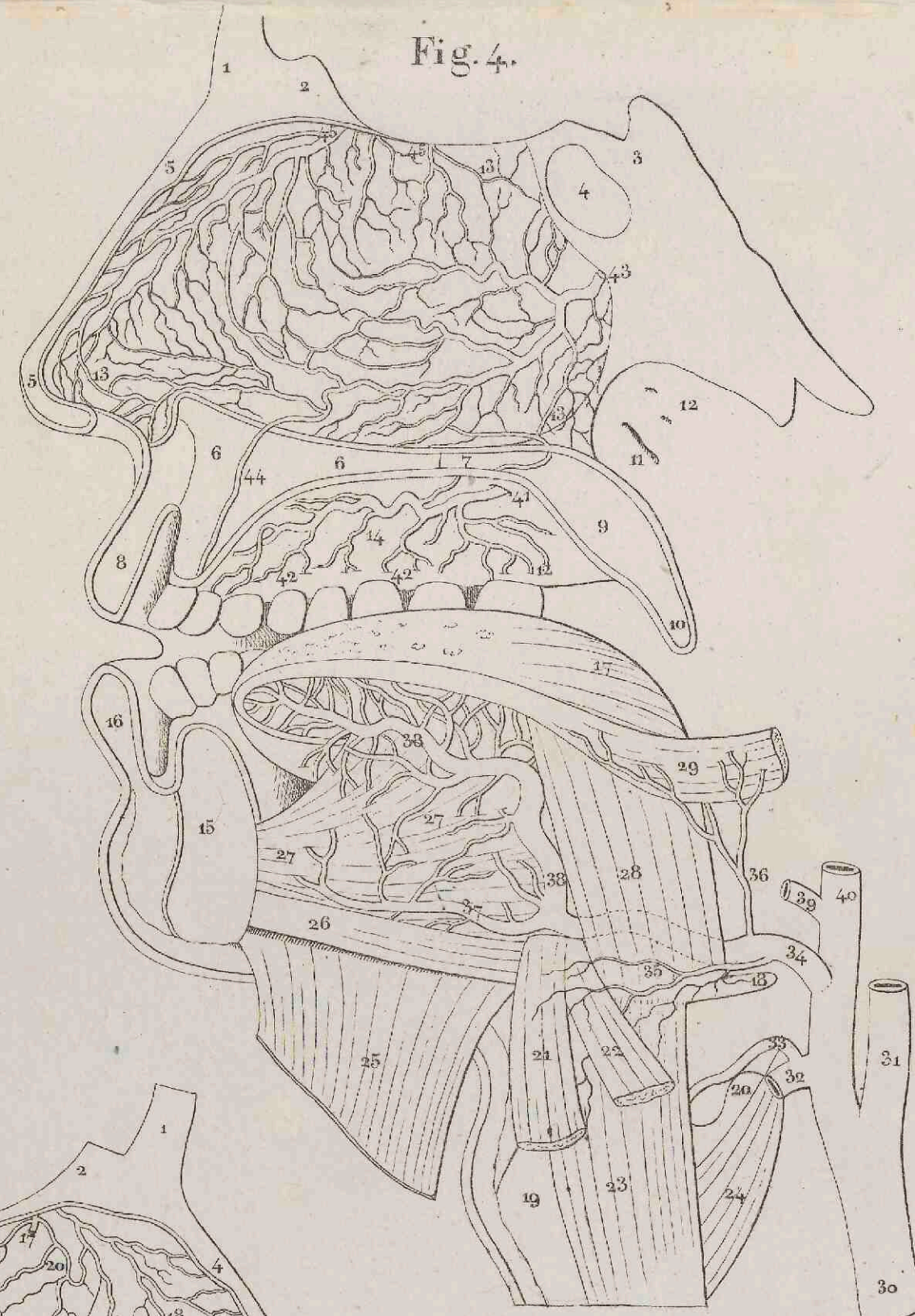

Fig. 5.





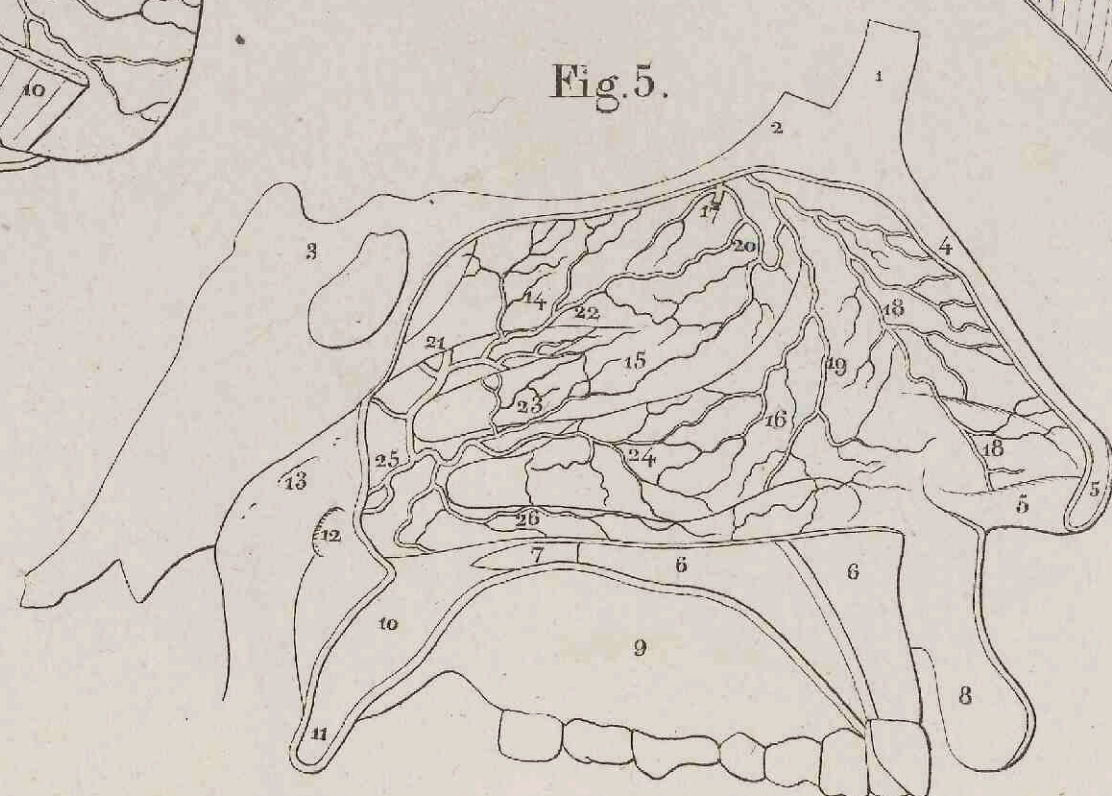

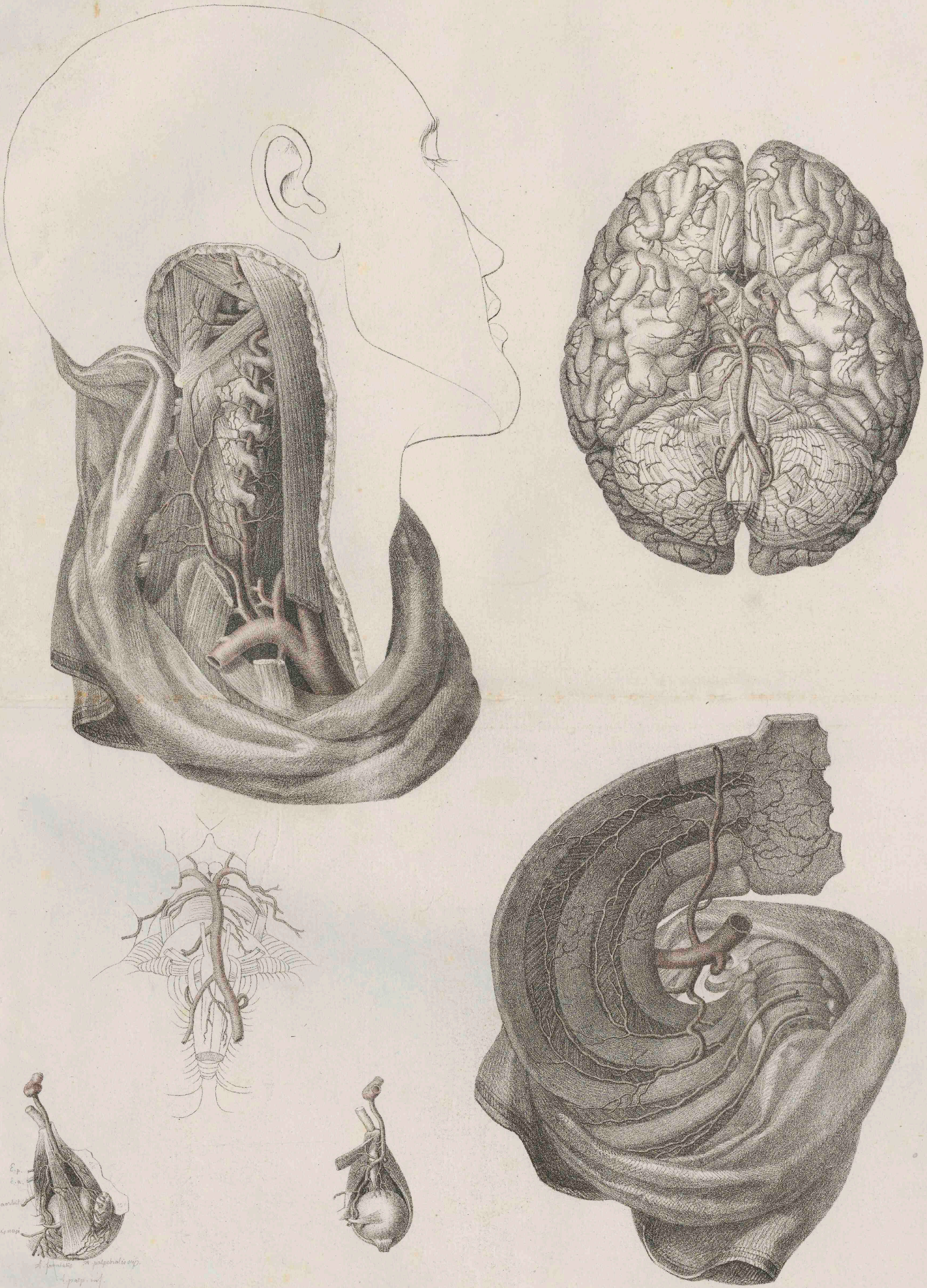

FRIDERICI TIEDEMANN TABULAE ARTERIARUM.

J. Roux ad naturam del.

Ex officina lithogr. C.F. Mülleriana.

Fig. 1.

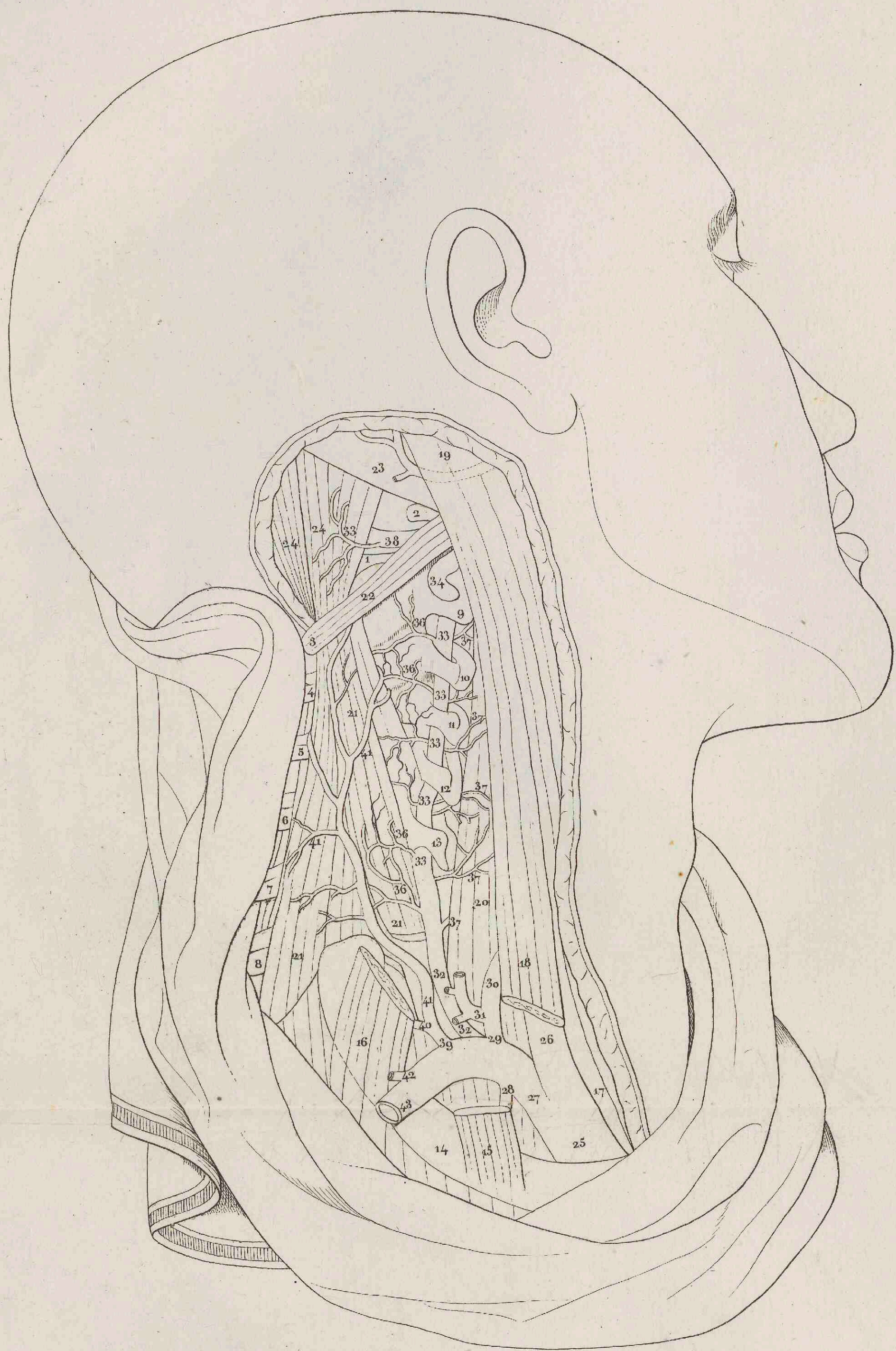

Fig. 2.

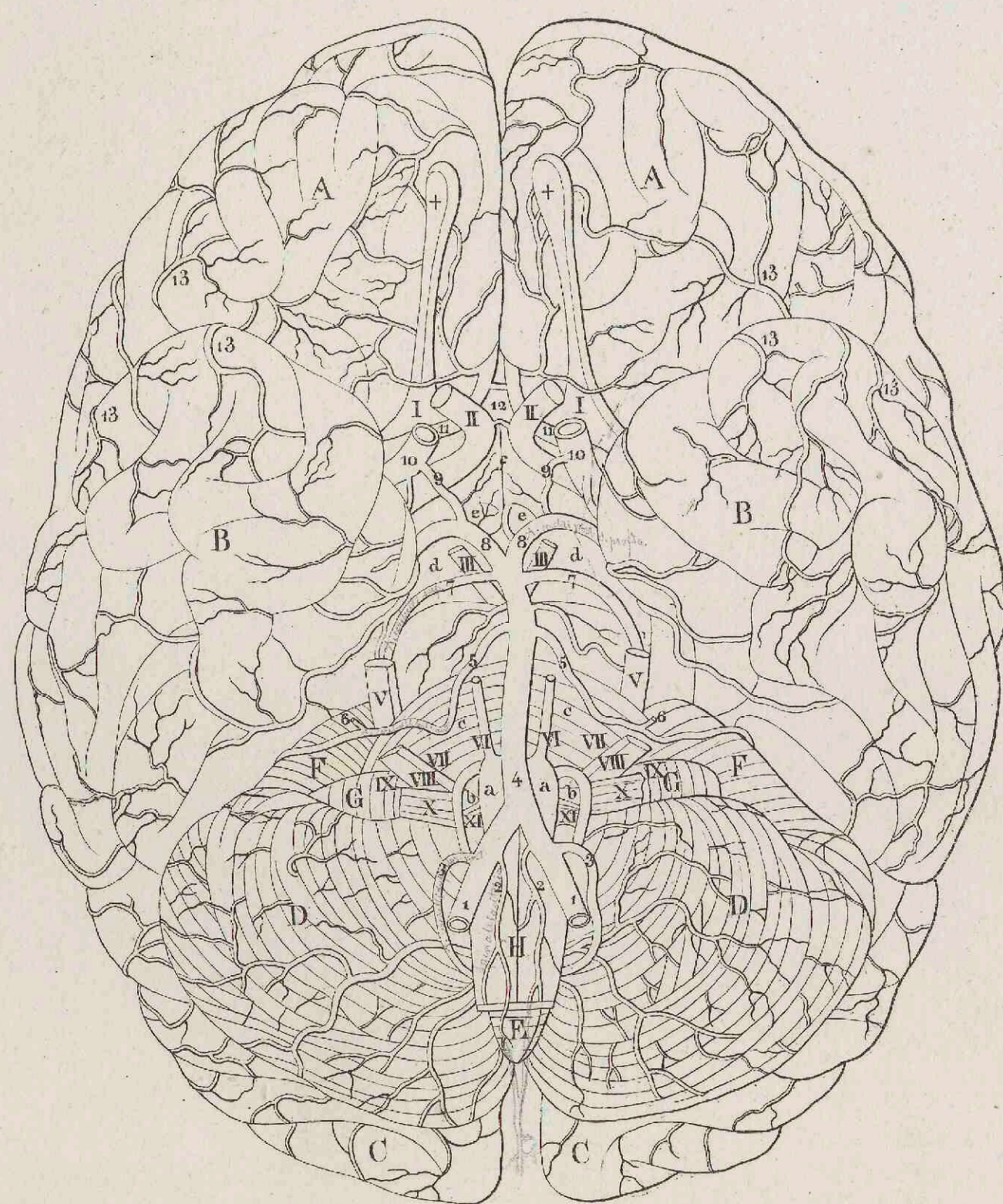

Fig. 6.



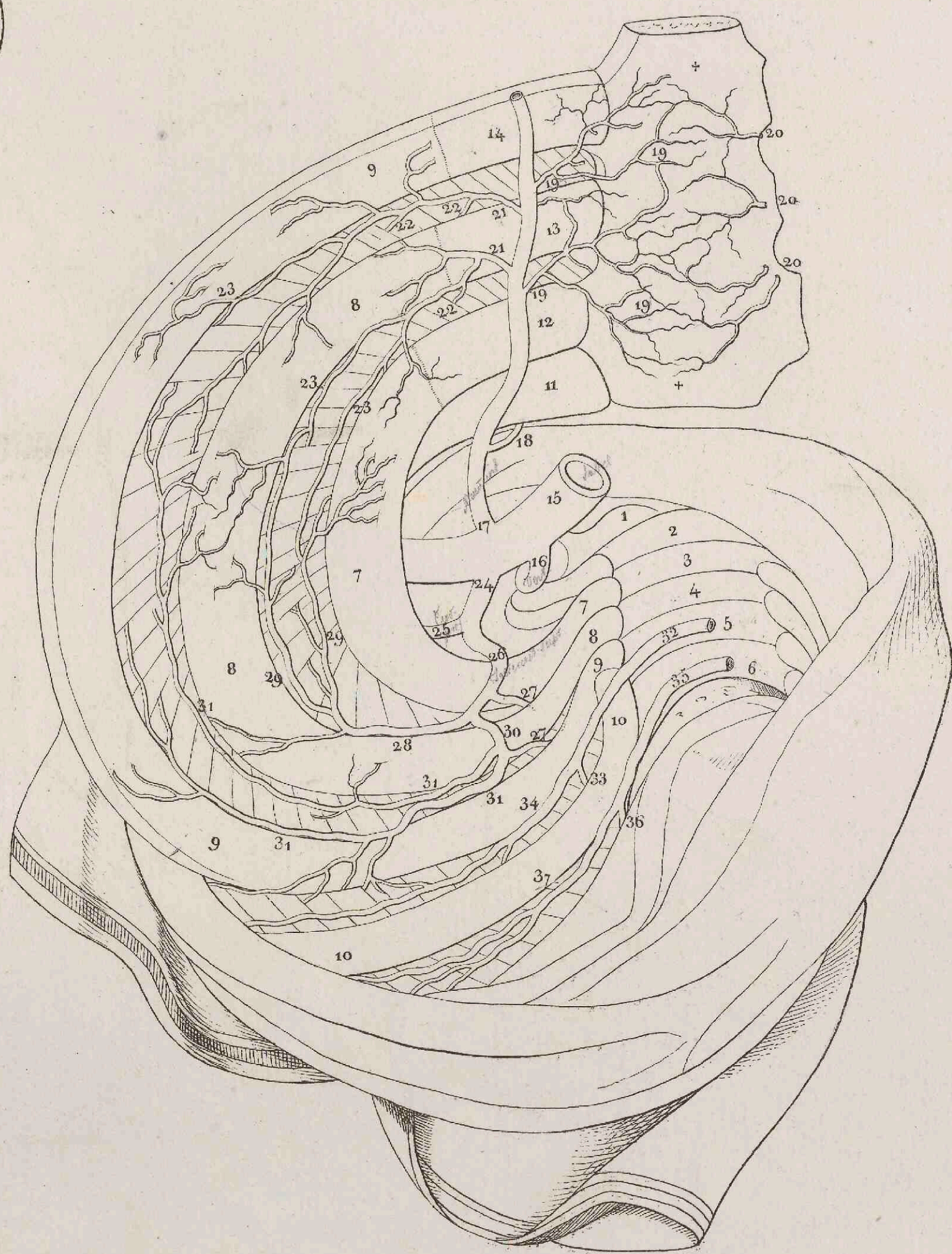

Fig. 3.

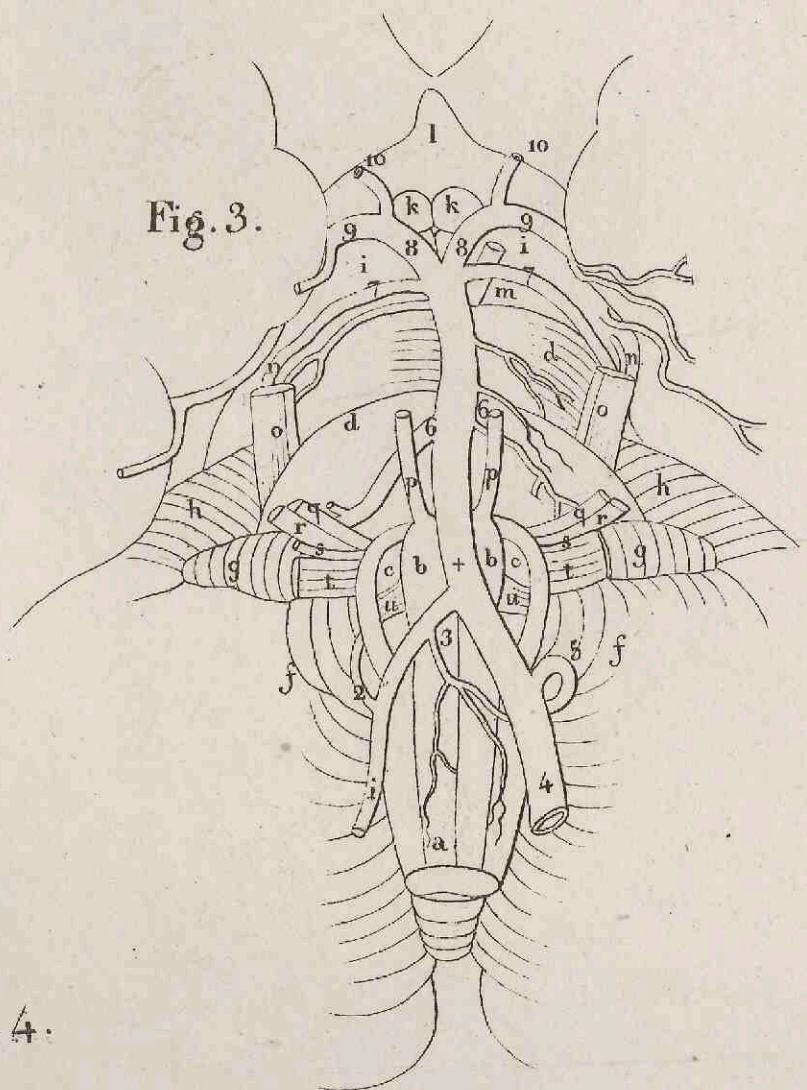

Fig. 5.

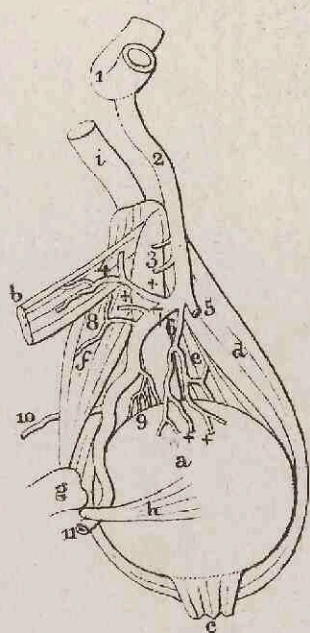

Fig. 4.



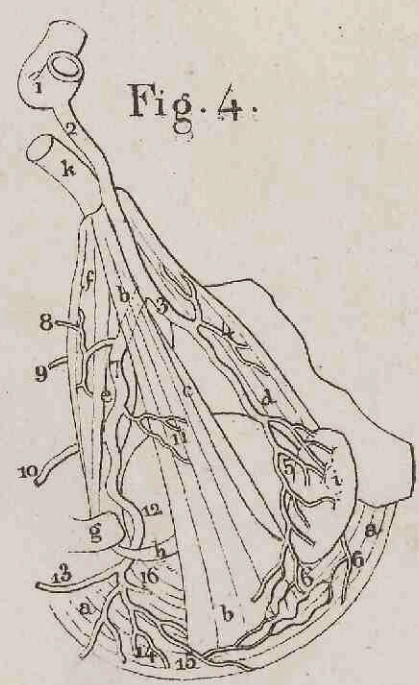

Tab.VIII.

Fig. 1.



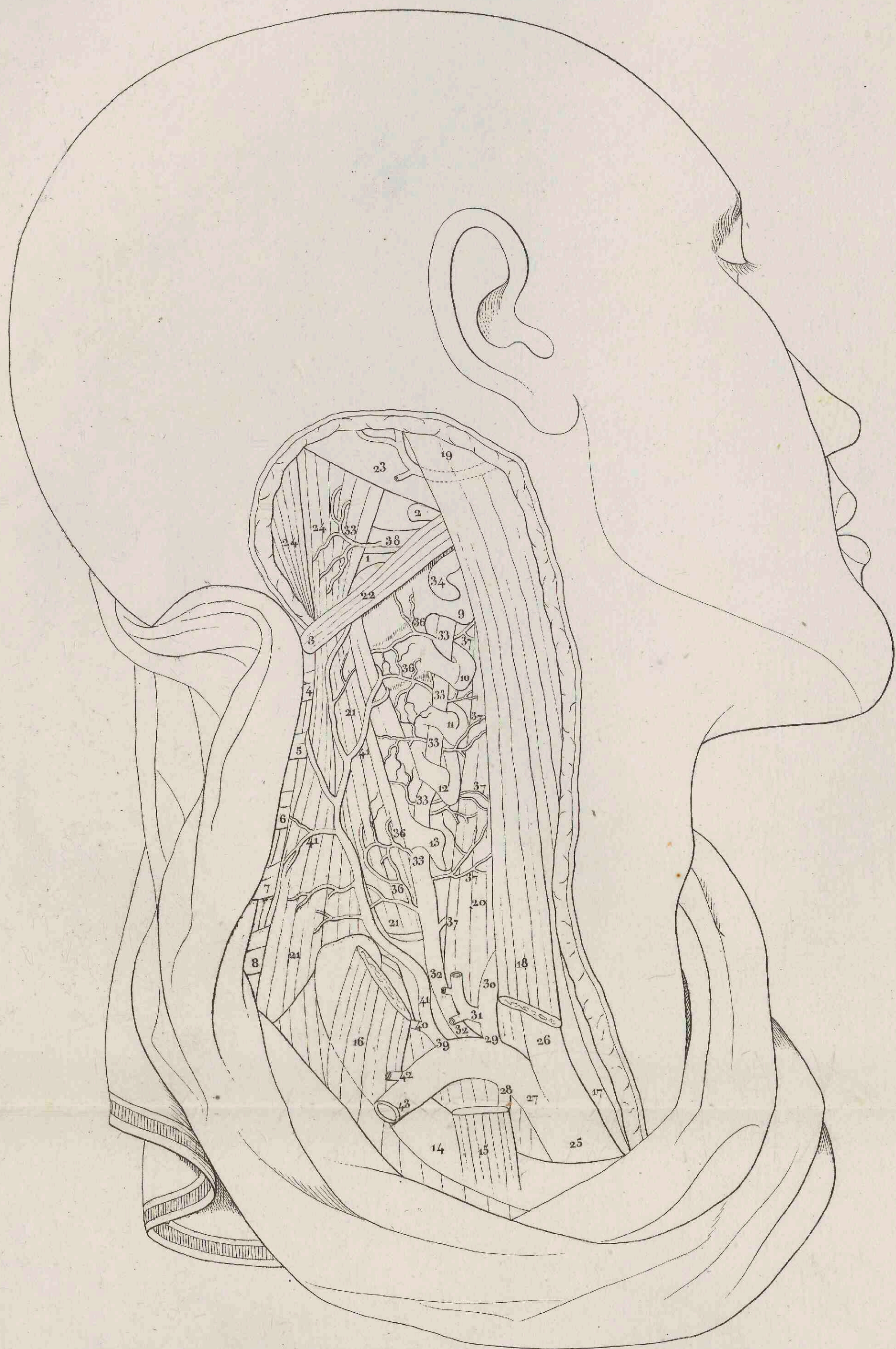

Fig. 2.

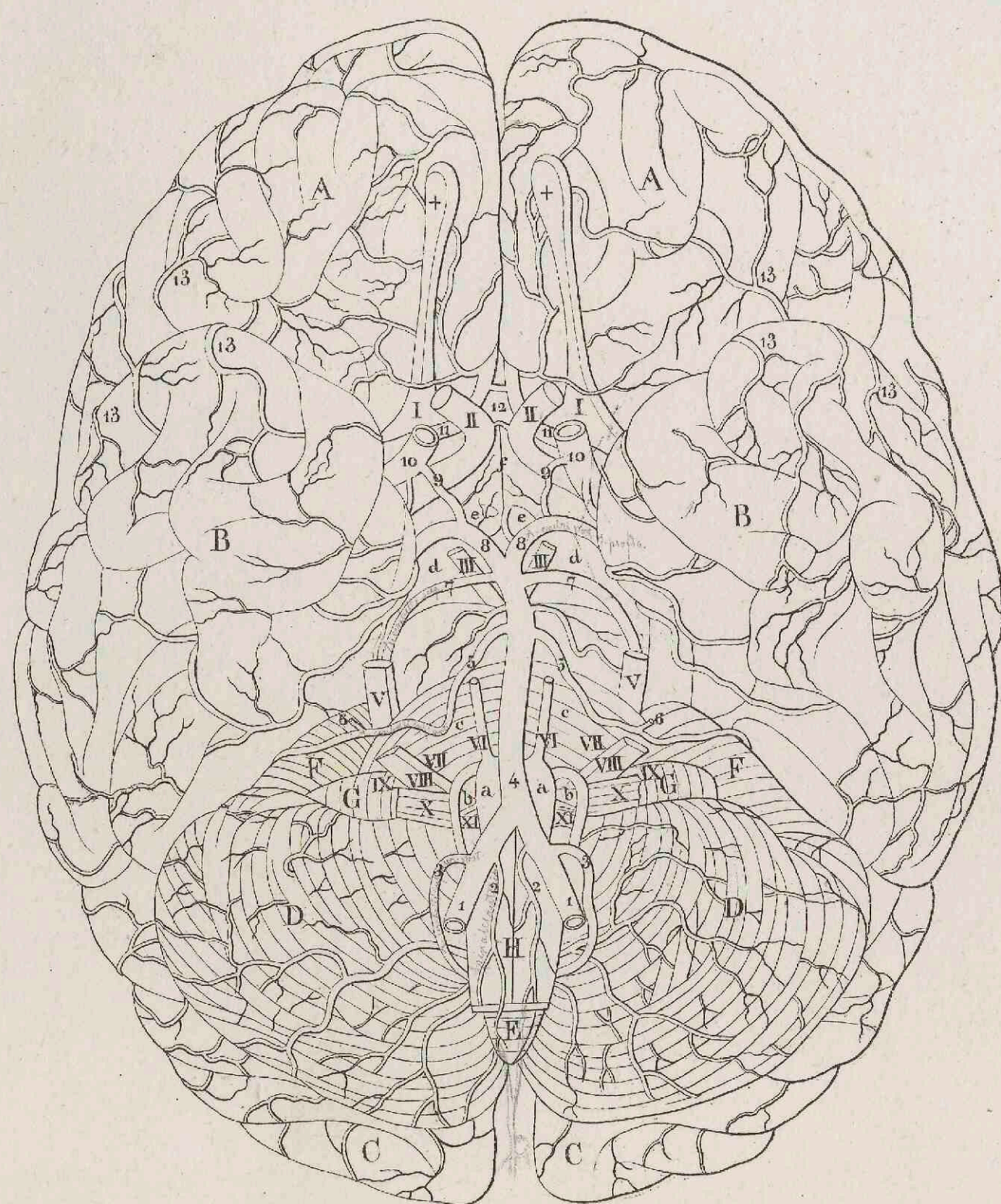

Fig. 6.

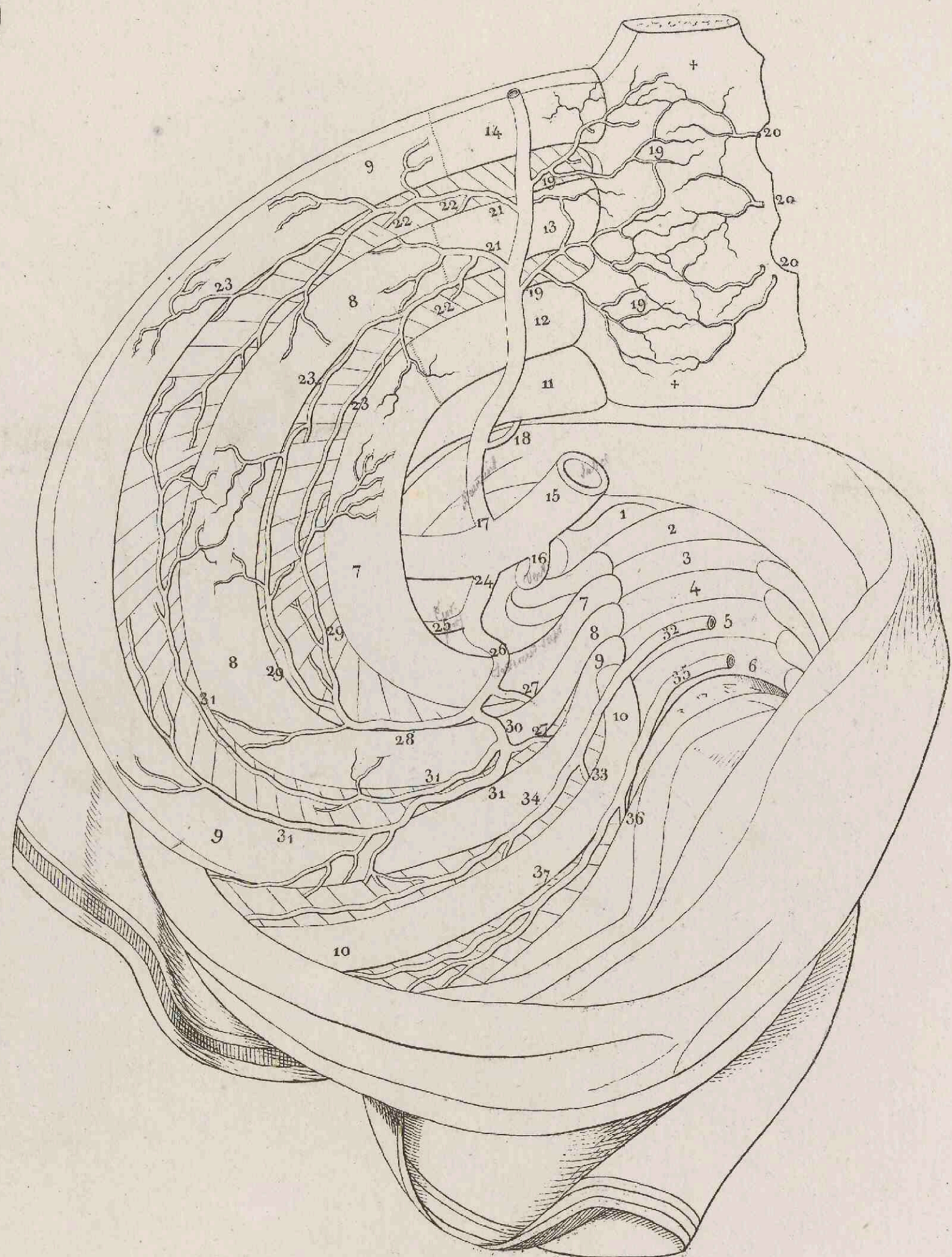

Fig. 3.

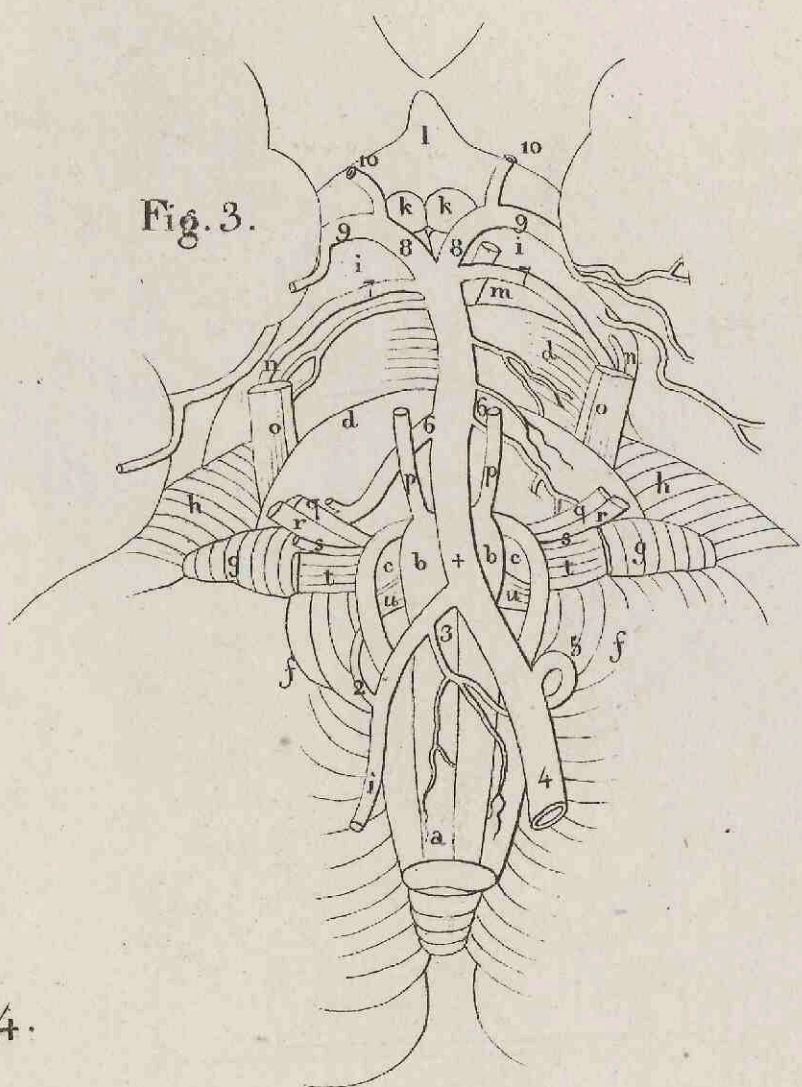

Fig. 4.

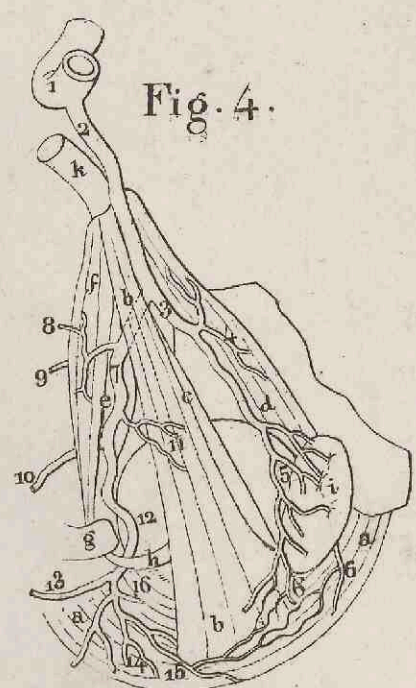

Fig. 5.

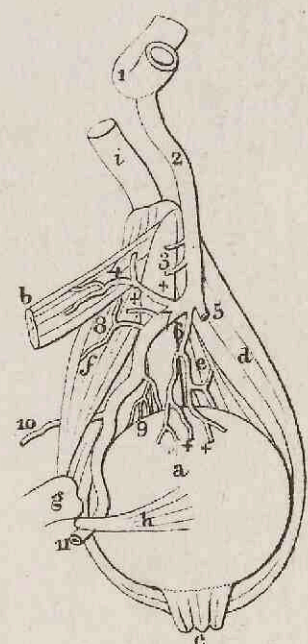

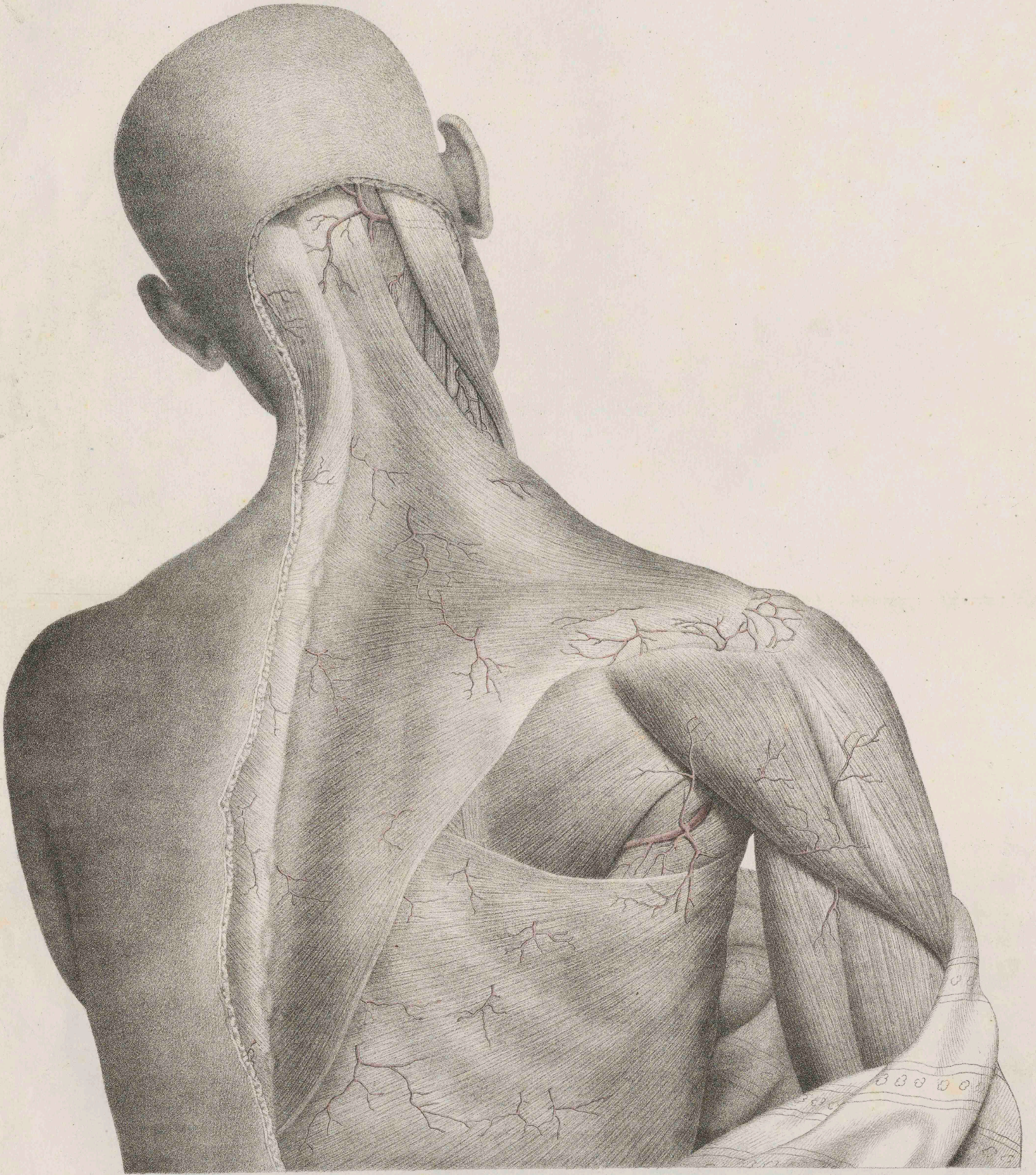

FRIDERICI TIEDEMANN TABULAE ARTERIARUM.

Tab.IX.



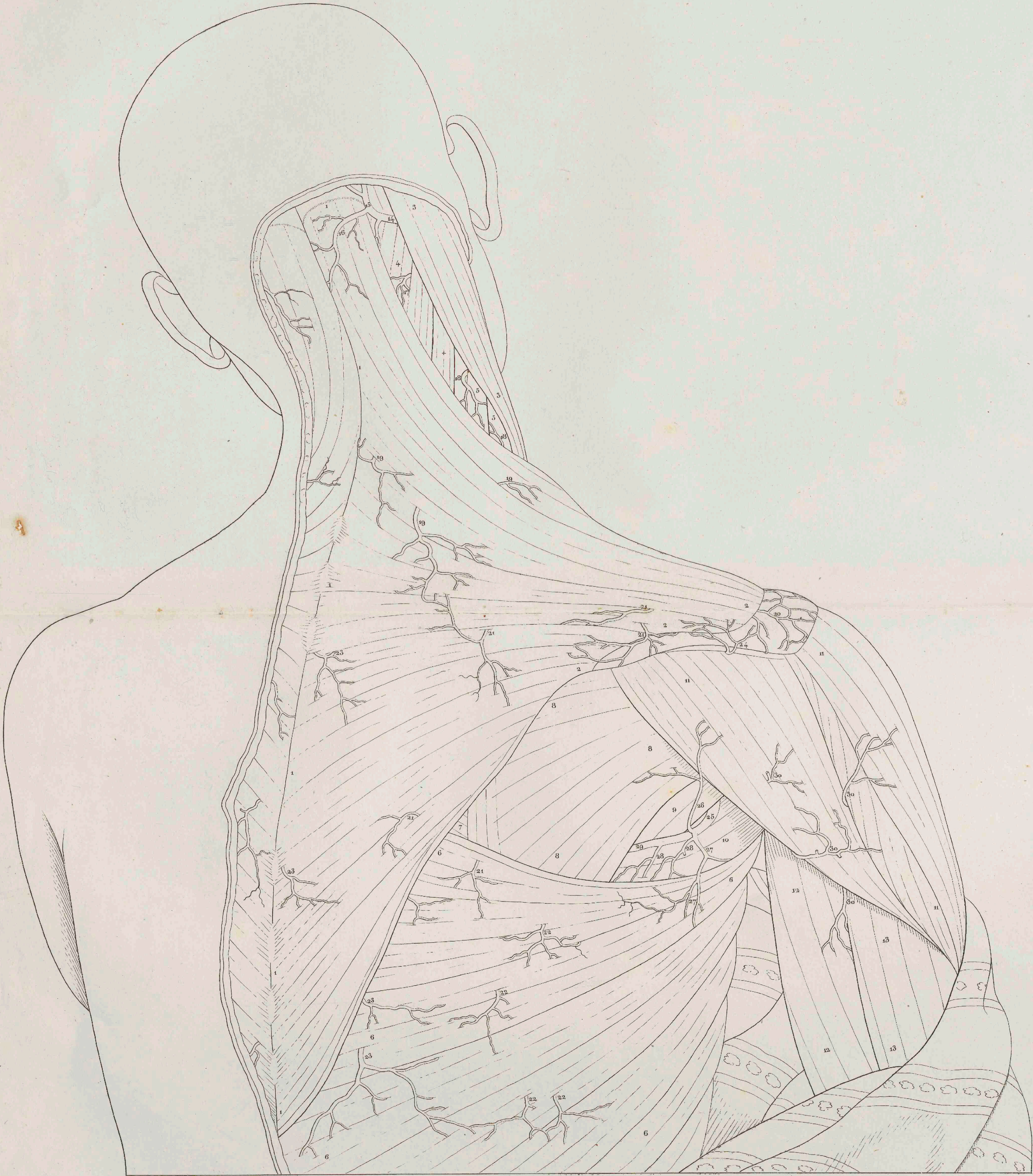

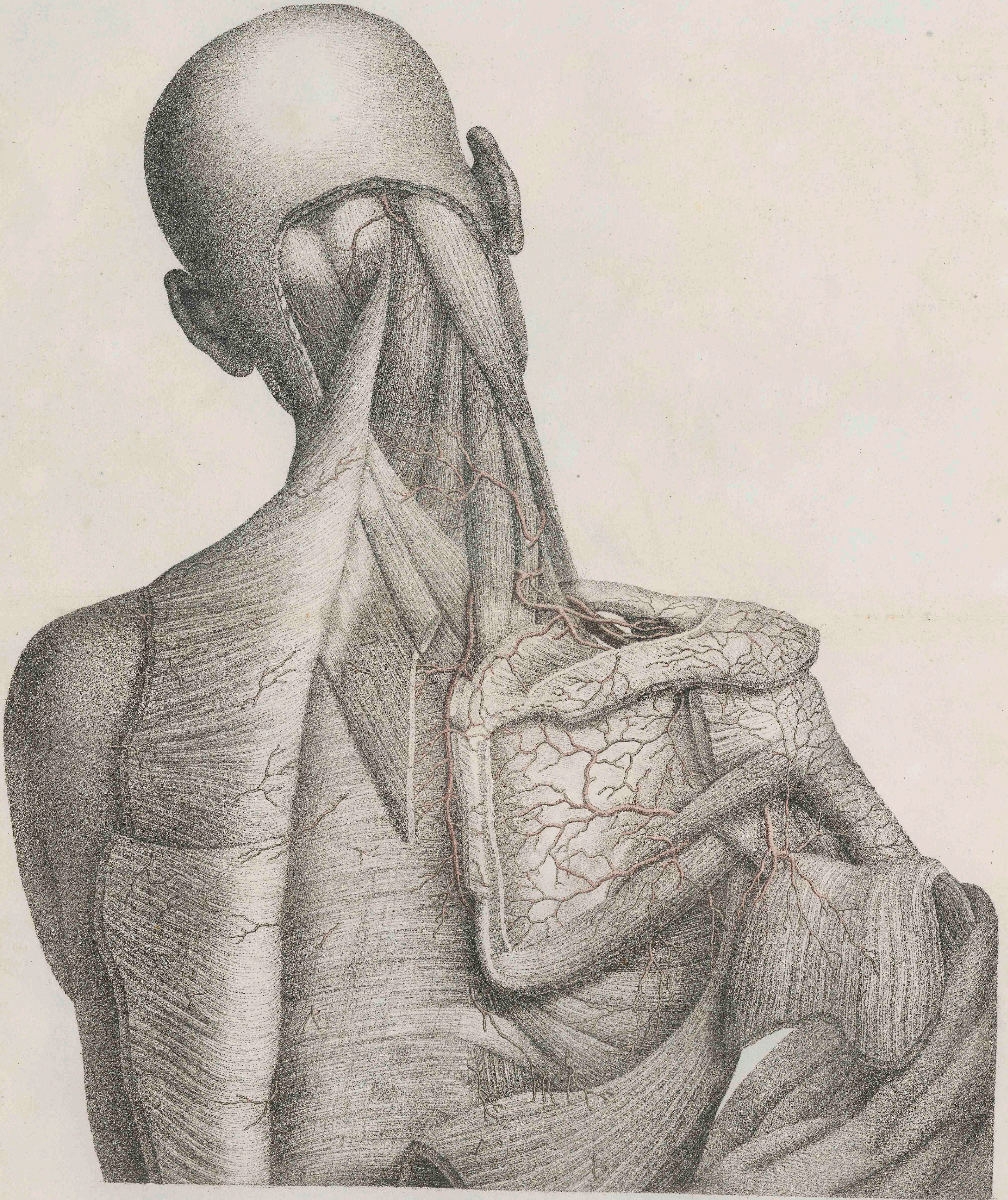

FRIDERICI TIEDEMANN TABULAE ARTERIARUM.

J. Roux ad naturam del.

Ex officina lithogr. C.F. Mulleriana

Tab. X.



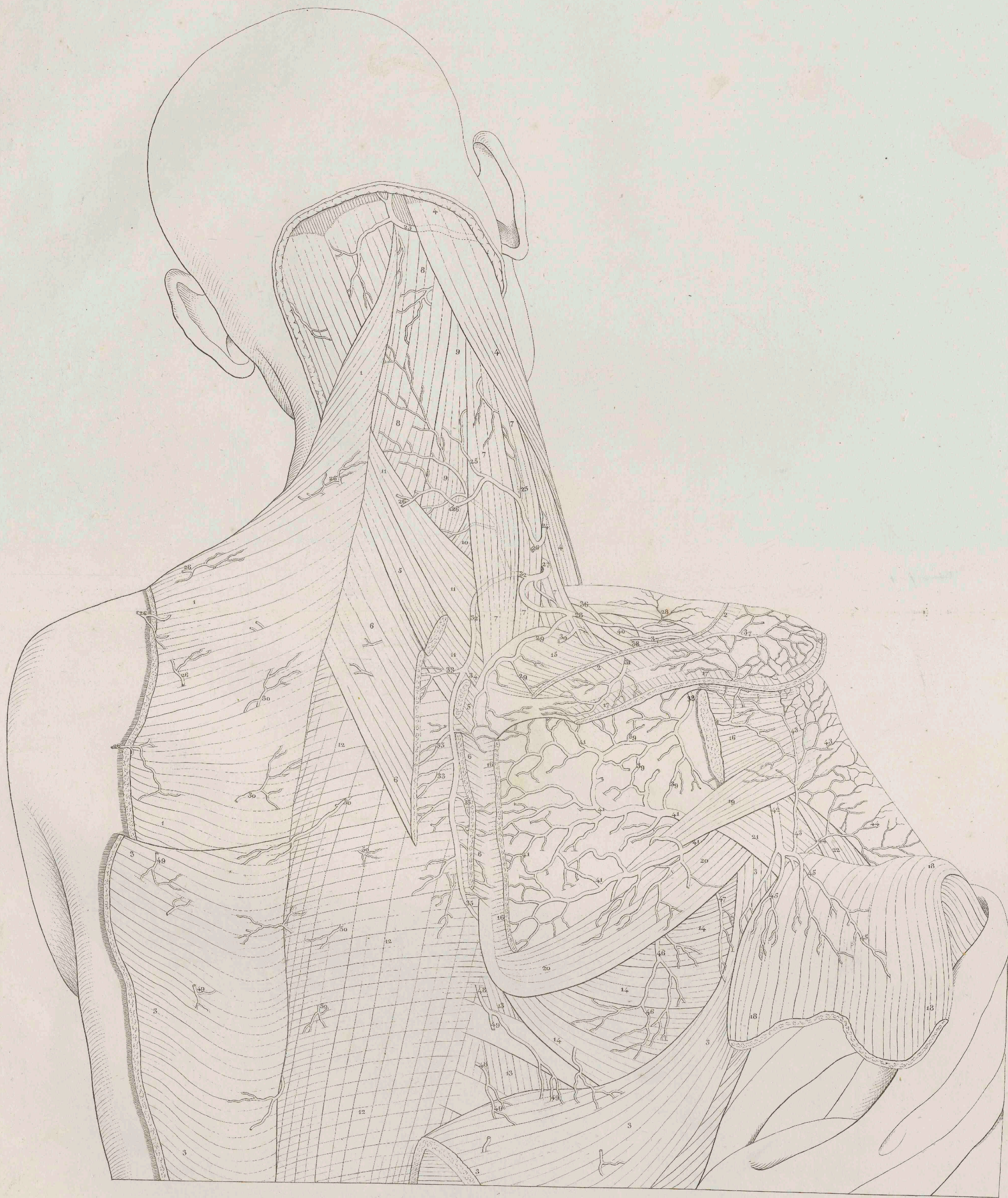

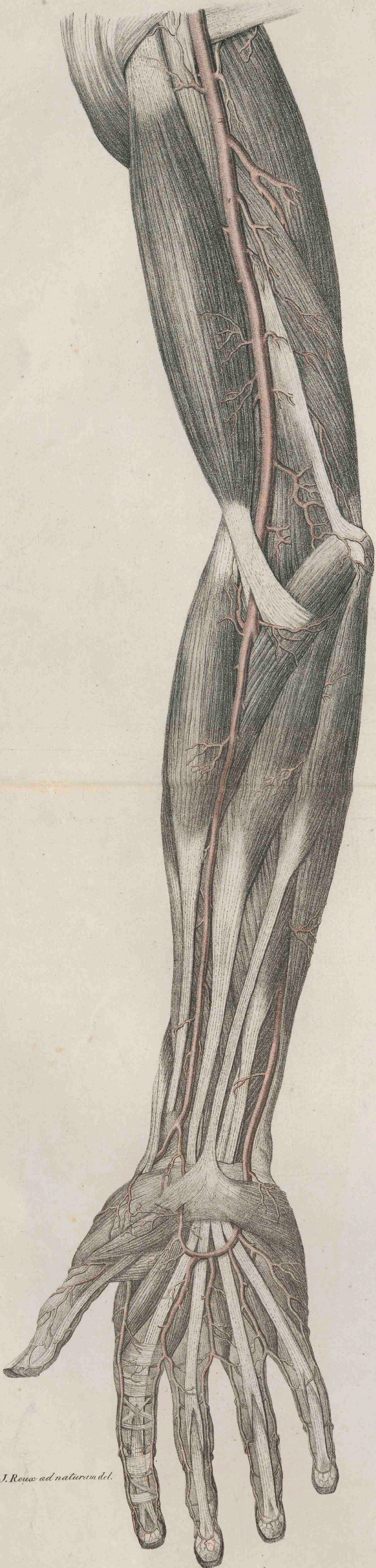

J. Roux ad naturam del.

FRIDERICI TIEDEMANN
TABULAE ARTERIARUM.



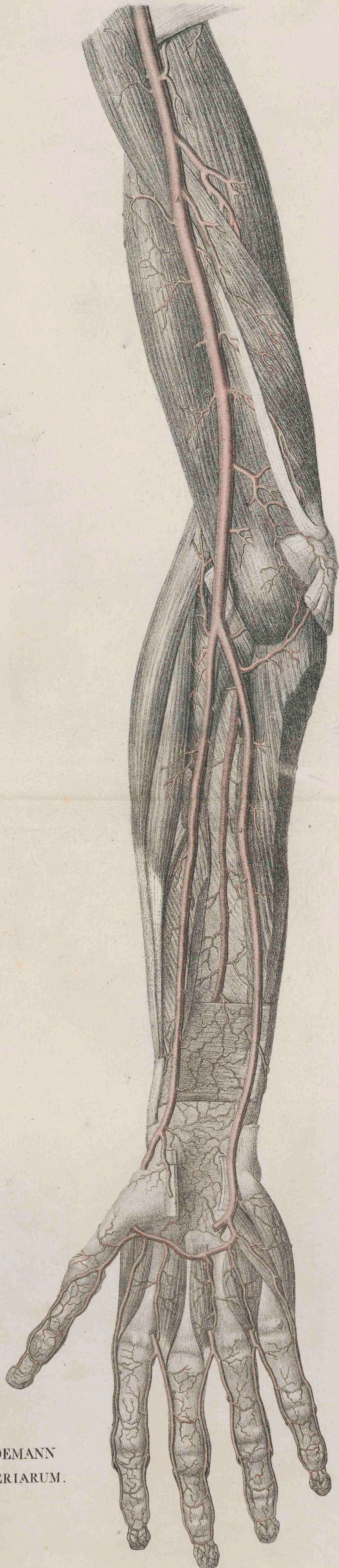

Ex officina lithogr. C.F. Mülleriana.



Tab. XI.



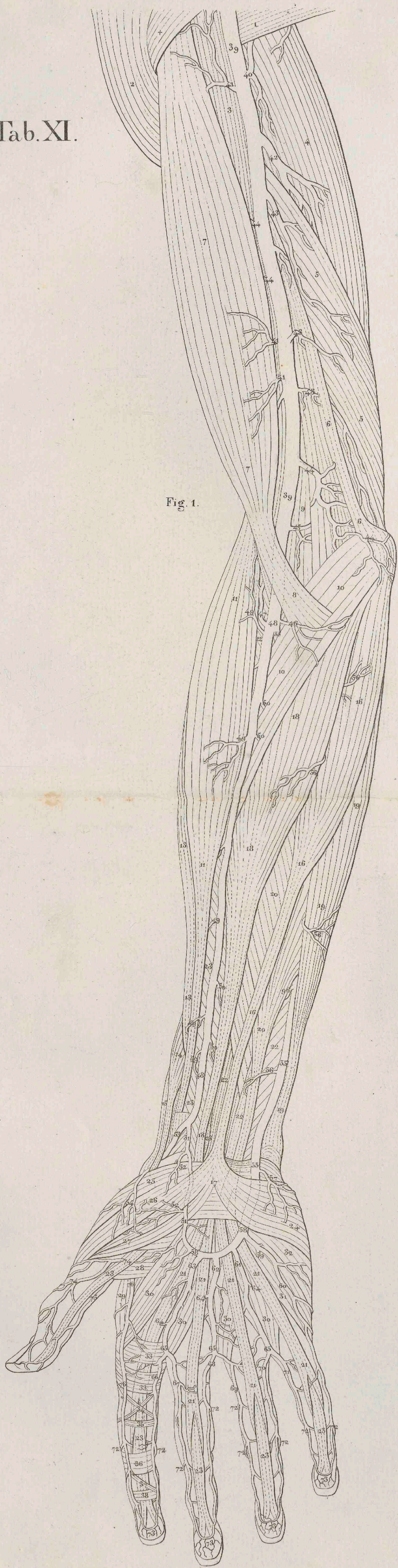

Fig. 1.



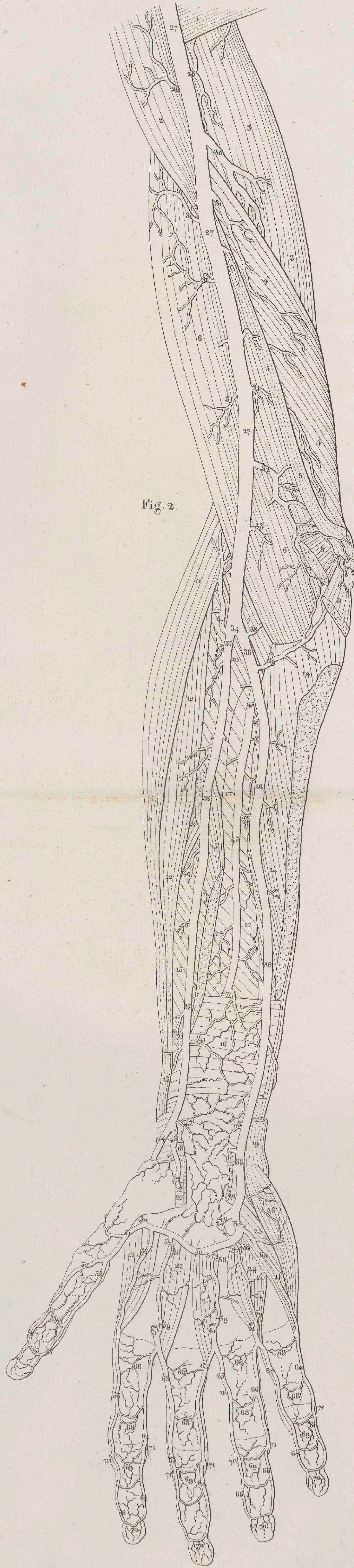

Fig. 2.

Tab. XII.

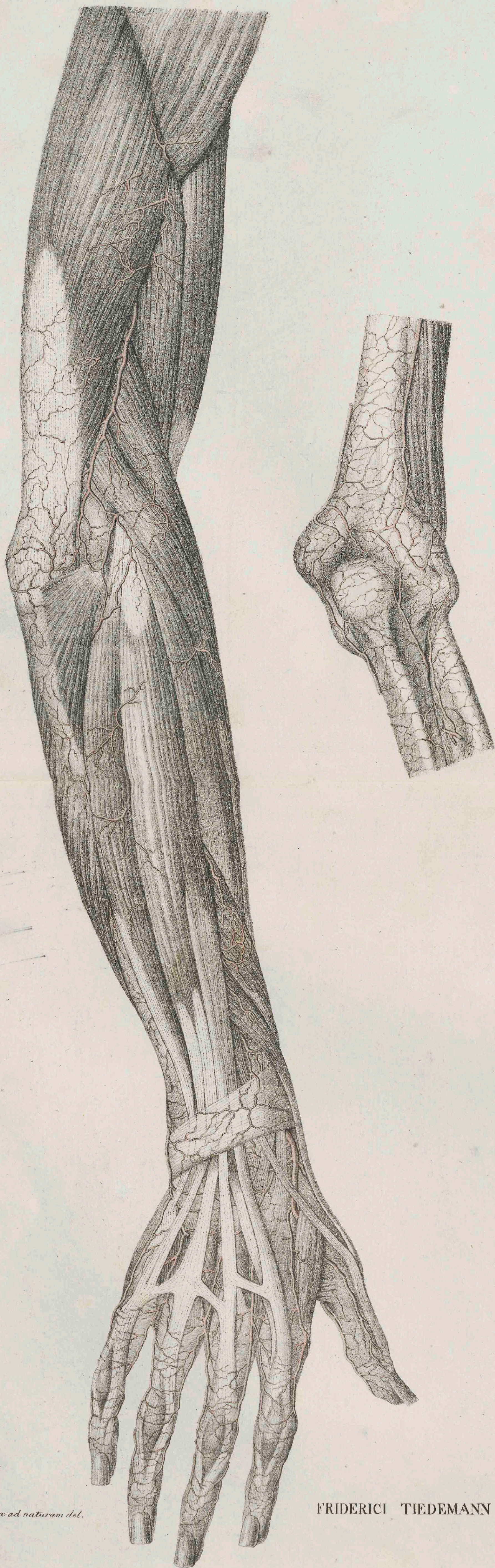

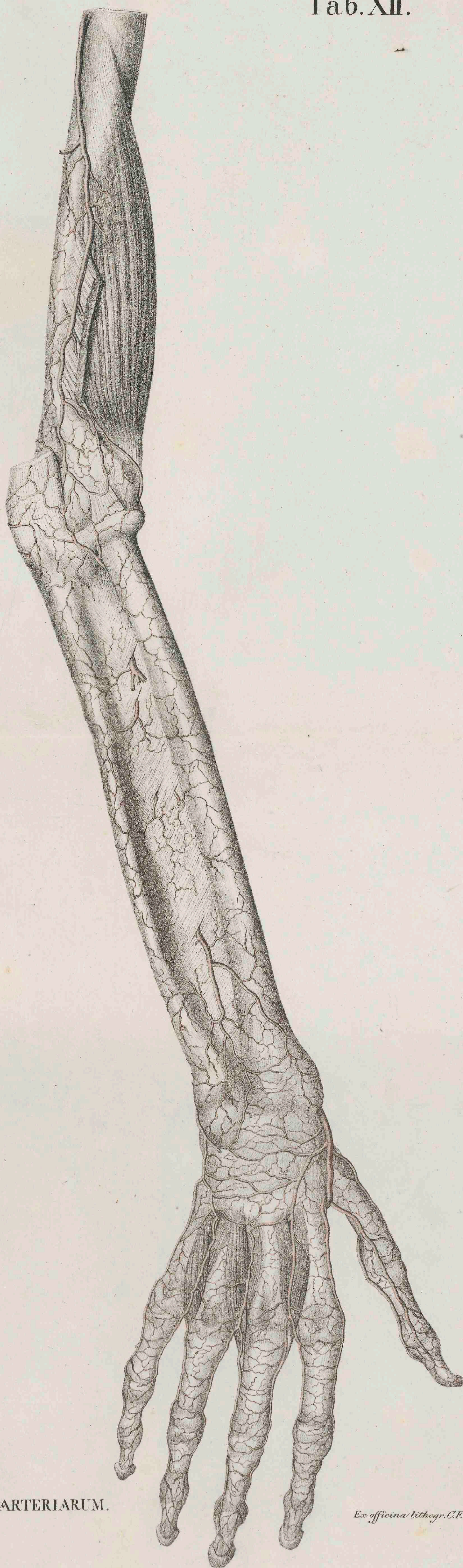

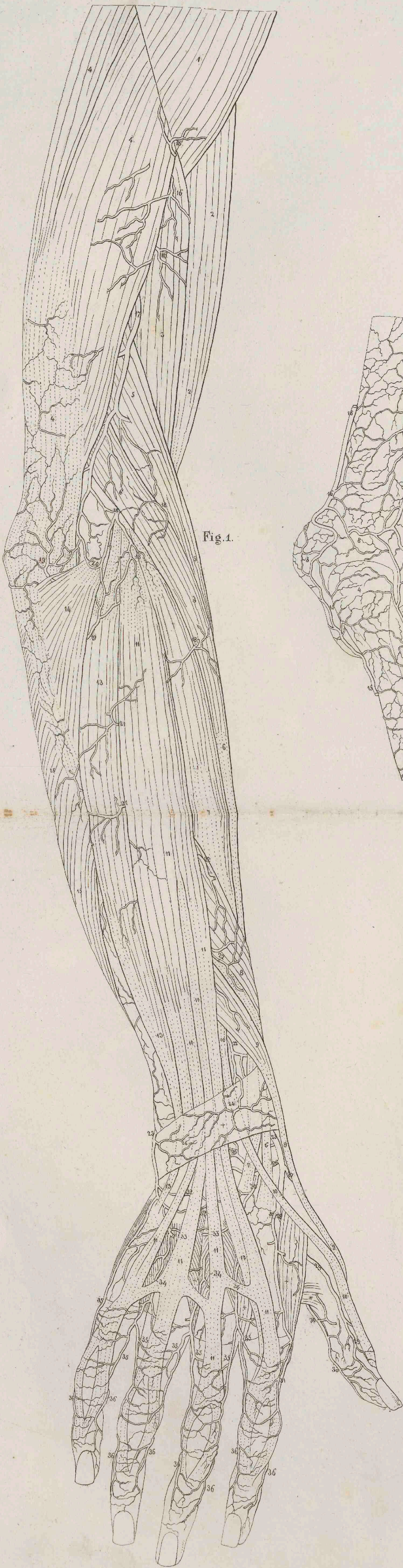

Fig. 1.

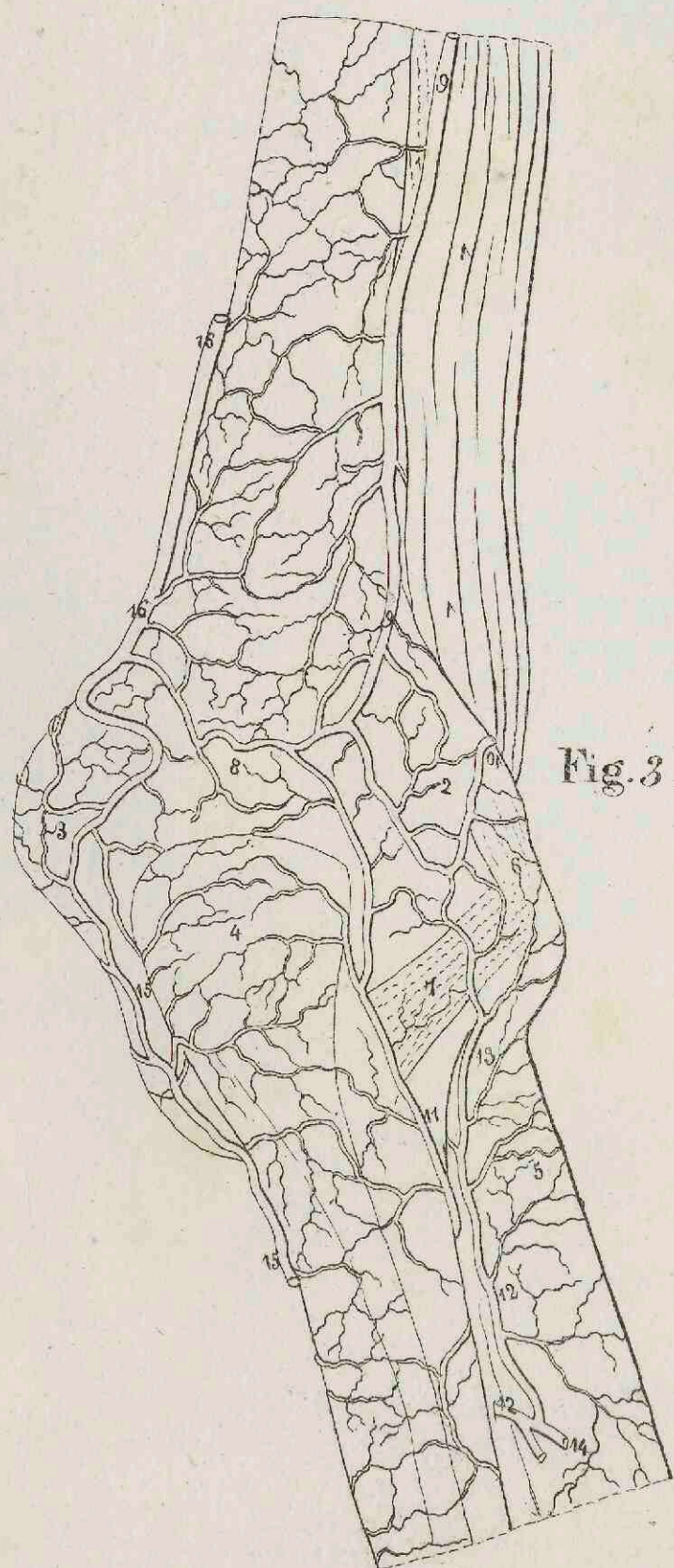

Fig. 3.

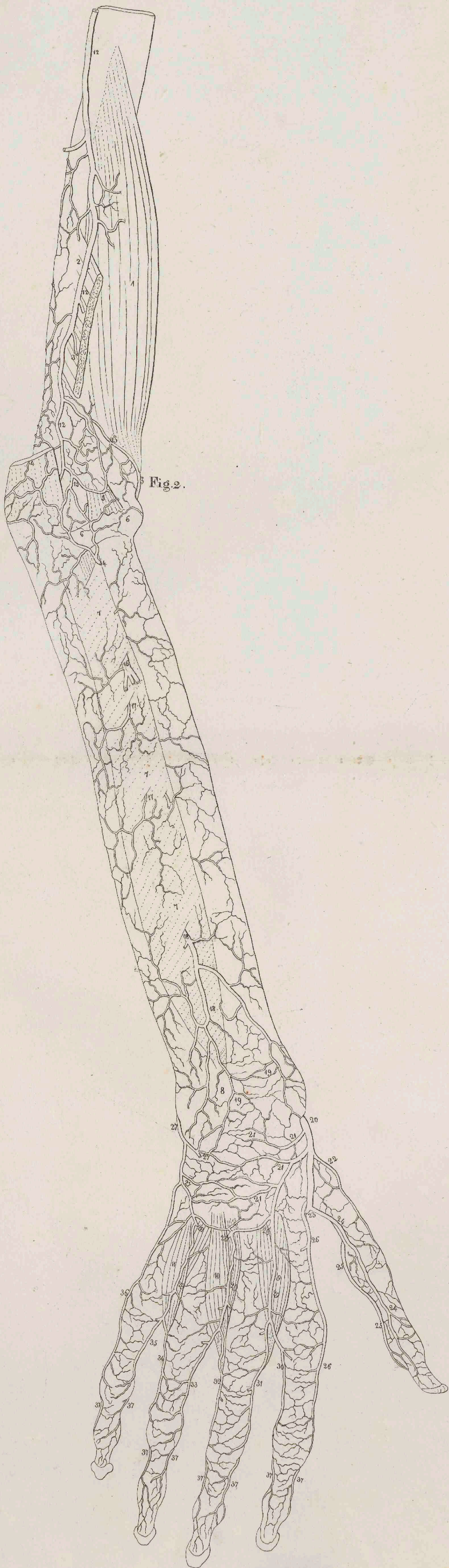

Fig. 2.



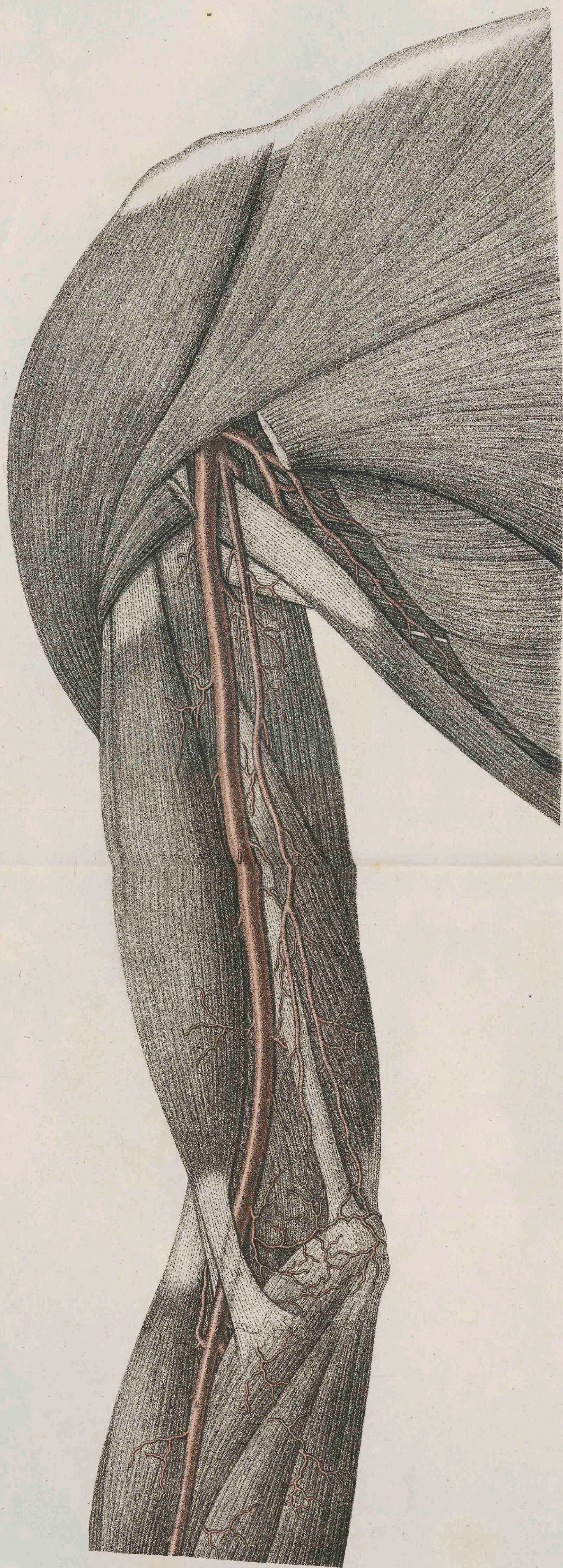

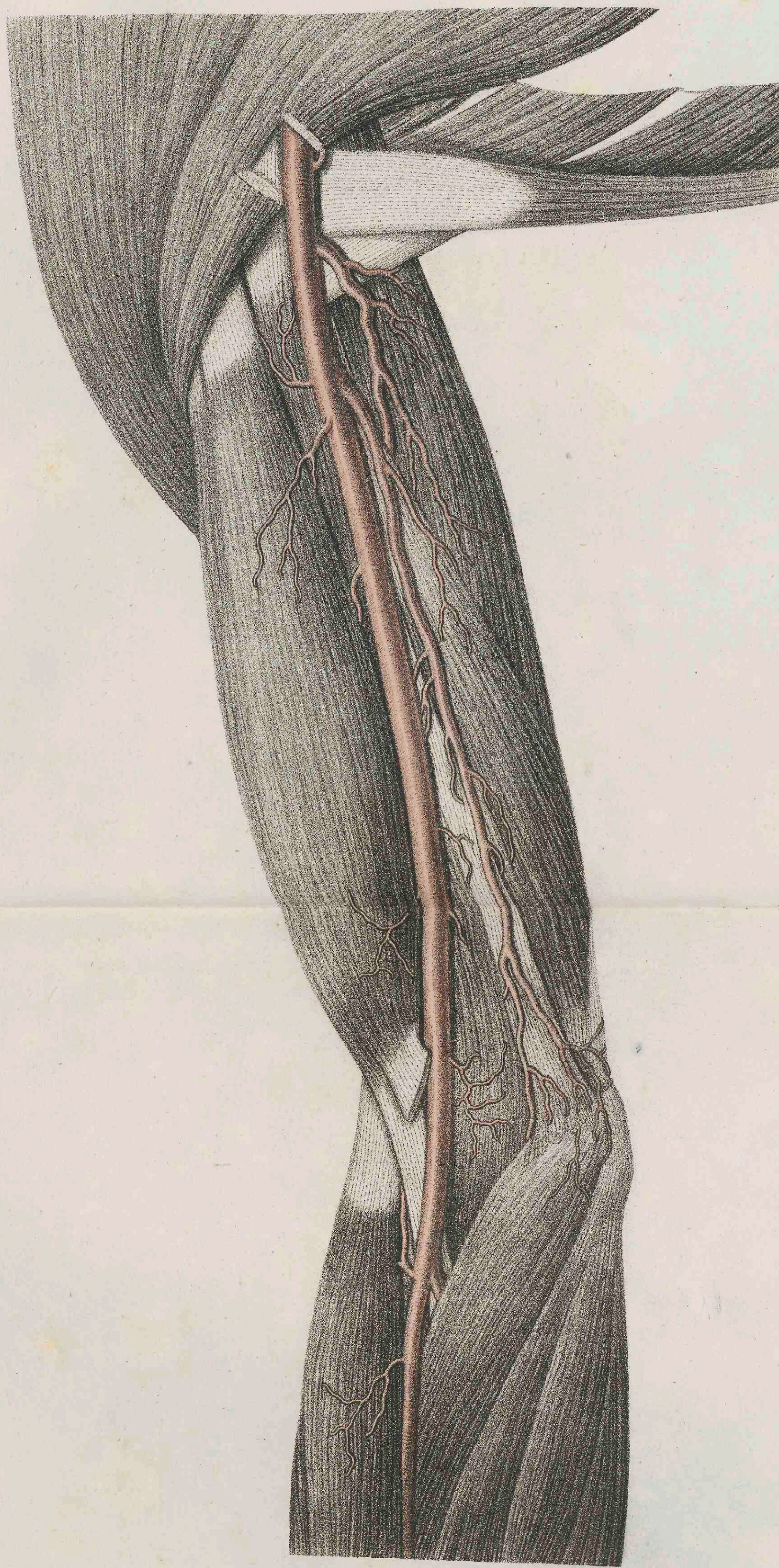

FRIDERICI TIEDEMANN TABULAE ARTERIARUM.

J. Roux ad naturam del.

Ex officina lithogr. C.F. Mulleriana.

Tab. XIII.

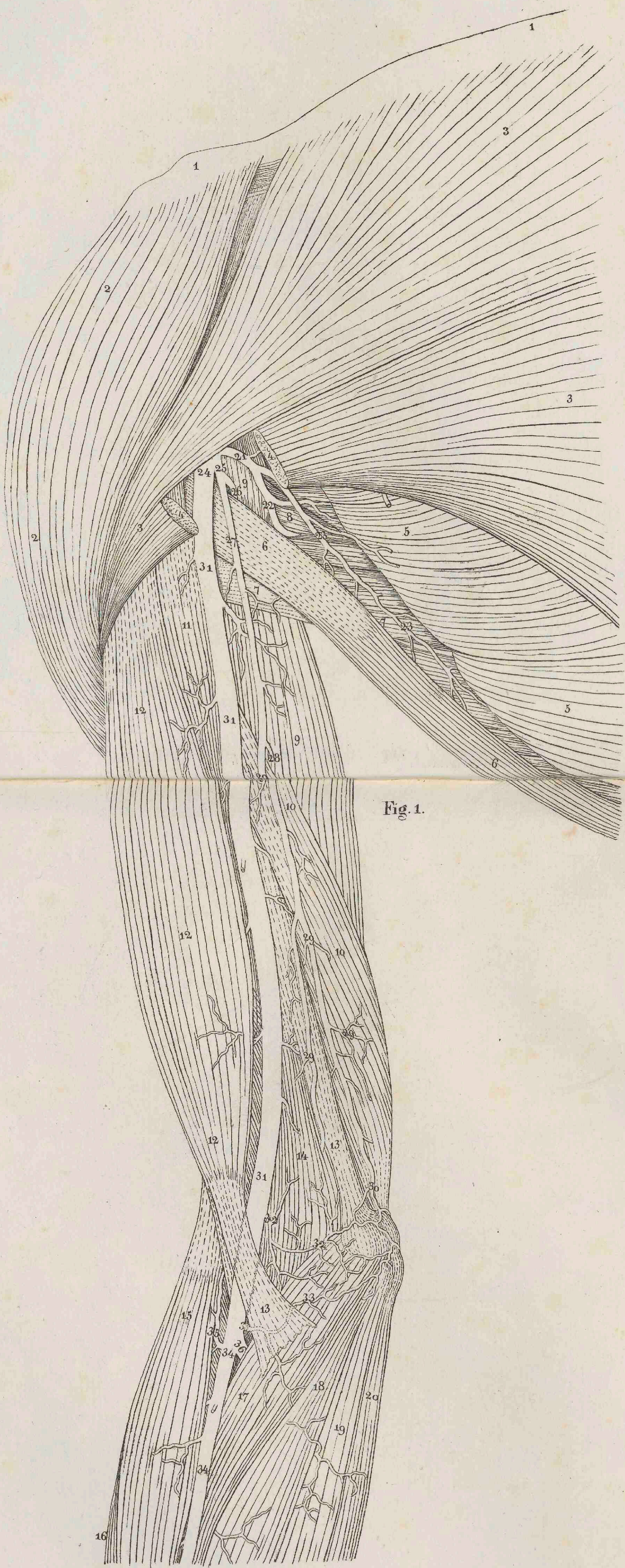

Fig. 1.

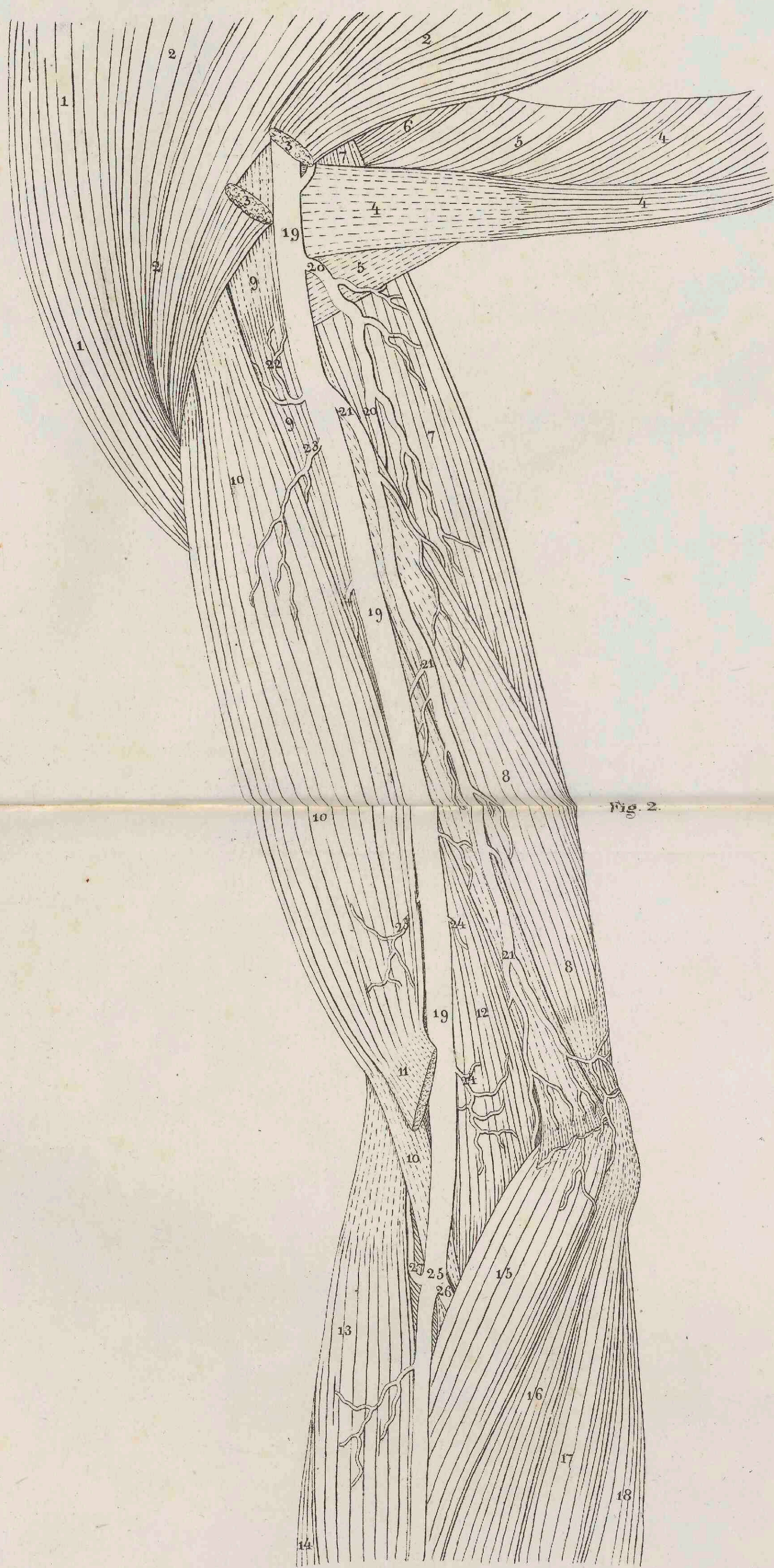

Fig. 2.



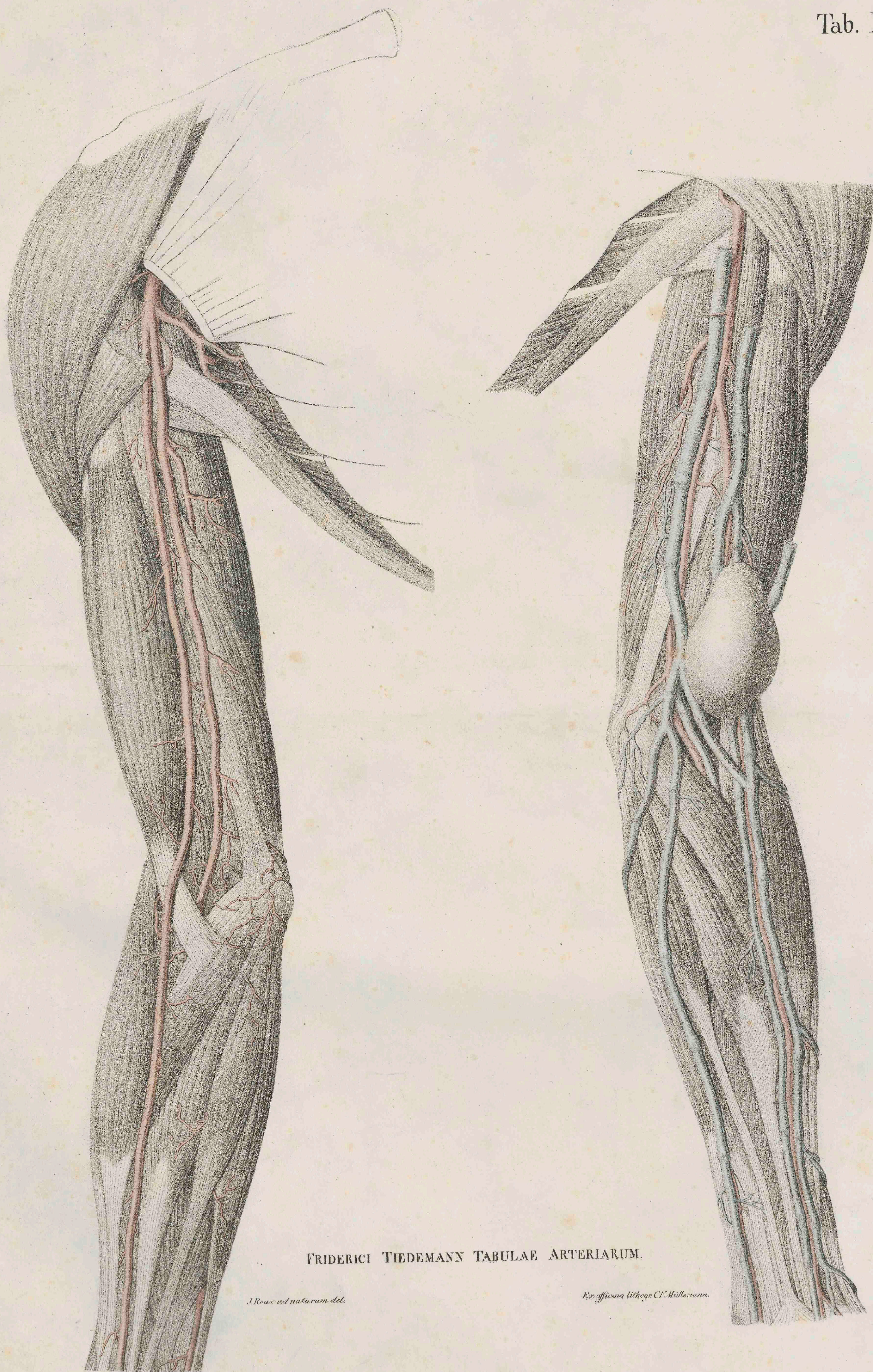

FRIDERICI TIEDEMANN TABULAE ARTERIARUM.

J. Roux ad naturam del.

Ex officina lithogr. C.F. Mulleriana.

Tab. XIV.

Fig 1.



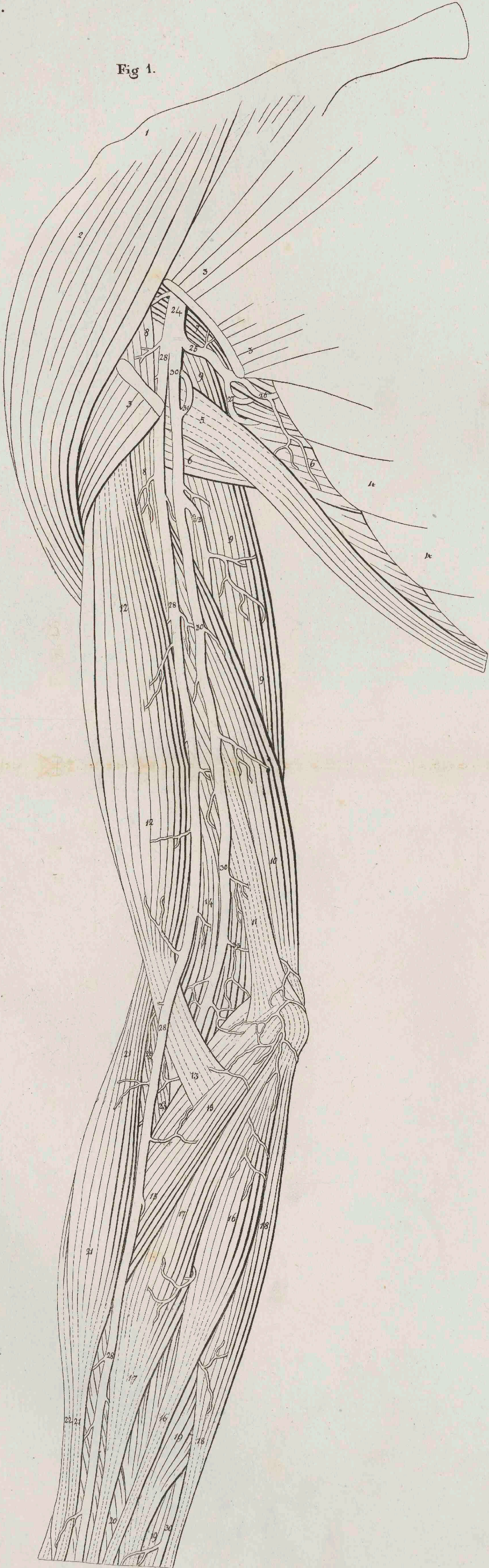

Fig 2.





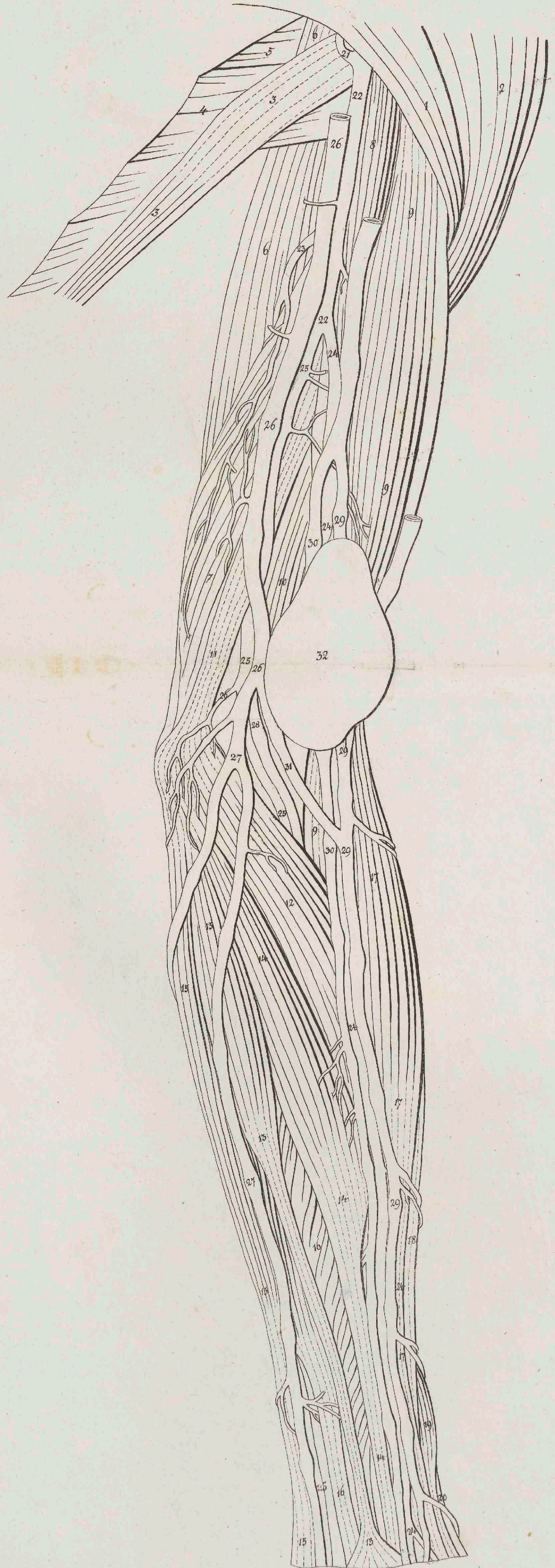

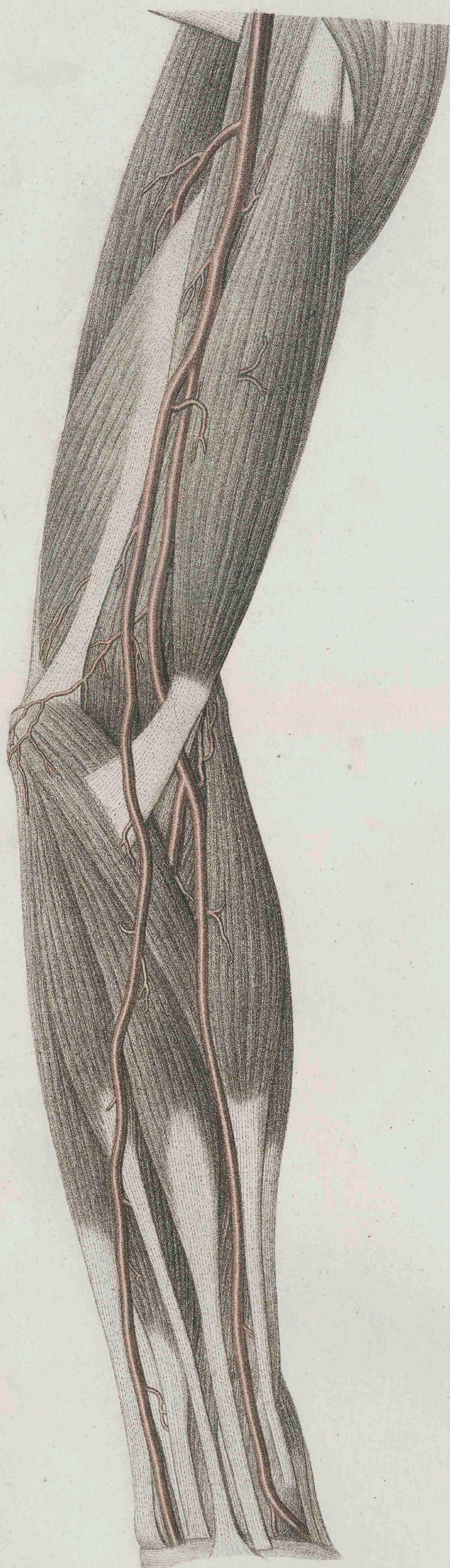

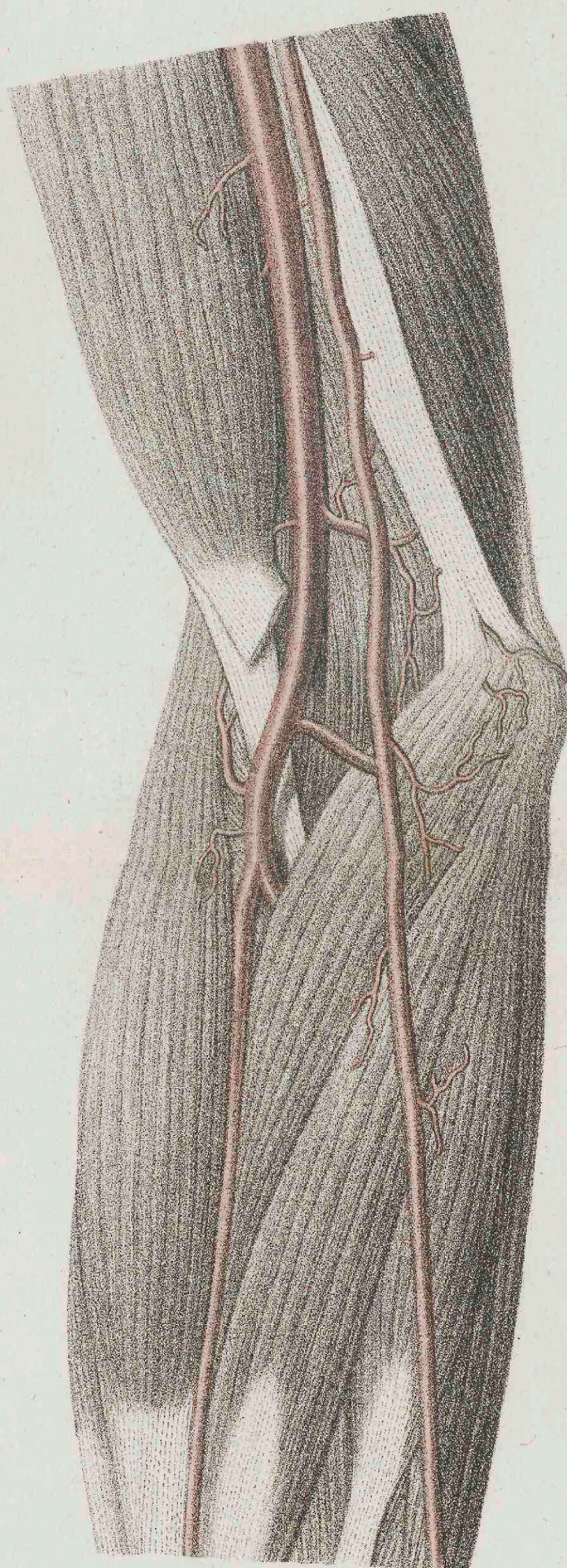

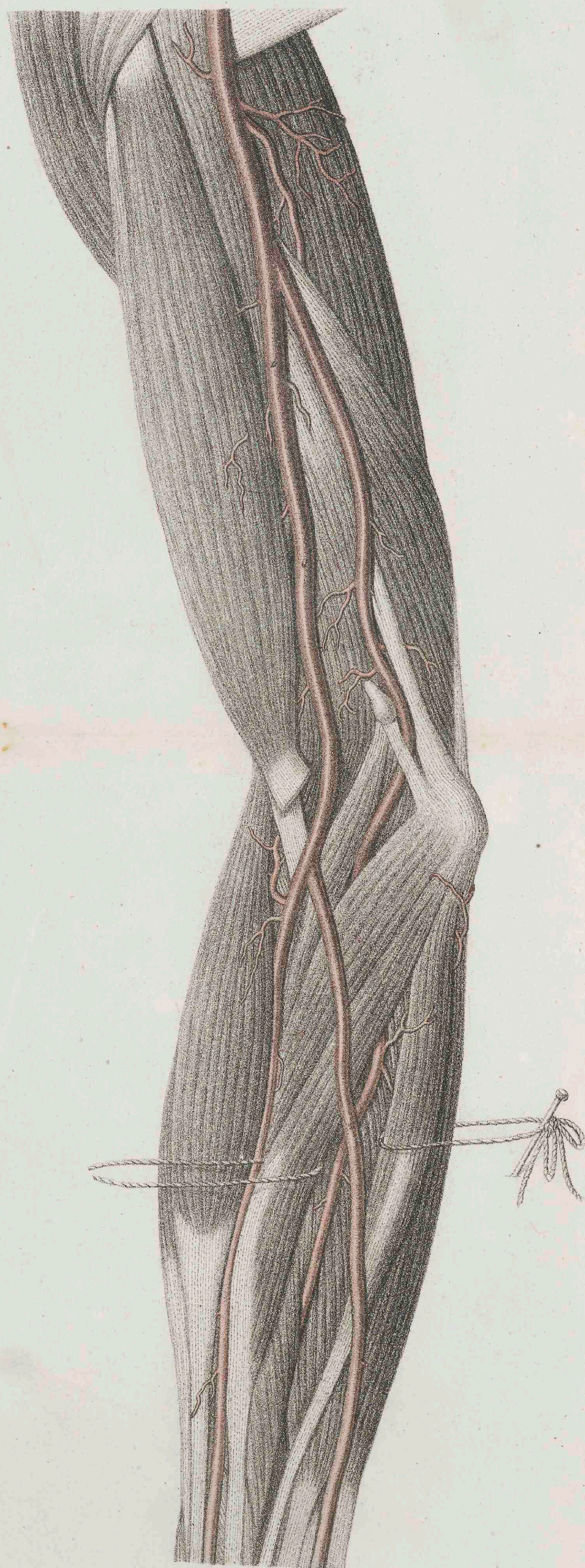

FRIDERICI TIEDEMANN TABULAE ARTERIARUM.

J. Roux ad naturam del.

Ex officina lithogr. C.F. Mülleriana.

Tab. XV.

Fig. 1.

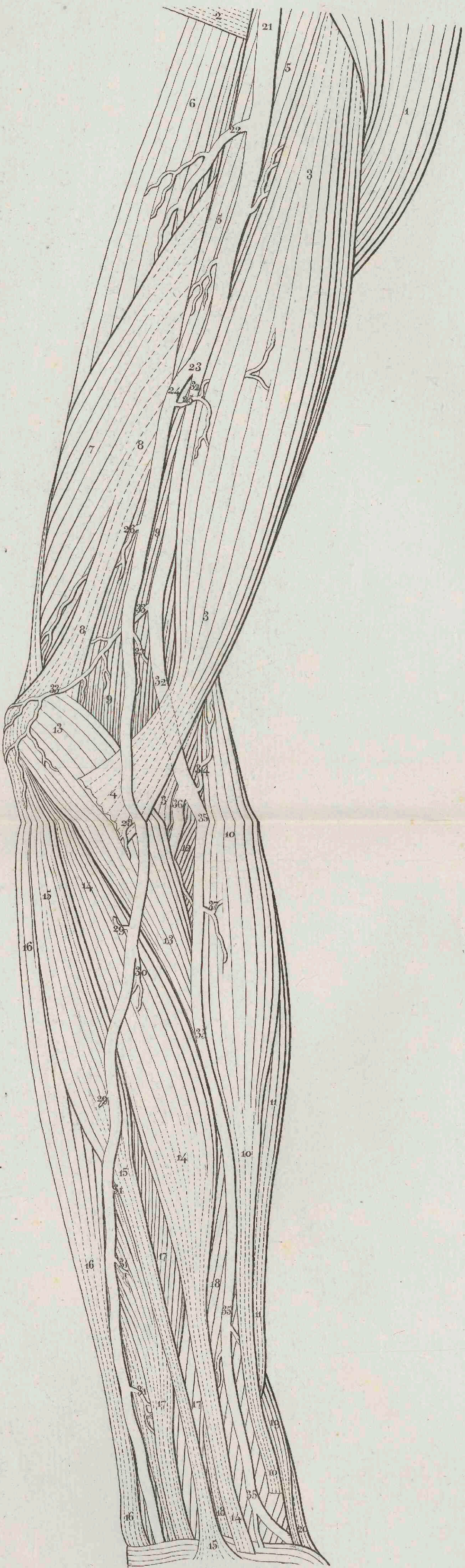

Fig. 2.



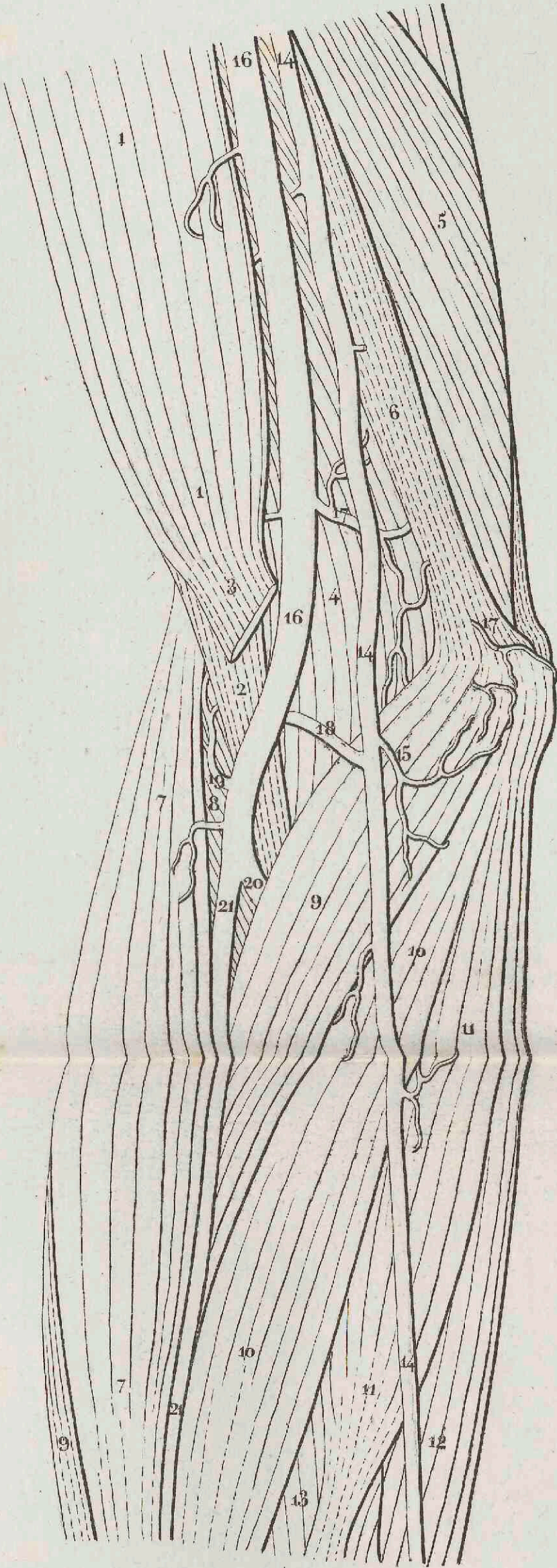

Fig. 3.





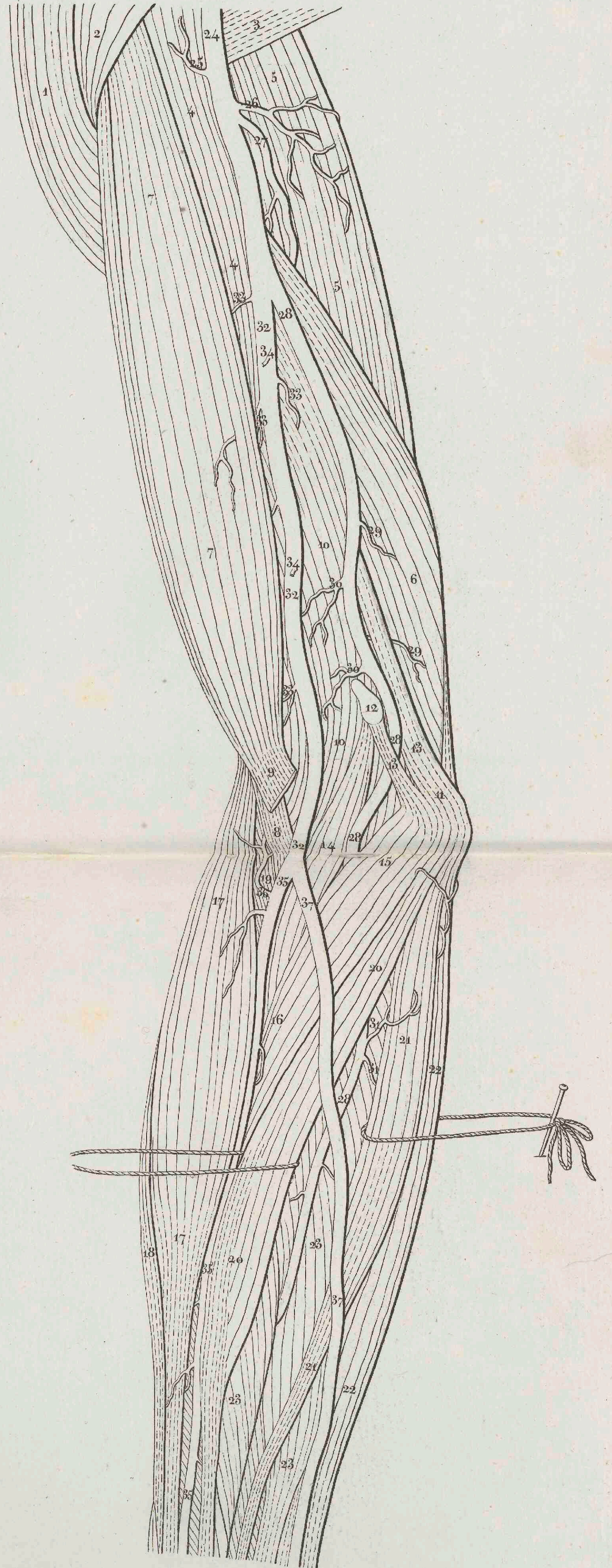

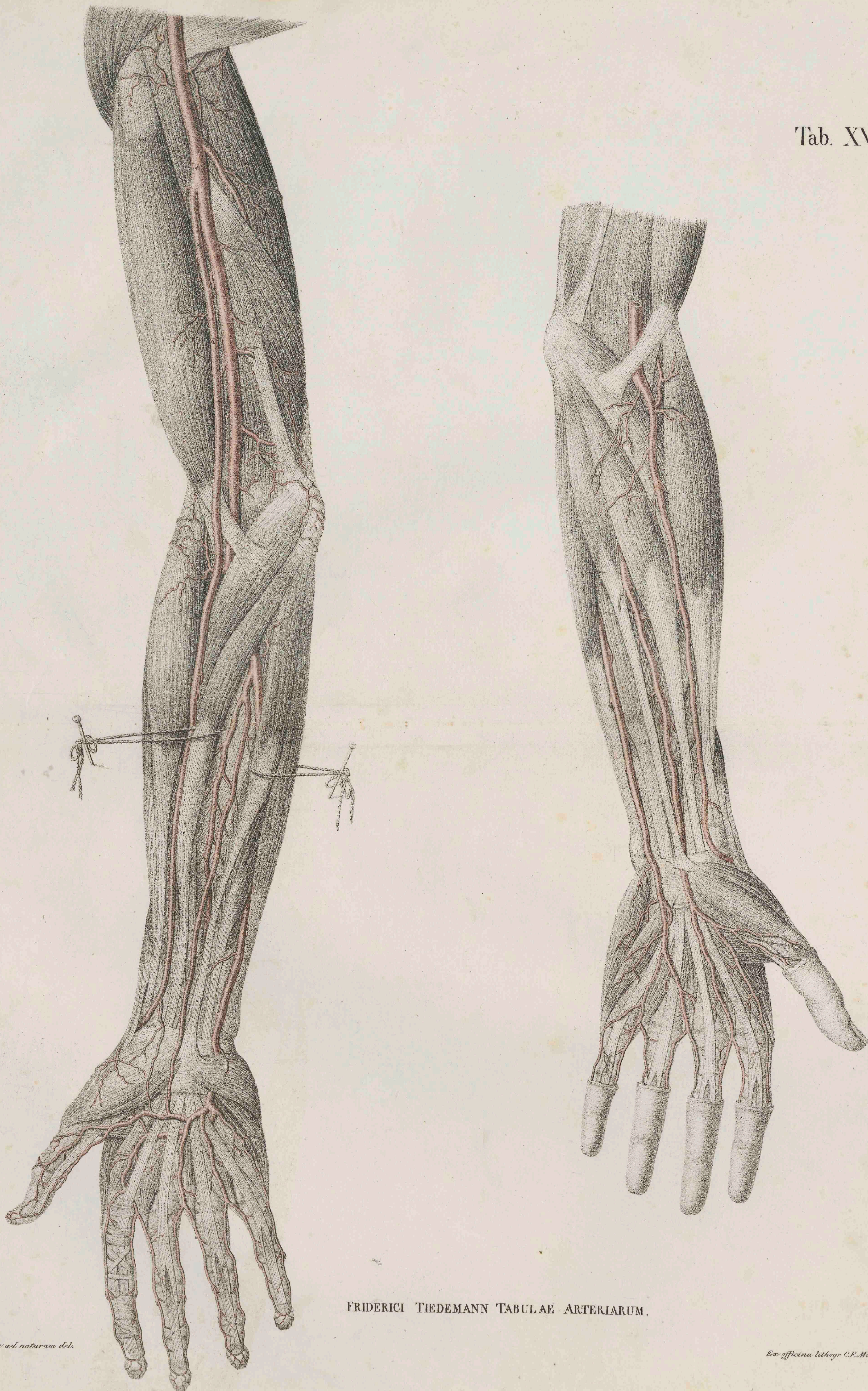

FRIDERICI TIEDEMANN TABULAE ARTERIARUM.

Fig. 1.

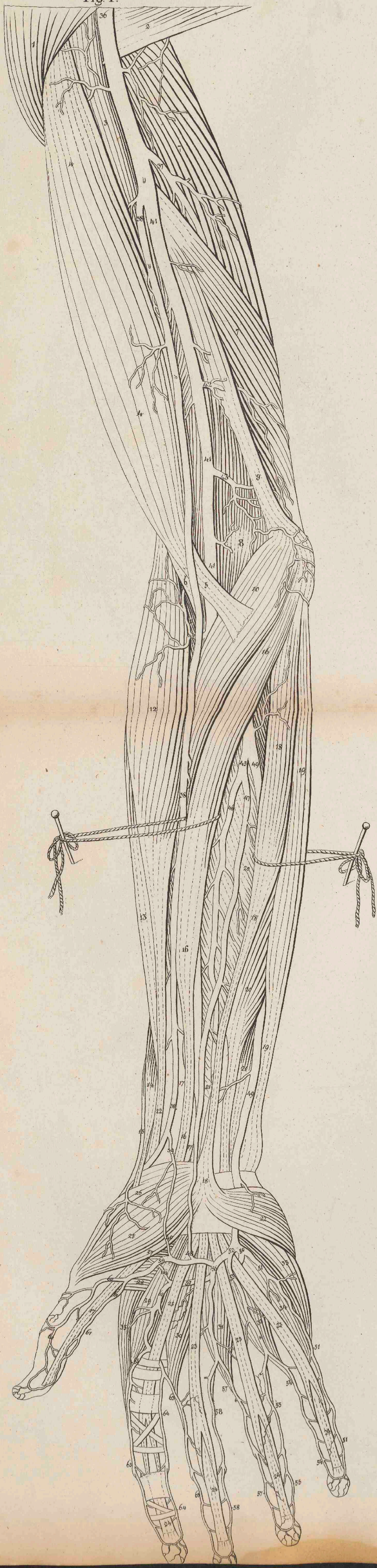

Fig. 2.





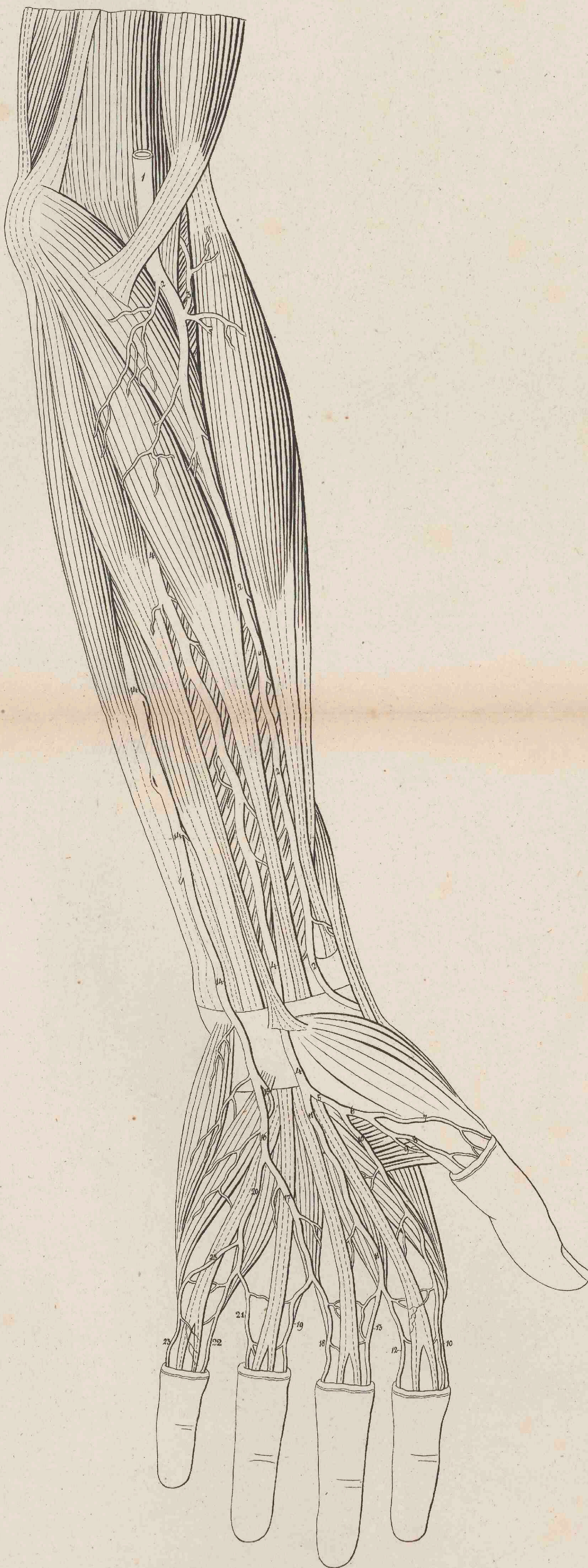

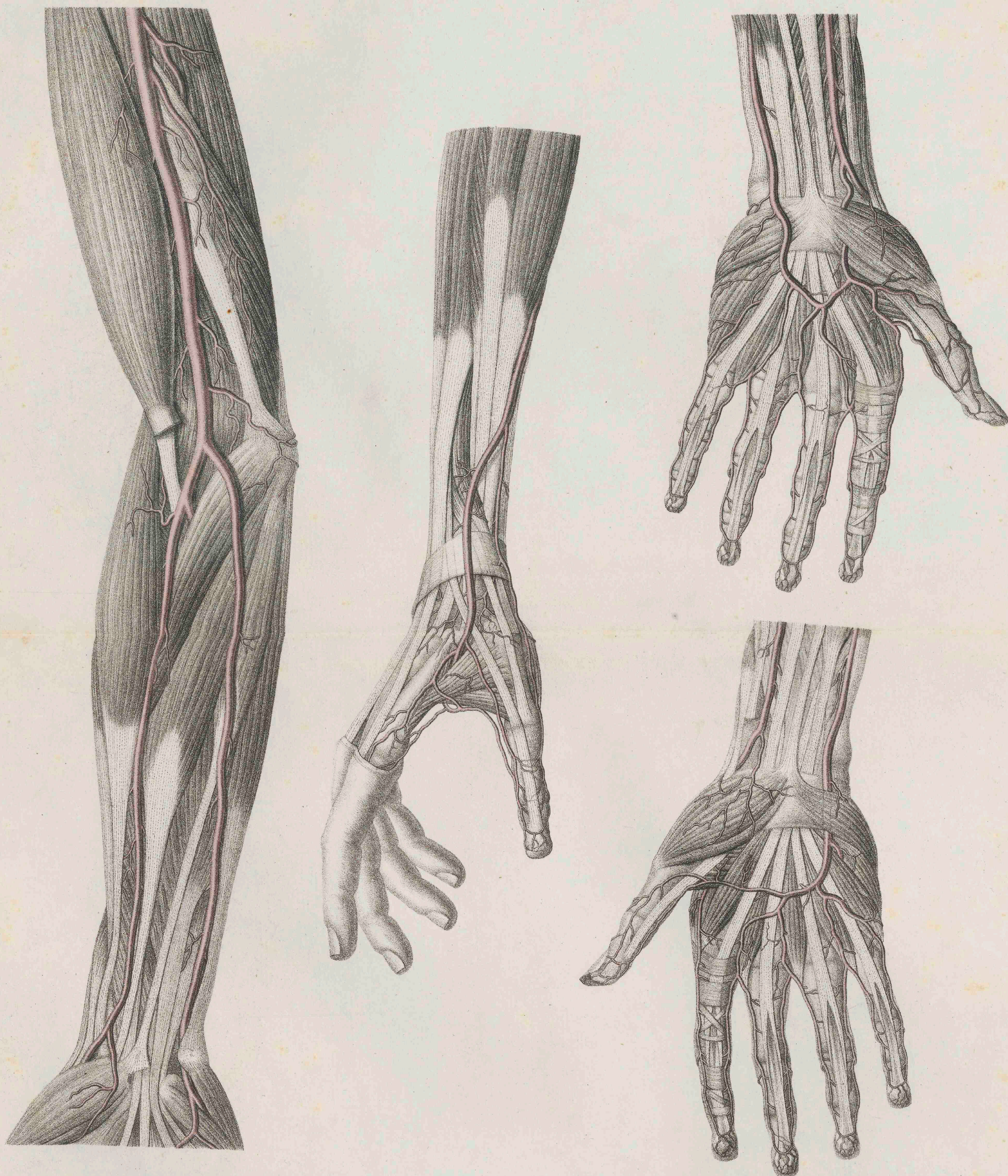

FRIDERICI TIEDEMANN TABULAE ARTERIARUM.

Tab. XVII.

Fig. 1.



Fig. 2.

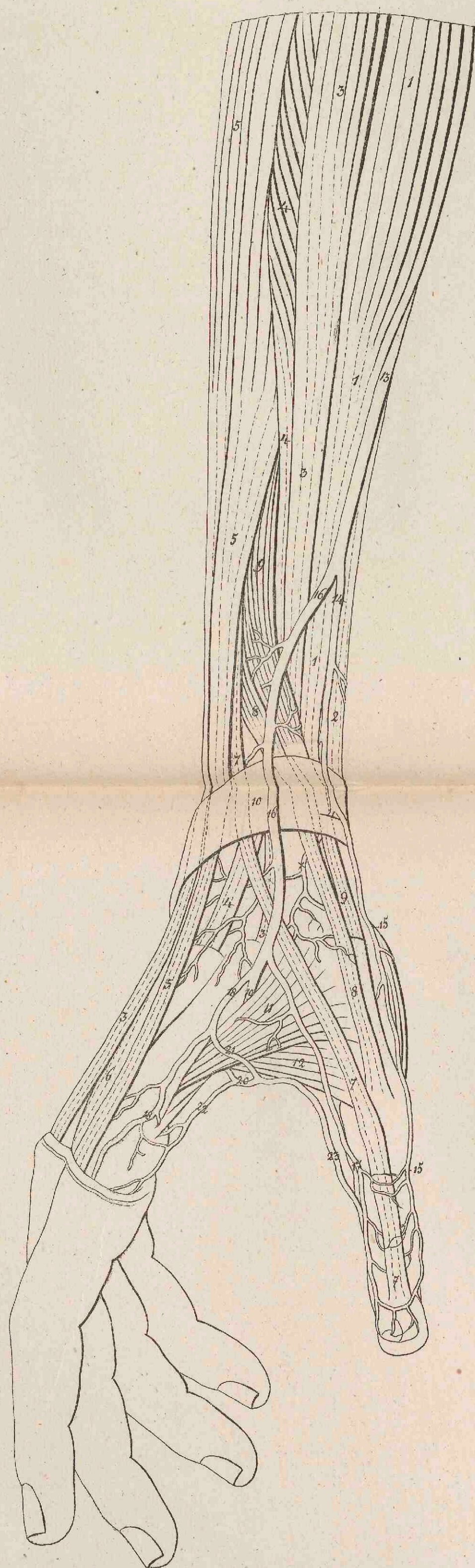

Fig. 3.

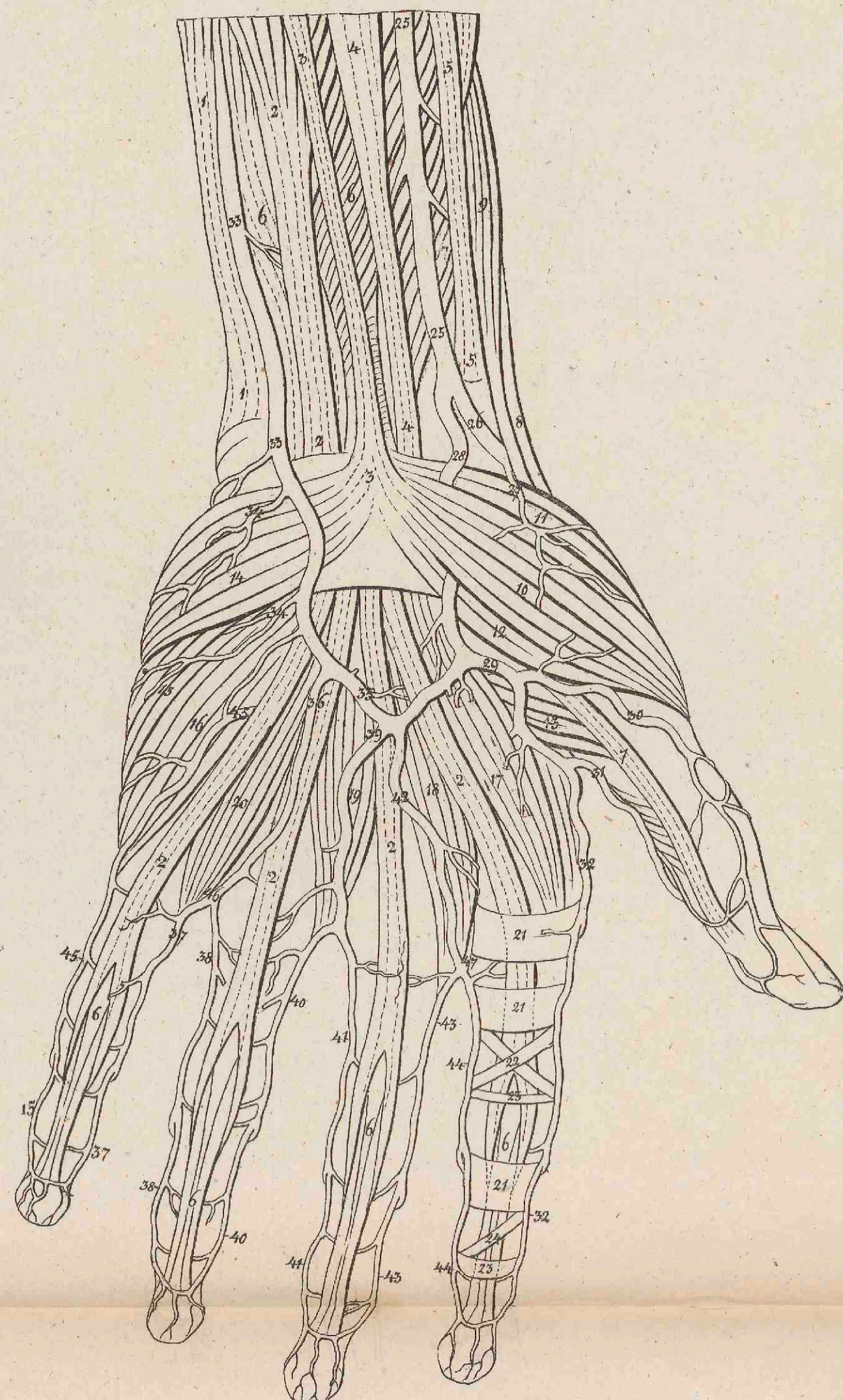

Fig. 4.





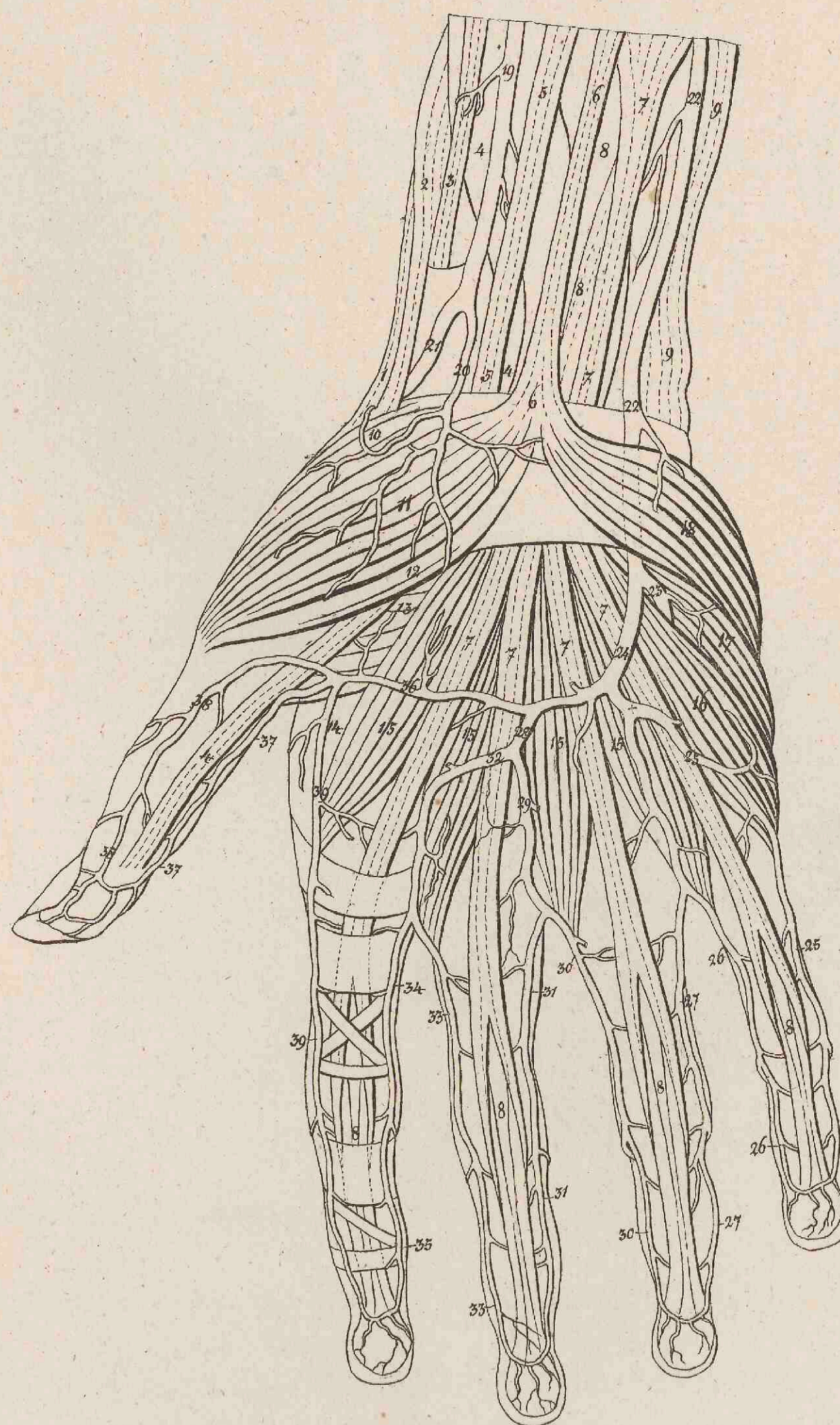

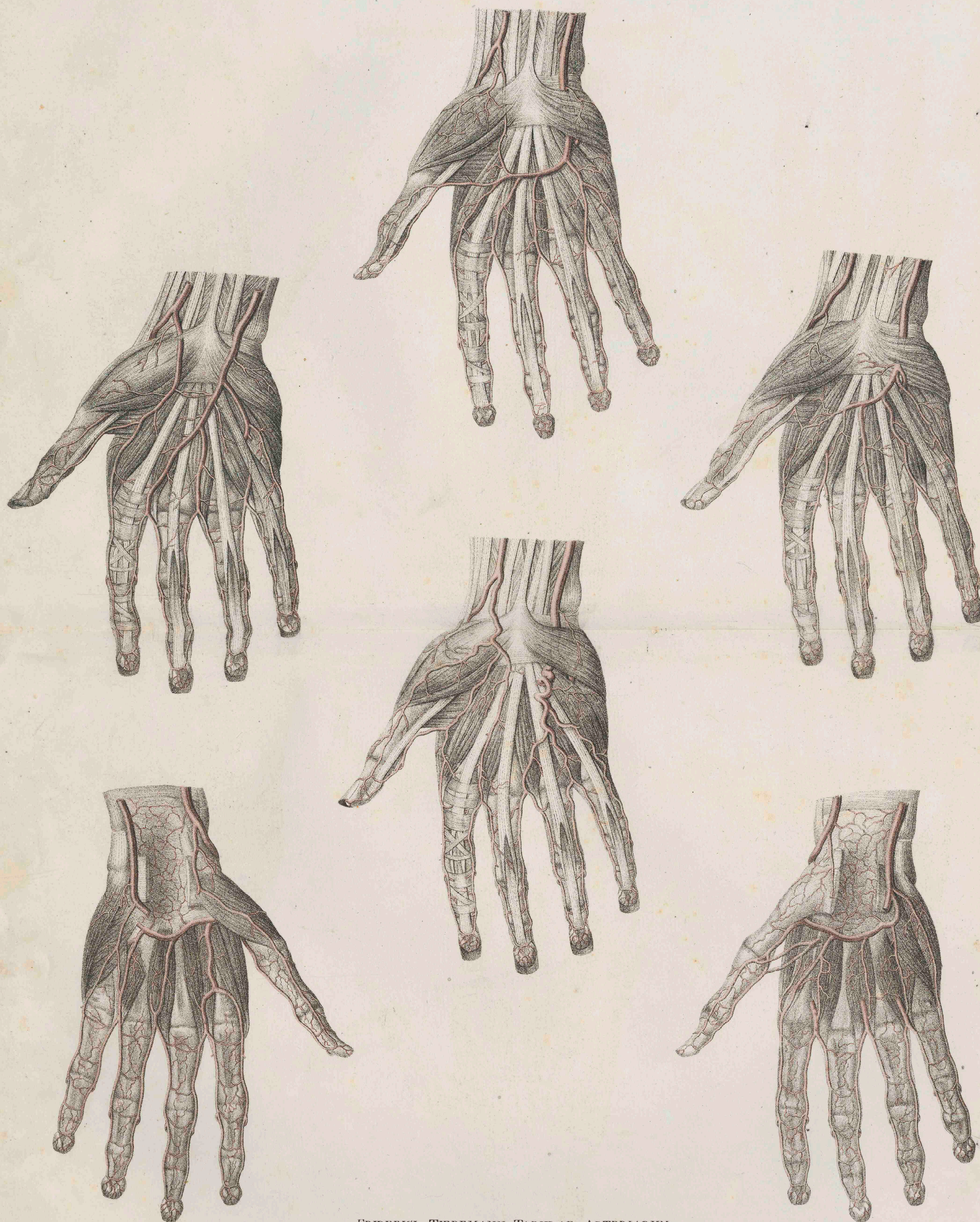

FRIDERICI TIEDEMANN TABULAE ARTERIARUM.

Fig. 1.

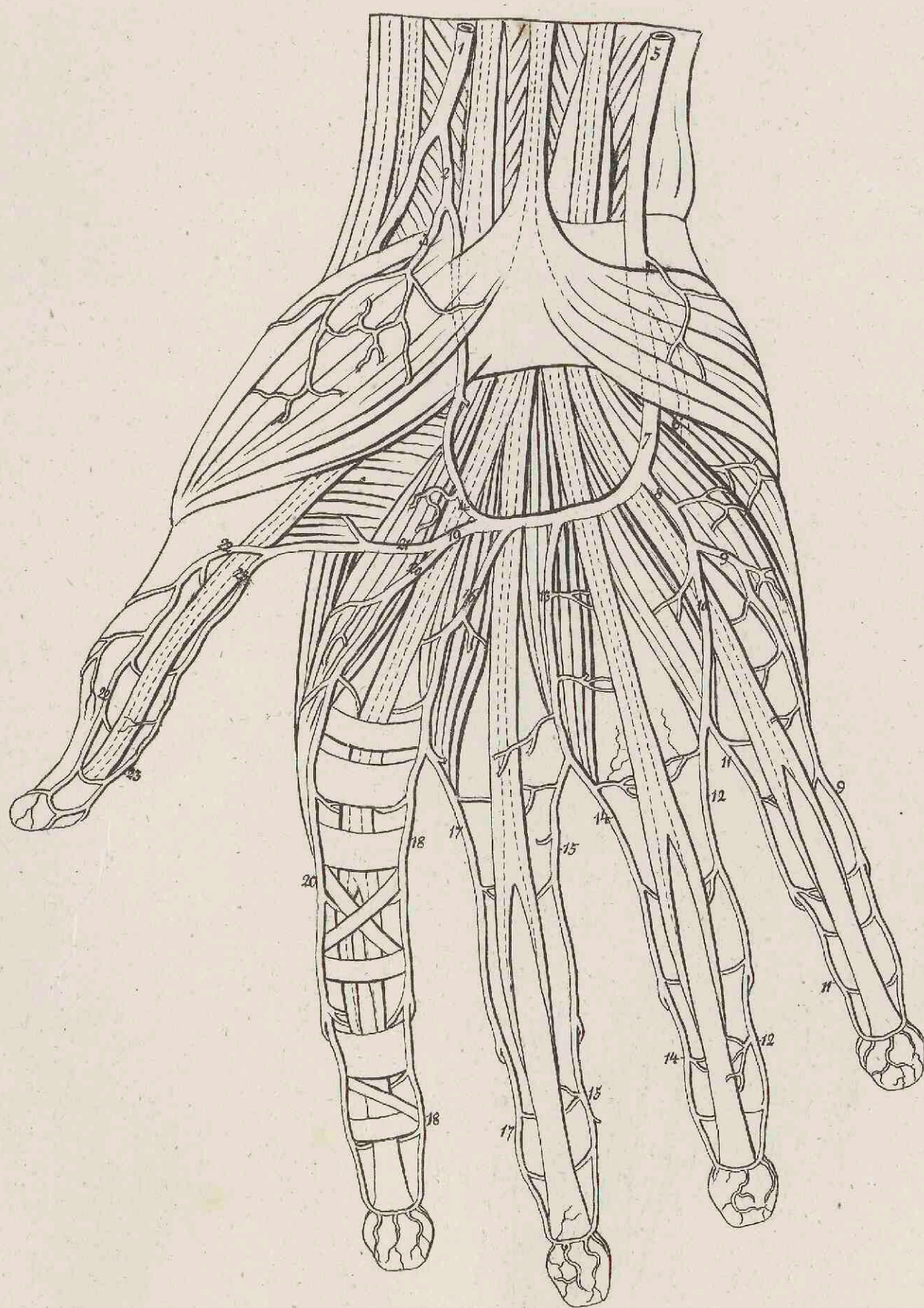

Fig. 2.

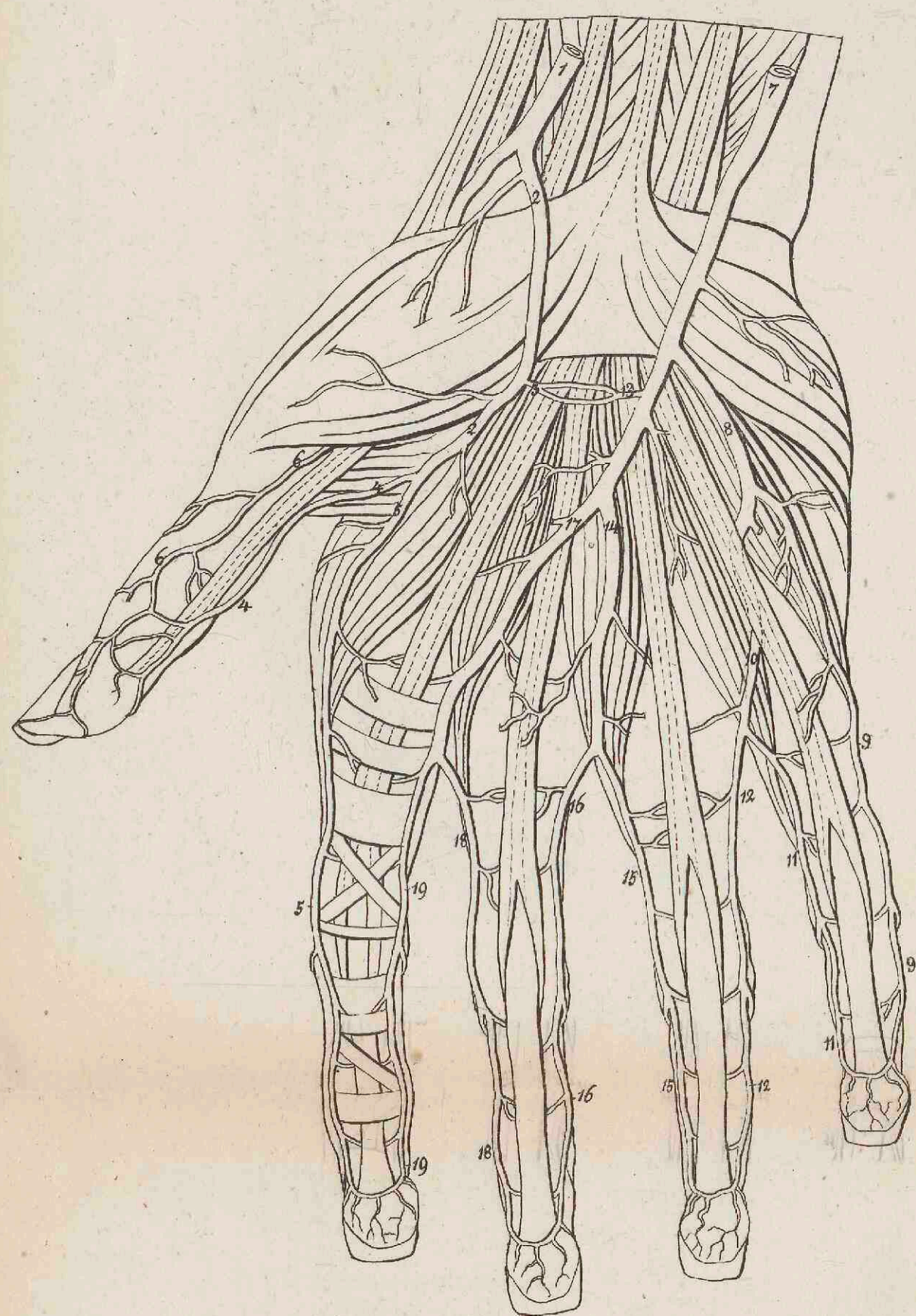

Fig. 4.

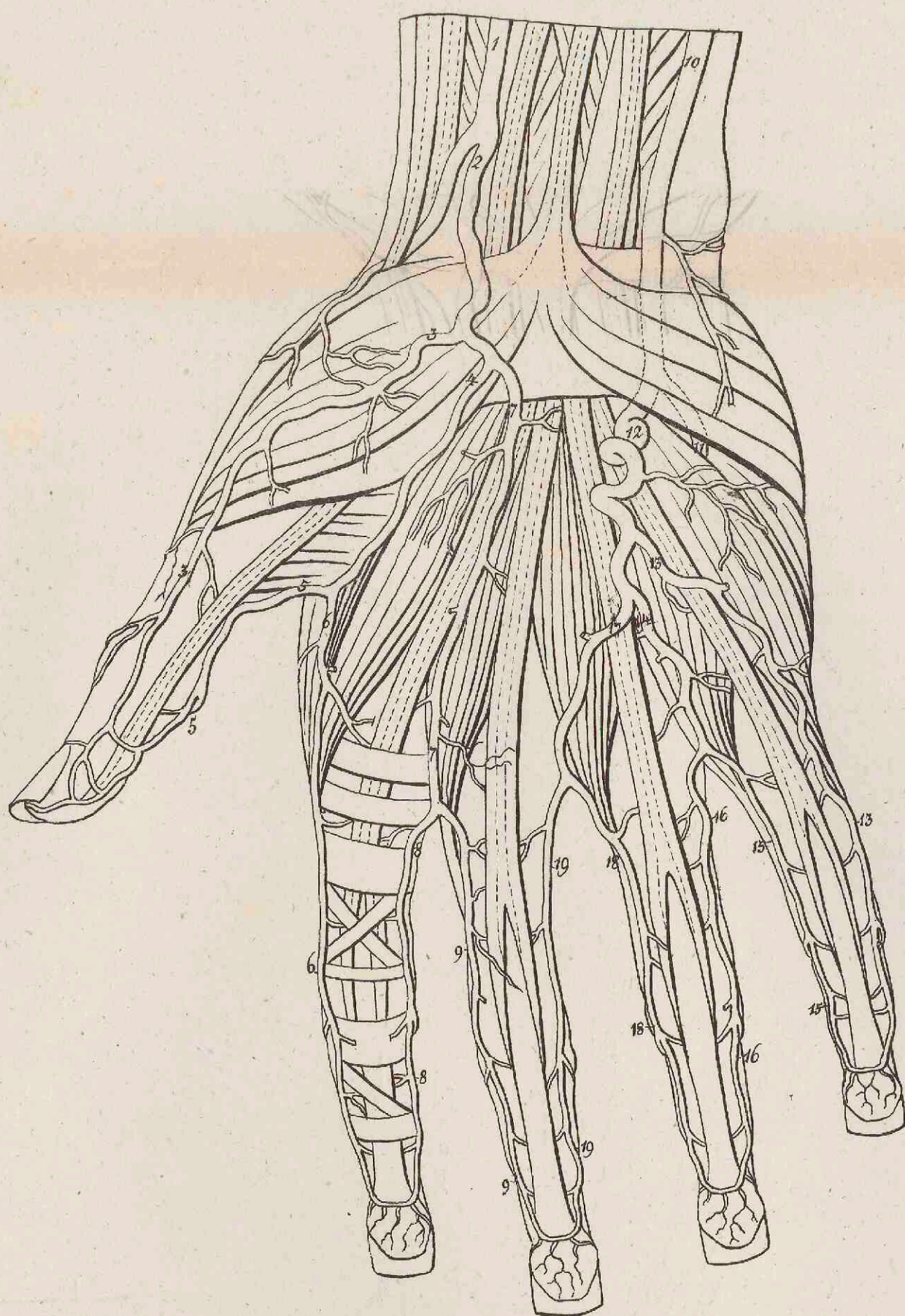

Fig. 3.

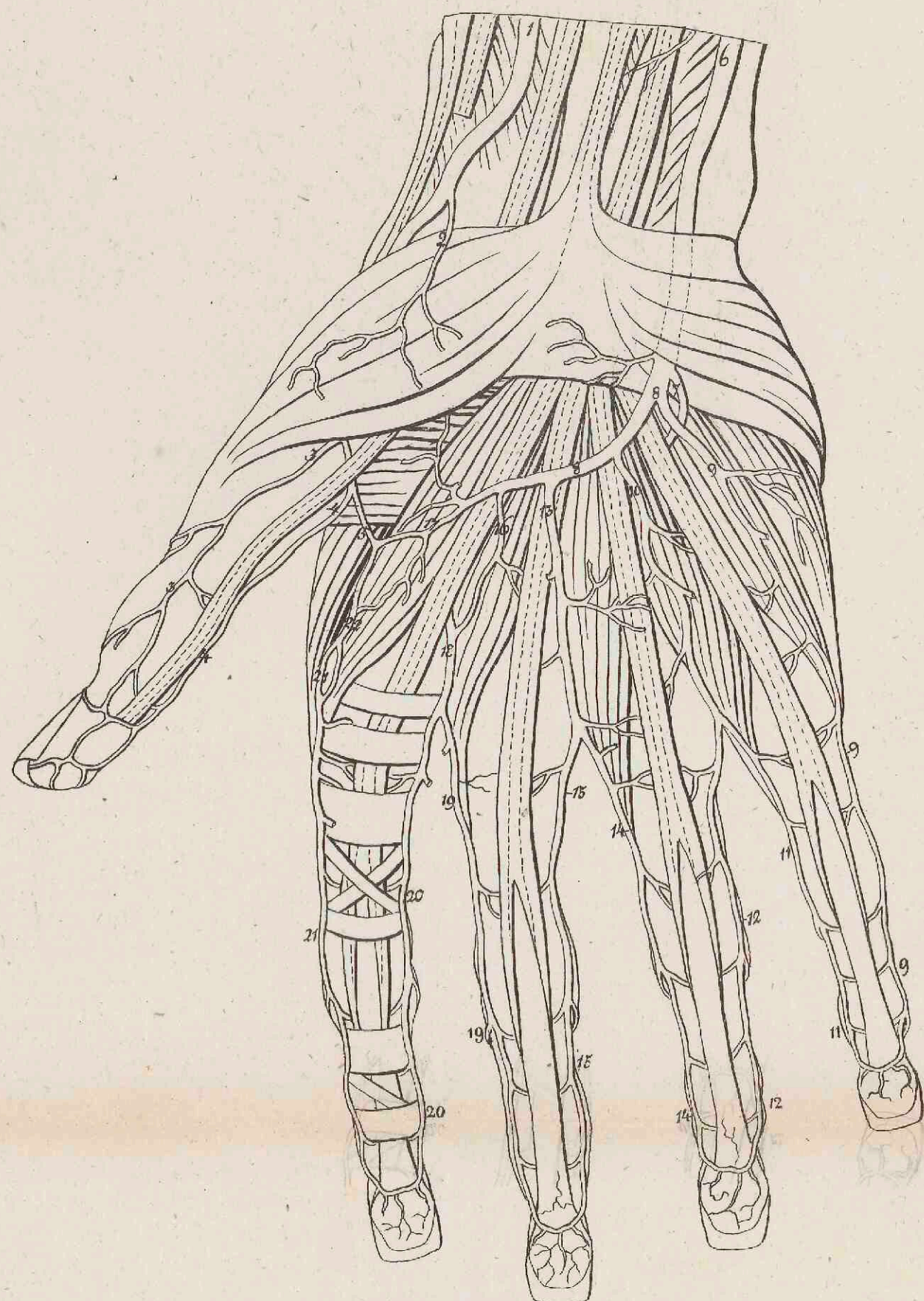

Fig. 5.

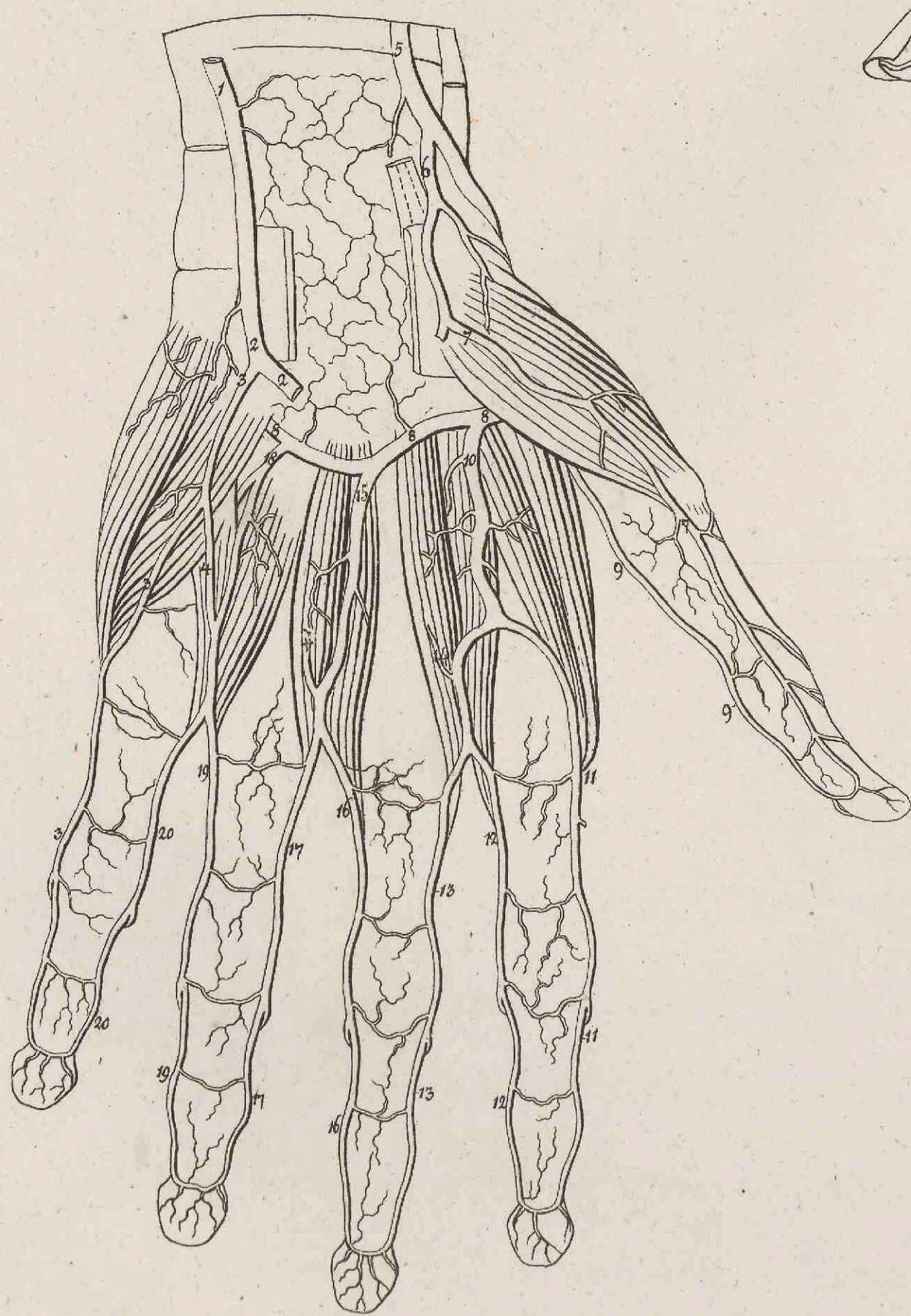

Fig. 6.

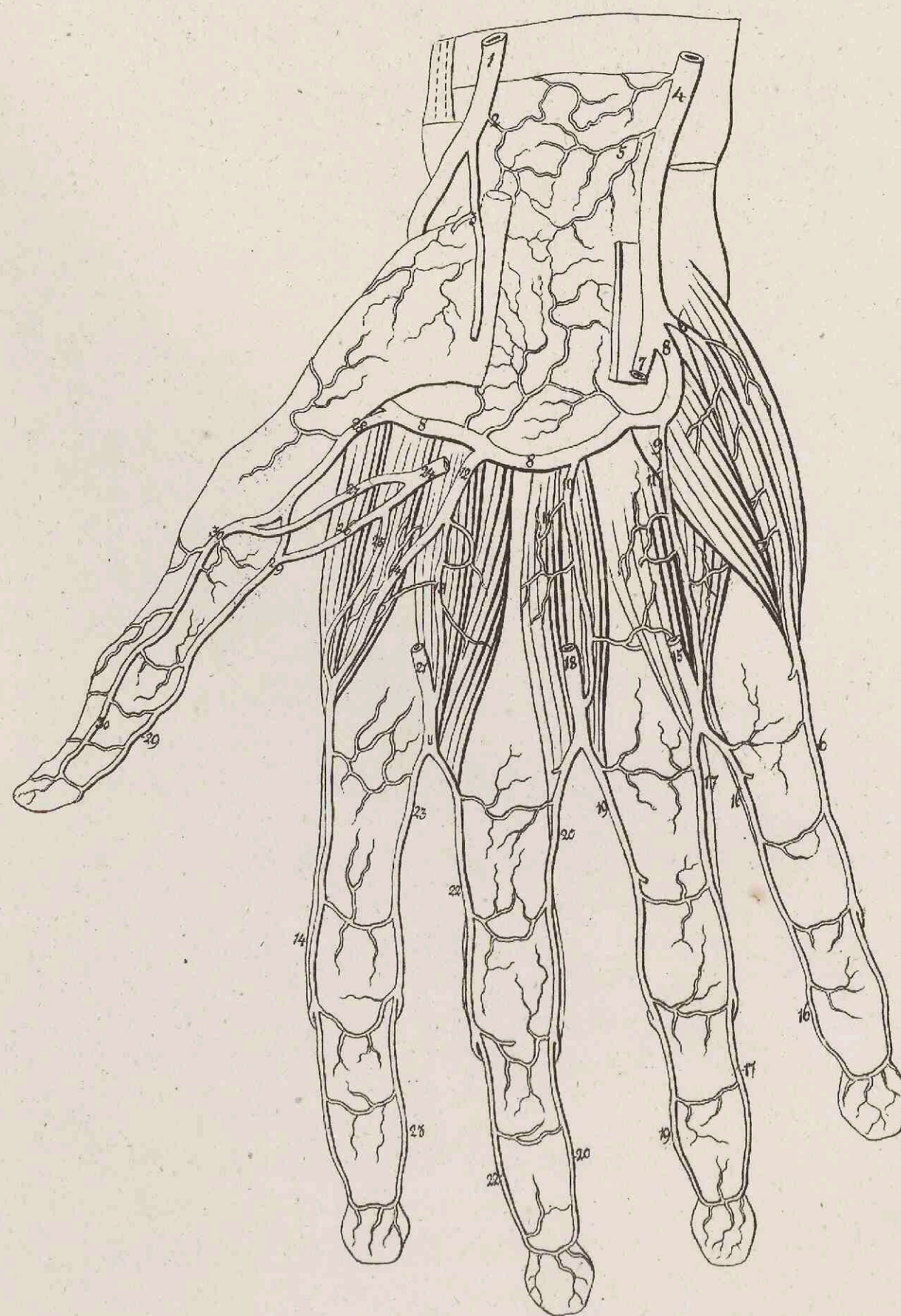

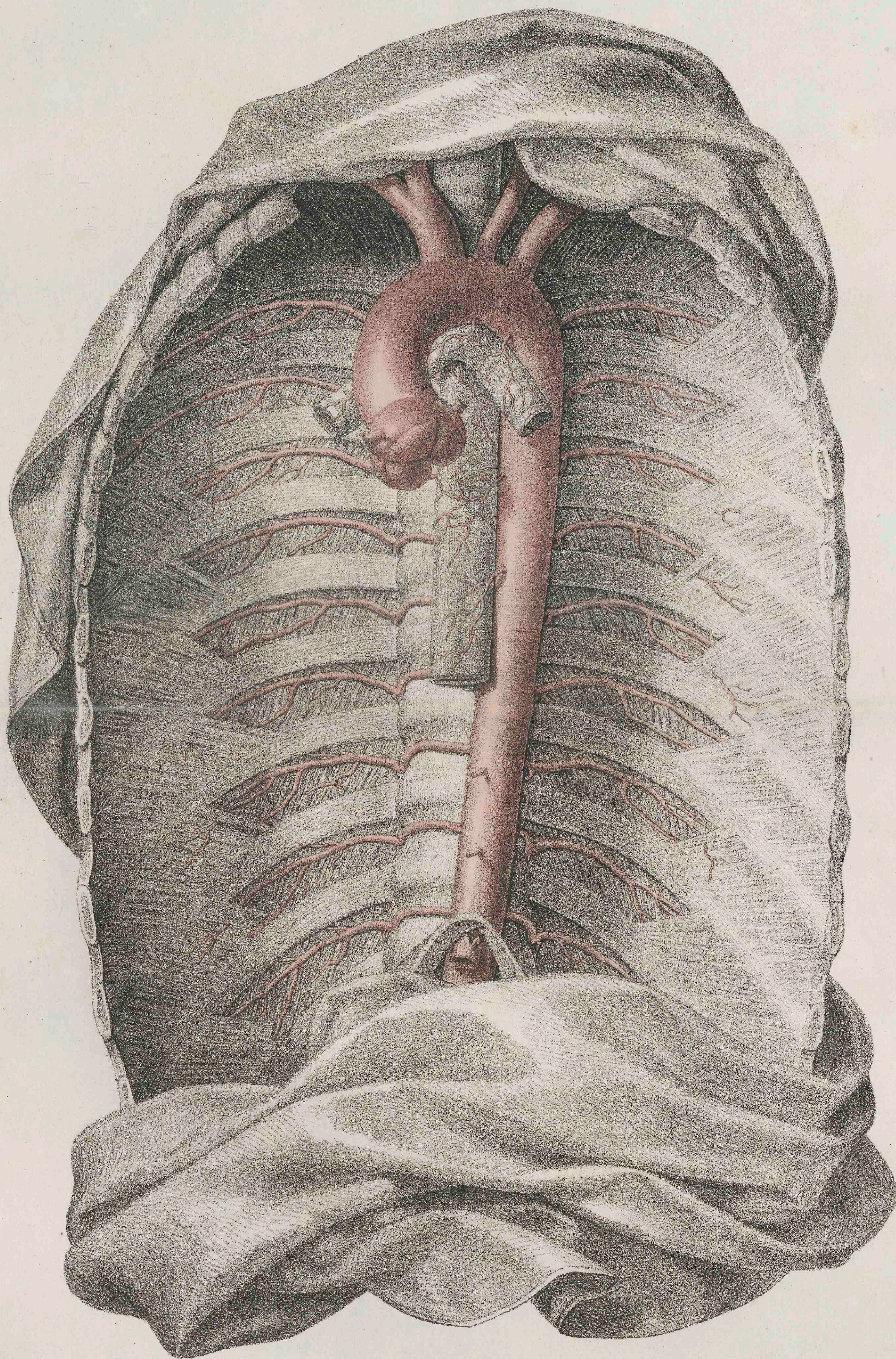

FRIDERICI TIEDEMANN TABULAE ARTERIARUM.

Tab. XIX.

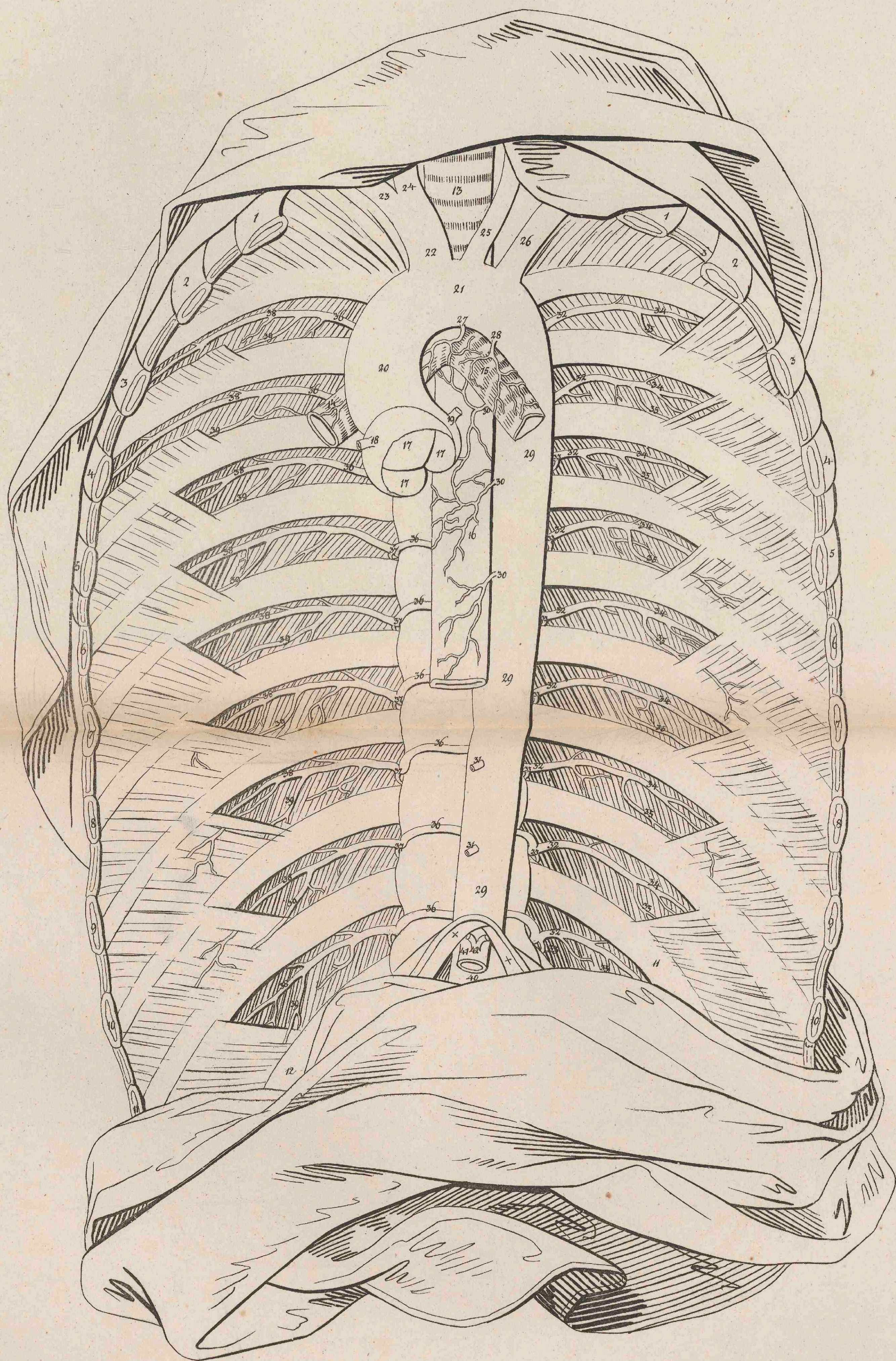

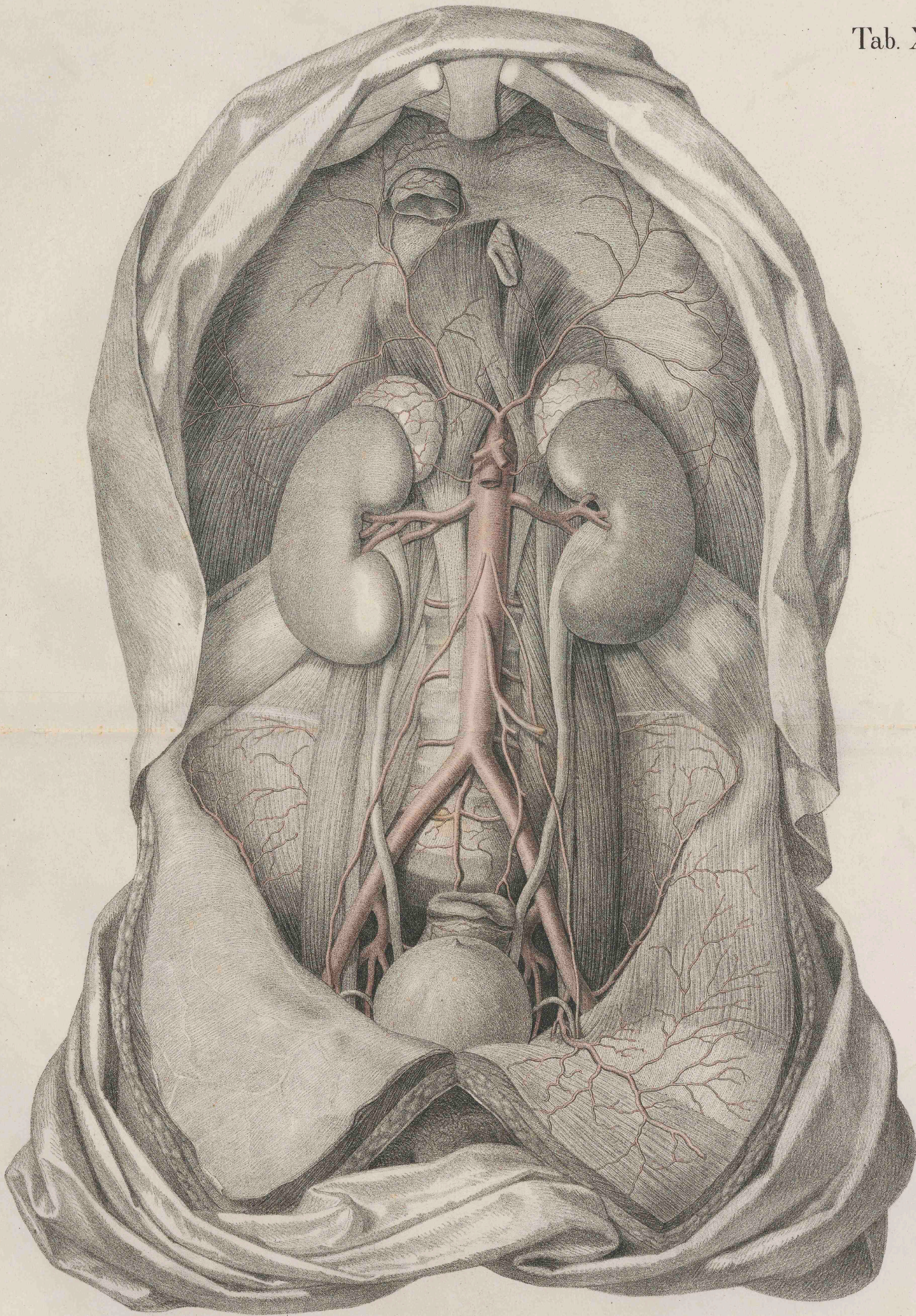

FRIDERICI TIEDEMANN TABULAE ARTERIARUM.

Tab. XX.





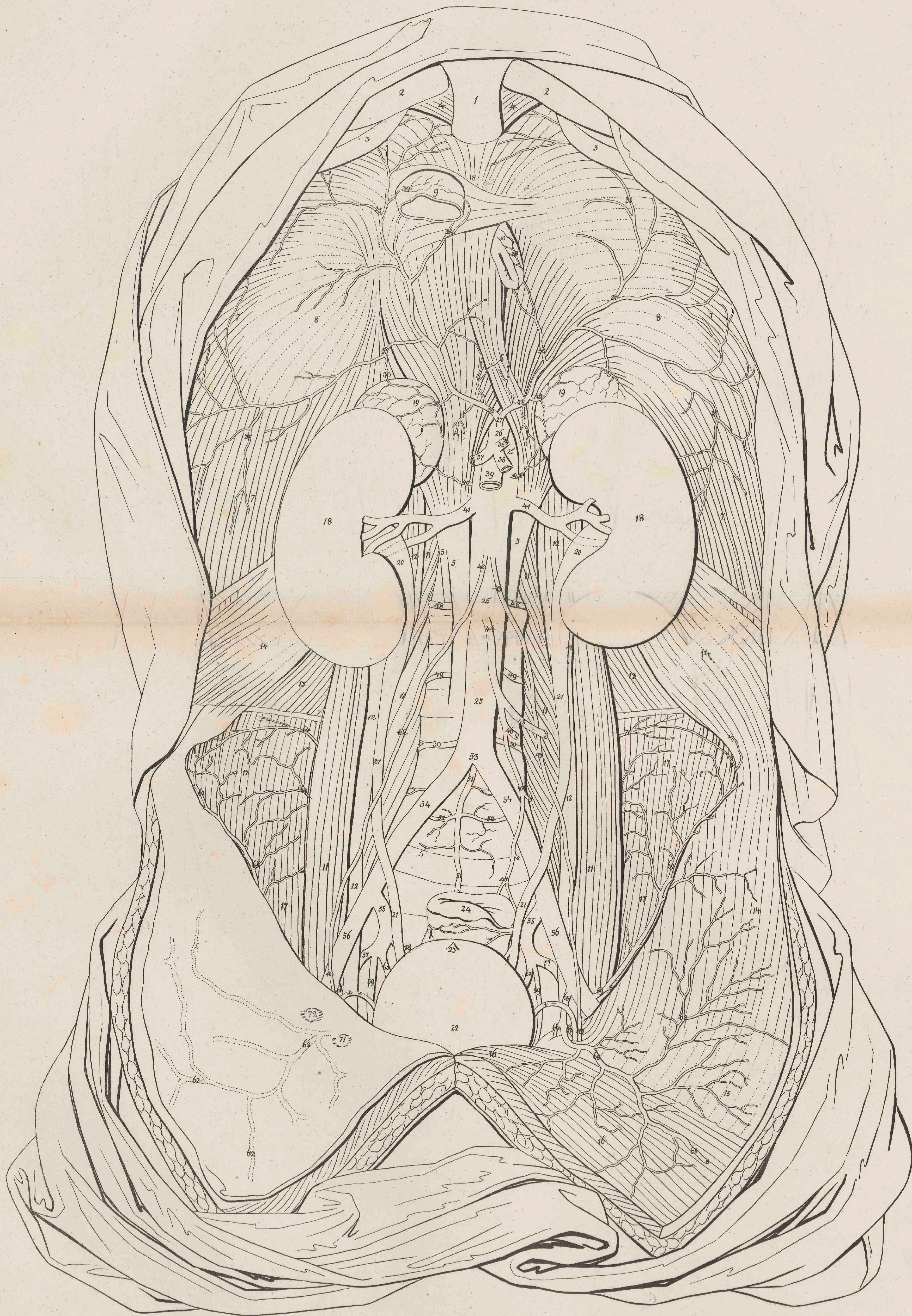

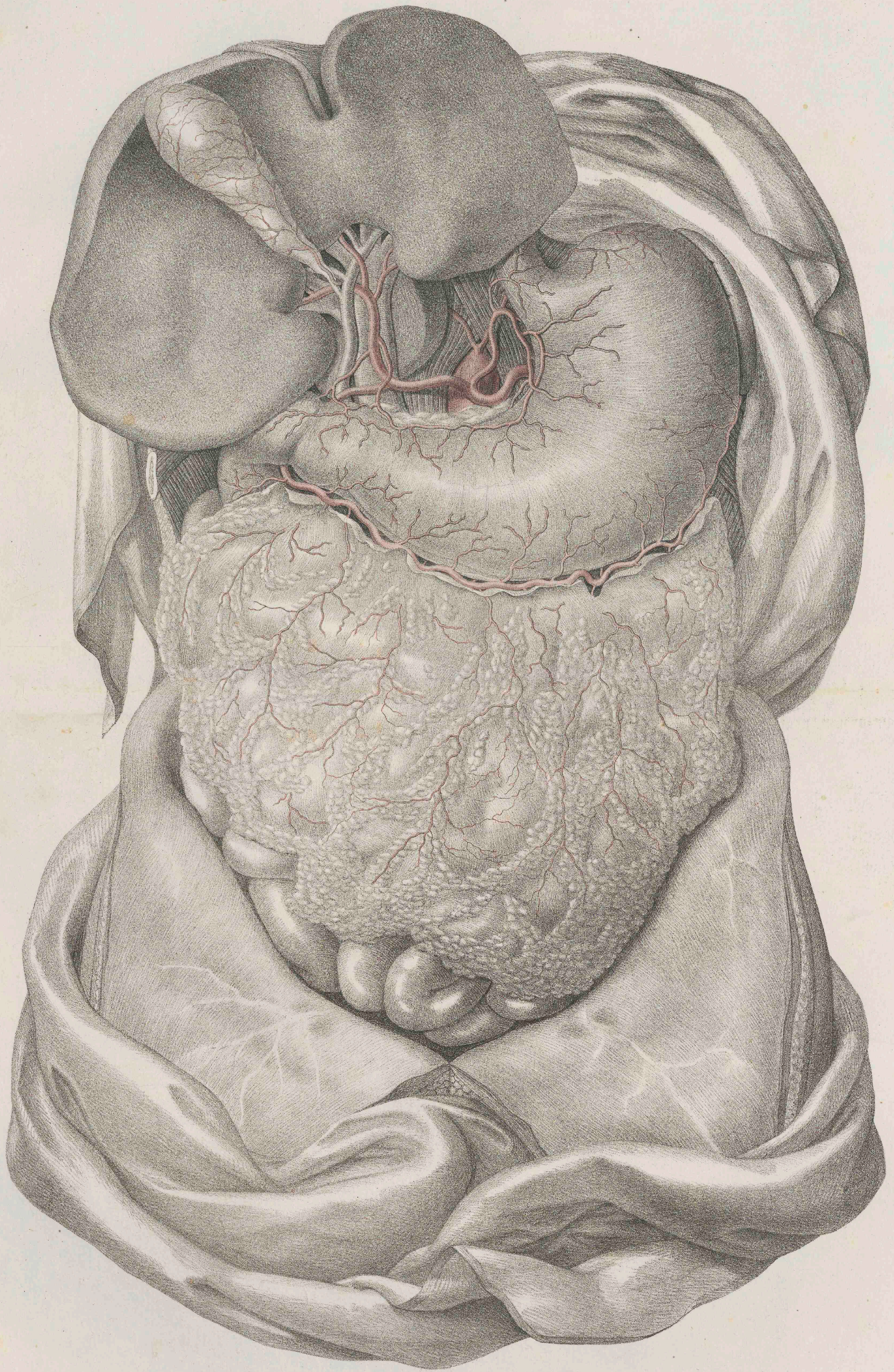

FRIDERICI TIEDEMANN TABULAE ARTERIARUM.

J. Roux ad naturam del.

Ex officina lithogr. C. P. Mulleriana.

Tab. XXI.



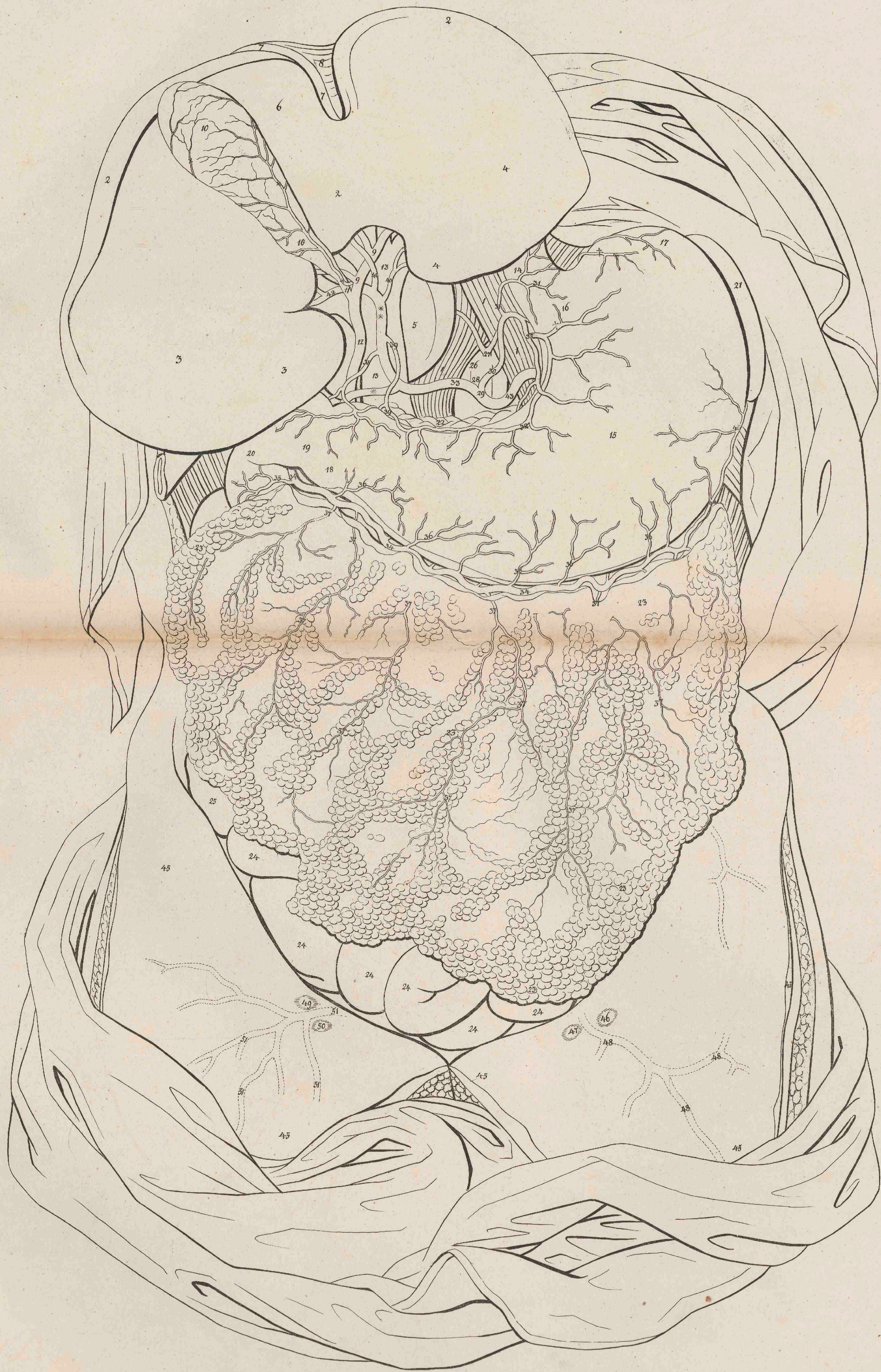

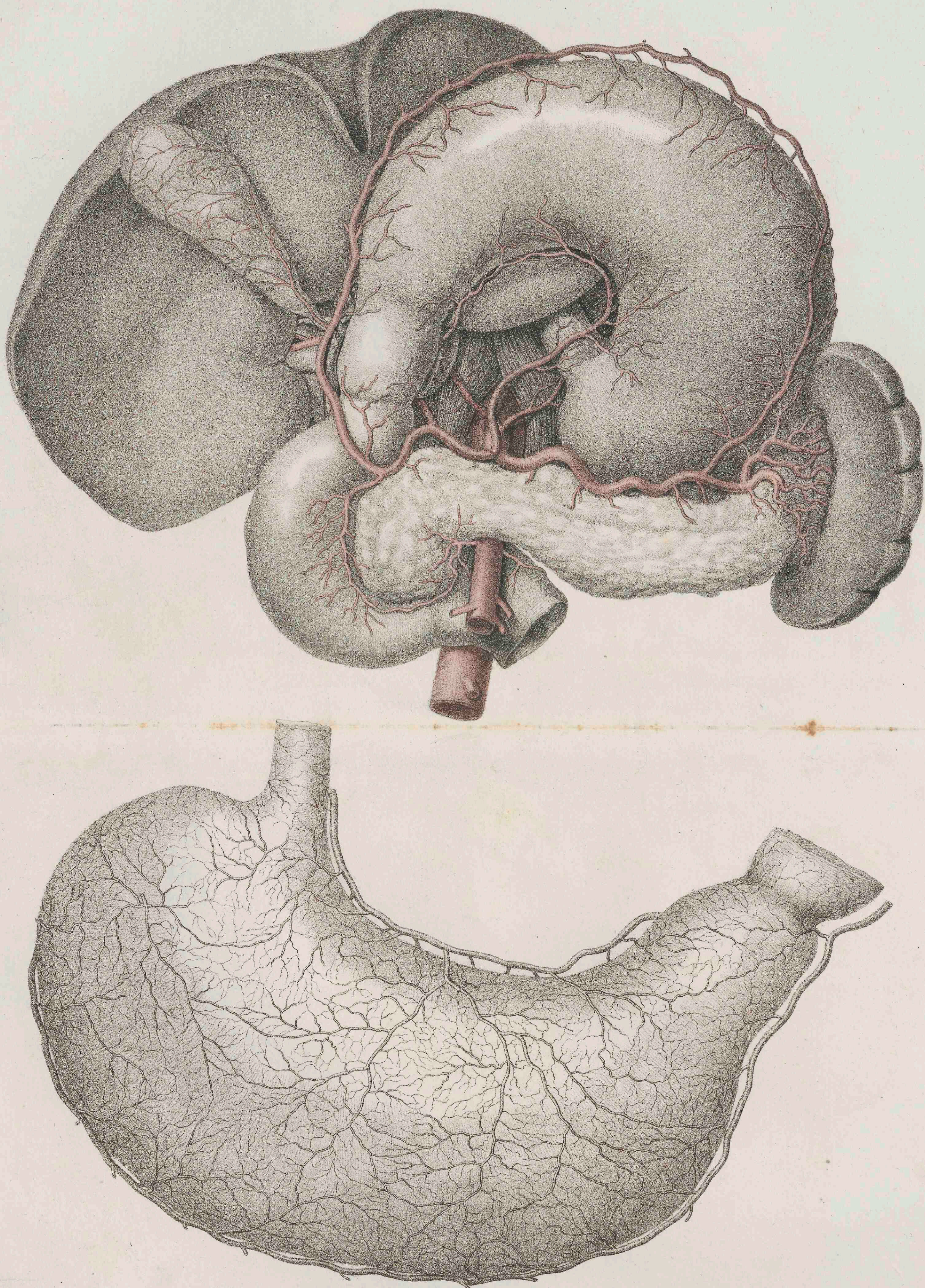

FRIDERICI TIEDEMANN TABULAE ARTERIARUM.

Fig. 1.



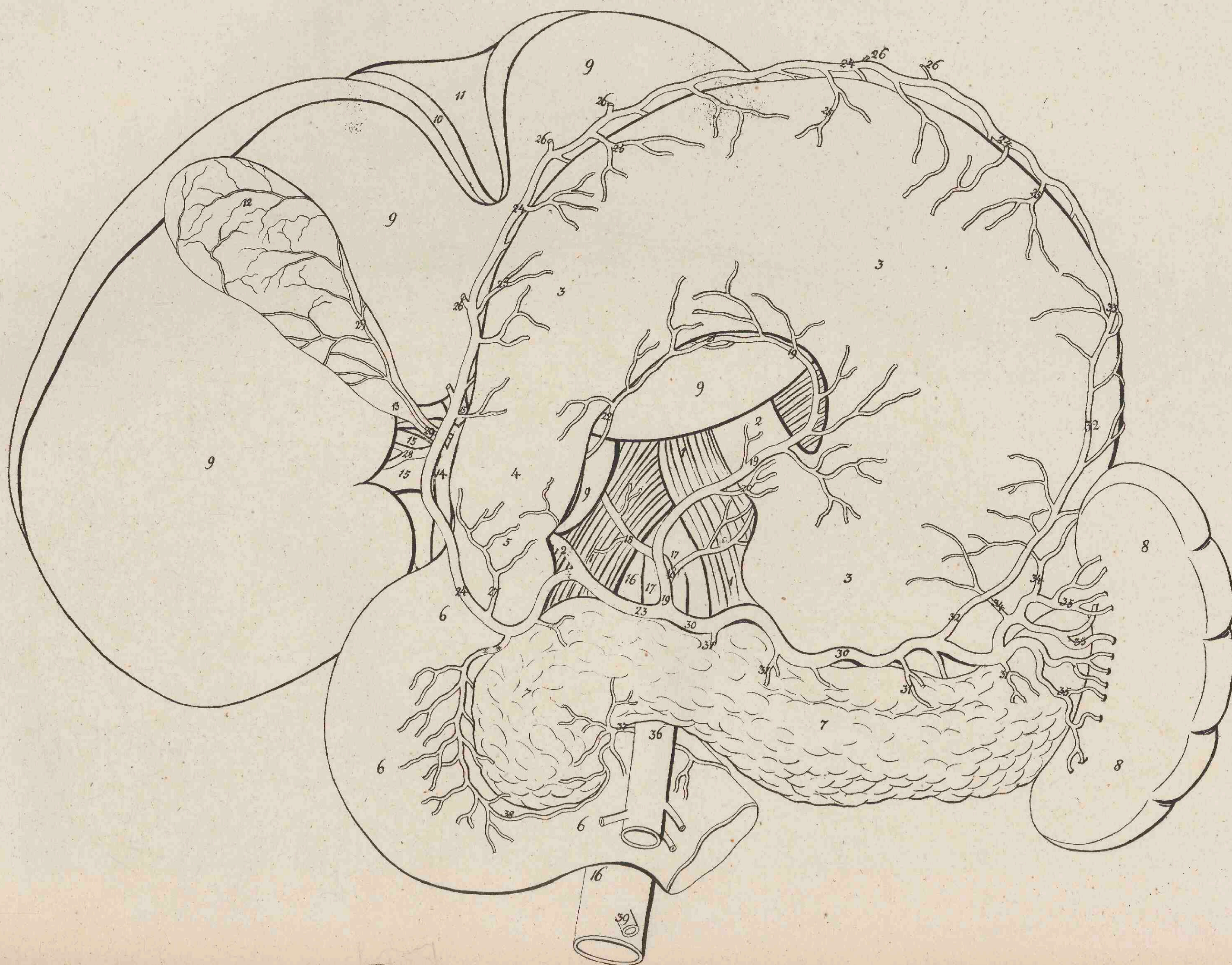

Fig. 2.

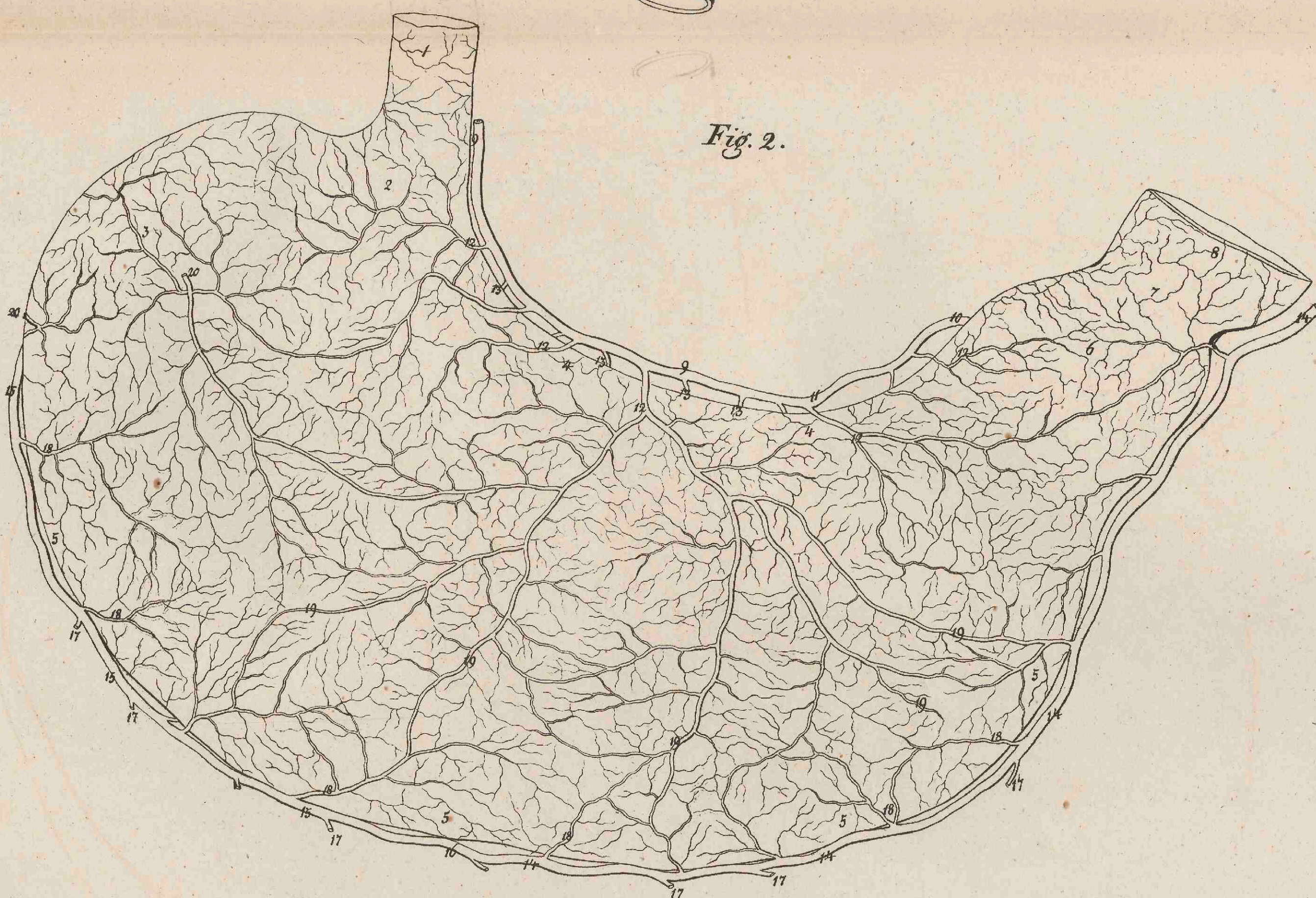

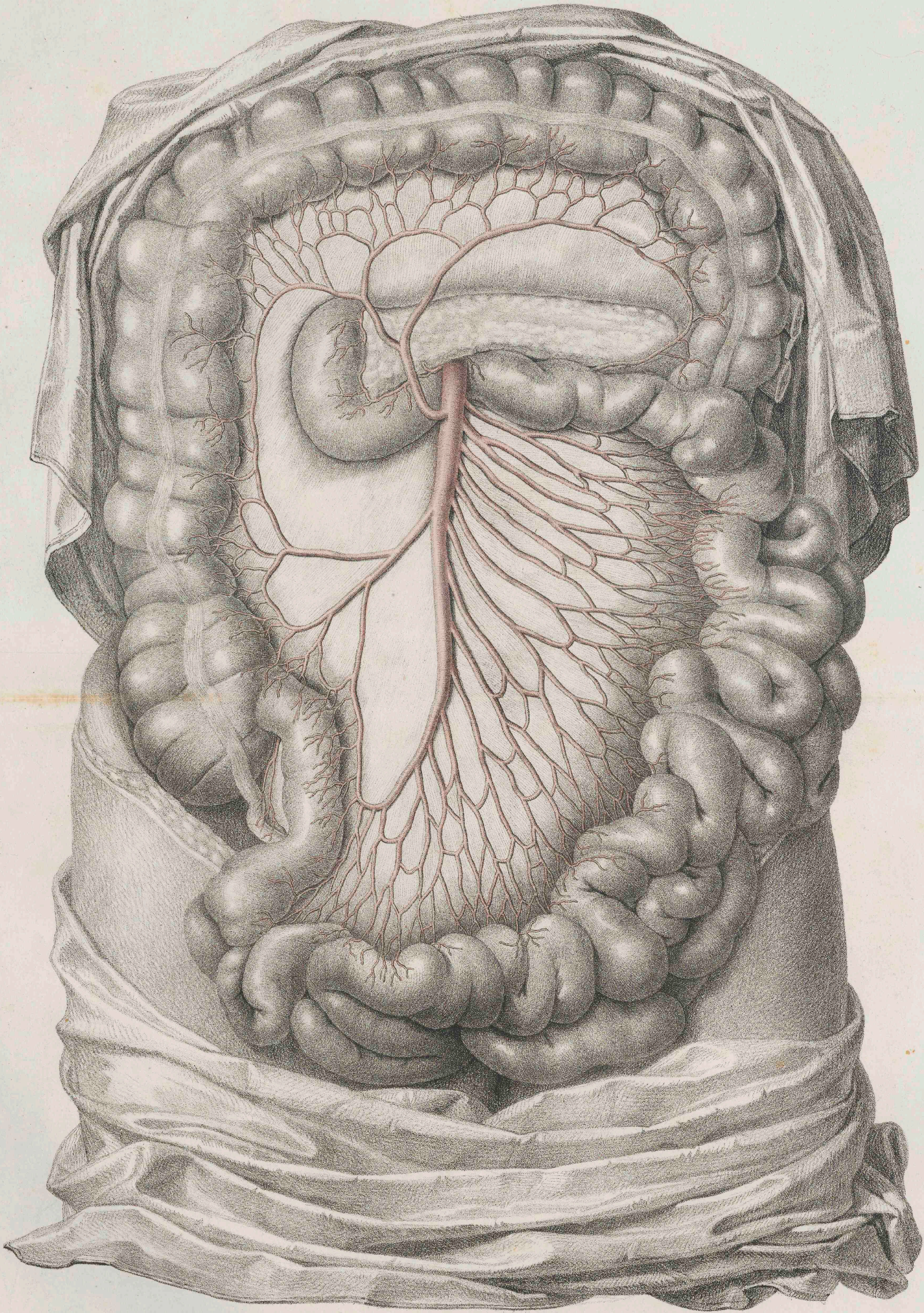

FRIDERICI TIEDEMANN TABULAE ARTERIARUM.

J. Roux ad naturam del.

Ex officina lithogr. C.F. Mulleriana.



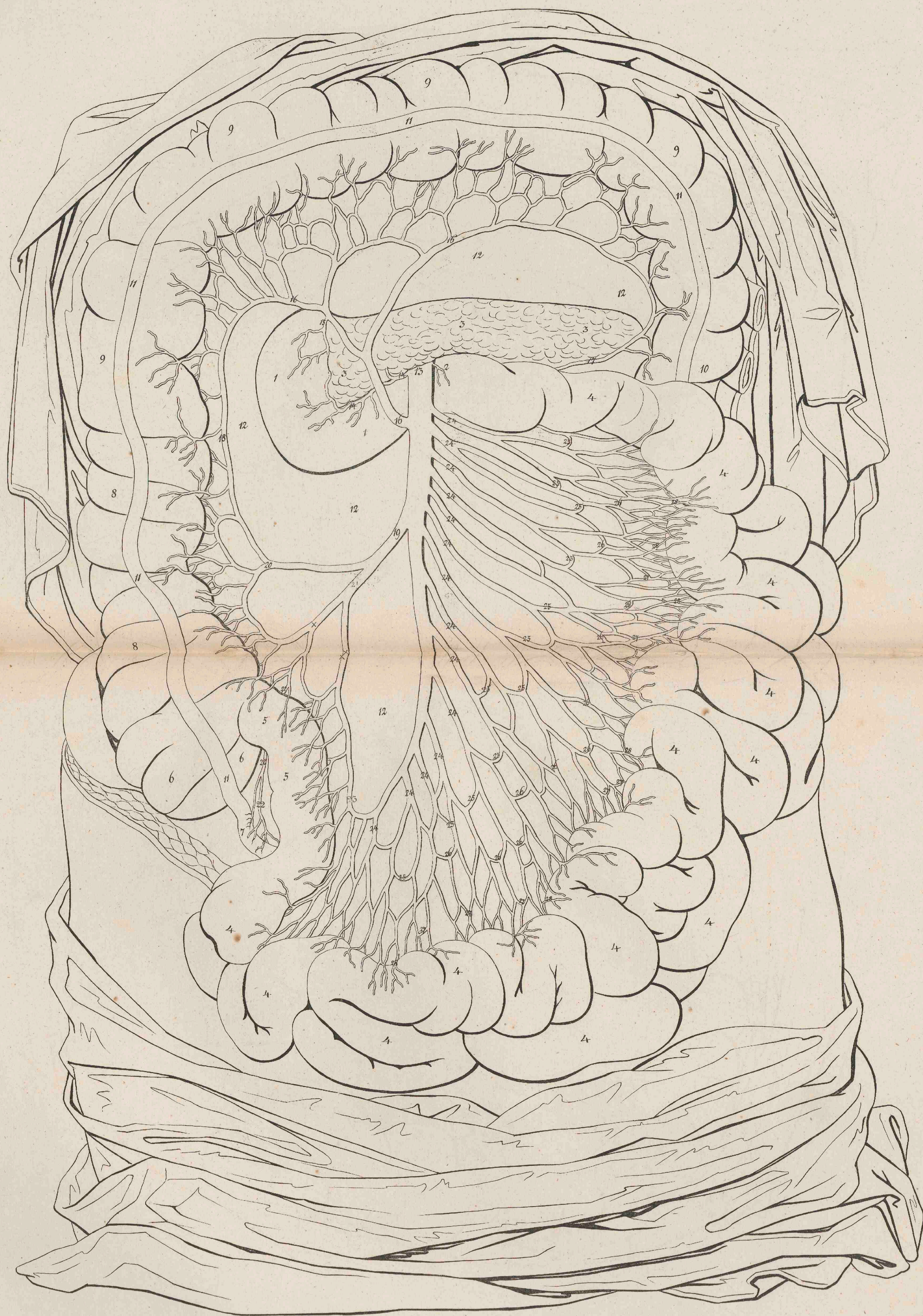

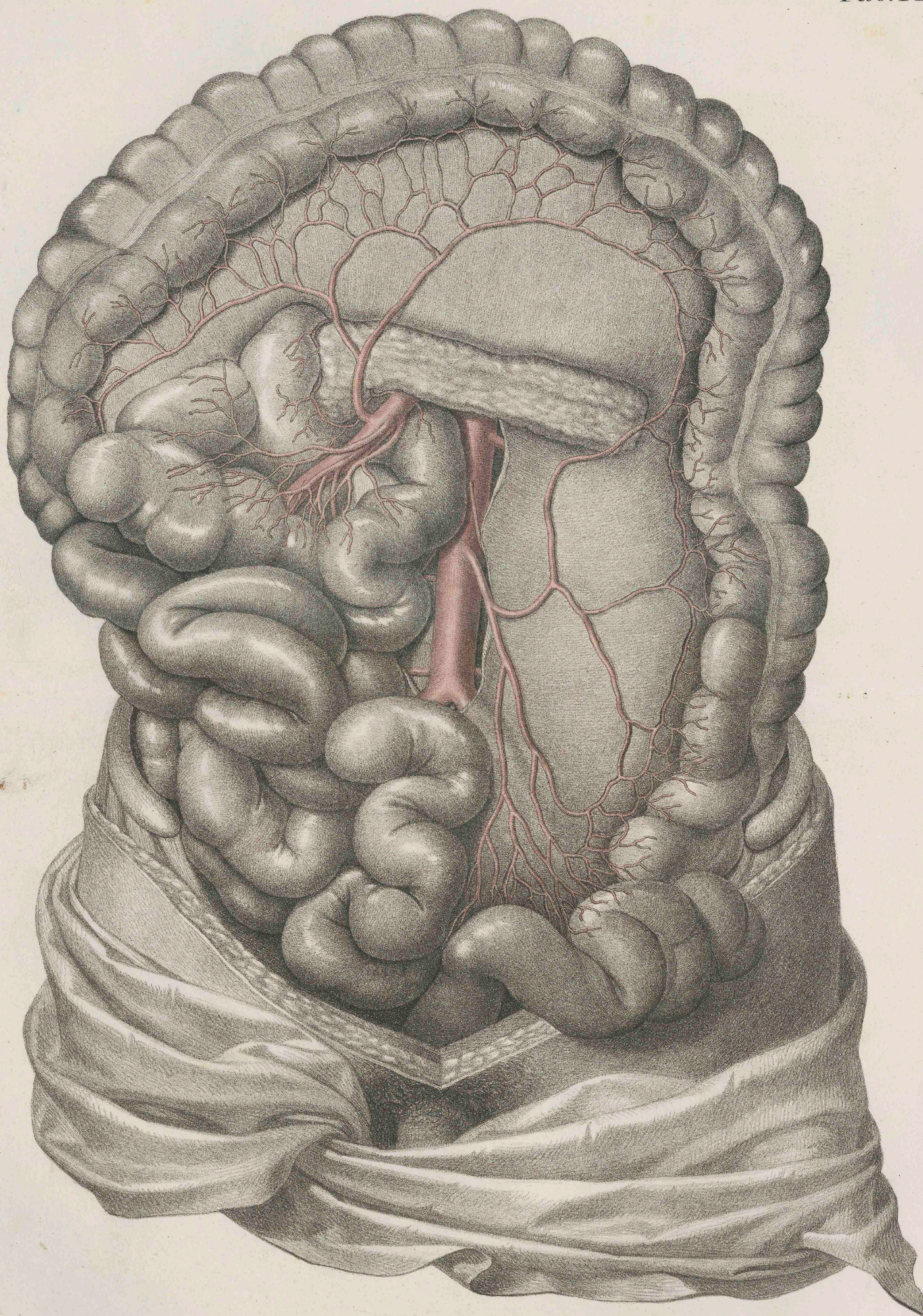

FRIDERICI TIEDEMANN TABULAE ARTERIARUM.

J. Roux ad naturam del.

Ex officina lithogr. C.F. Mülleriana.

Tab. XXIV.





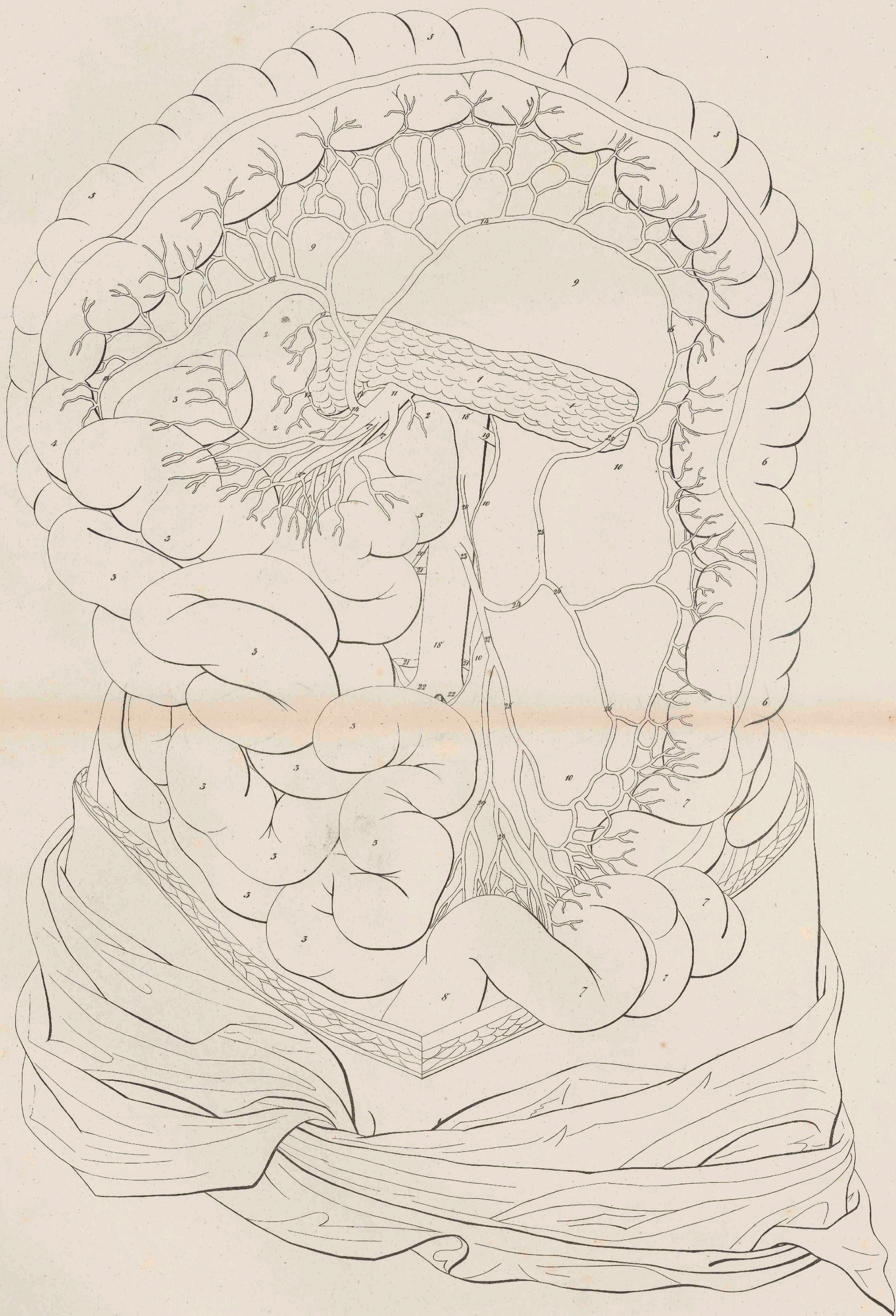

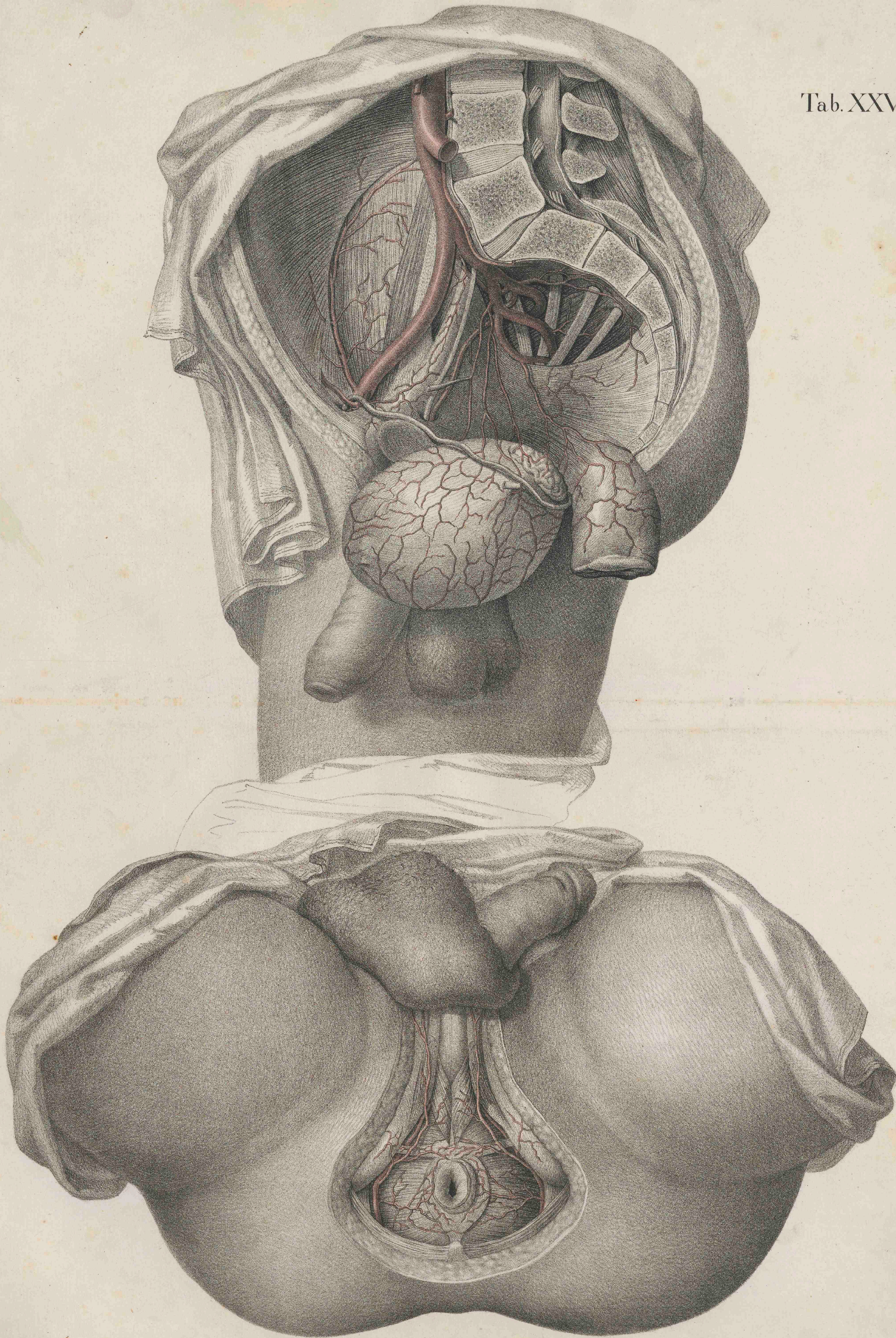

Tab. XXV.

Fig. I.

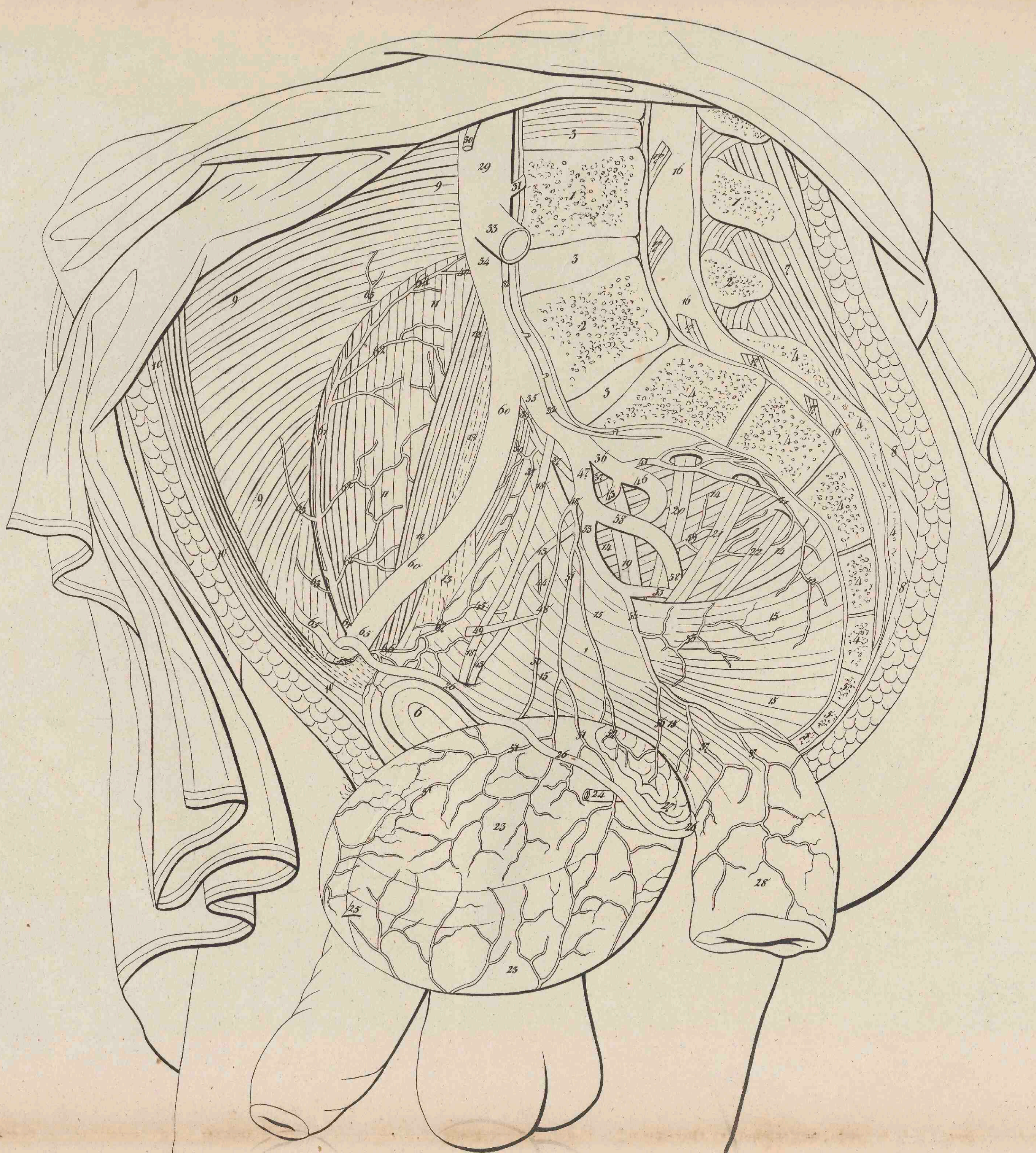

Fig. II.





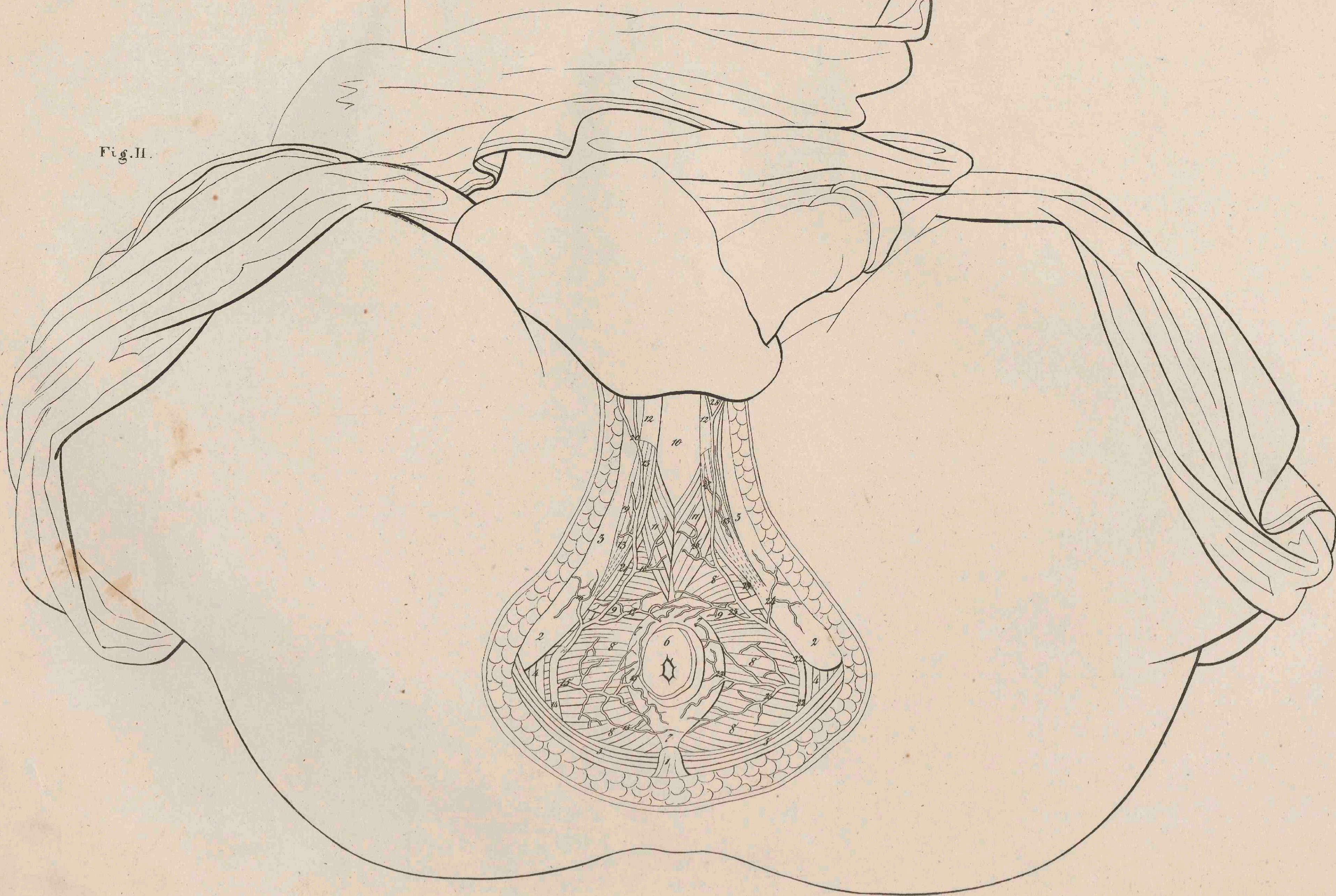

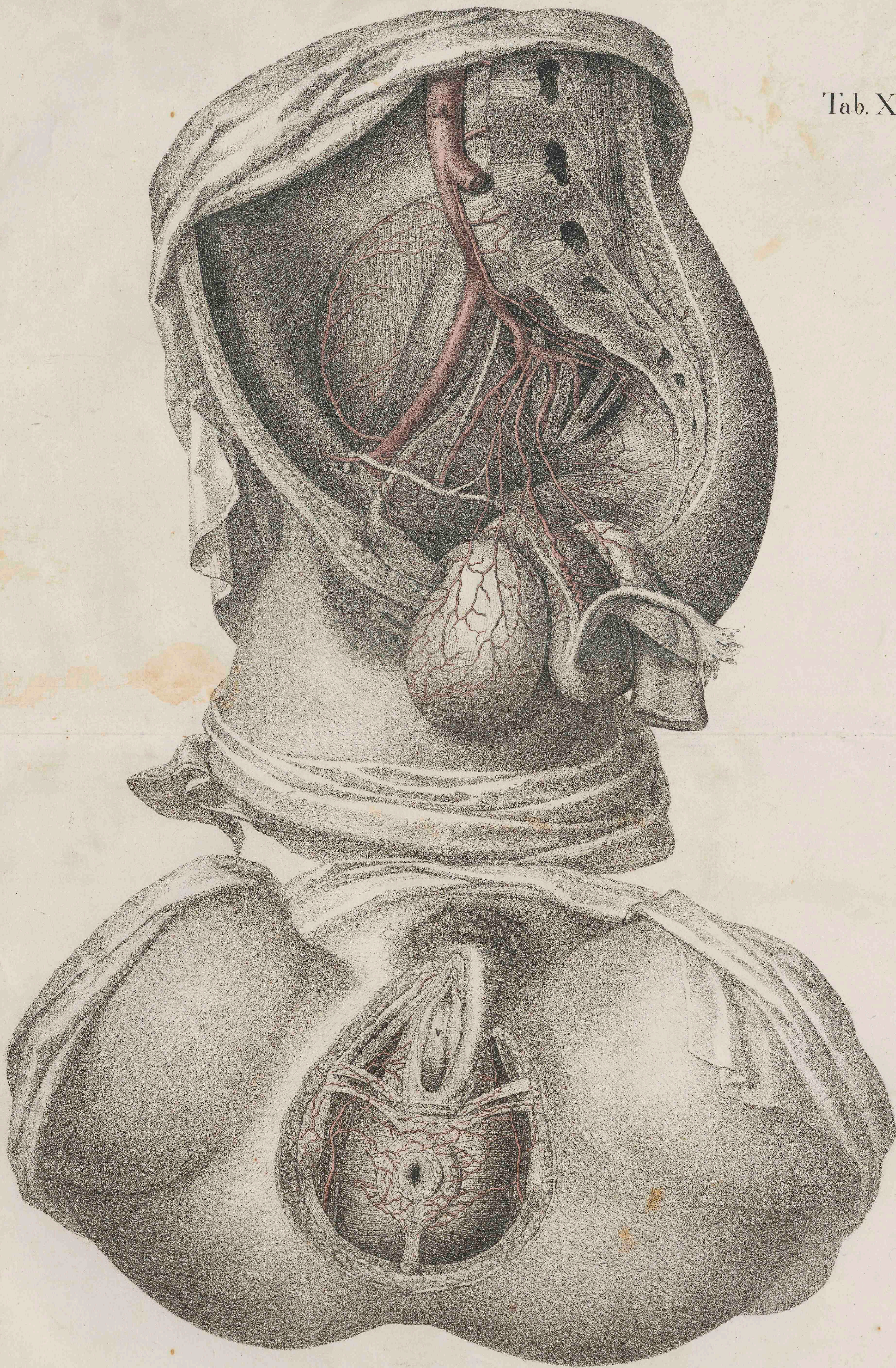

Tab. XXVI.

Fig. 1.

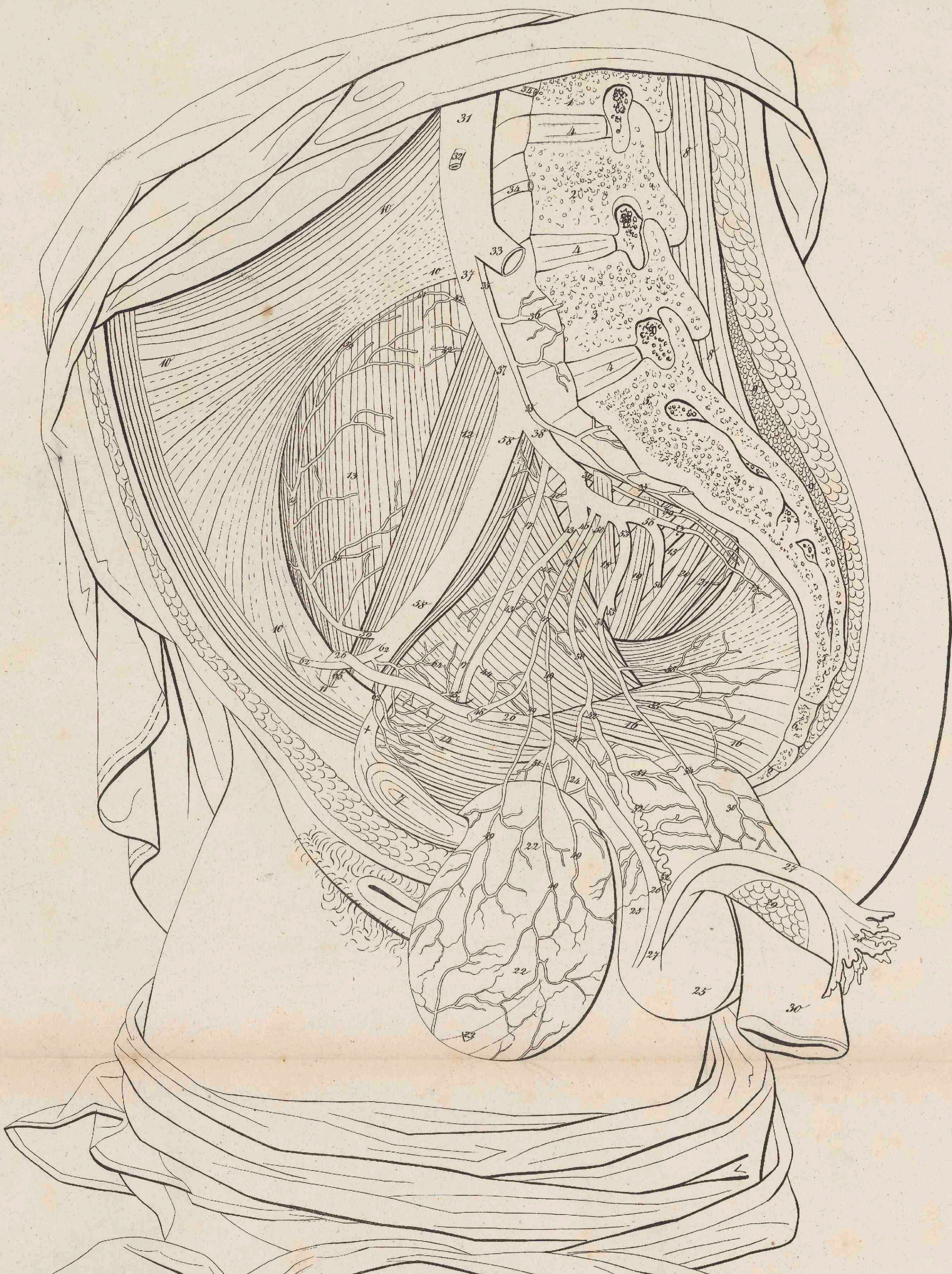

Fig. 2.

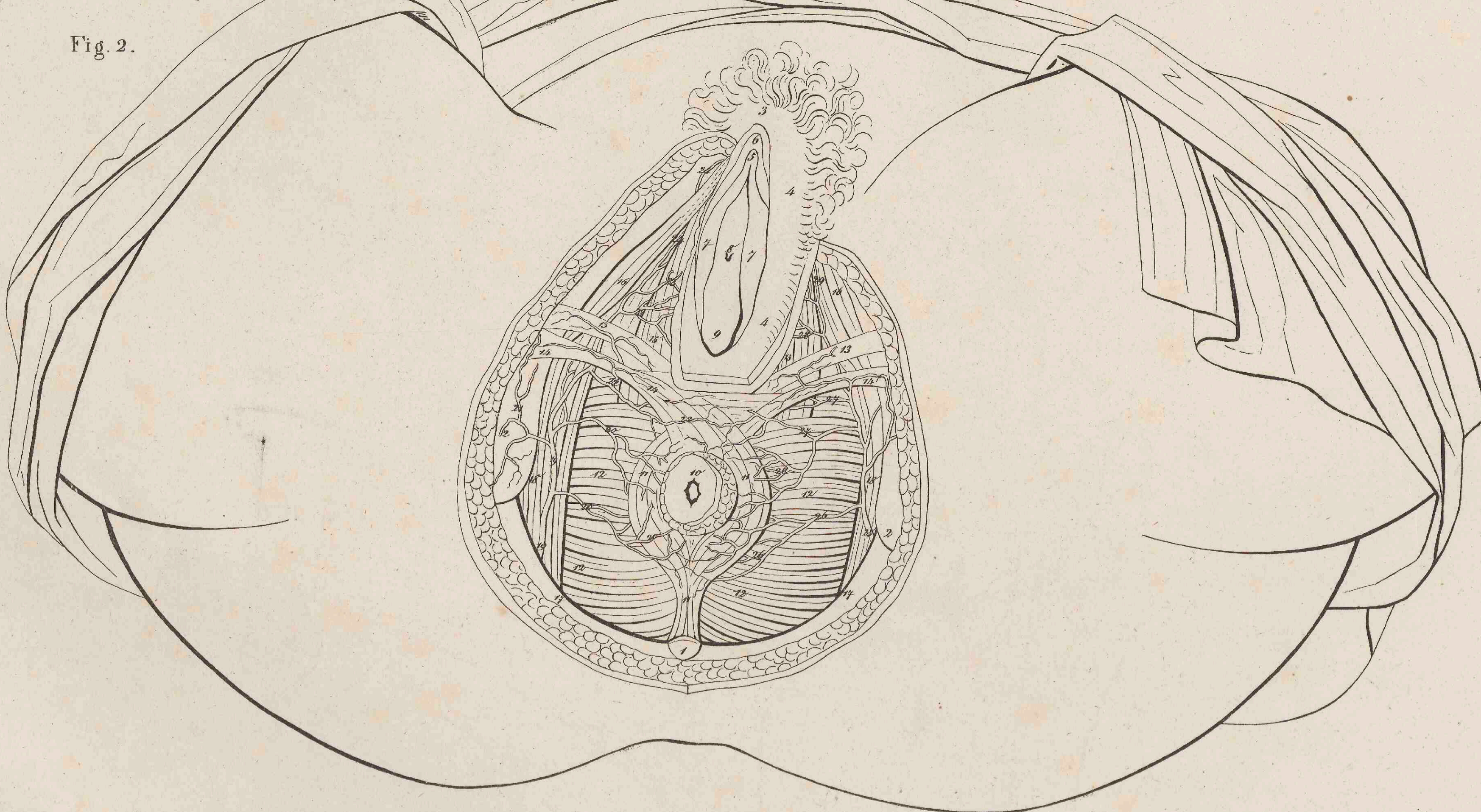

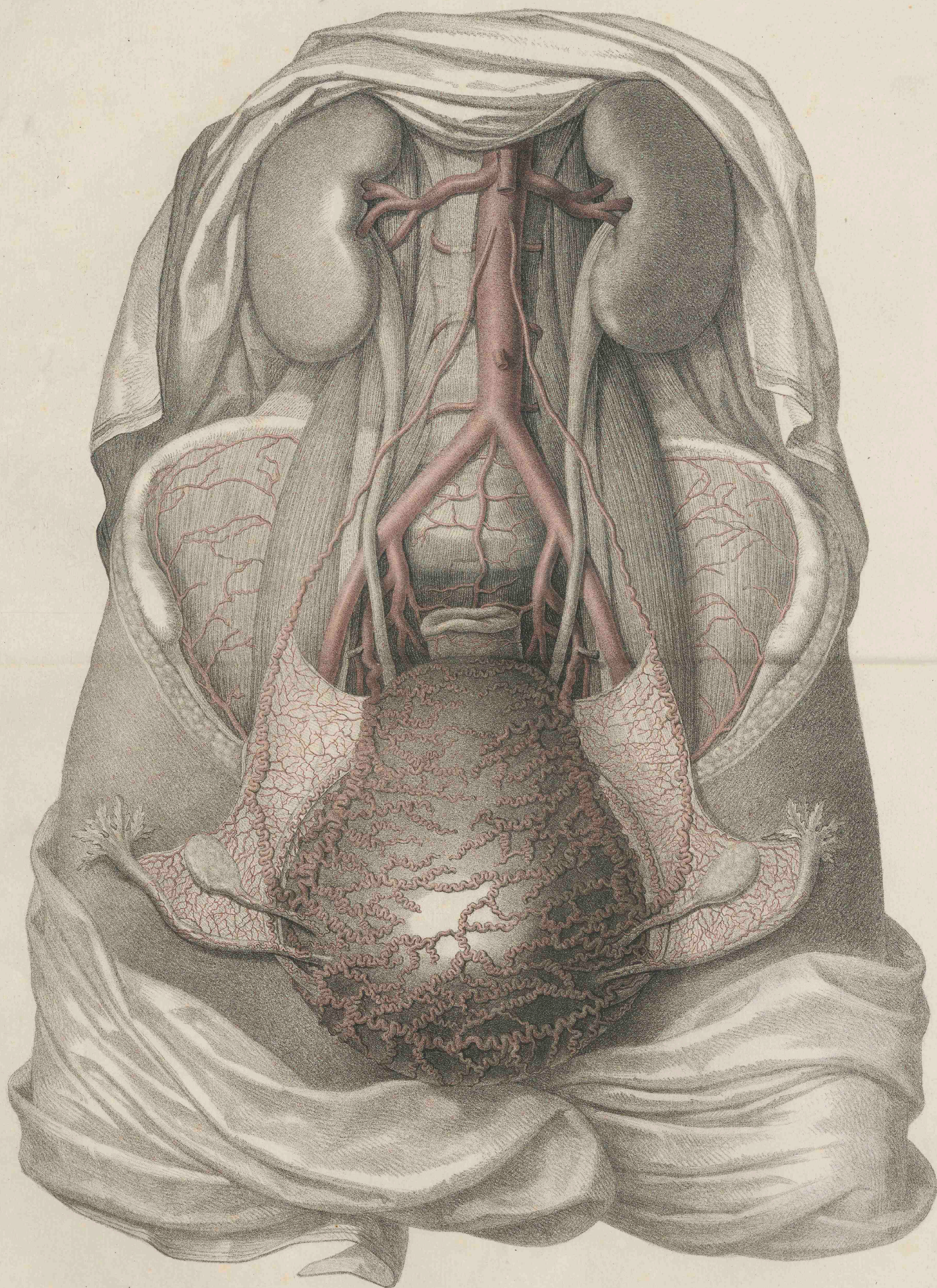

FRIDERICI TIEDEMANN TABULAE ARTERIARUM.

Tab. XXVII.





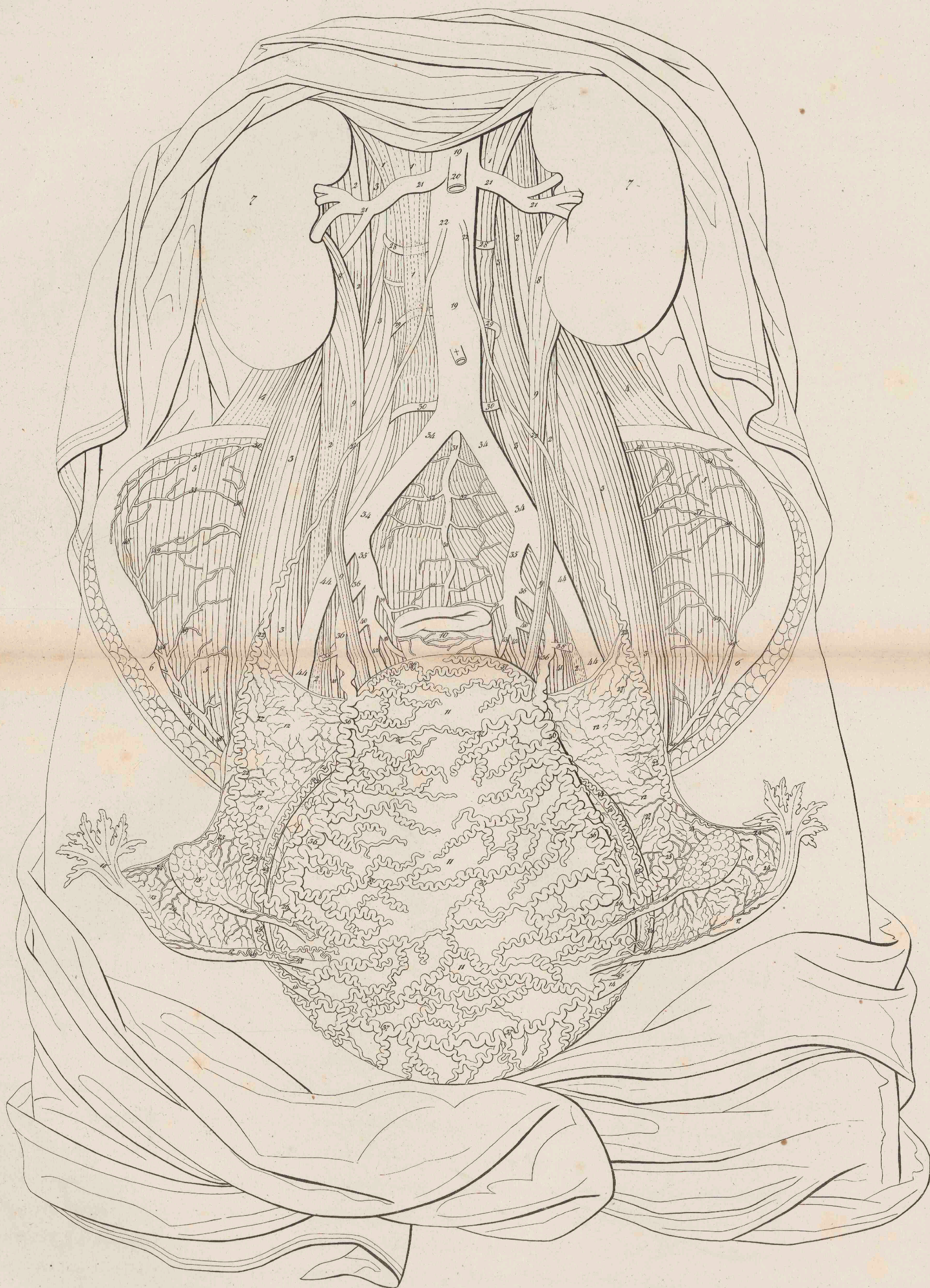

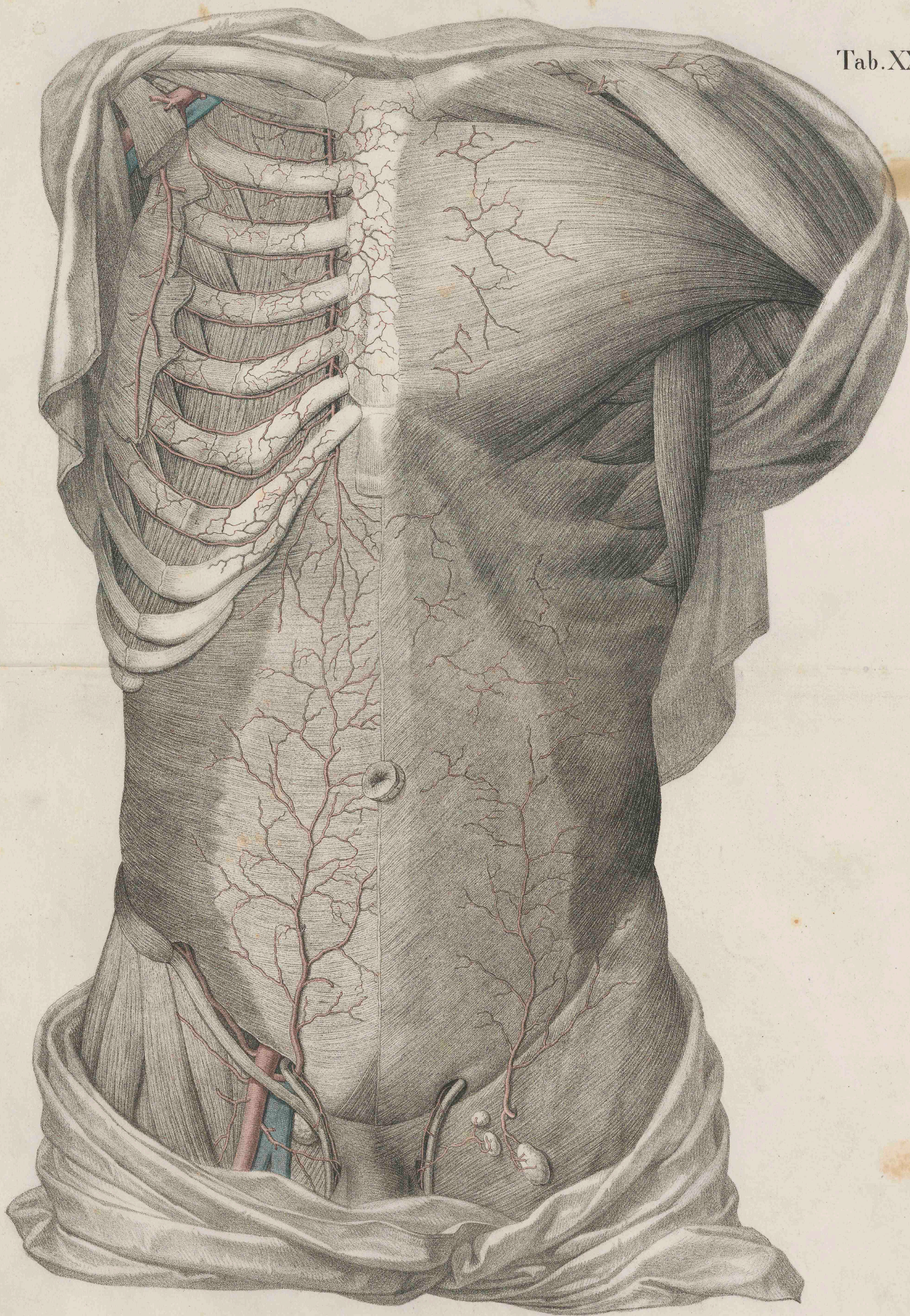

FRIDERICI TIEDEMANN TABULAE ARTERIARUM.

Tab. XXVIII.



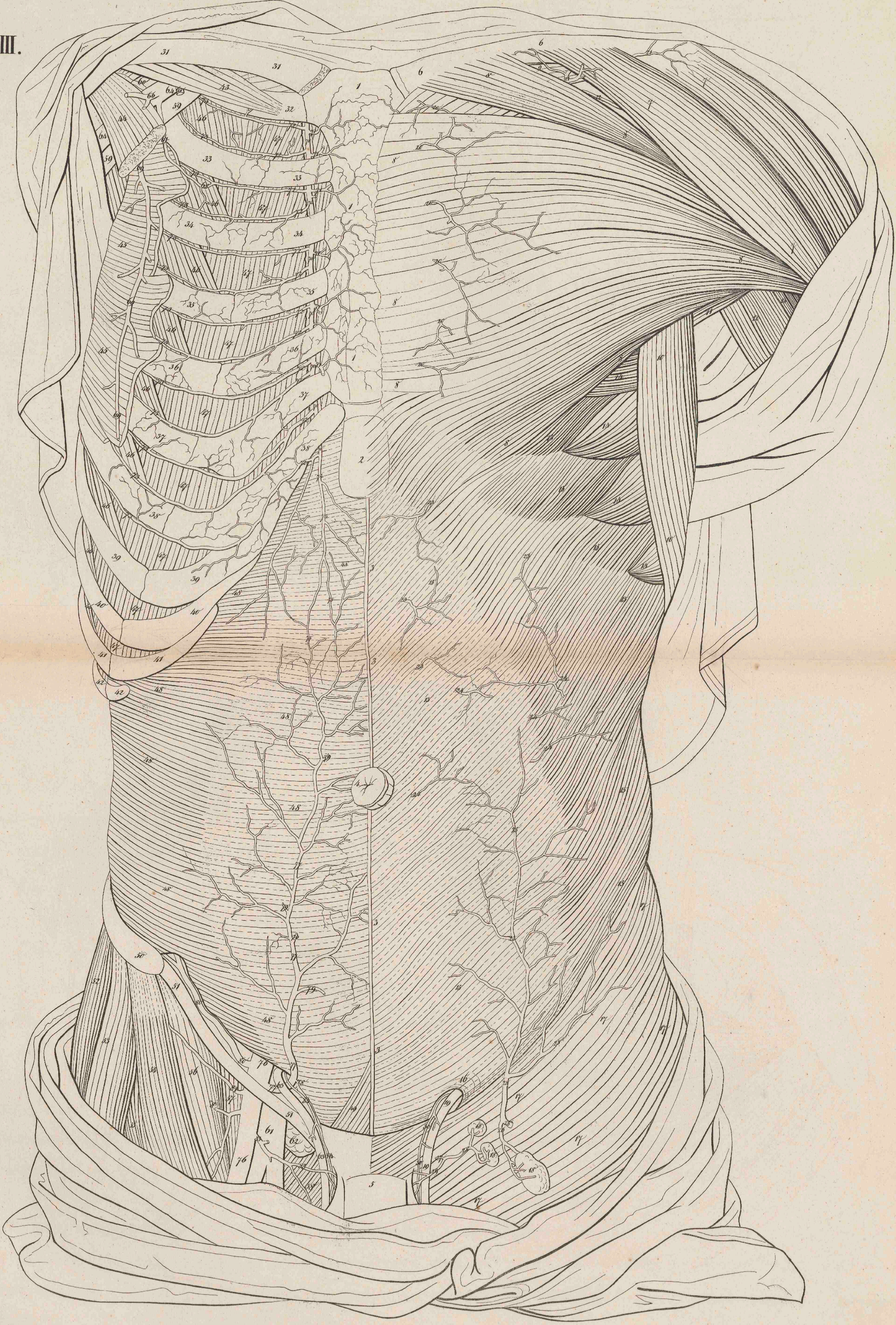

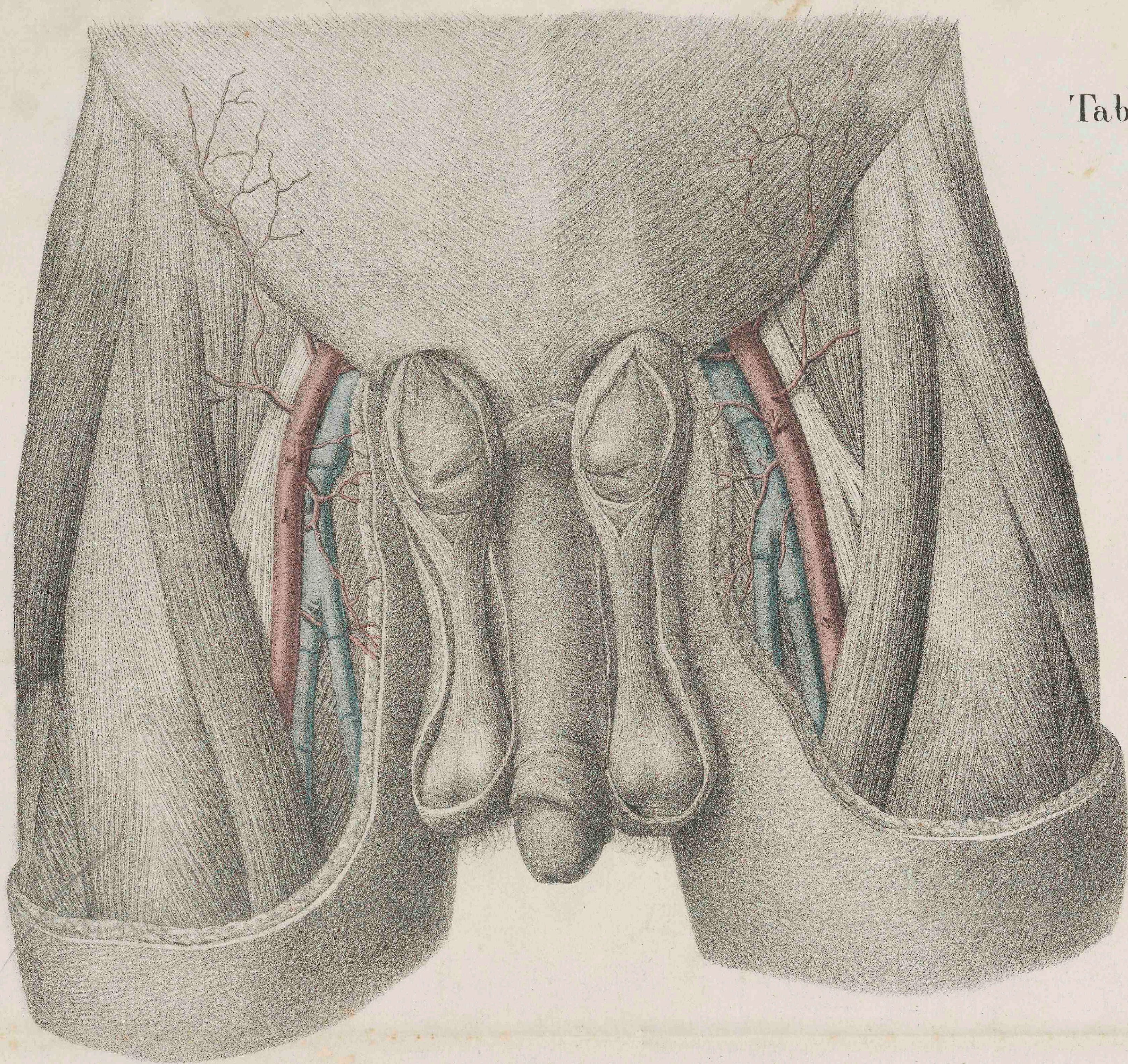

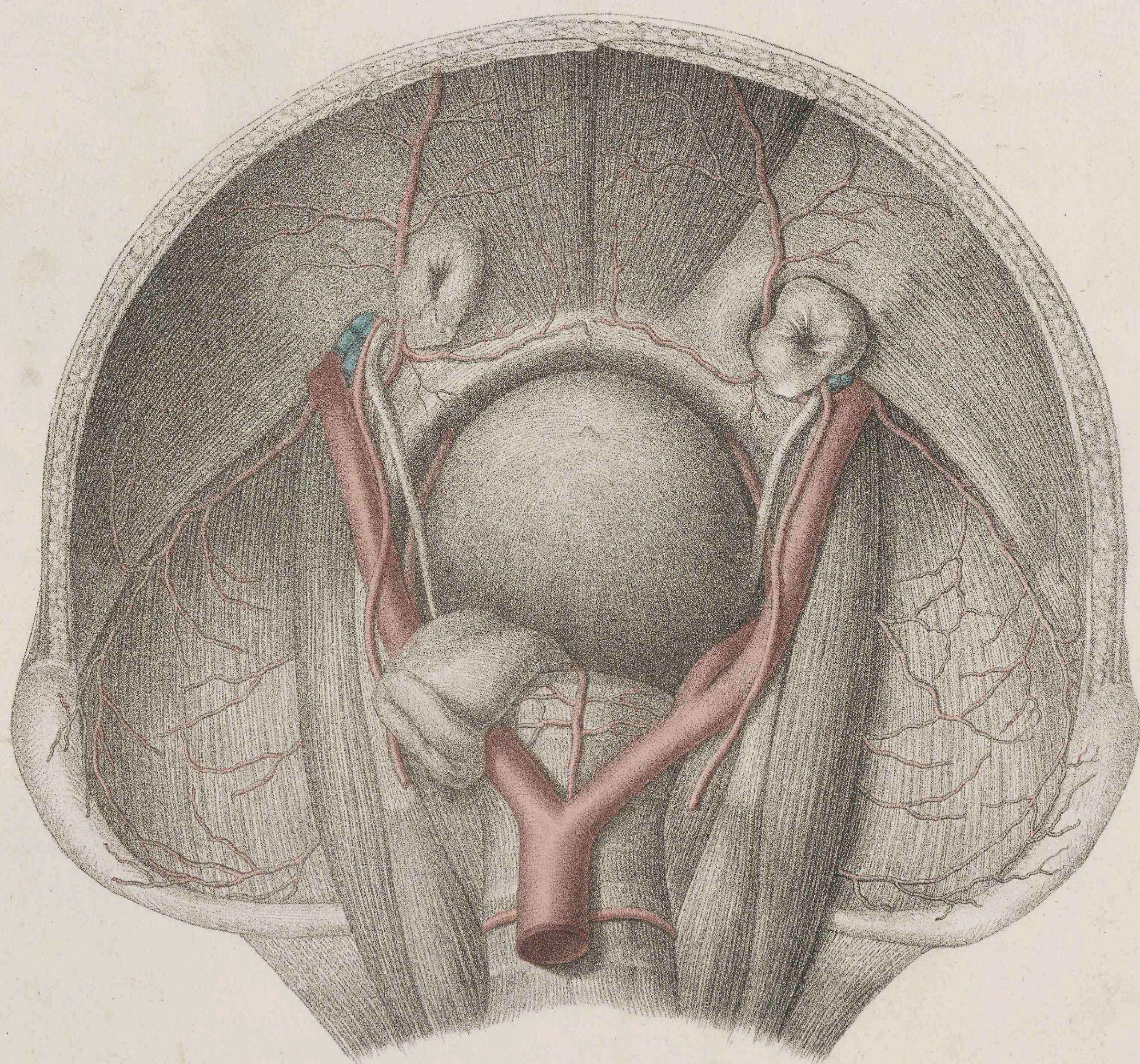

Fig. 1.

Tab. XXIX.

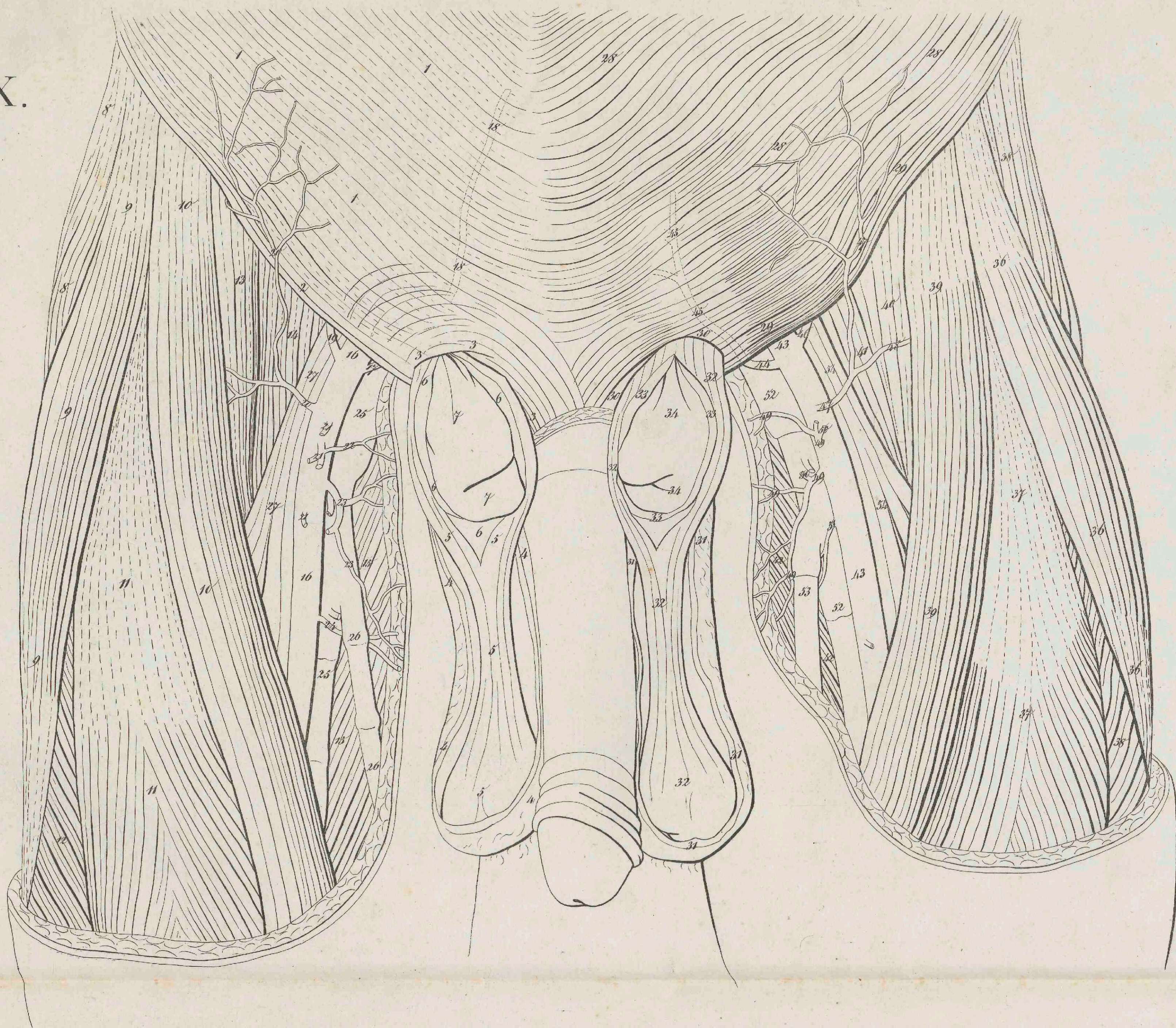

Fig. 2.





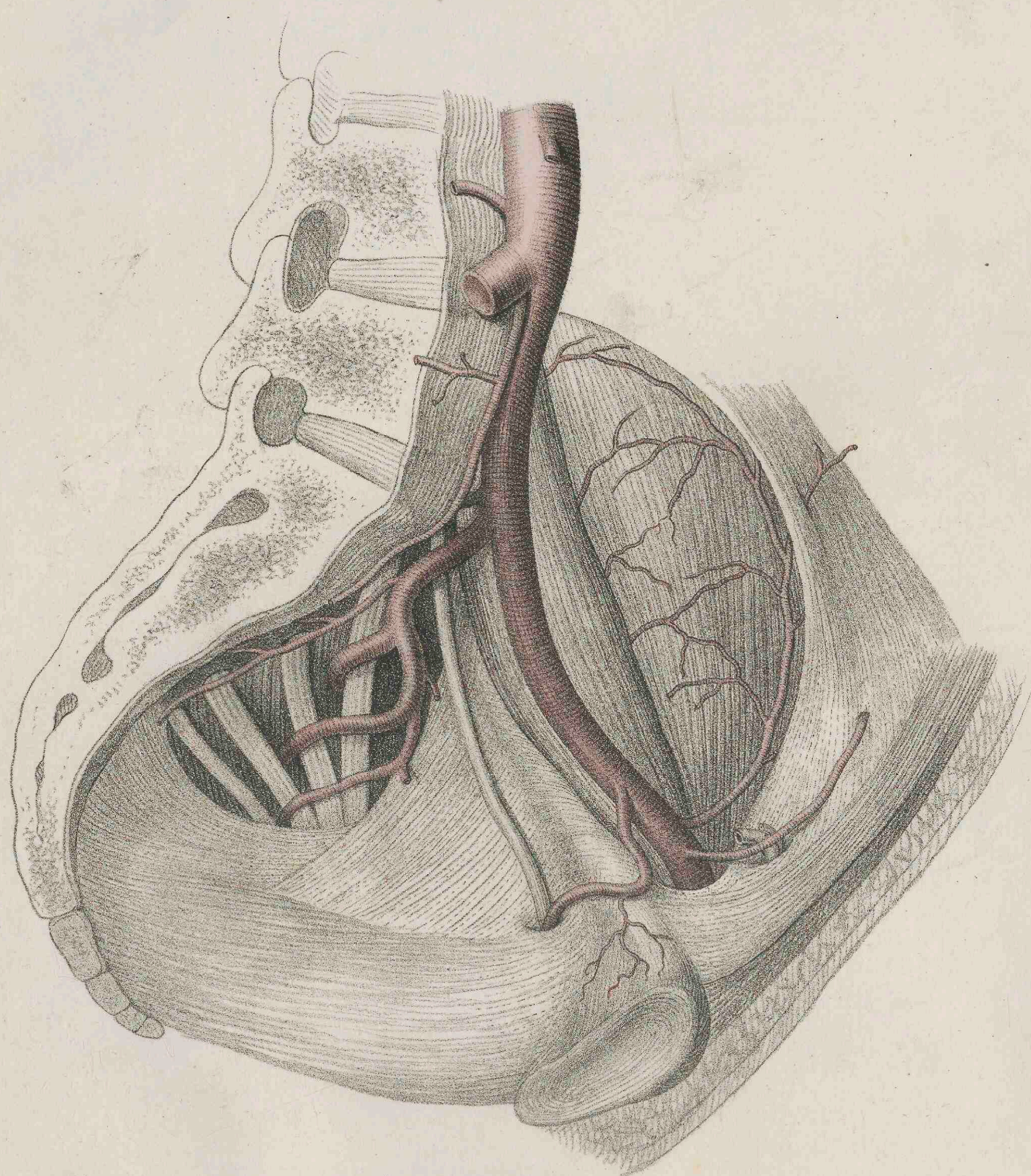

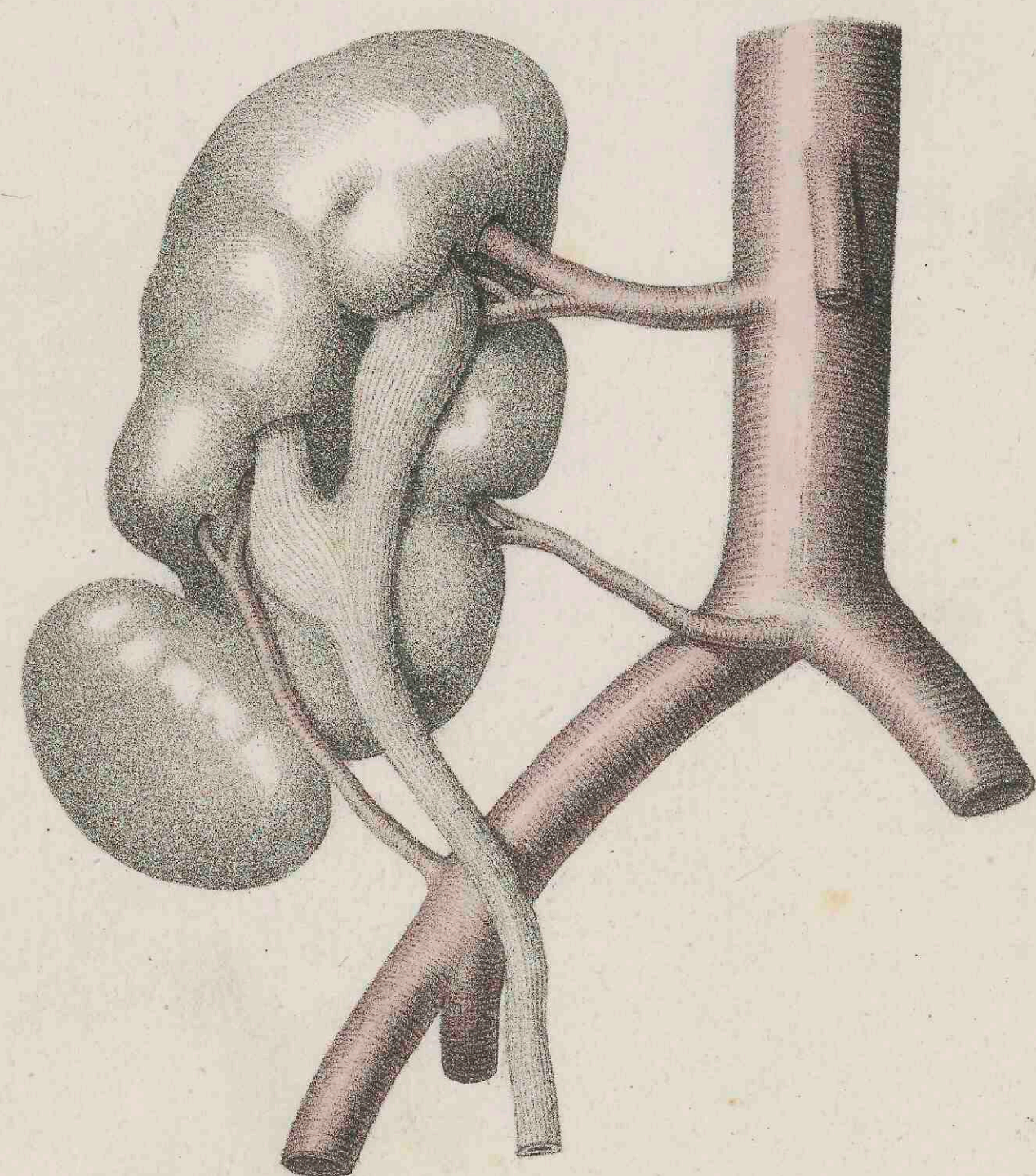

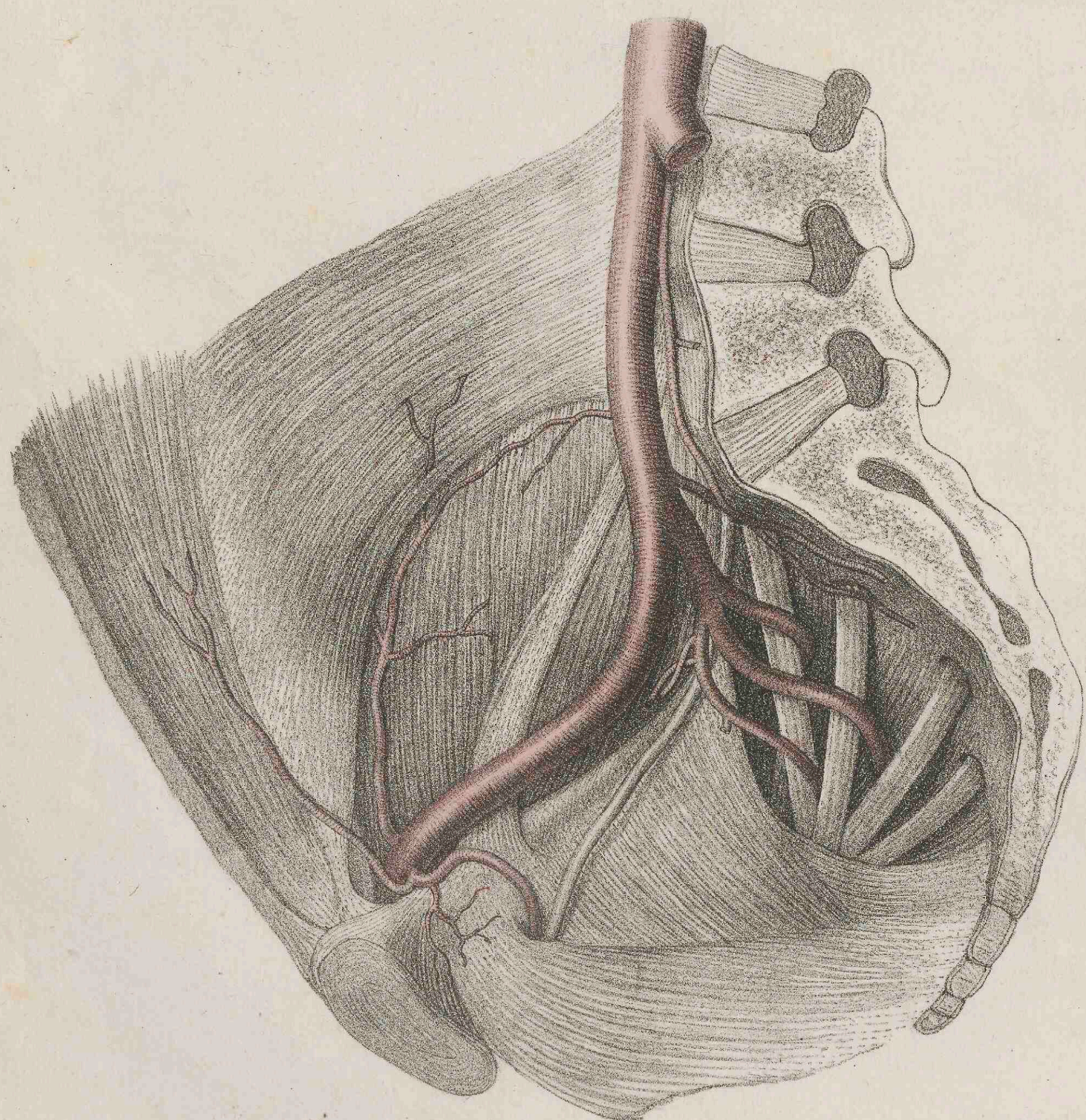

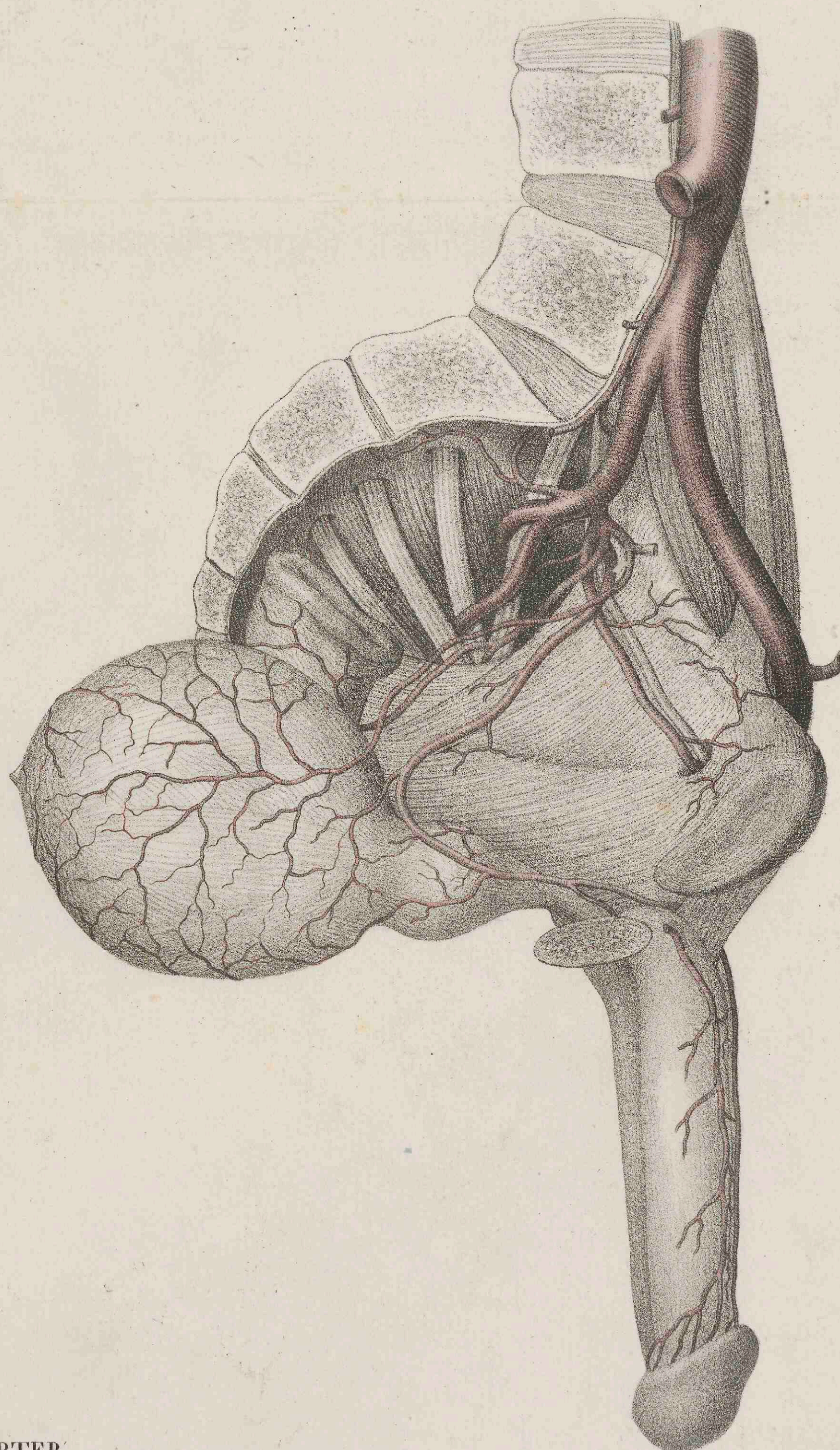

FRID. TIEDEMANN TAB. ARTER.

J. Roux ad naturam del.

Ex officina lithogr. C.F. Mülleriana.

Fig.3.

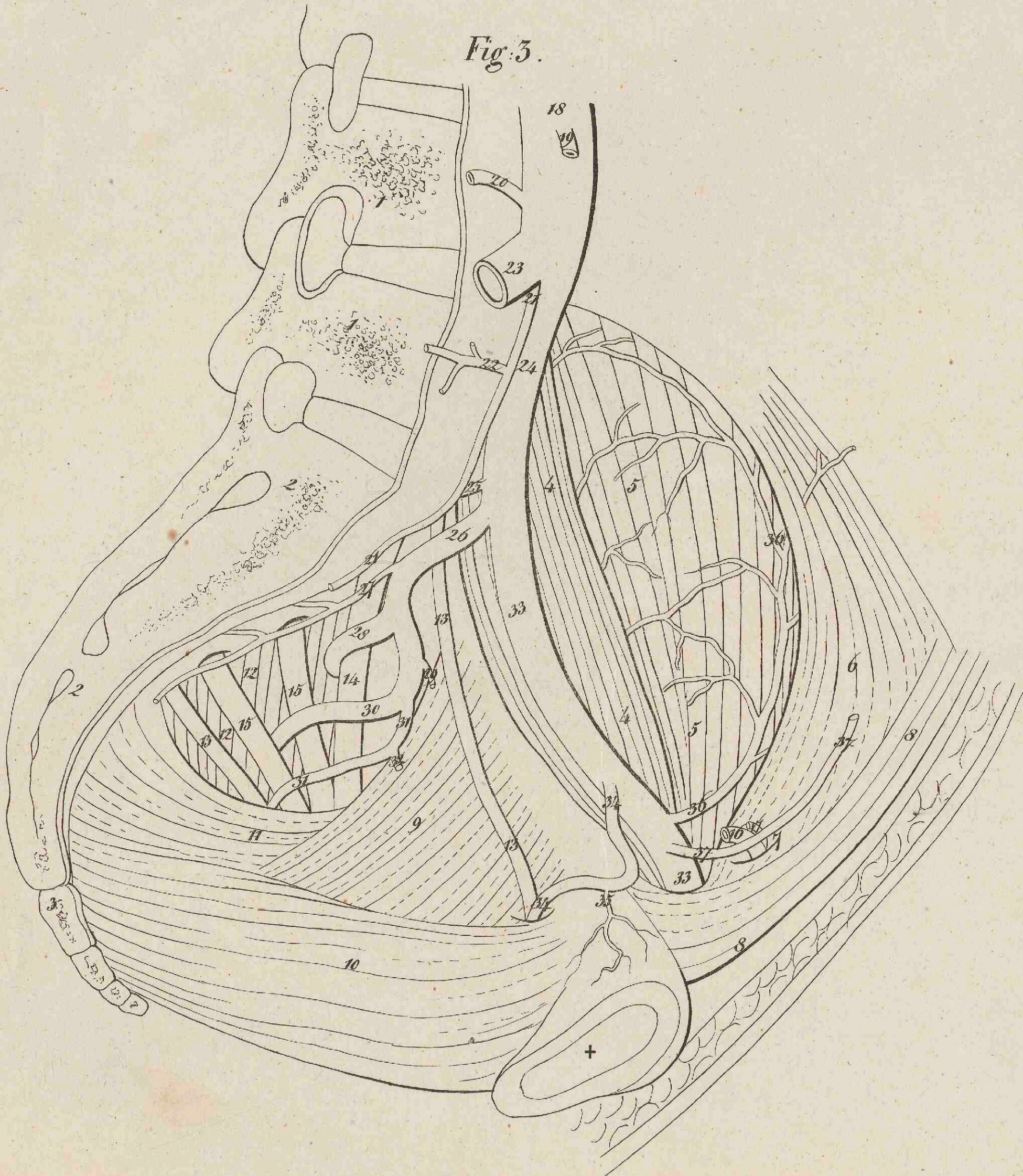

Fig.1.

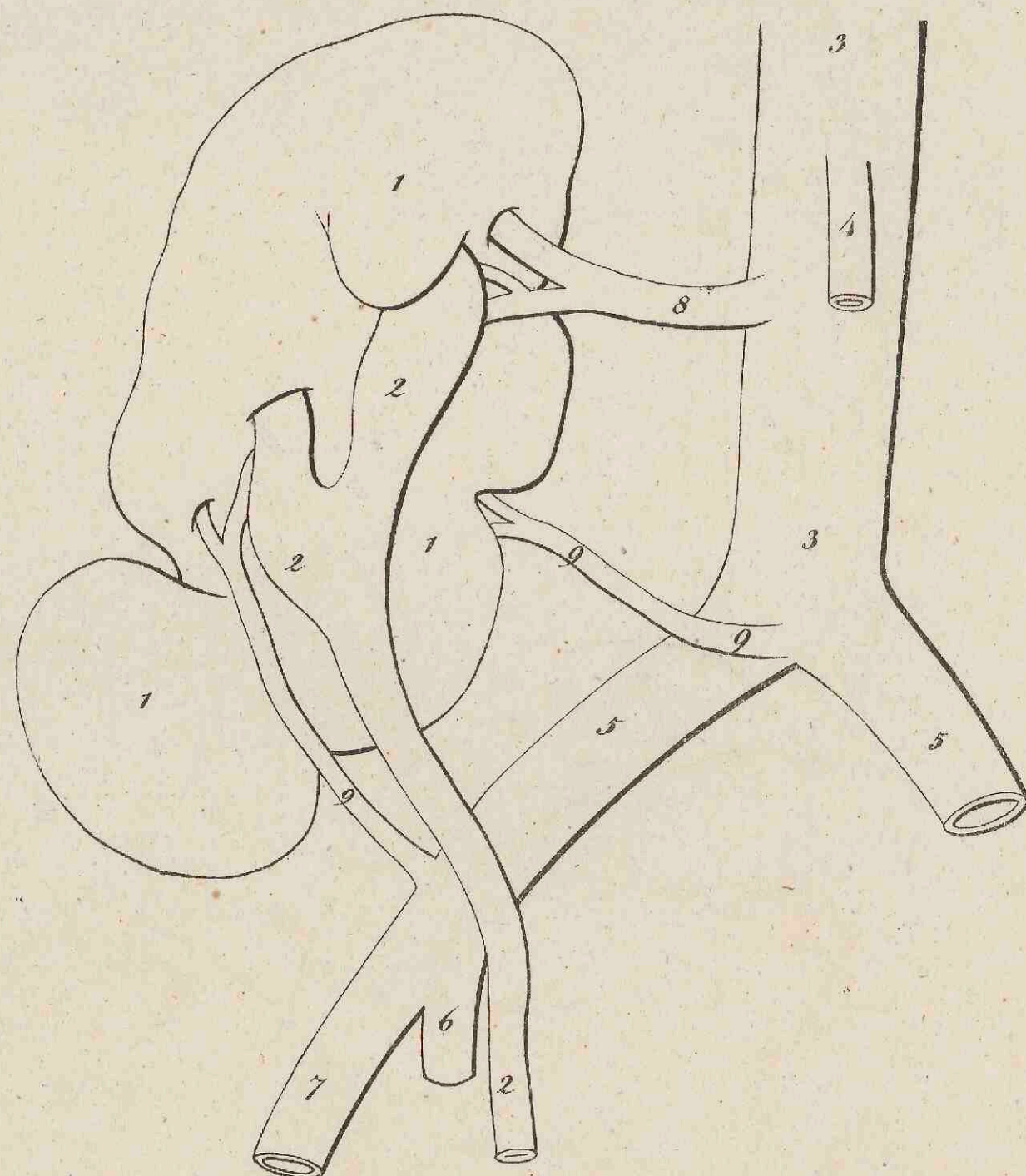

Fig.4.

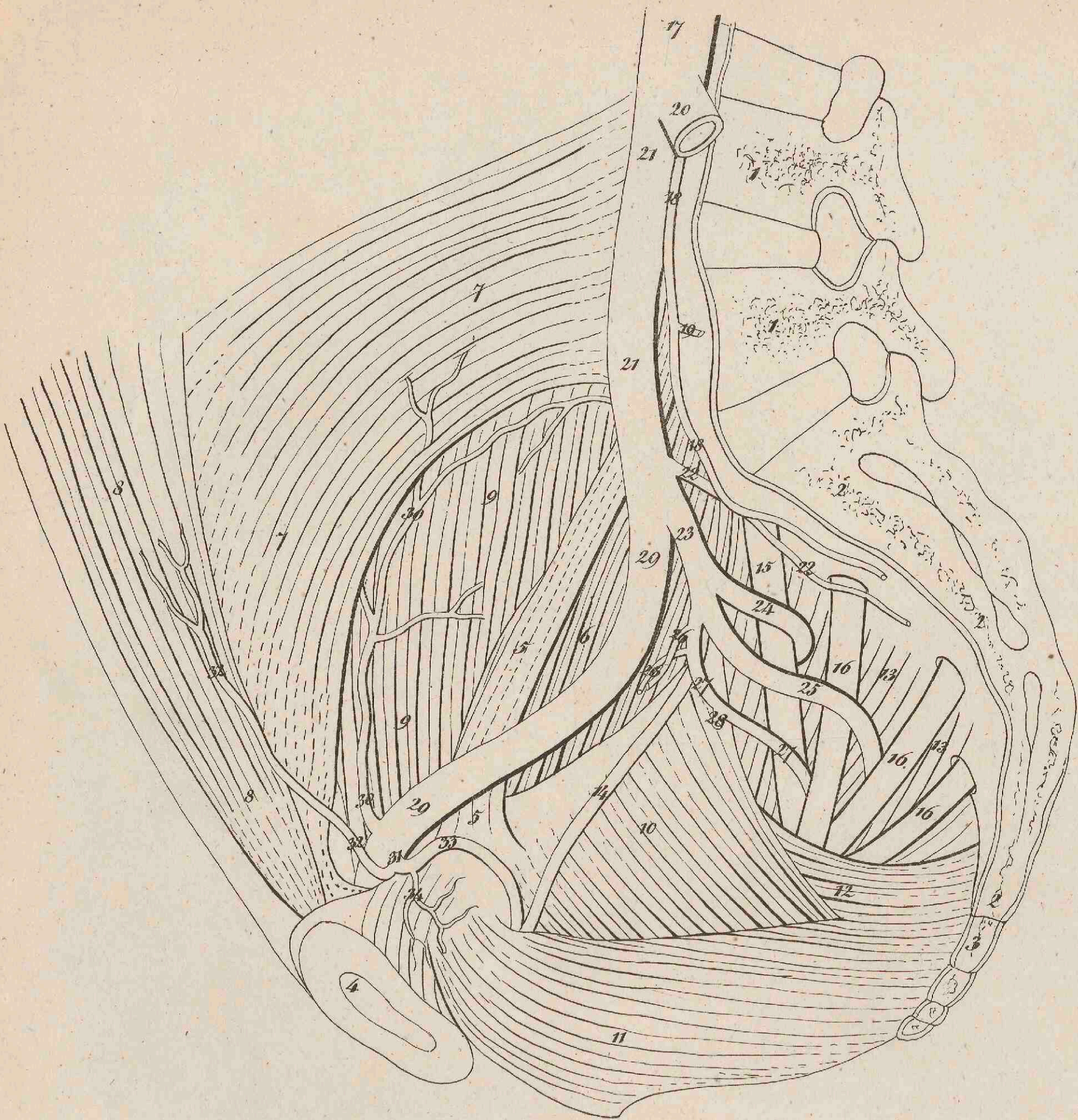

Fig.2.

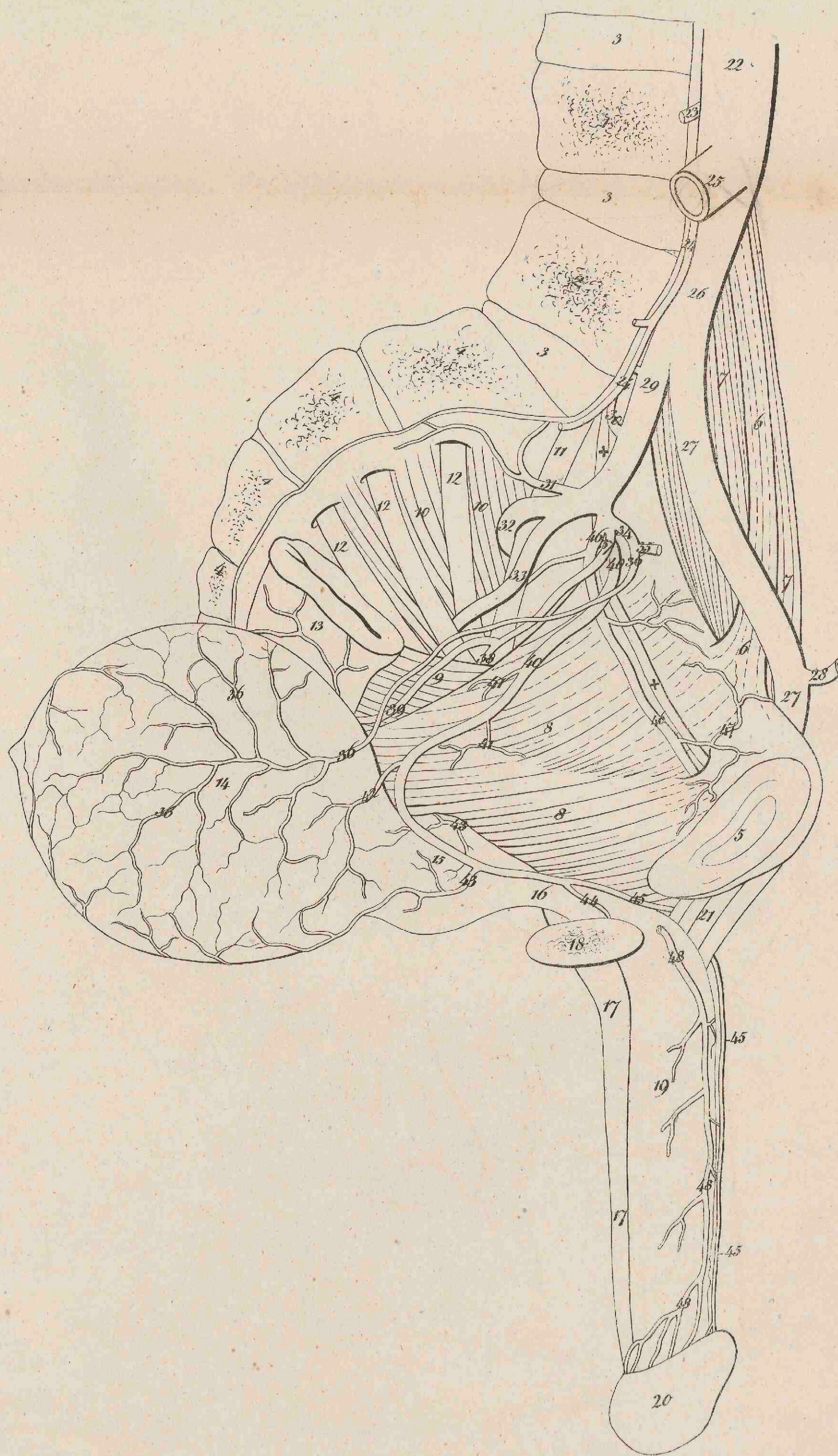

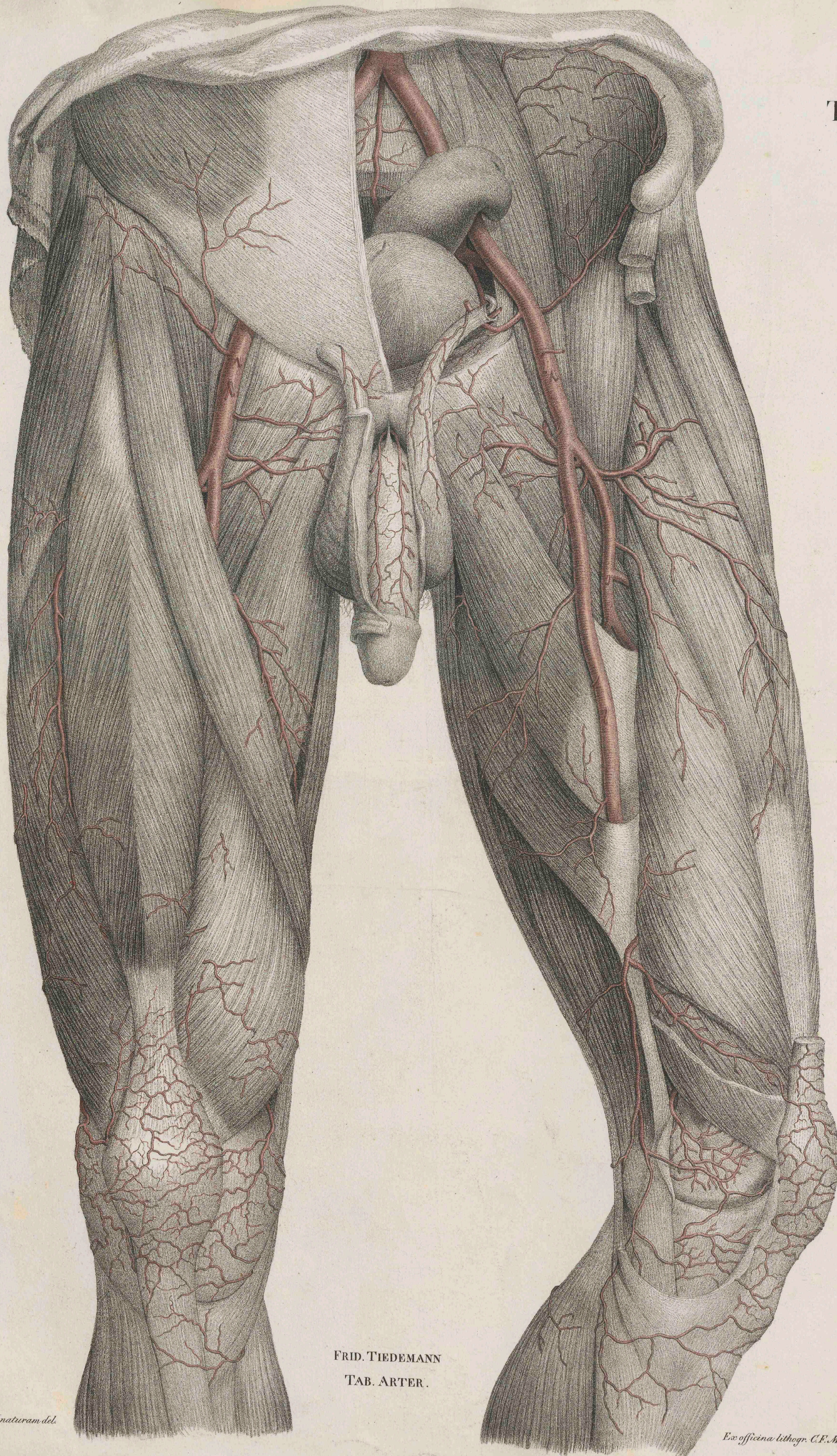

FRID. TIEDEMANN
TAB. ARTER.

Tab. XXXI.

8. Transversus abdominis
 Urspr. 12 innere Rippenkn. Flanko. dor.
 Insekt. Linea seminales p. pubis
9. Aponeurose d. Transversus
10. Foramen inguinale interius
 Lustenhalal
11. 15-16
16. Femor. fasciae latae (65)
 Urspr. Spina ant. sup. iliei
 übergeht in die Fascia lata
17. Psoas (60)
 Urspr. Sp. ant. sup.
 Ins. Tuberositas tibiae
18. Gluteus (67, 55)
 Urspr. alit. d. N. clacrus v. d. Crista il.
 als p. v. d. h. in Körper v. v. d. l. u. m. s. v.
 u. v. d. Thor. III.
 Insekt. Forchander minor.
19. Psoas
20. Pectineus (70)
 Urspr. Crista pubis
 Ins. Linea asp. femoris
21. Adductor longus (71)
 Urspr. Unst. d. Tuberc. pubicum
 Ins. Linea asp. fem.
22. Gracilis (61)
 U. Symph. pubis
 Ins. Unter der Tuberositas tibiae
23. rectus cruris (63)
 U. Cpp. ant. inf.
 S. Tub. tib.
24. Vastus externus (63)
 U. Forchander major
 S. Tub. tib.
25. Vastus internus (68)
 U. Forchander minor
 S. Tub. tib.
26. Lig. patellae propri.
- 62
- 67
61. Semitendinosus
 U. Tub. ischii
 S. Insekt. d. Tibia
74. Semimembranosus
 U. Tub. ischii
 S. Insekt. Fl. d. Tibia
75. Biceps cruris
 U. Tub. ischii u. L. asp. fem.
 S. Caputulum pis.
72. Adduct. magnus
 U. Ram. desc. osis pubis
 u. Ram. asc. osis ischii
 S. L. asp. fem.
73. Canalis Hunteri





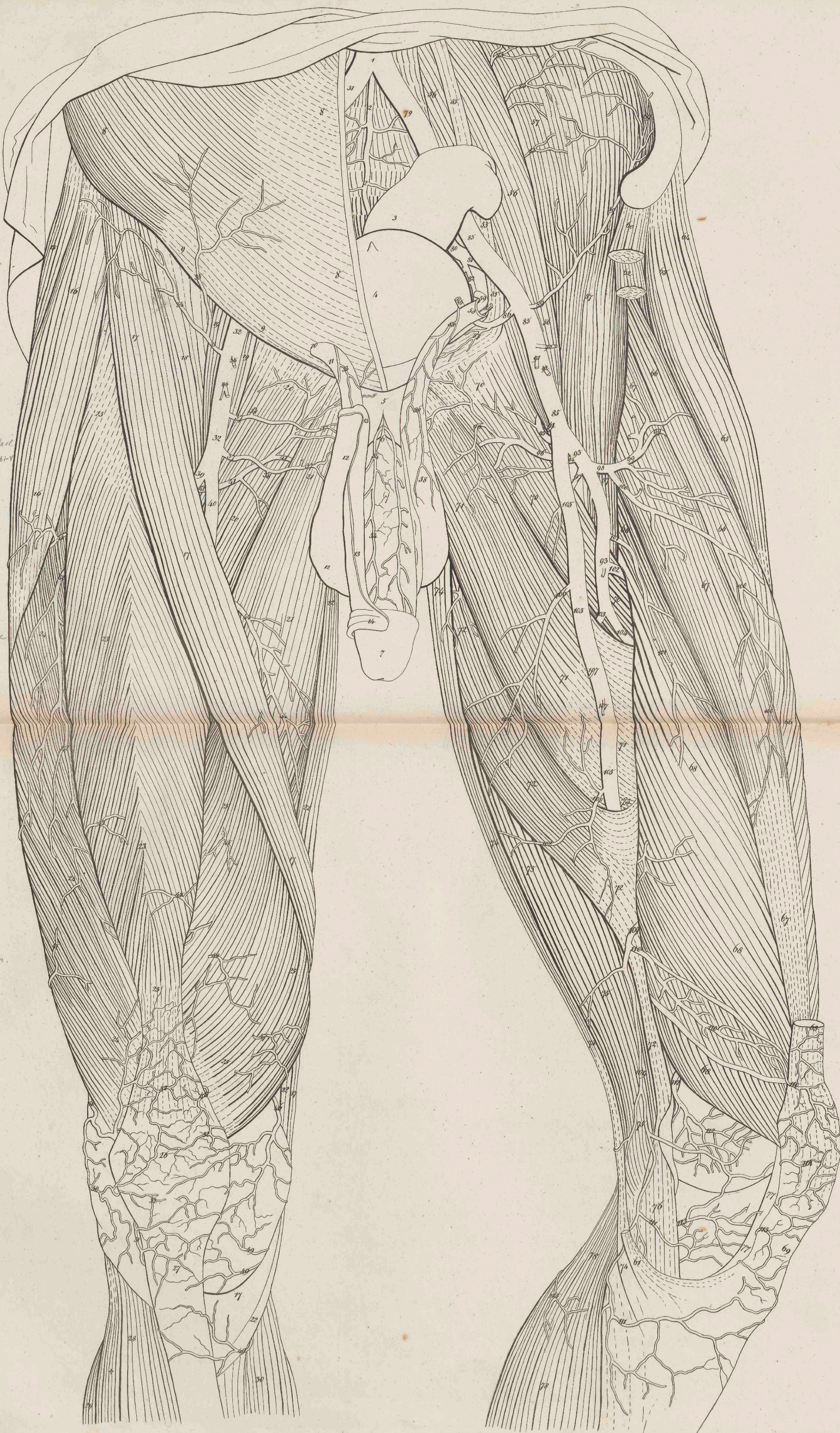

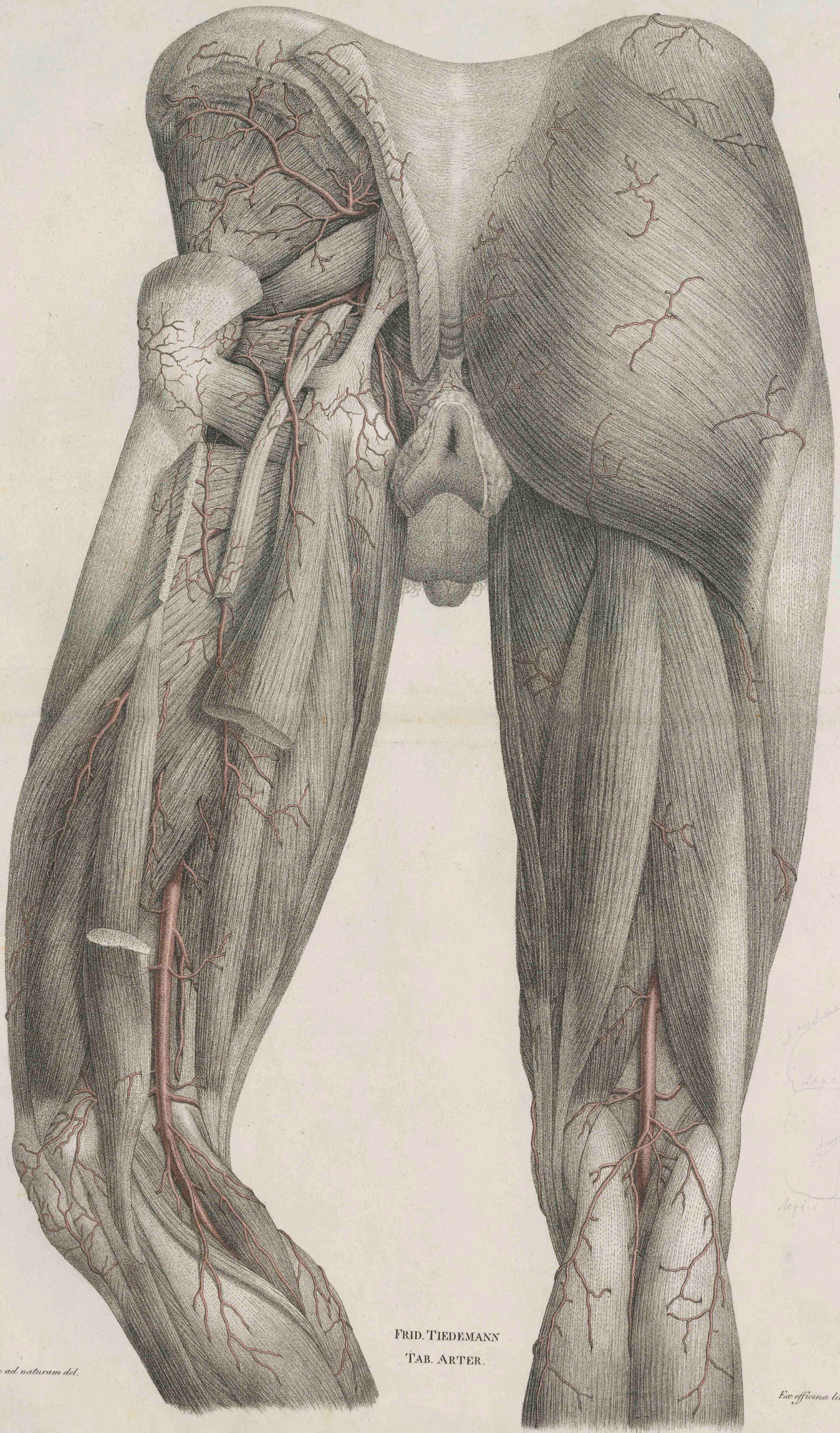

FRID. TIEDEMANN
TAB. ARTER.

J. Roux: ad naturam del.

Ex officina lithogr. C.F. Mülleriana.

Tab. XXXII.

7. *Glutacus maximus* (34)
U. Humeri Th. d. Crista ossoidi
d. Lig. subcorosacrum
d. L. asp. fem.
8. *Fascia lata* (53)
9. *Biceps femoris* (48)
10. *Semitendinosus*
11. *Semimembranosus*
12. *Adductor magnus*
13. *Gracilis* (46)
14. *Sartorius*
15. *Vastus internus*





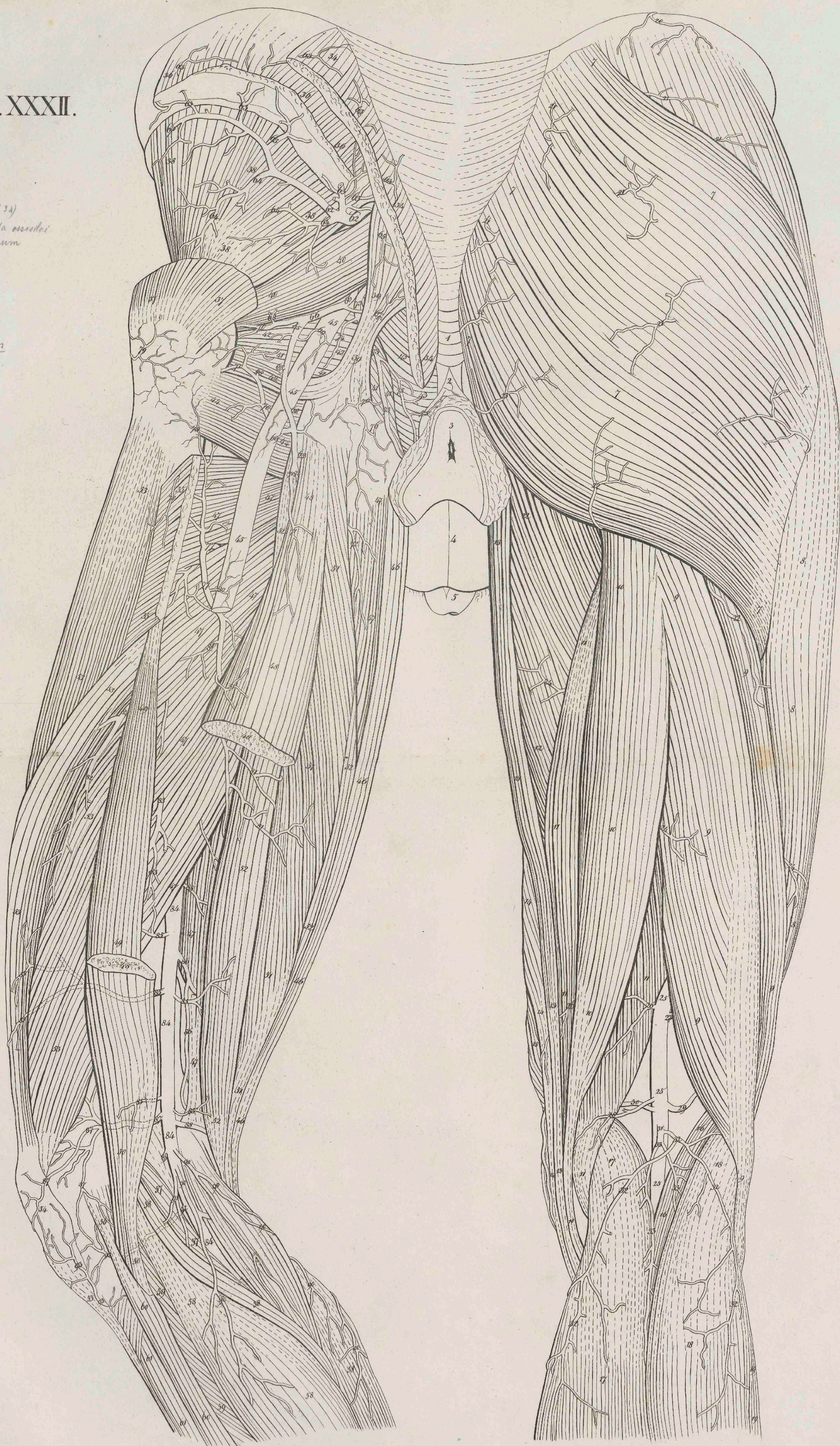

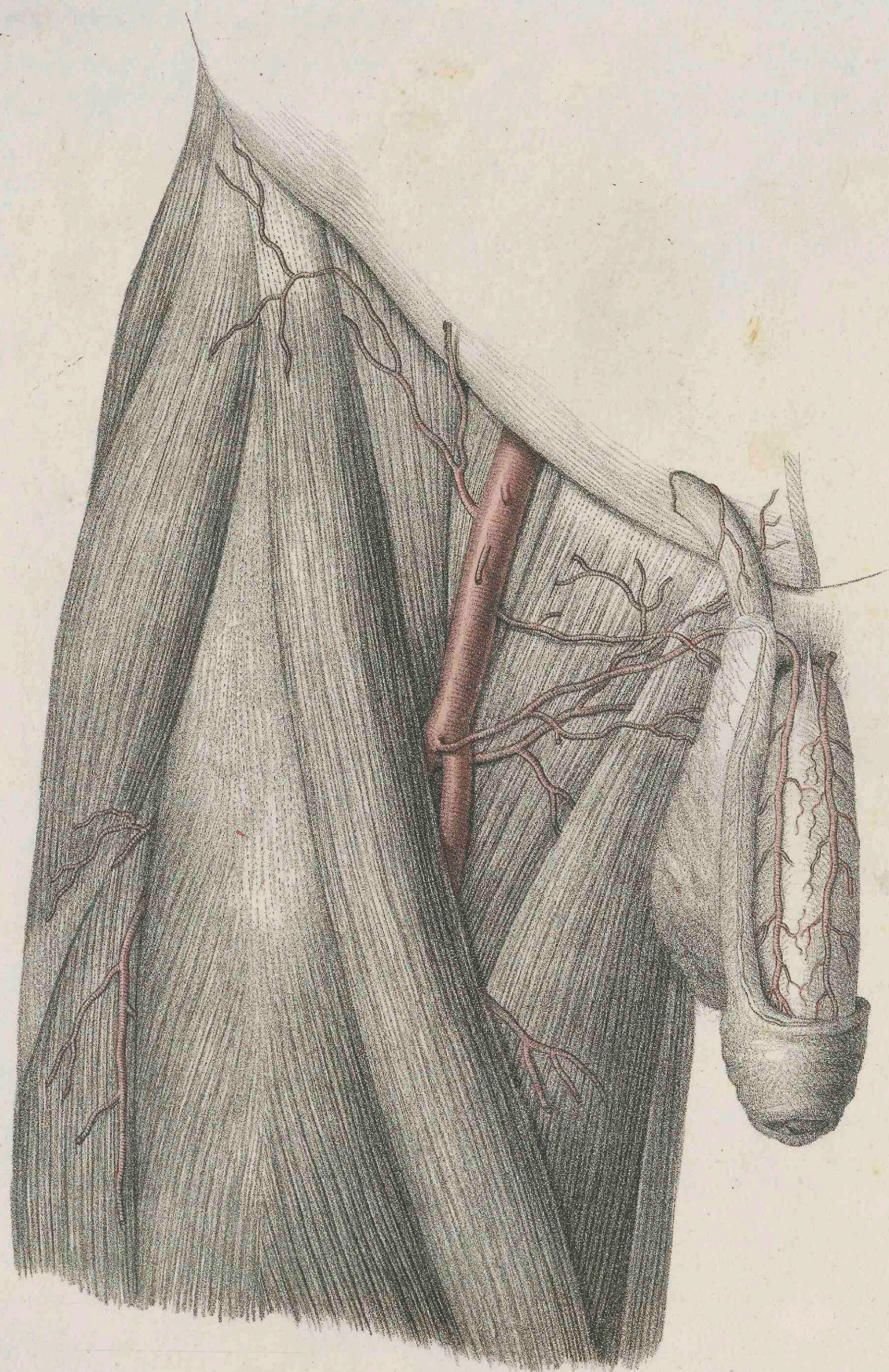

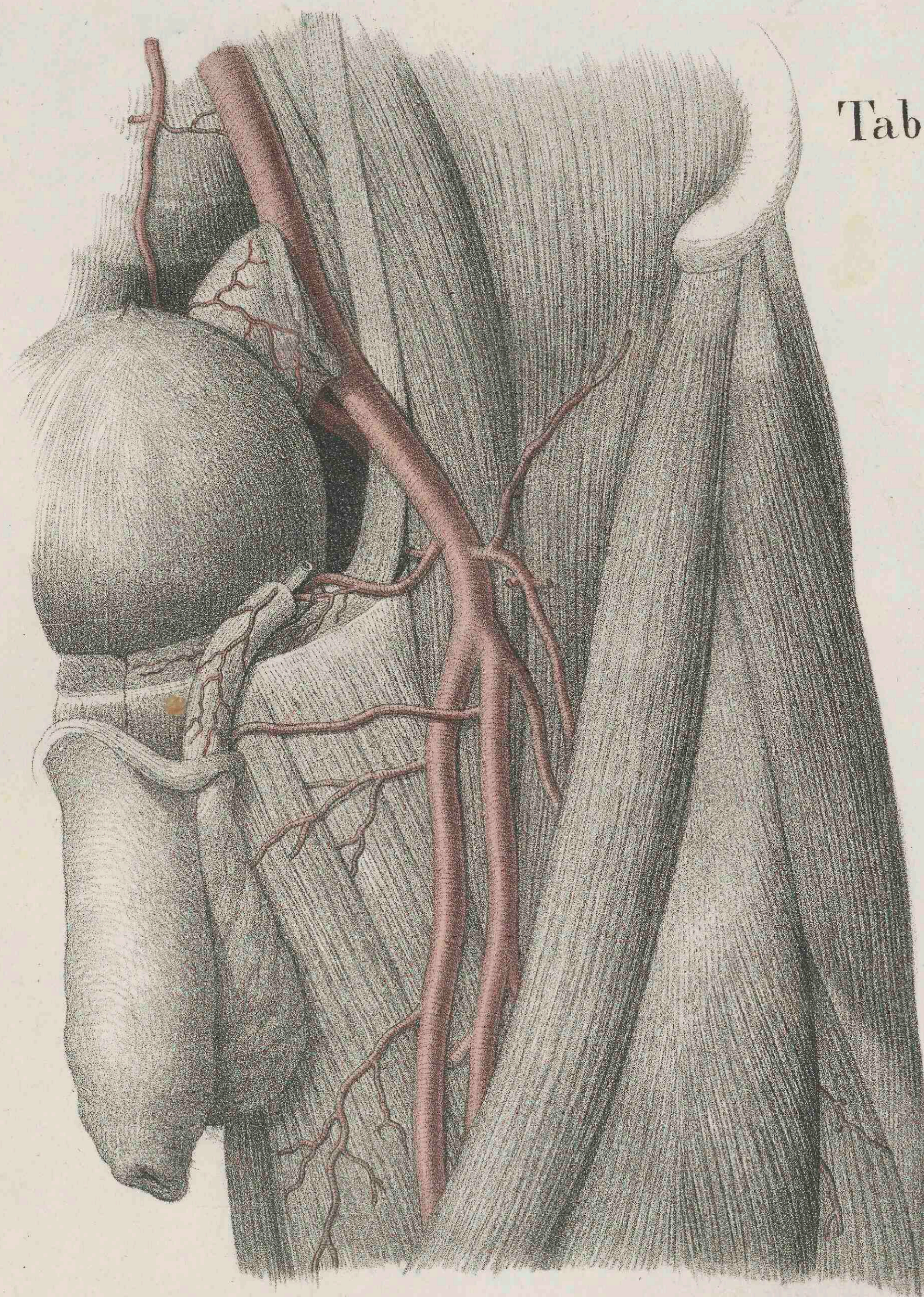

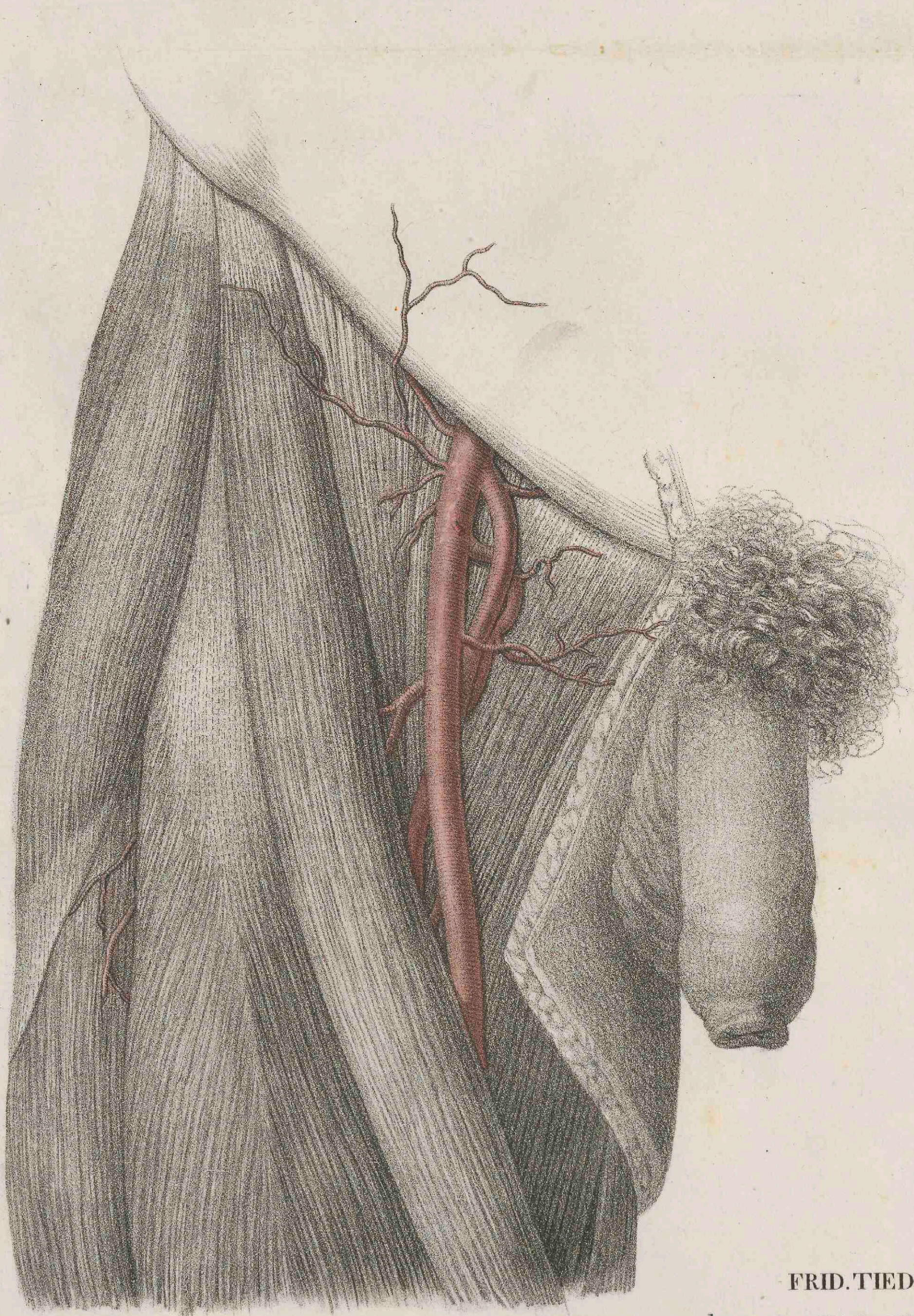

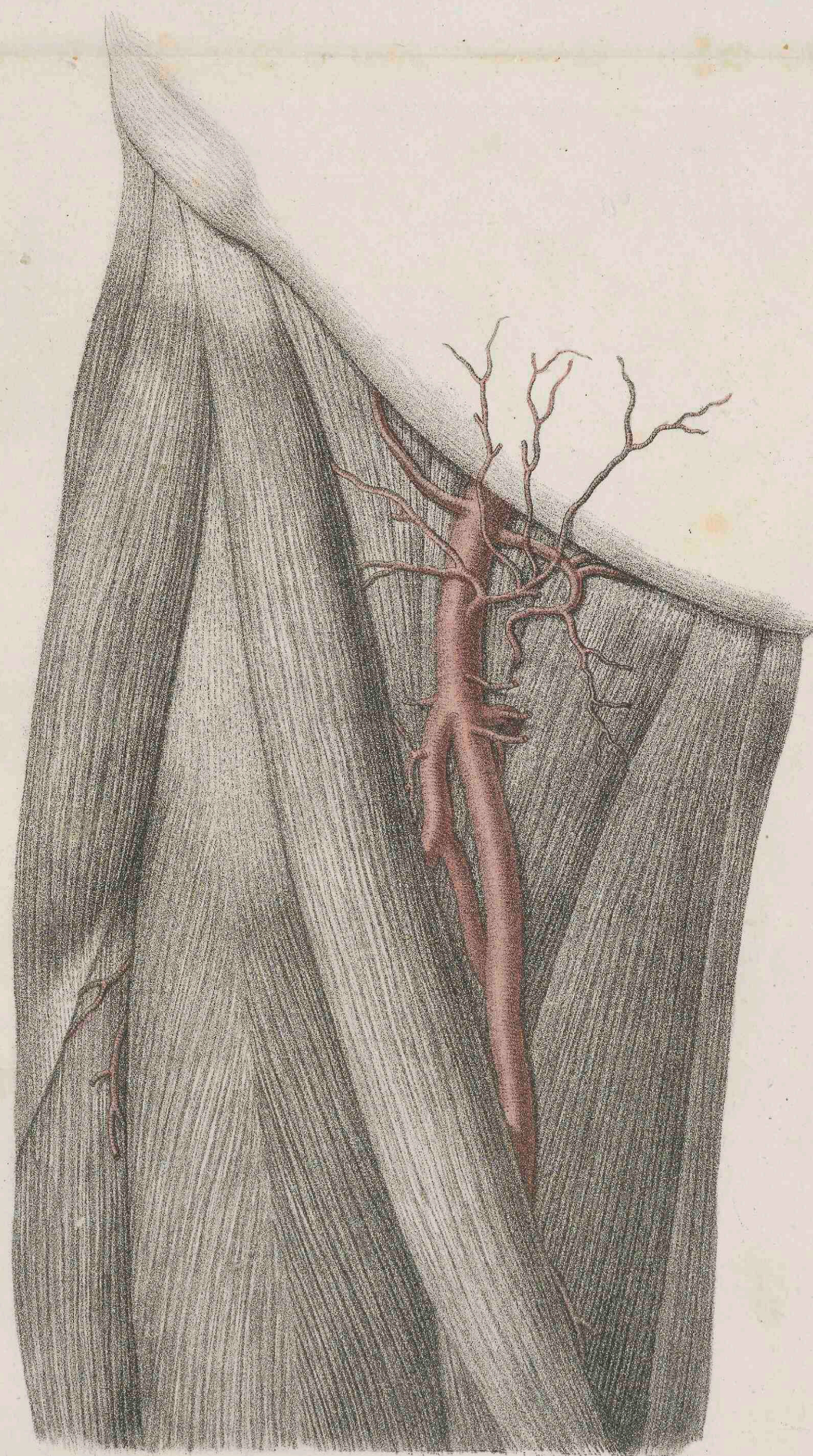

FRID. TIEDEMANN
TAB. ARTER.

Tab. XXXIII.

1. *Tens fasciae latae*
2. *Pectorius*
3. *Rectus cruris*
4. *Vastus art.*

Fig. 1.

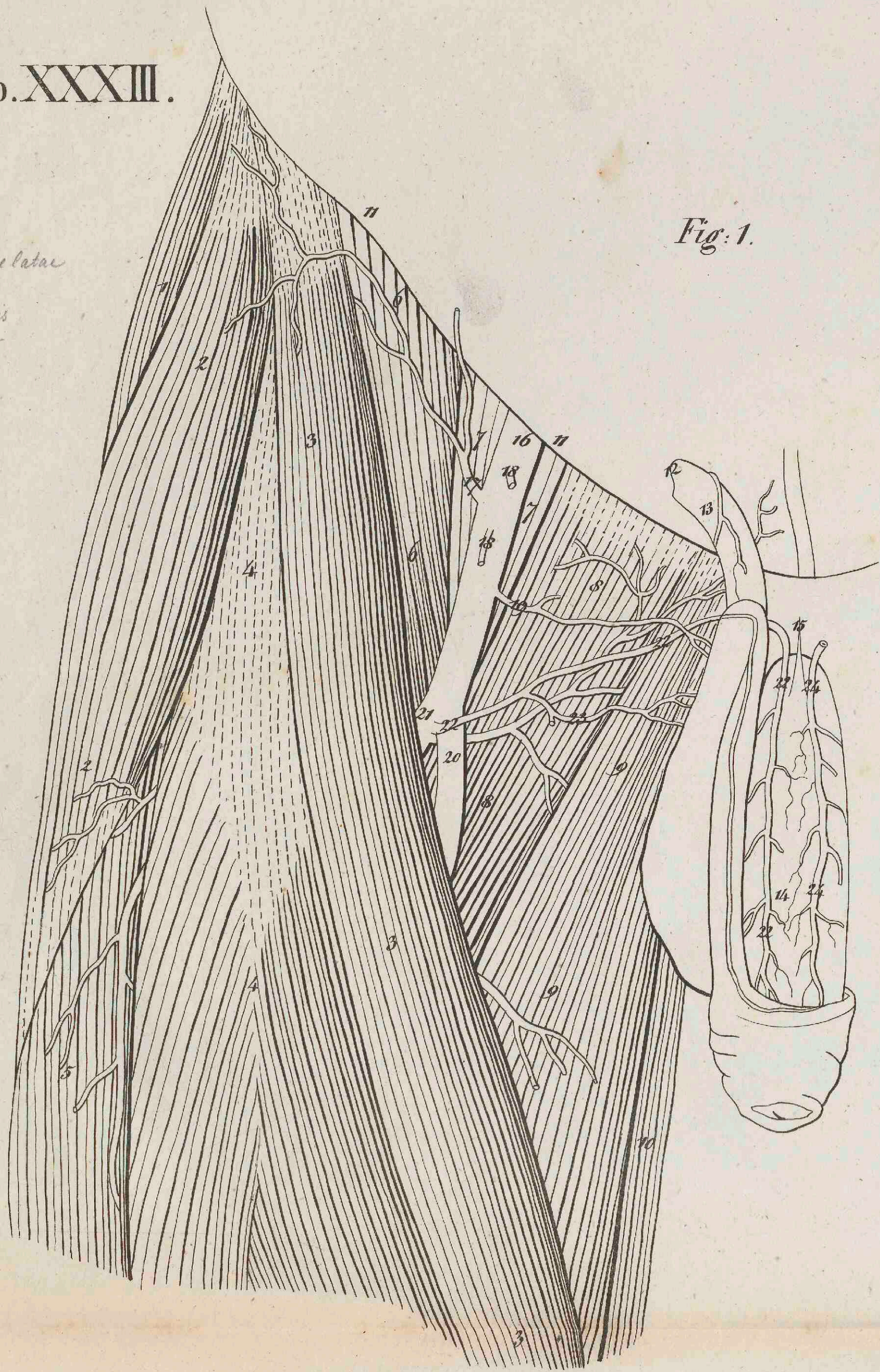

Fig. 2.

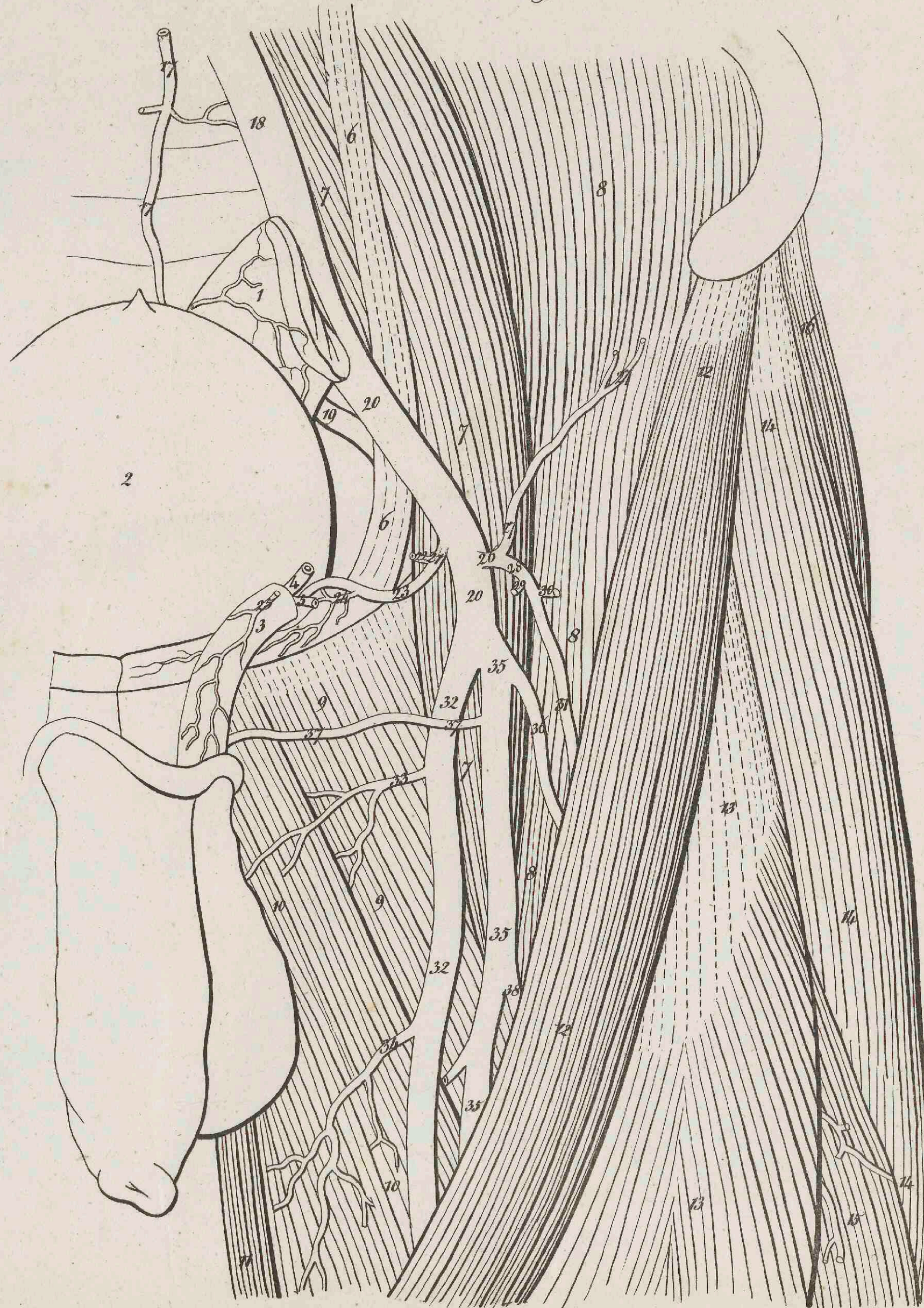

Fig. 3.

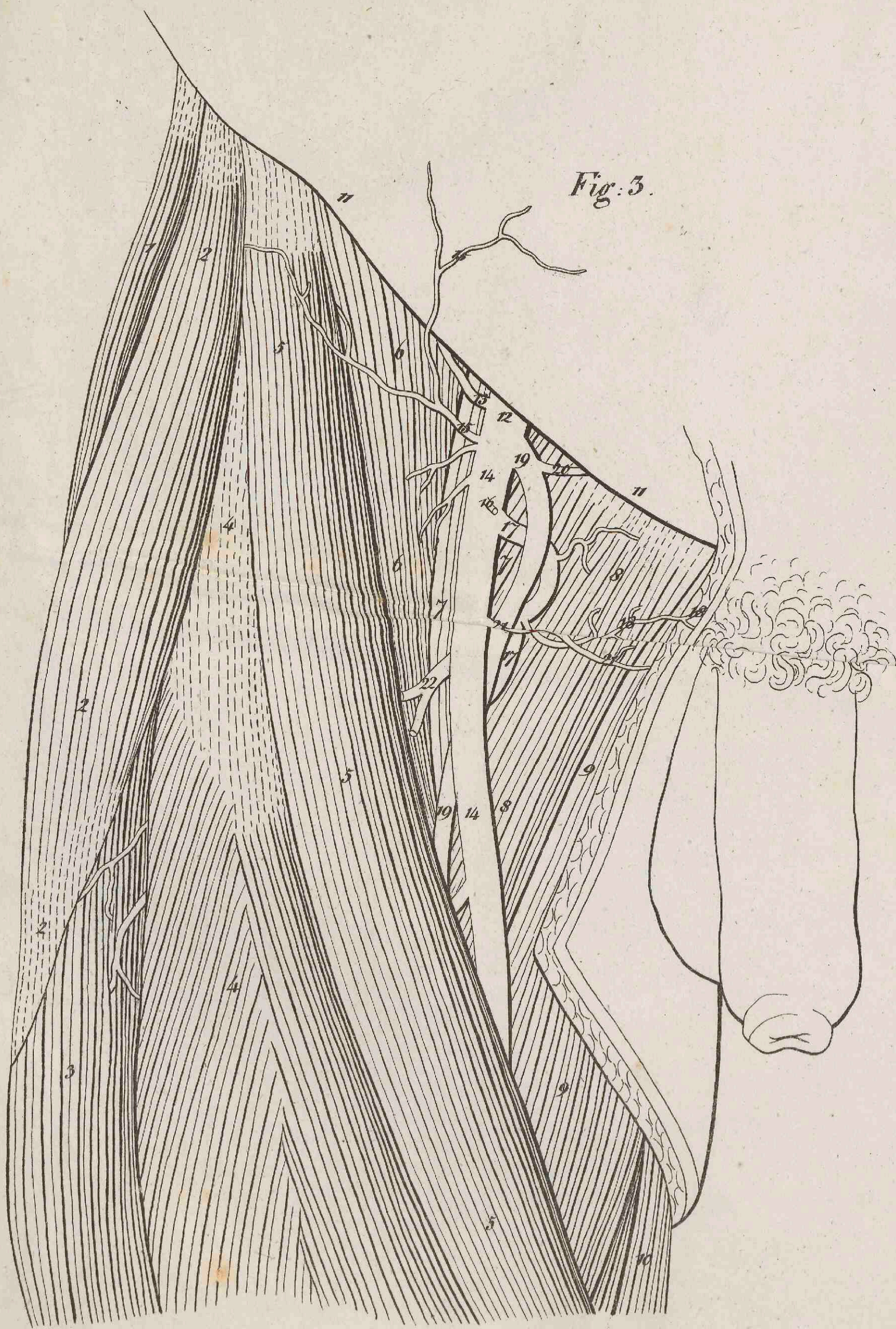

Fig. 4.

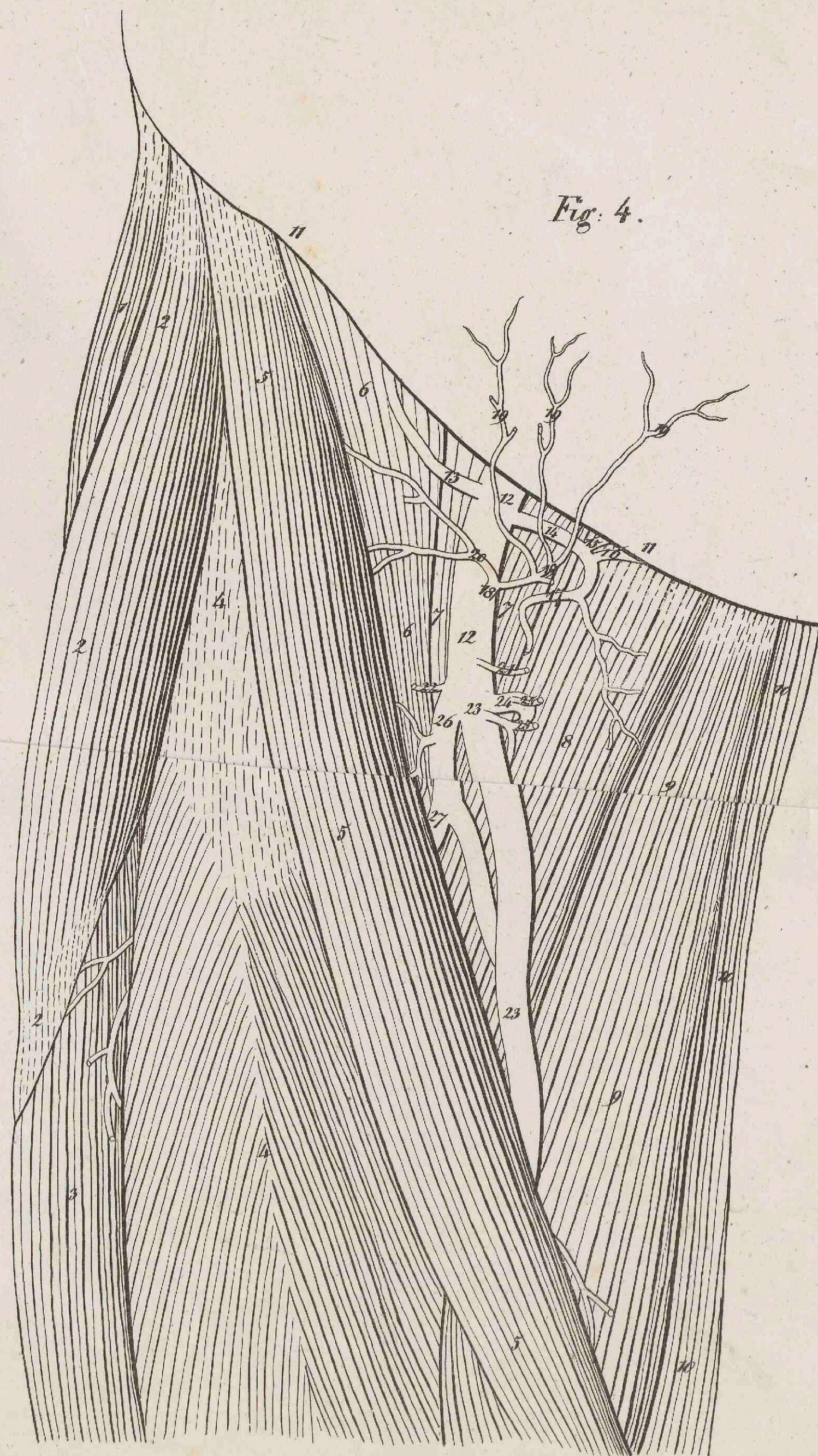

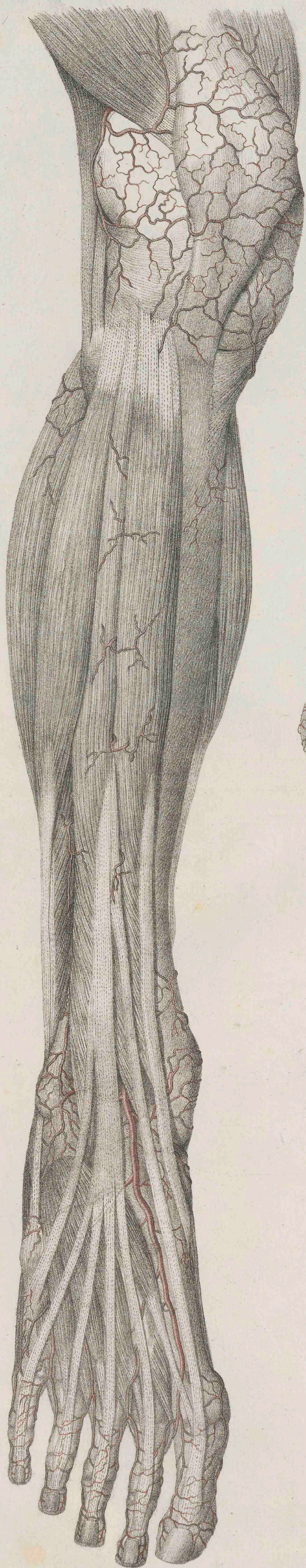

J. Roux ad naturam del.



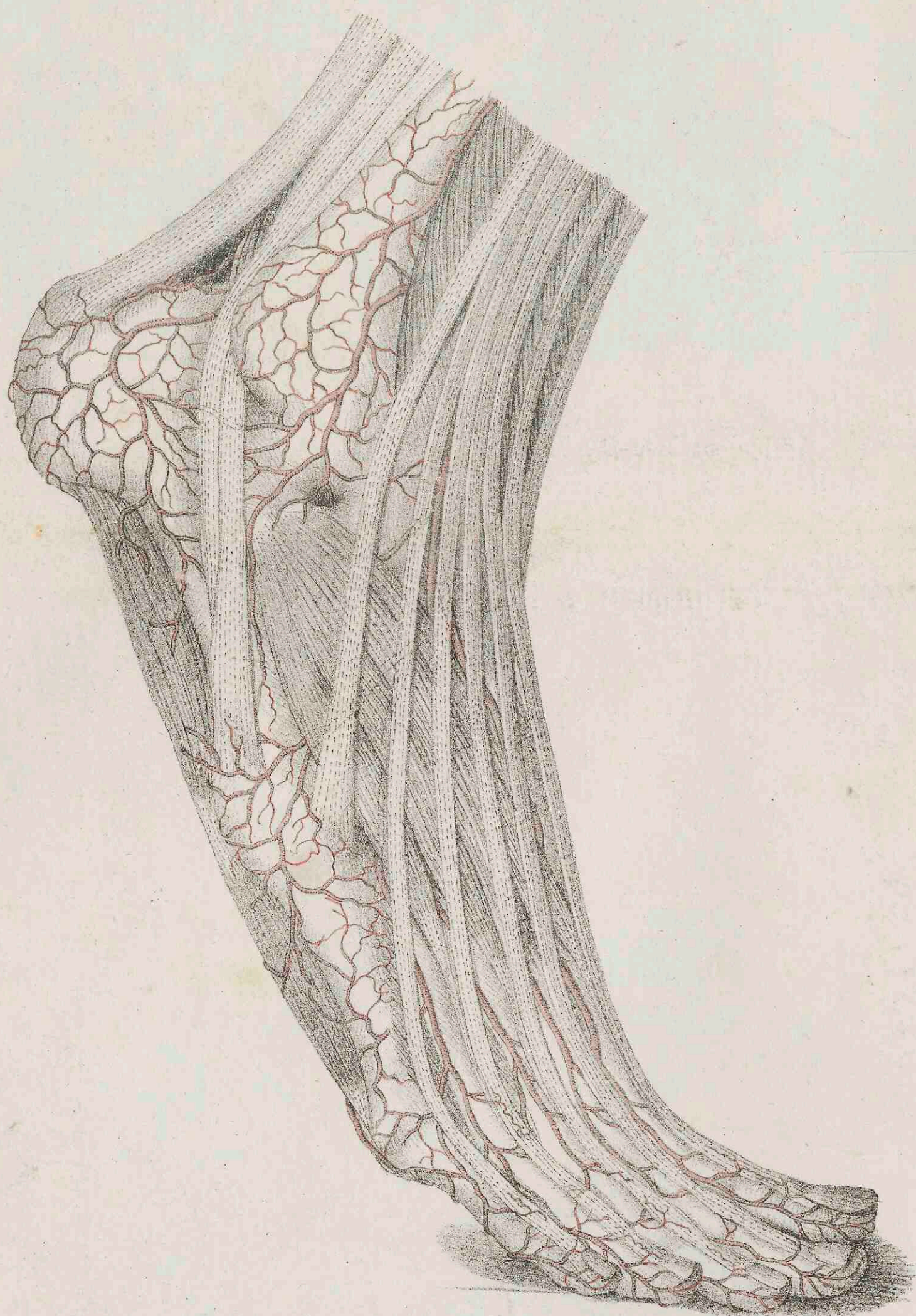

FRID. TIEDEMANN TAB. ARTER.



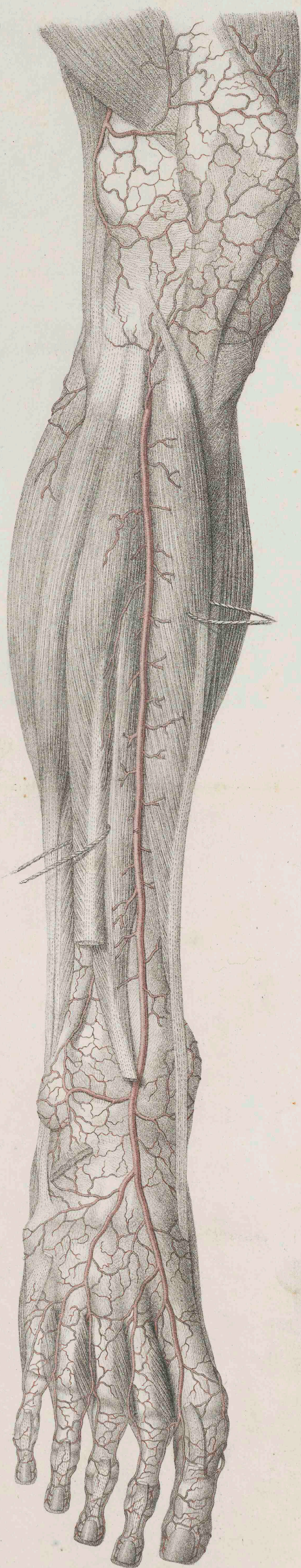

Ex officina lithogr. C.F. Mülleriana.

Tab.
XXXIV.

Fig. 1.

1. Patella
2. Vastus ext.
3. Vastus int.
4. Lig. pat. propr.
- 5.
6. Semitendinosus
7. Semimembranosus
- 8.
9. Tibia
10. Balleolus { internus
11. Balleolus { externus
12. Semellus
13. Solus
14. Calcus
15. Tibialis anticus
16. Extensor dig. comm.
17. Ext. hallucis long.
18. Peroneus longus
19. ——— brevis

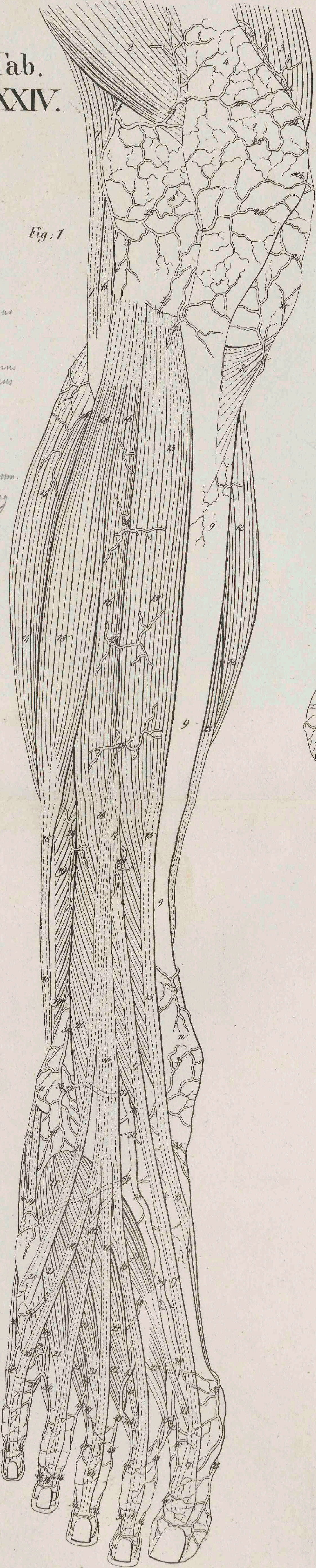

Fig. 3.

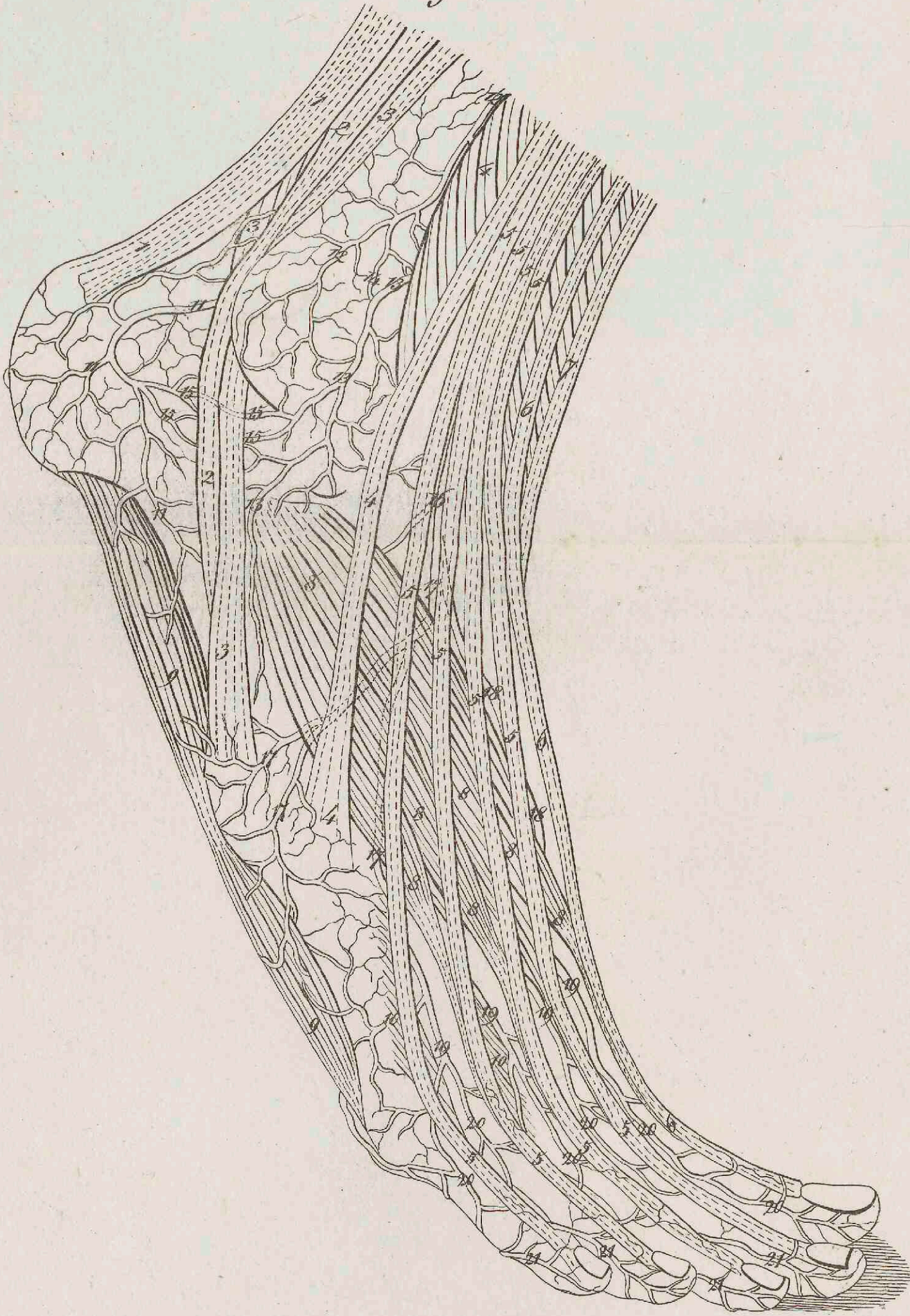

Fig. 2.





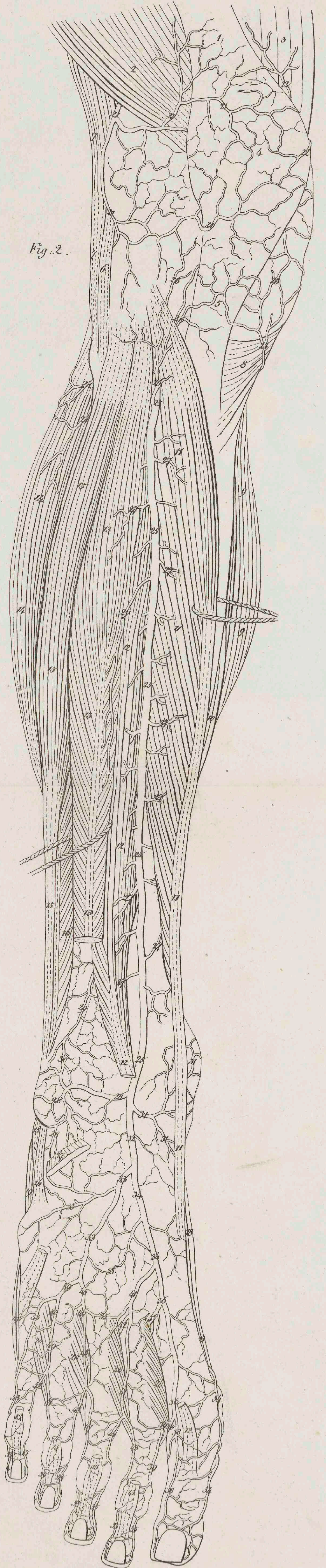

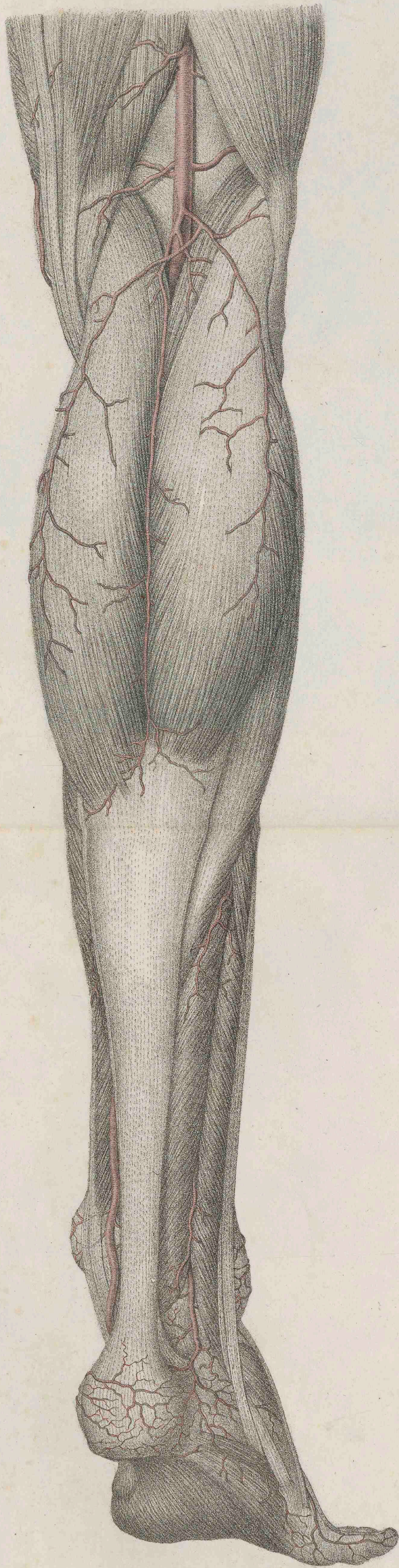

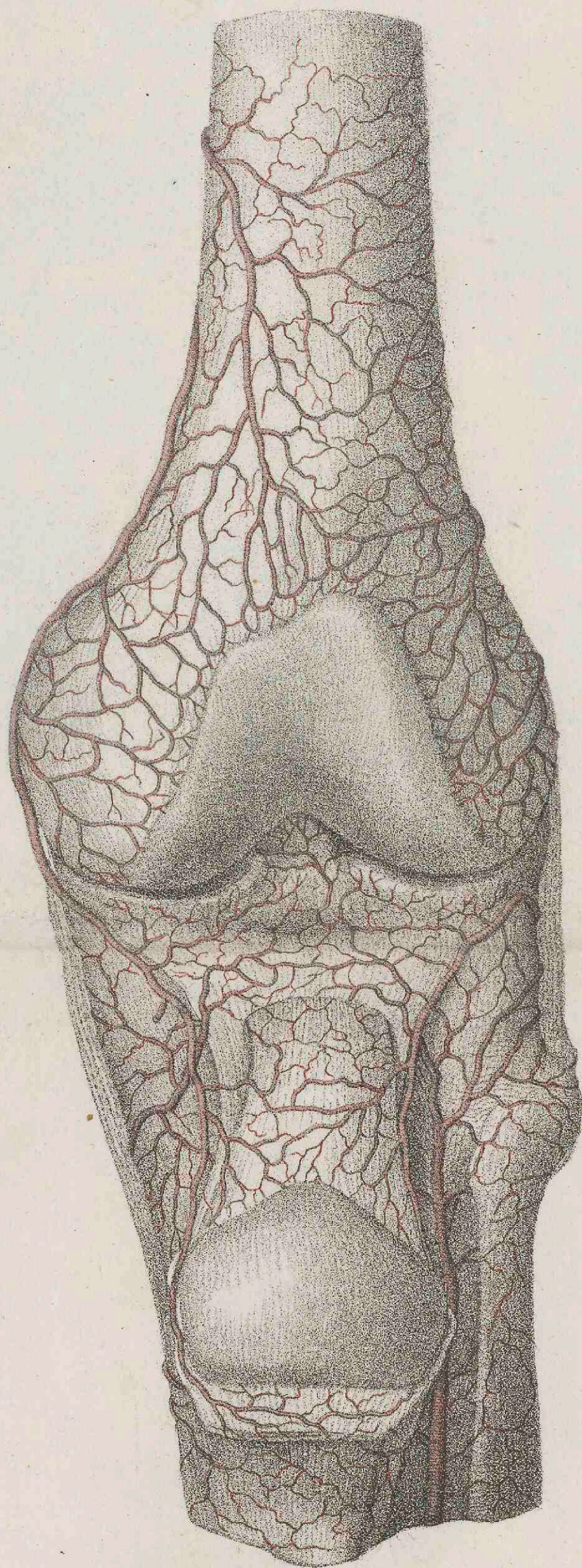

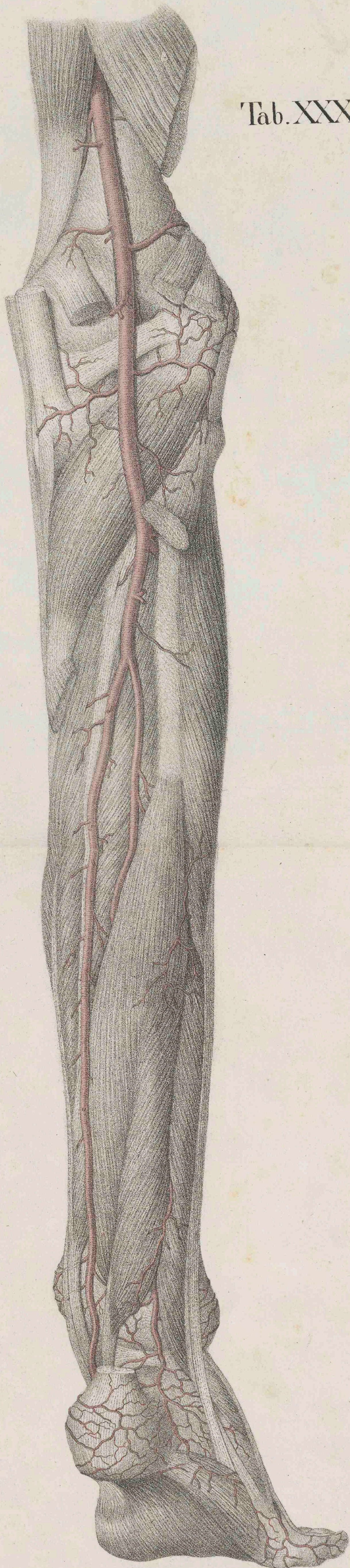

FRID. TIEDEMANN TAB. ARTER.

Fig. 1.

- 8. Gastrocnemius (5, 6)
- 9. Peroneus longus
- 10. Tendo achillis
- 11. Extens. dig. long. comm.
- 12. Ext. hallucis long.
- 13. Fibularis posterior
- 14. Peroneus longus
- 15. Flexor hallucis longus

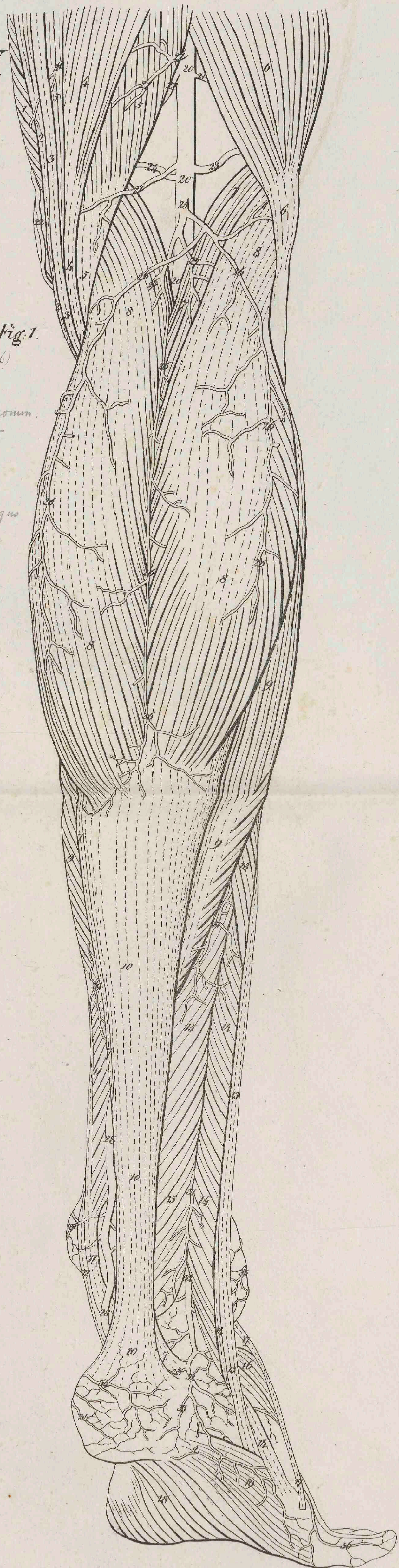

Fig. 3.

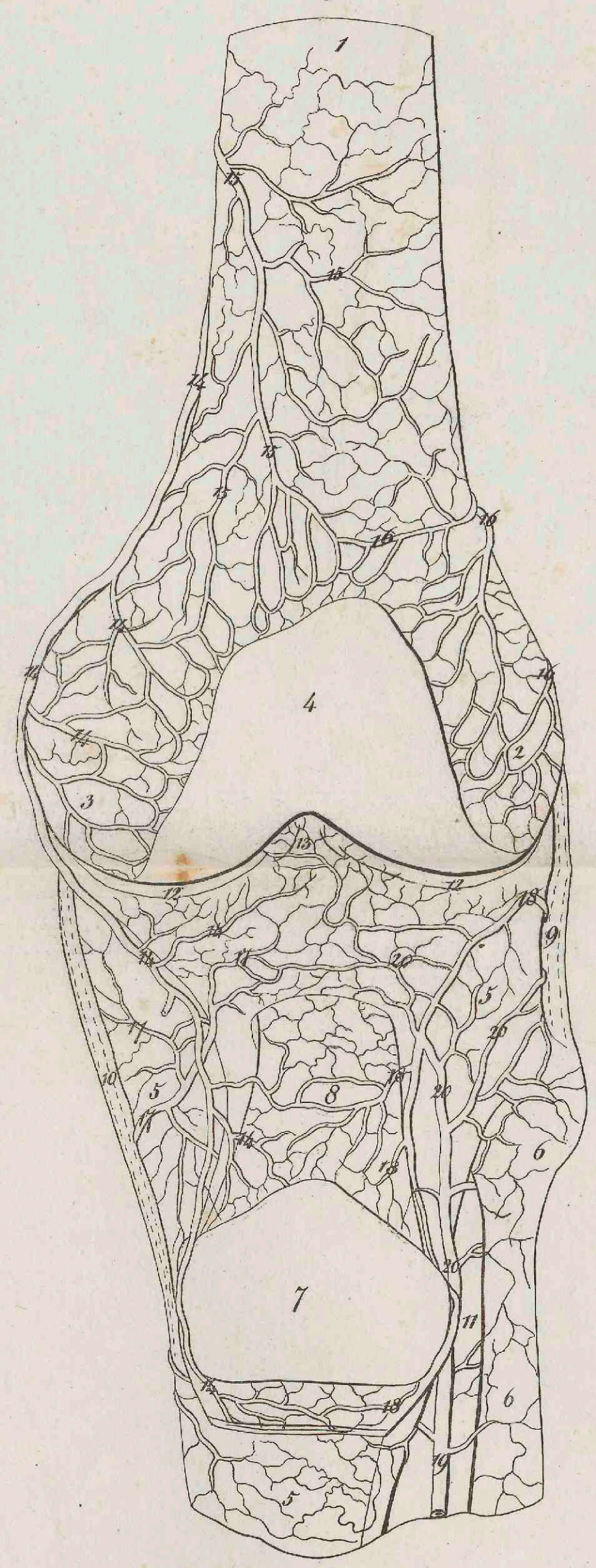

Fig. 2.

- 9. Plantaris(?)
- 13. Flex. hall. long
- 15. Ext.
- 12. Flex. dig. comm.

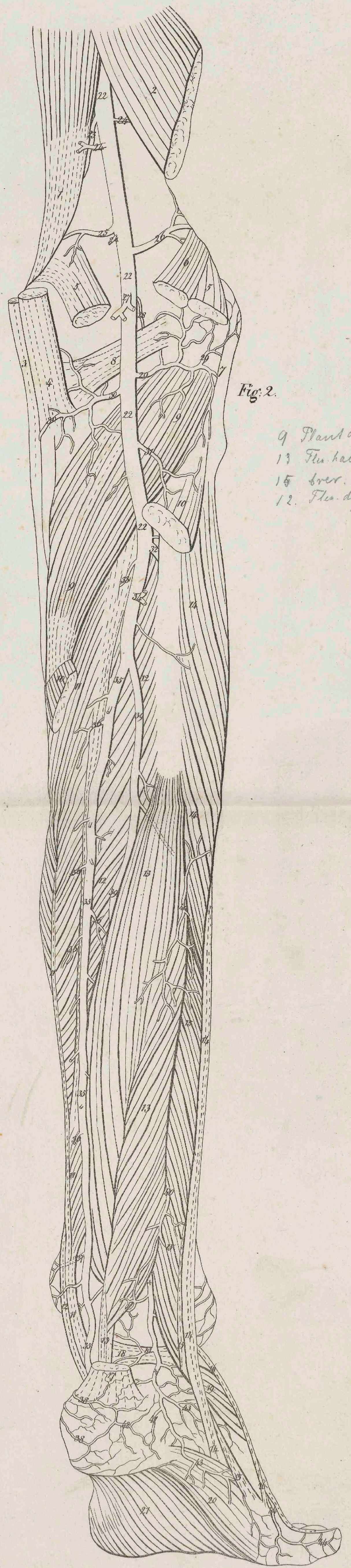

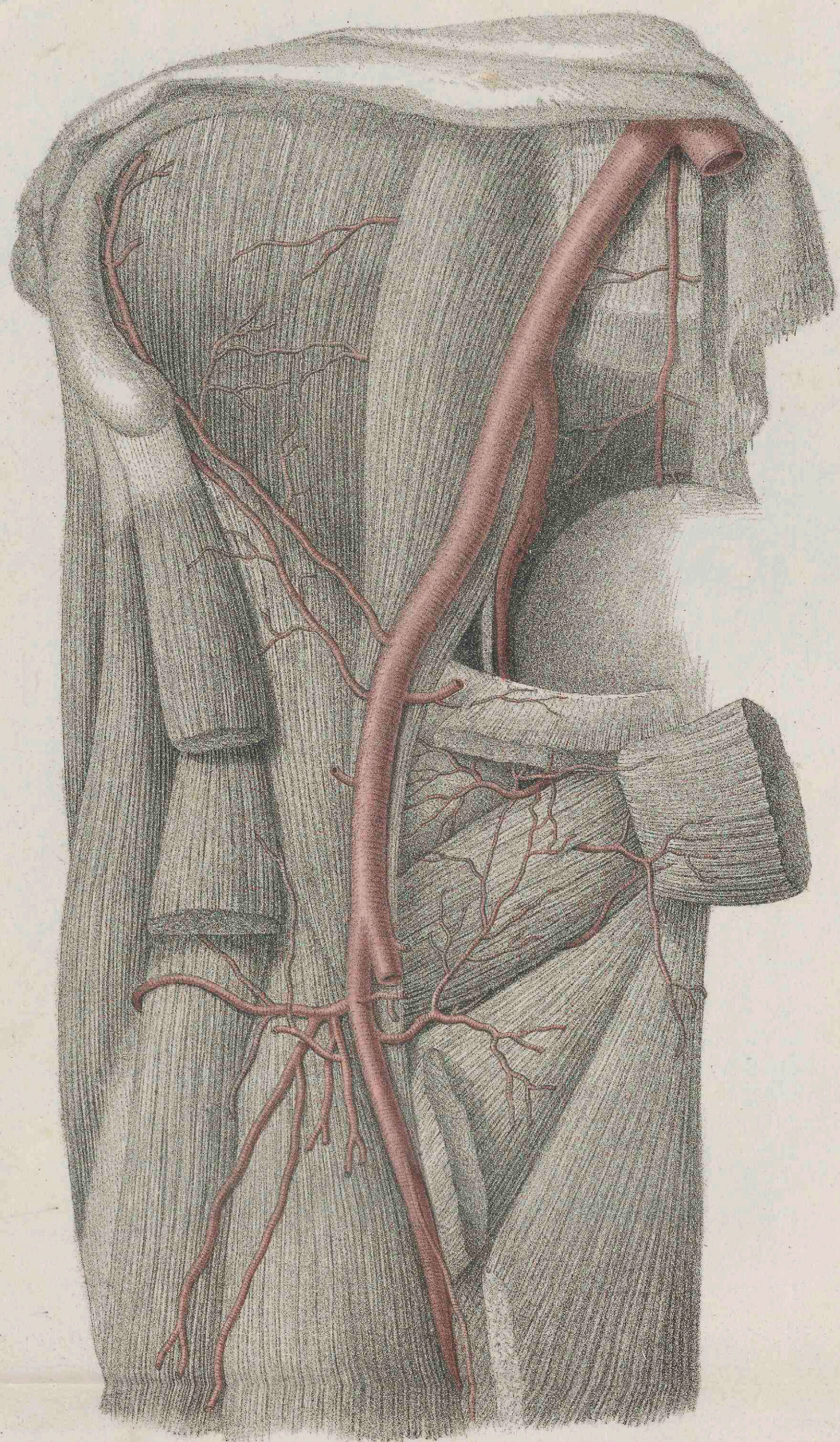

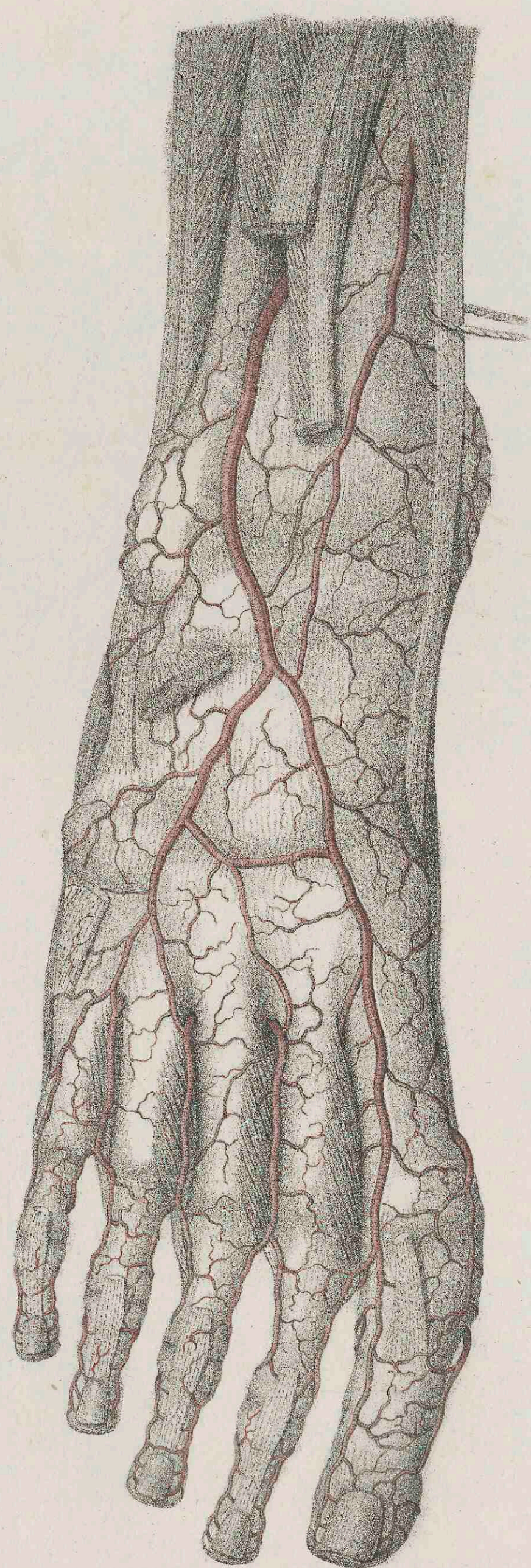

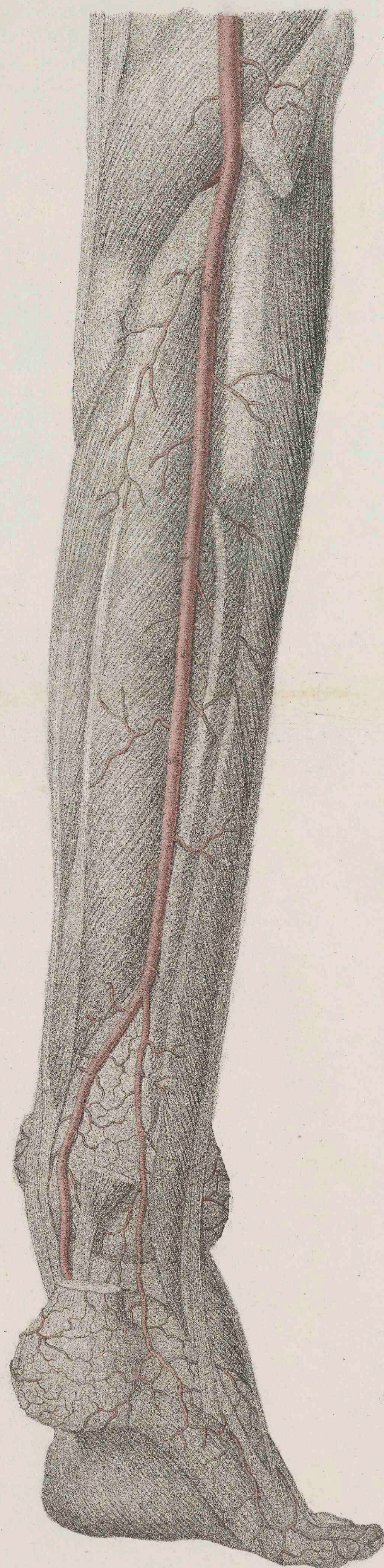

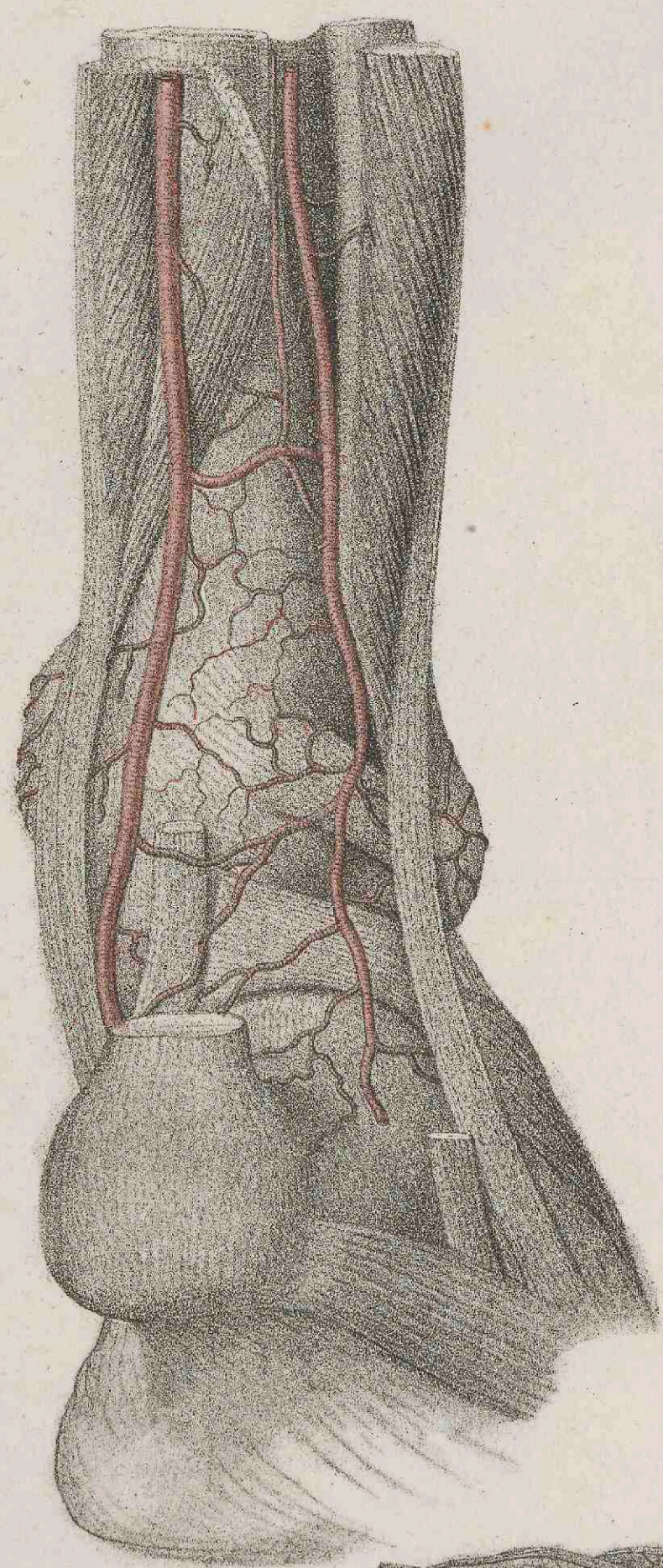

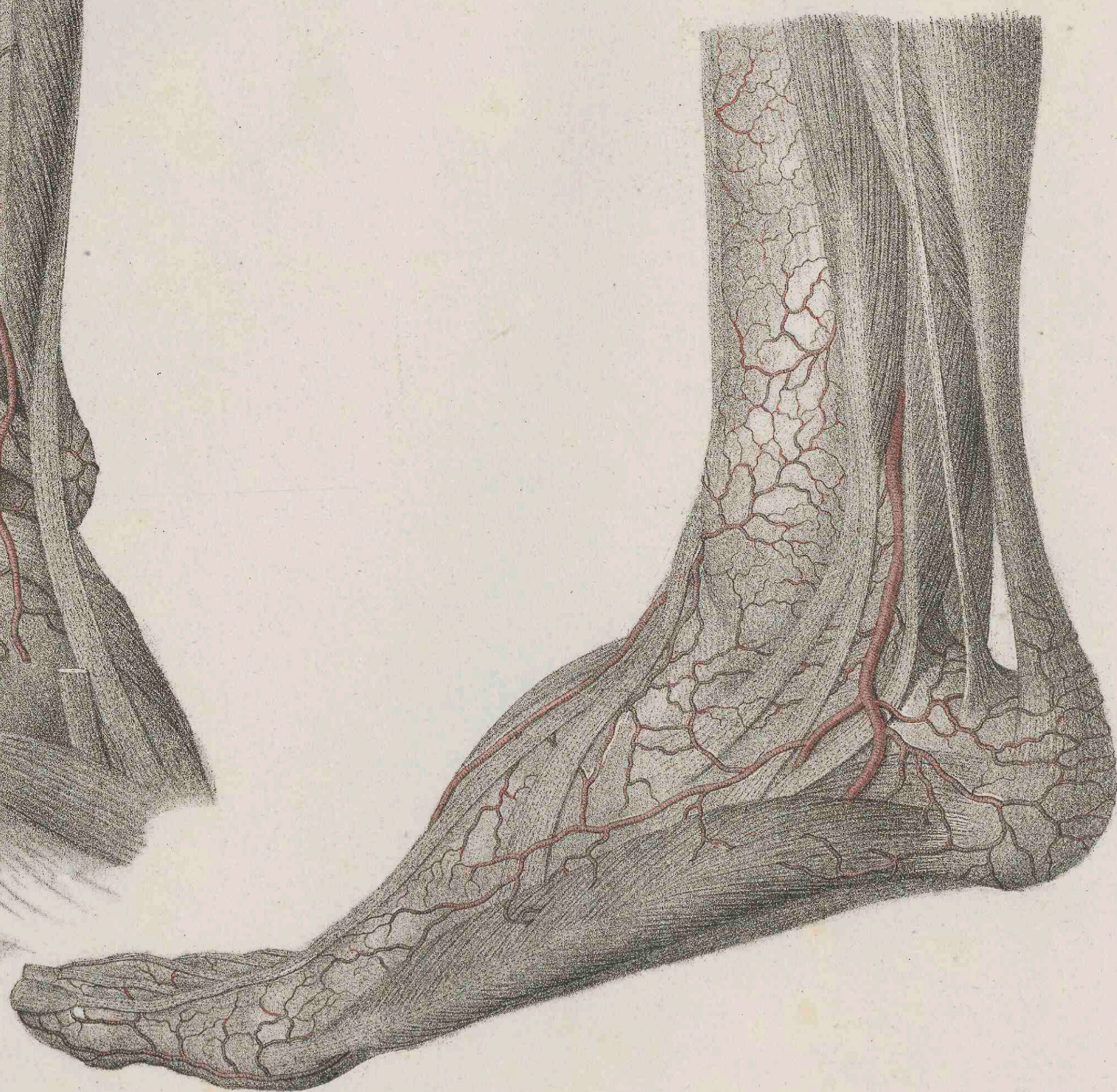

FRID. TIEDEMANN TAB. ARTER.

Fig. 1.

3 *Sci.*
 4 *Int. Fem. fasc.*
 5 *Sartorius*
 6 *Rect. cruris*
 7 *Vastus int.*



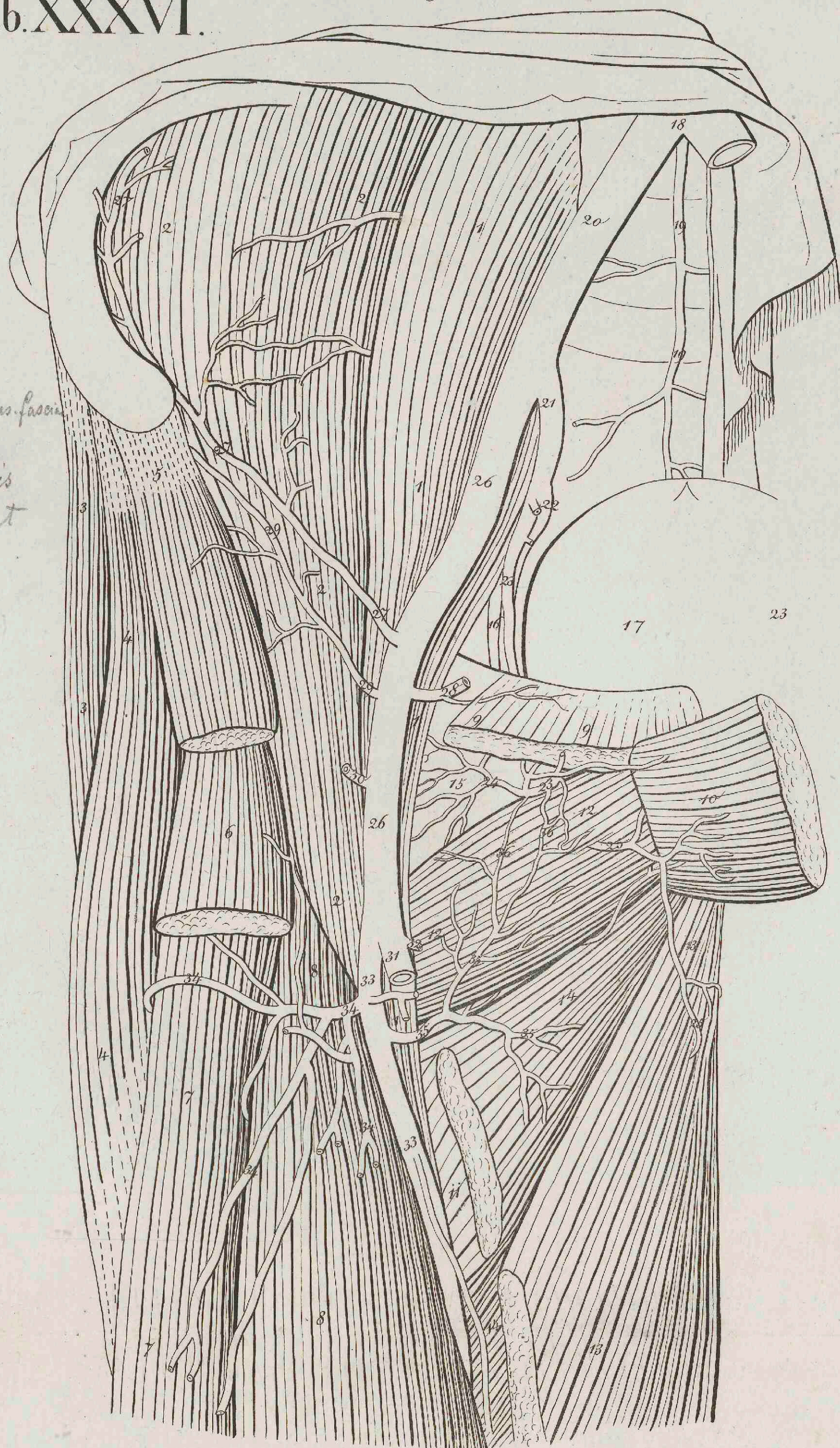

1 *Peronius longus*
 2 *Peron. brevis*
 3 *Tibialis anticus*
 4 *Extens. halluc. long.*

Fig. 2.

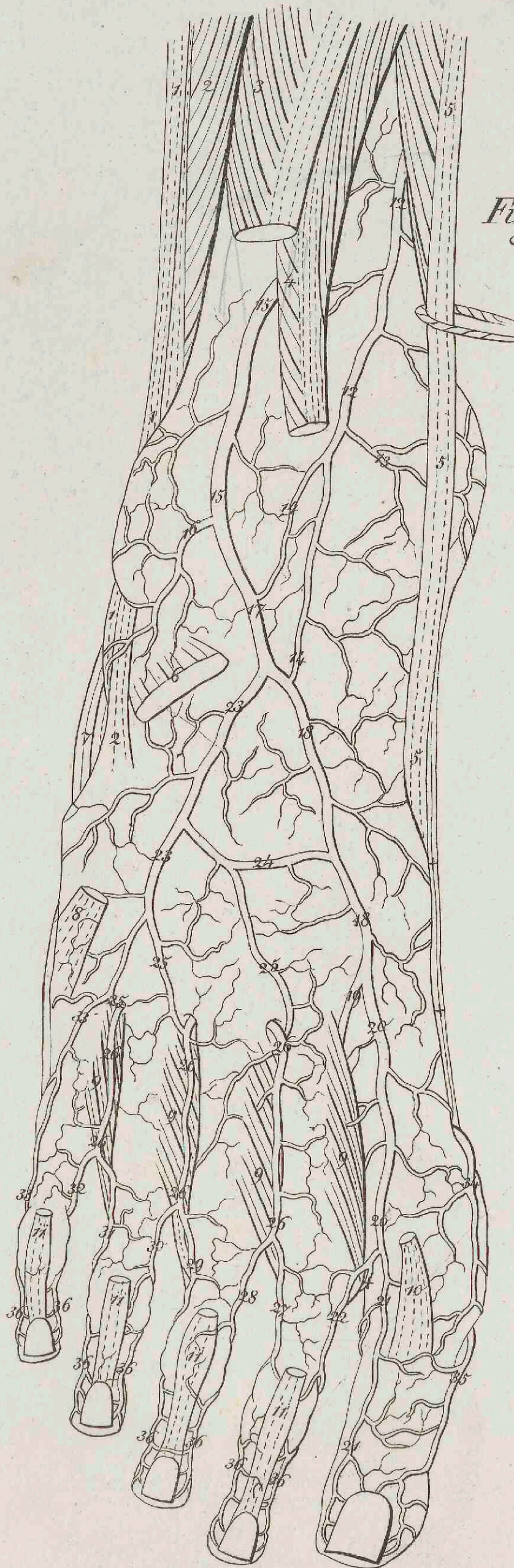

Fig. 3.

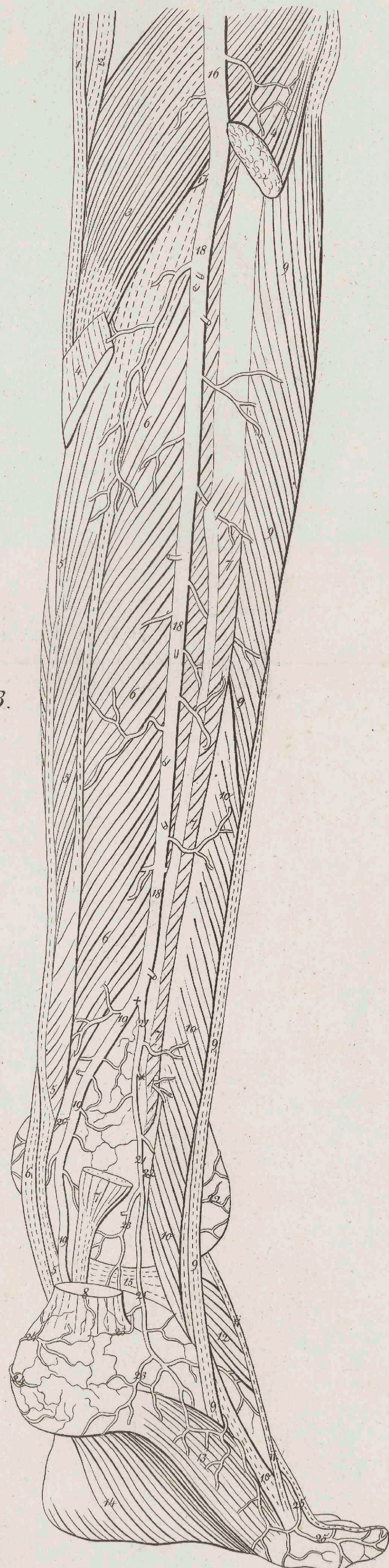

Fig. 4.

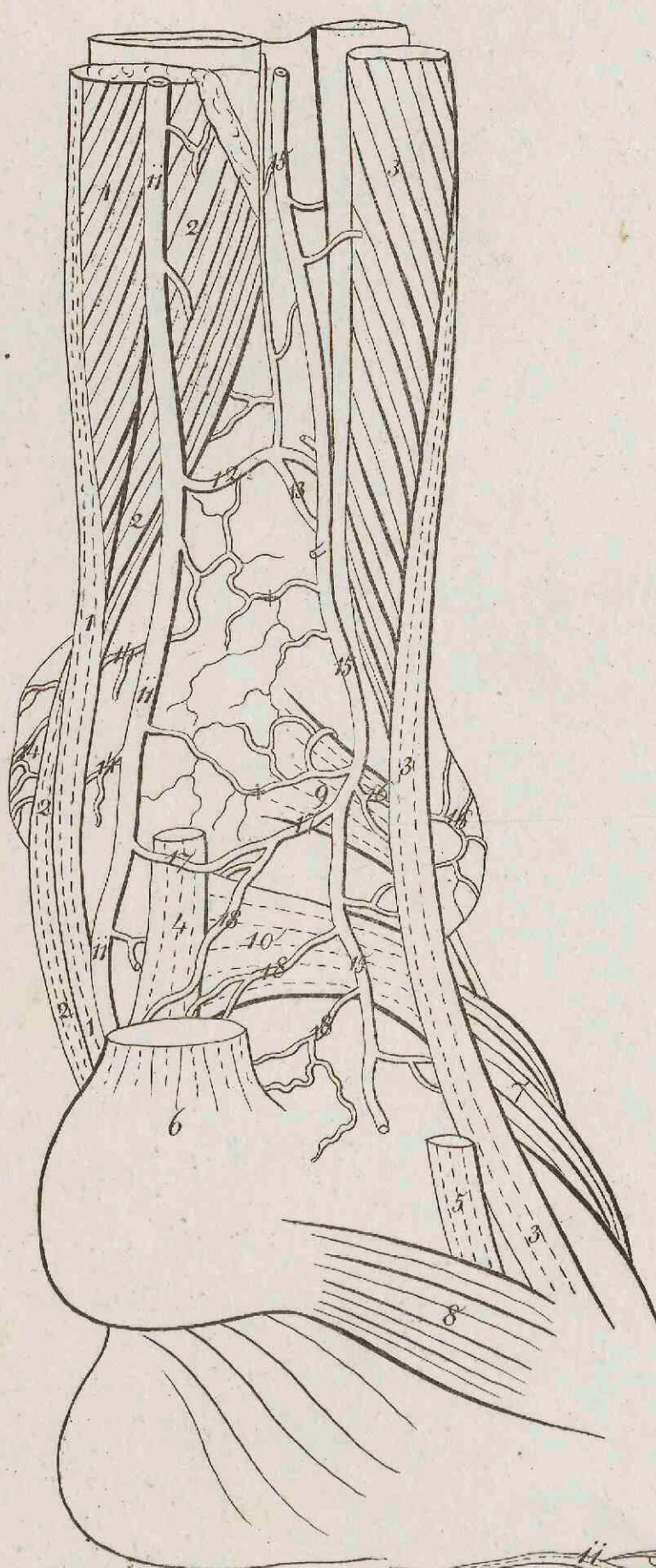

Fig. 5.





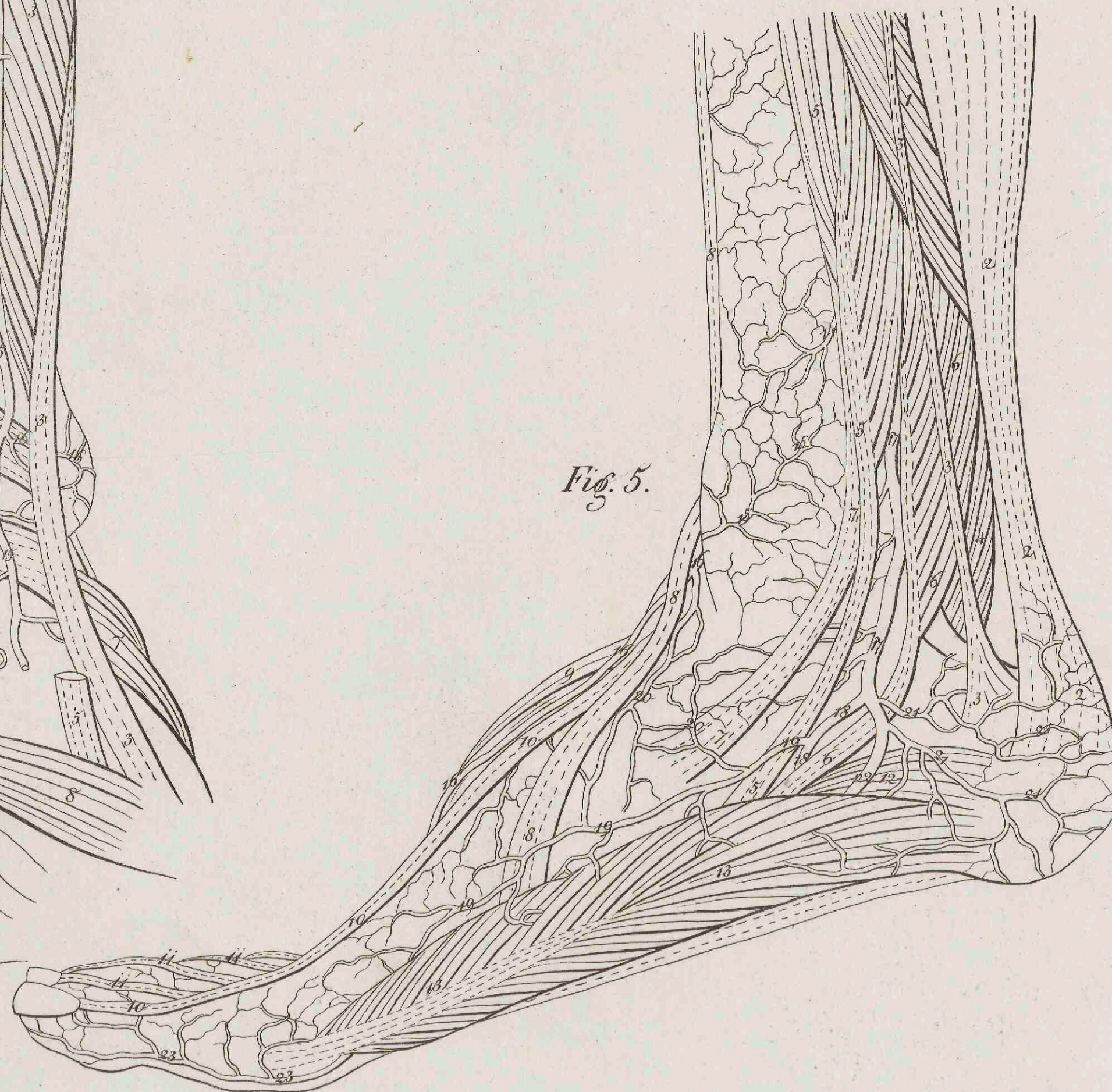

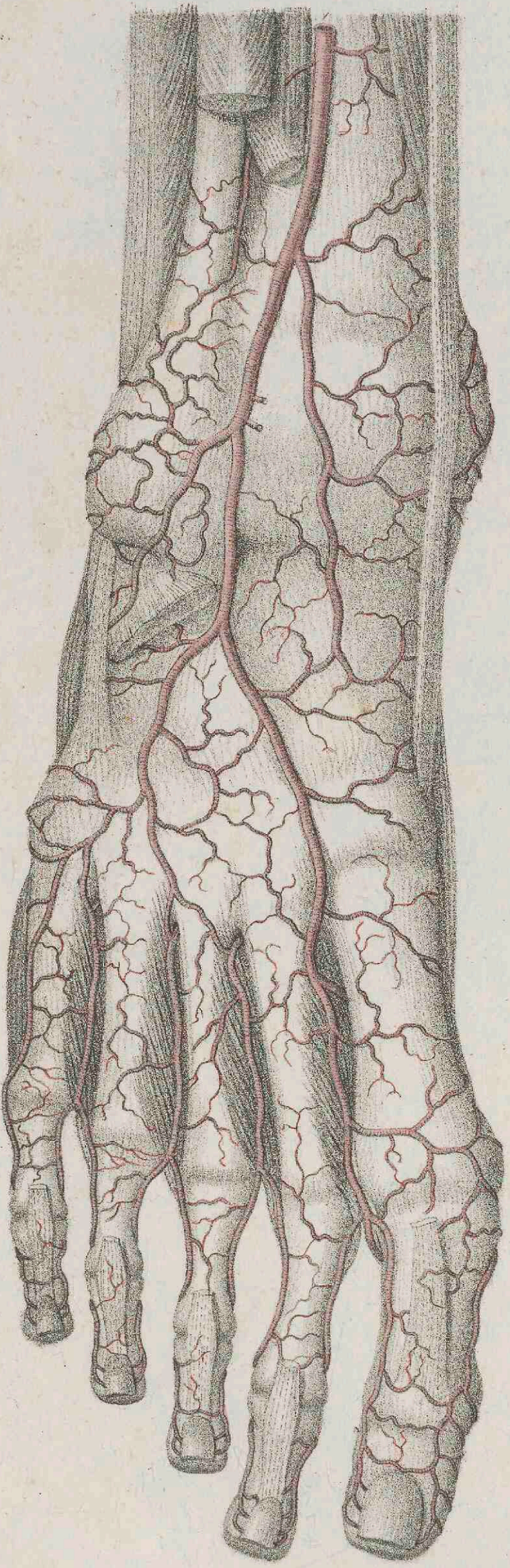

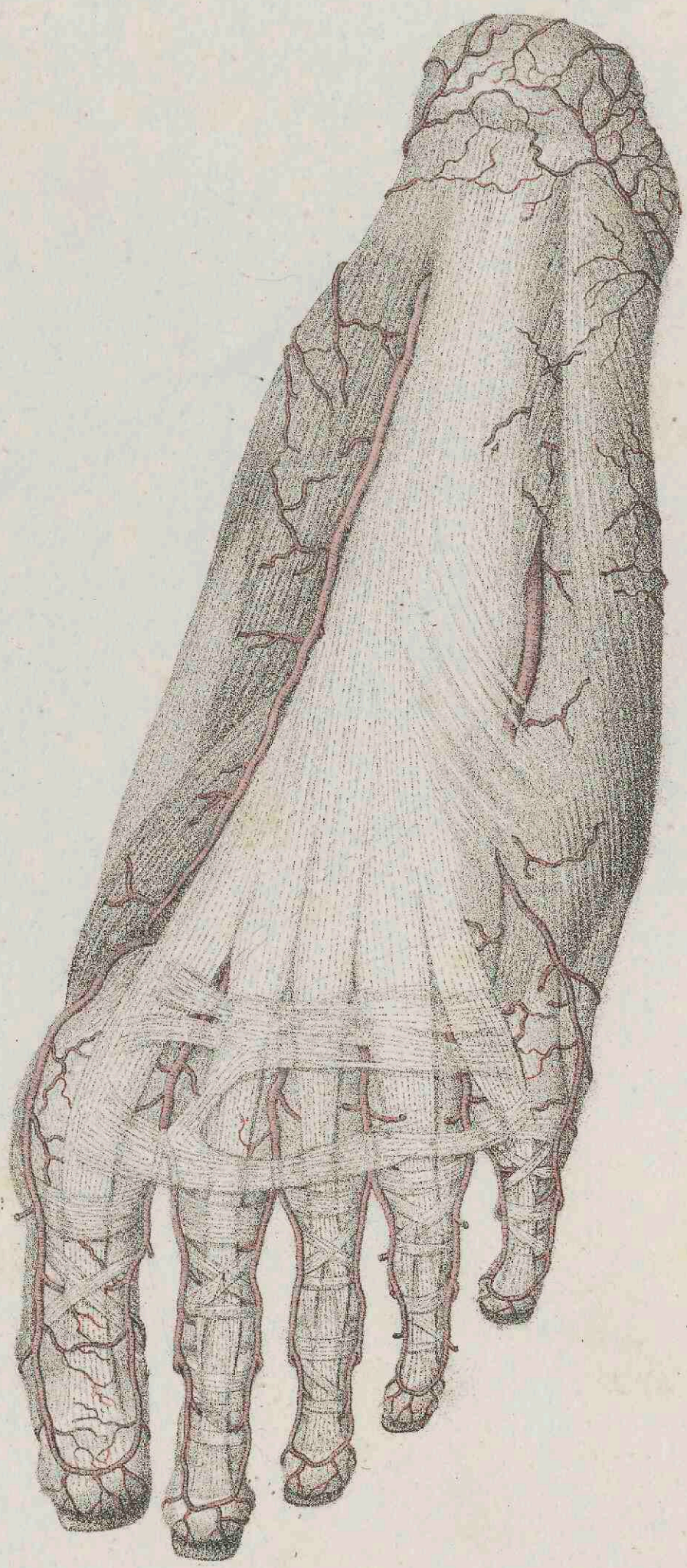

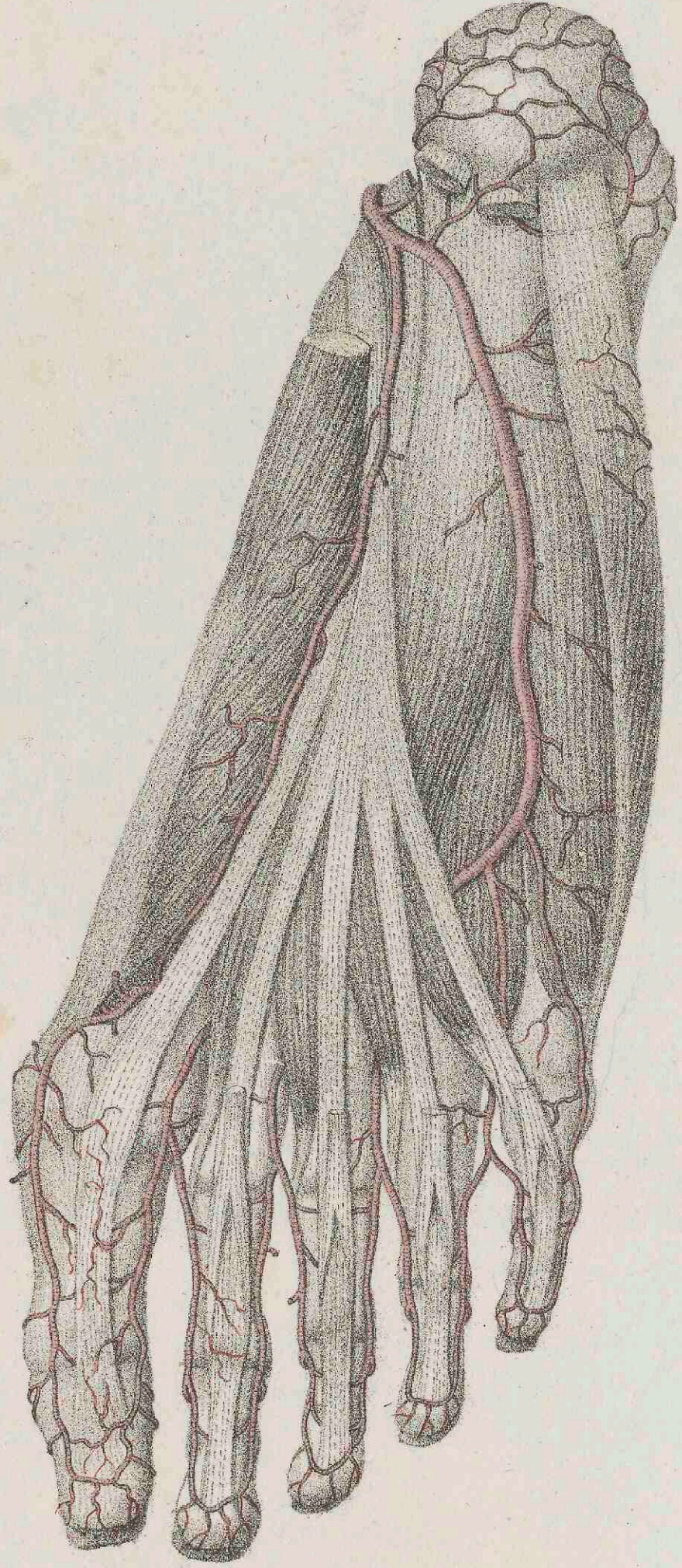

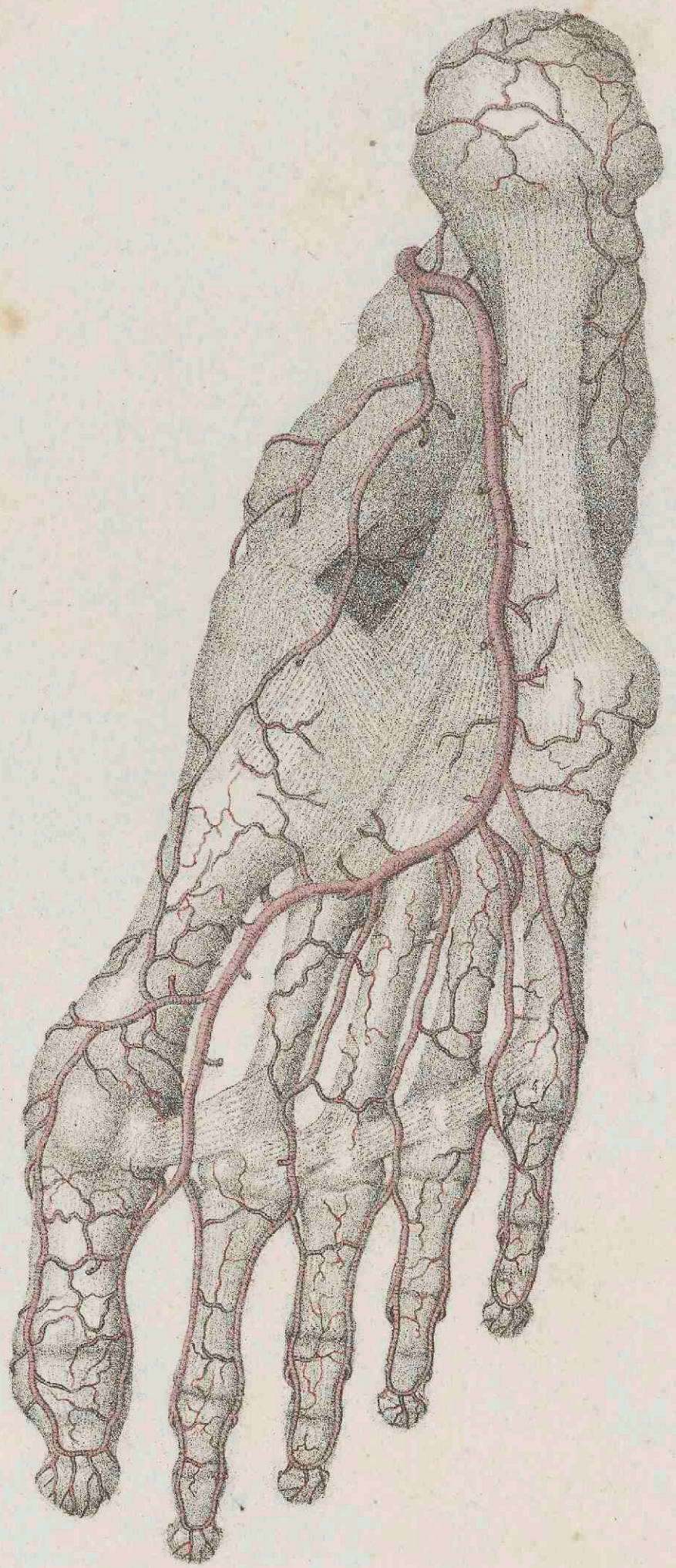

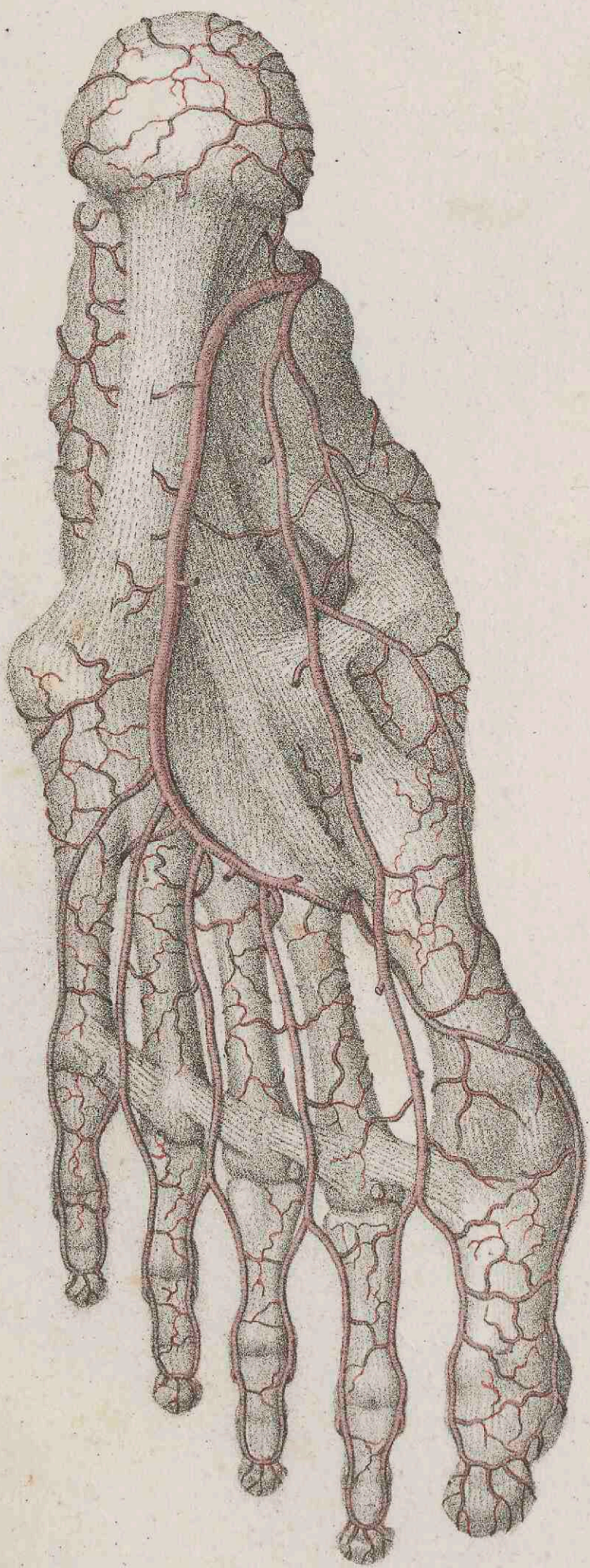

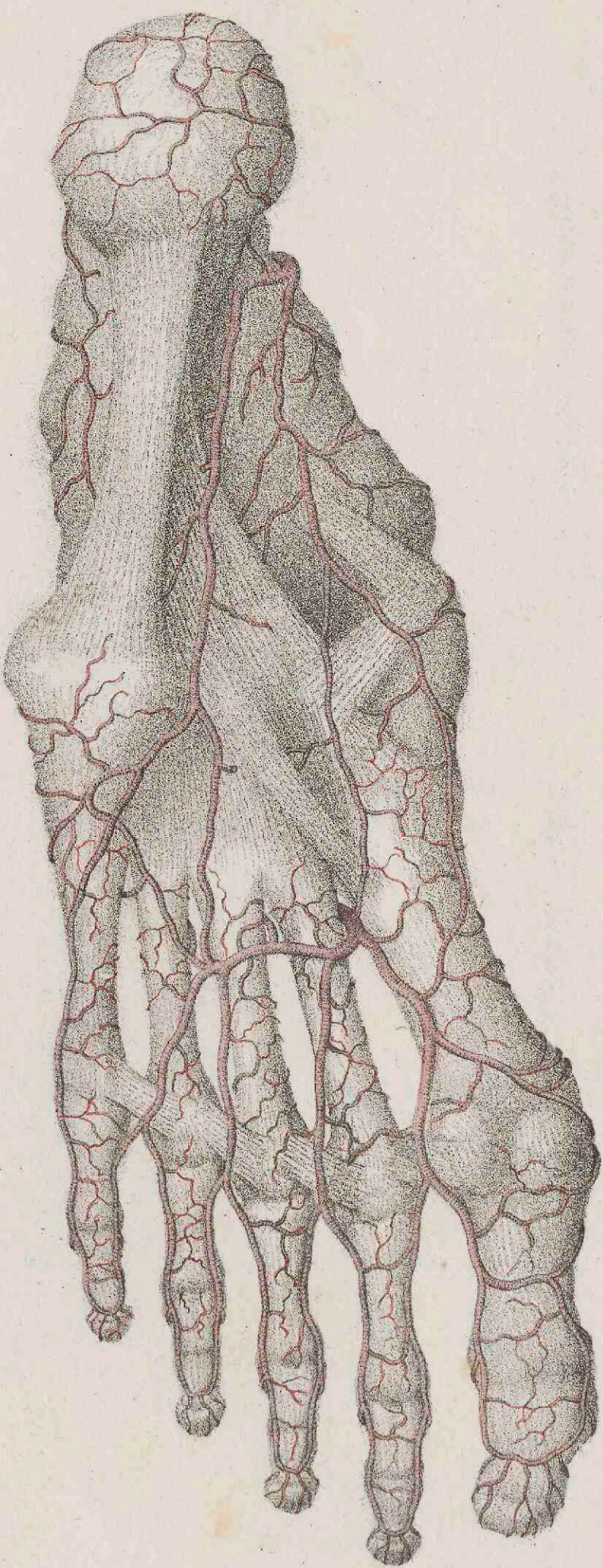

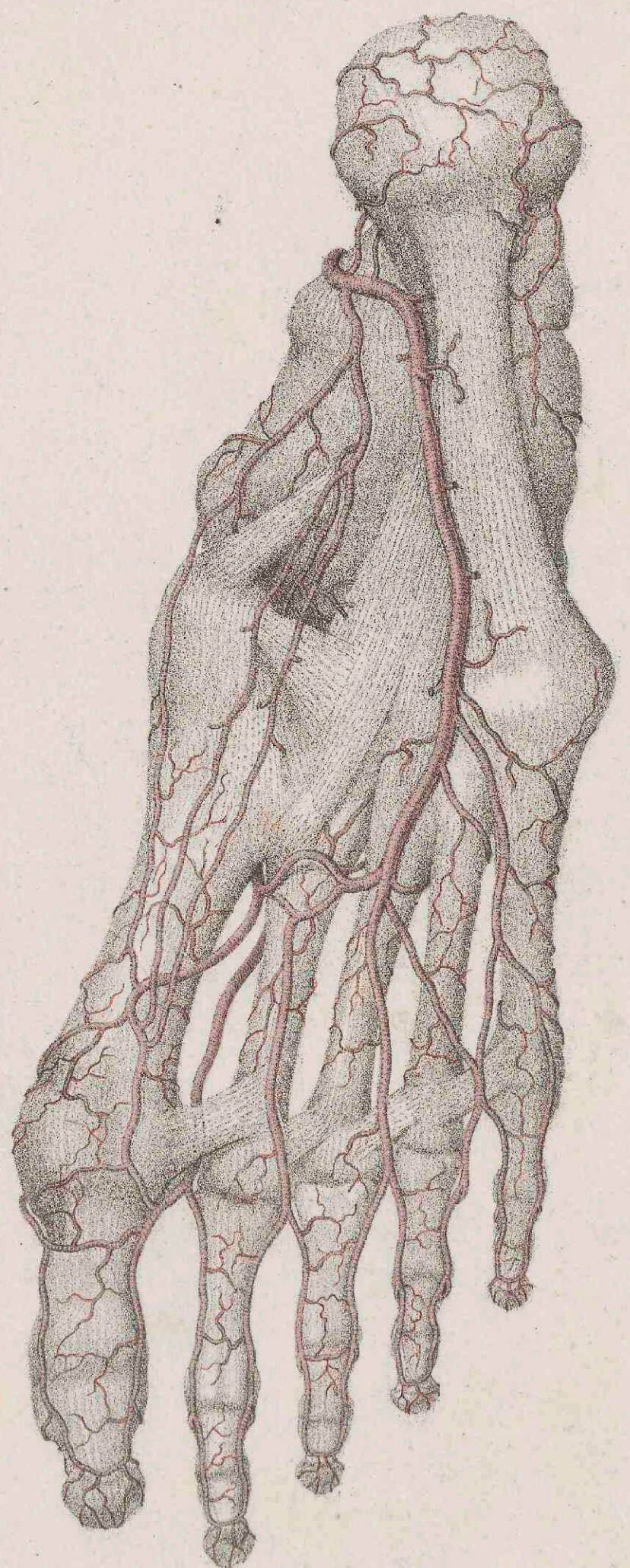

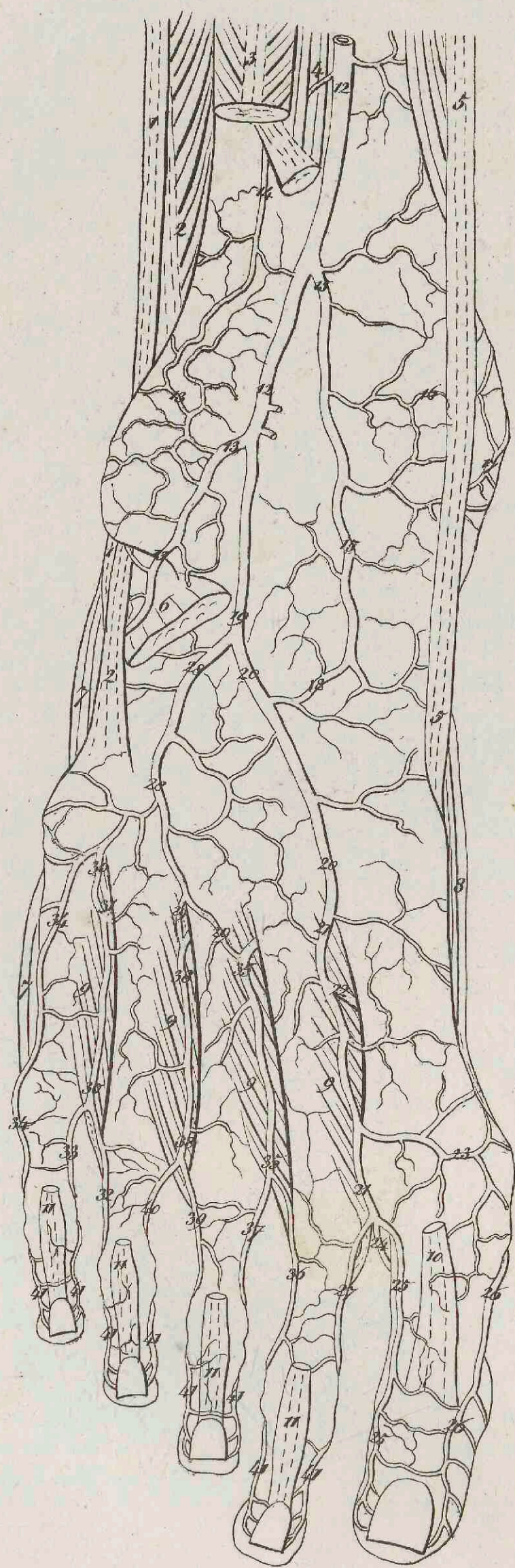

Fig. 2.

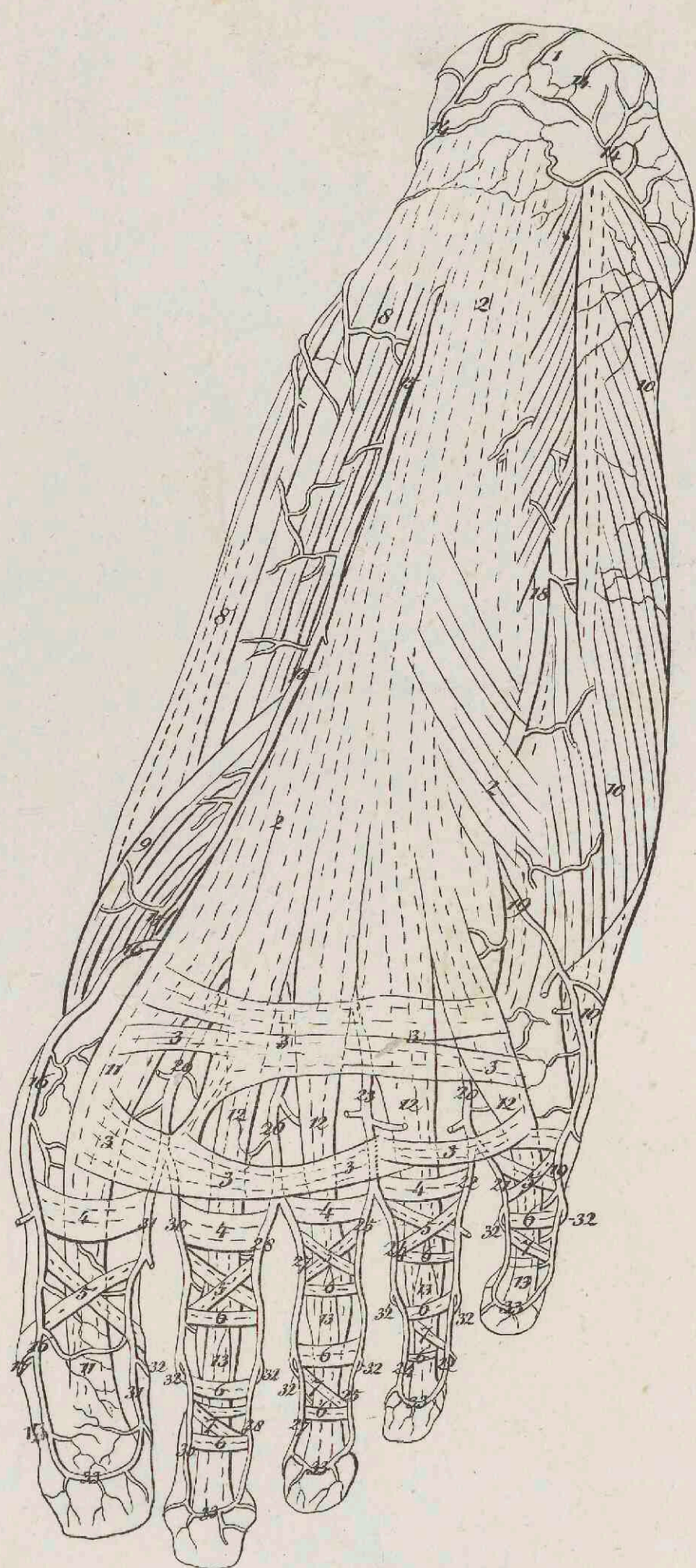

Fig. 3.

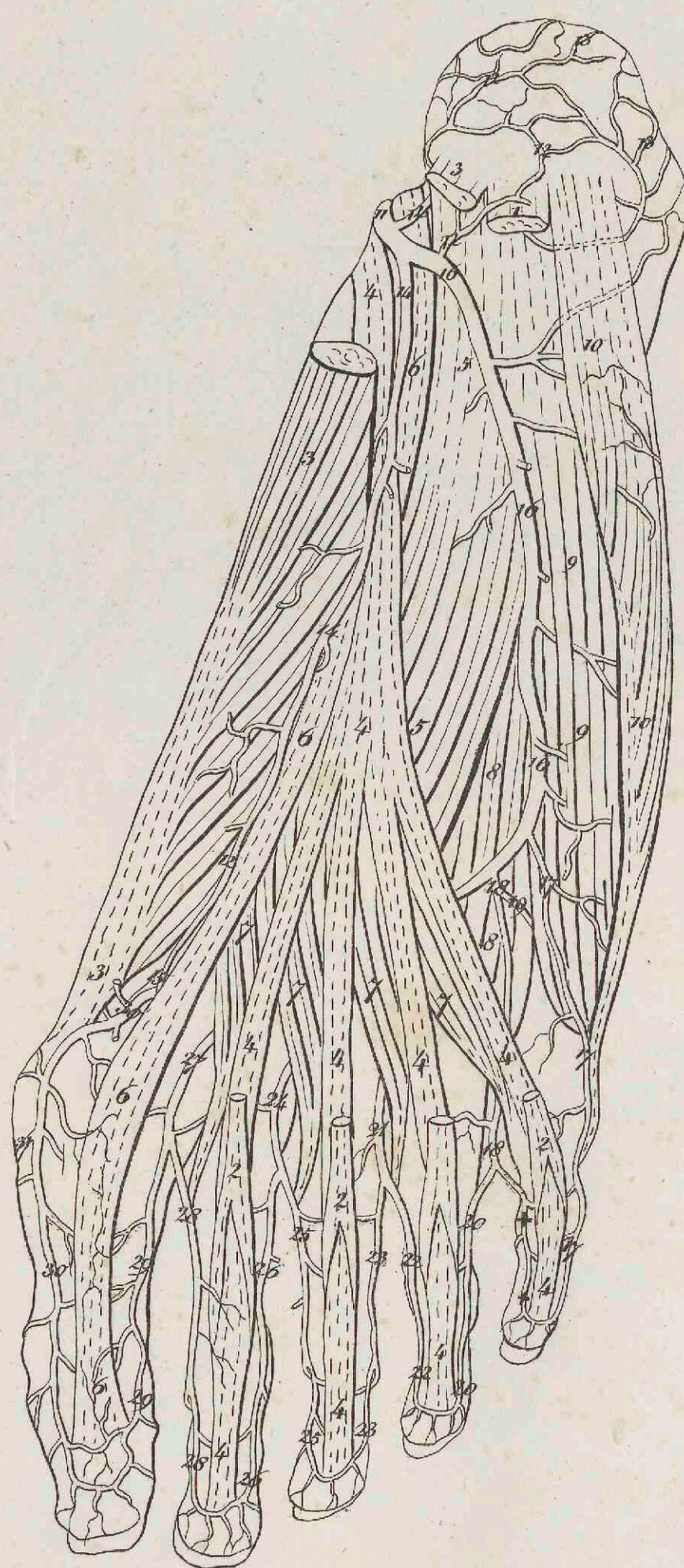

Fig. 4.

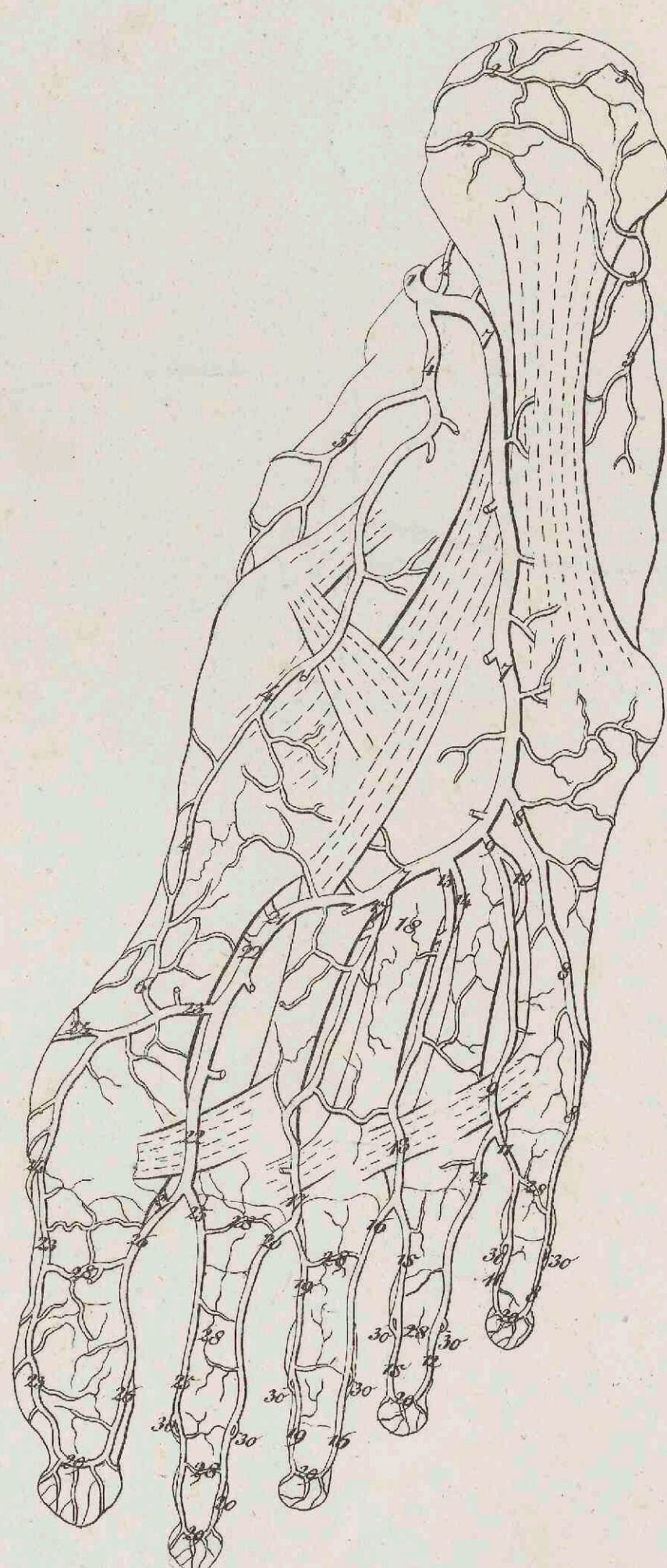

Fig. 5.

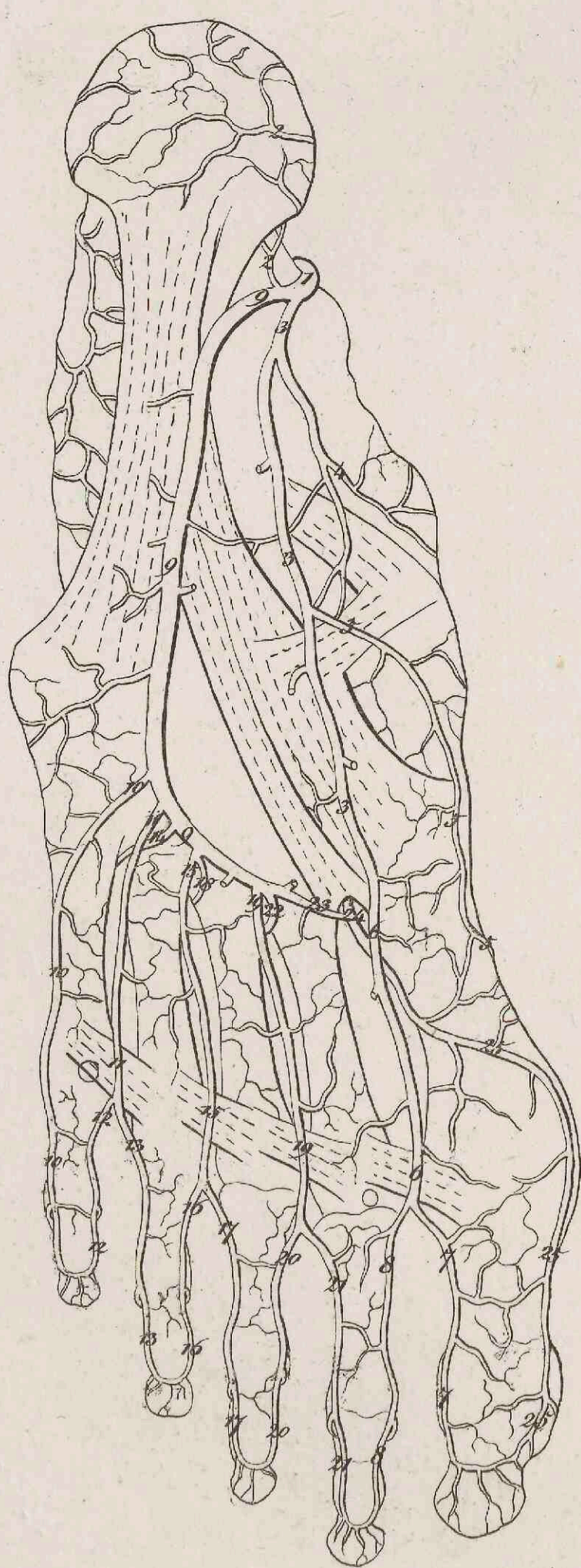

Fig. 6.

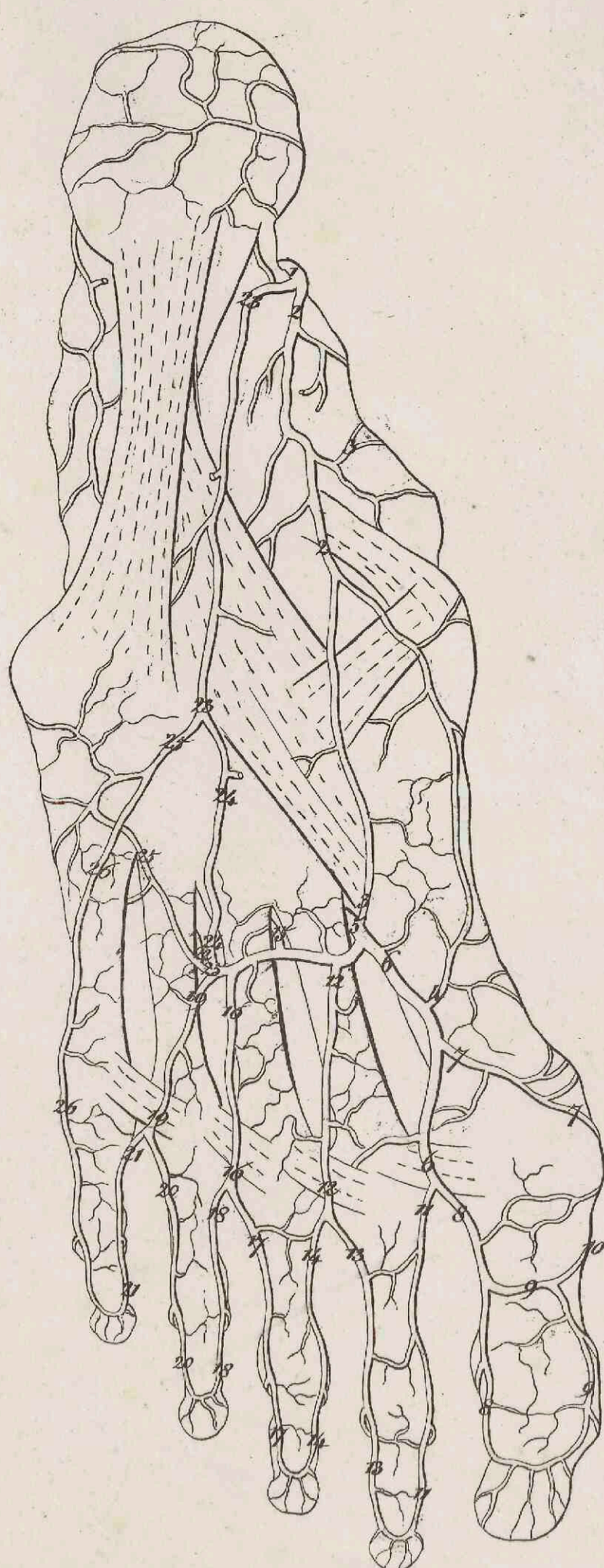

Fig. 7.





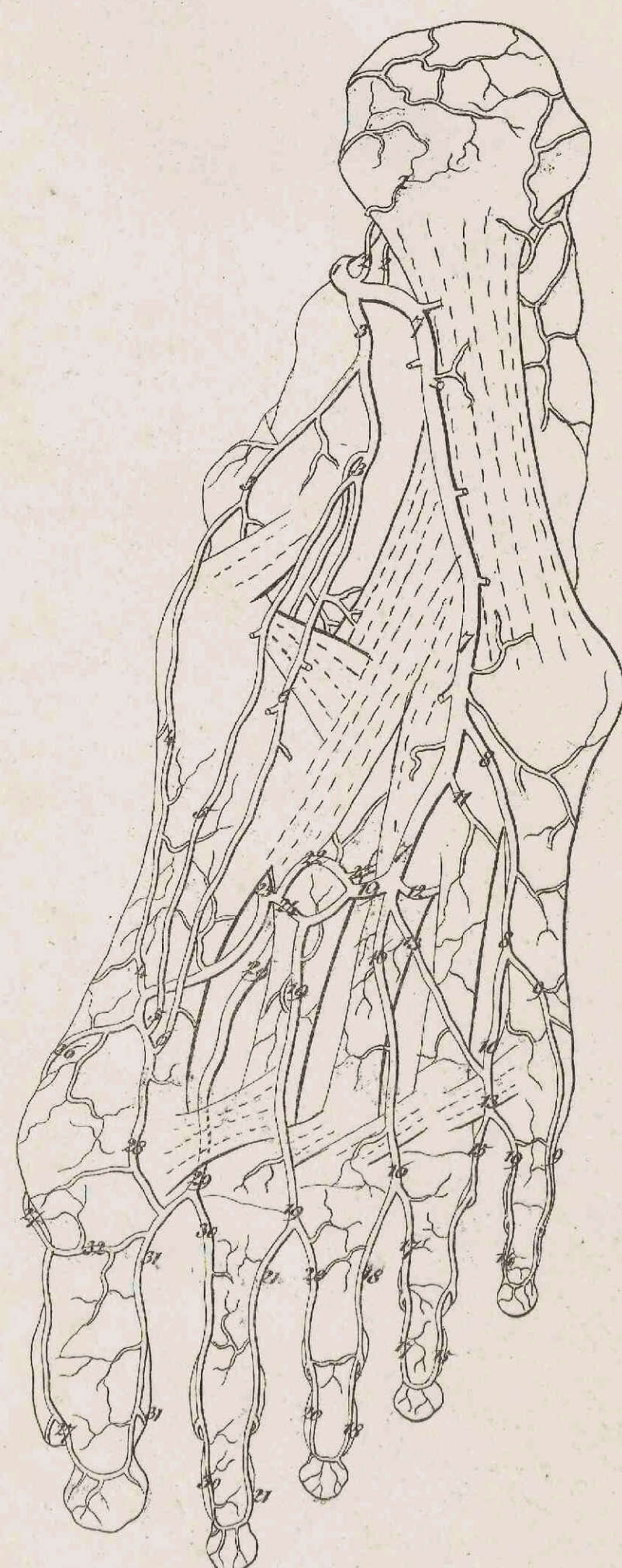

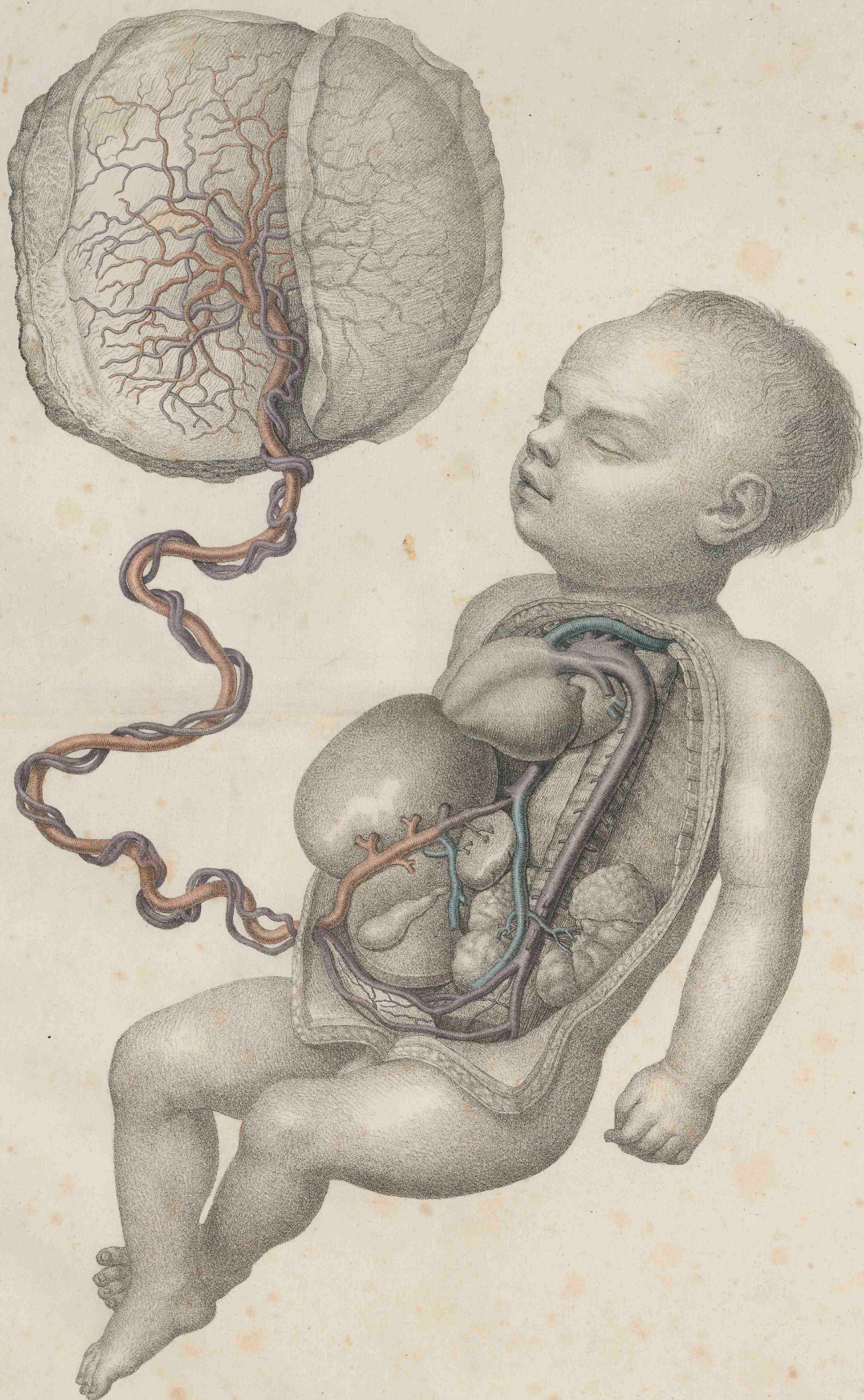

Tab. XXXVIII.

